

## **Case study**

Advanced collateral physiotherapy management for Pneumothorax following Dengue encephalitis: A case study

### **Abstract:**

Dengue fever is a mosquito-borne sickness that has become a serious international public health issue in recent years. A 54 years old male patient, farmer by occupation came to rural hospital on 10<sup>TH</sup> September 2021 with complaint of fever associated with chills and rigors, slurring of speech 2 days back and 2 episodes of generalized tonic clonic seizures. Dengue was confirmed by the non-structural protein 1 (NS<sub>1</sub>) antigen and immunoglobulin M (IgM) antibody test. Radiological investigations revealed encephalitis and pneumothorax for which medical management along with inter costal drainage and collateral physiotherapeutic rehabilitation was administered. The goals of the physiotherapy rehabilitation were to reduce bronchospasm, to clear secretions lung fields, to regain full expansion of lungs and best possible functional recovery. Physiotherapy management has shown satisfactory results in regaining pulmonary function. After the completion of the treatment the patient gained maximum re-expansion of the lungs, had no breathing difficulties, the lungs were clear of sputum and was functionally independent.

**Keywords:** Dengue, Dengue Encephalitis, Respiratory Physiotherapy, Rehabilitation

## **Introduction:-**

Dengue fever is a mosquito-borne sickness that has become a serious international public health issue in recent years.(1)Dengue encephalitis is a distinct condition caused by the dengue virus infiltrating directly into neurons.(2)Dengue virus antigen also found in alveolar lining cells of the lung. Increased permeability of the alveolar-capillary membrane results in edema in the alveoli and interstitial spaces which leads to pulmonary dysfunction.Patients with dengue fever have been documented to have a wide range of respiratory symptoms; the initial symptoms are usually mild to moderate and involve the upper airway.(3)We report a case of dengue patient who develops encephalitis and pneumothorax who underwent medical management along with inter costal drainage and collateral physiotherapeutic rehabilitation.

For pneumothorax, **intercostal** drainage tube insertion remains the management along with antimicrobial chemotherapy.Intercostal tube drainage is used for this purpose to collect the fluid, blood, and air, allowing the underlying lung to expand. It is a flexible plastic tube that is introduced into the pleural space through the chest wall. Increased respiratory demands, such as increased breathing rate, reduced chest expansion, and dyspnea, arise from the buildup of air.(4)Physiotherapy exercises i.e. breathing exercises are suggested as they maintain chest expansion, decrease dyspnea and assist drainage of fluid.(5) Physiotherapists aim to improve ventilation for people with respiratory disease, and approach this using a variety of techniques.The goals of the treatment were to reduce bronchospasm, to clear secretions lung fields, to regain full expansion of lungs and best possible functional recovery. The aim of this case report is to assess the effect of physiotherapy as an adjuvant for pneumothorax following dengue encephalitis.

## **Patient information**

A 54 years old male patient, farmer by occupation came to the rural hospital on 10<sup>TH</sup> September 2021 with complaint of fever associated with chills and rigors, slurring of speech 2 days back and 2 episodes of generalized tonic clonic seizures. He was a known case of systemic hypertension and on Telmisartan medication since 6 years. Patient was assessed in the casualty and Rapid antigen test done and patient was shifted to medicine ICU. Following admission lab investigations were done. Dengue was confirmed by the non-structural protein 1 (NS<sub>1</sub>) antigen and immunoglobulin M (IgM) antibody test. In view of low platelet counts, patient was transfused with 3 units of random donor platelets. Chest X-ray findings revealed **Left-sided** pneumothorax for which respiratory physician call was given, they advised inter

costal drainage tube insertion on left side. Physiotherapy call was given to improve lung compliance and maintain bronchial hygiene. During hospital stay, patient's oxygen support from high flow was tapered and patient was taken 10L O<sub>2</sub> per minute and then on 4 Loxygen via nasal prongs.

**List 1: Timeline:**

Date of admission	10/09/2021
Date of Physiotherapy Rehabilitation	12/09/2021
Date of discharge	26/09/2021
Date of Follow up	10/10/2021

**Clinical evaluation**

The patient was conscious and oriented, lying in the supine position. On initial examination, the patient was afebrile and pulse rate was 110 beats per minute, respiratory rate was 20 breaths per minute, blood pressure was 129/89 mm Hg and SpO<sub>2</sub>- 97% on 14 liter O<sub>2</sub> per minute. On inspection chest movements were bilateral symmetrical, the breathing pattern was abdomino-thoracic type. Bilateral pedal edema was present. On numerical pain rating scale patient gives the rating of 5/10 during rest and 8/10 during activity over left chest region. On auscultation bilateral crepitation was heard and reduced air entry on left side. There is hyper resonance note on chest percussion.

**Diagnostic assessment and evaluation:**

CT brain plain done shows ill-defined subtle hypo density in the bilateral occipital regions and cerebellar hemispheres. High resolution computed topography of thorax revealed left-sided **pneumothorax** causing passive atelectasis of left upper lobe.

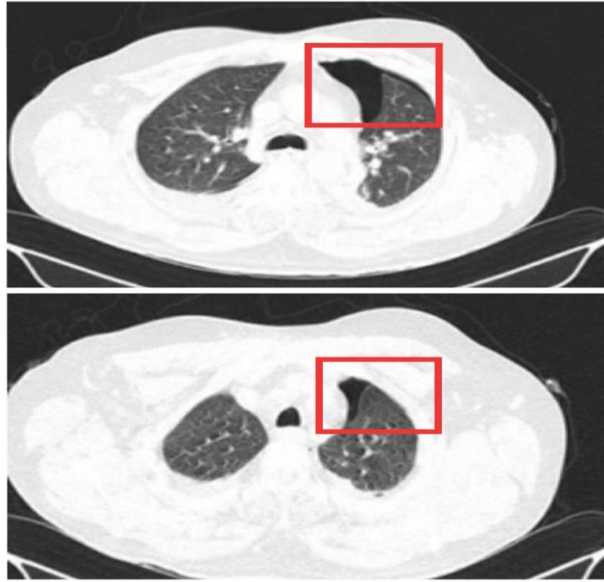

Figure 1: Shows high resolution computed topography thorax findings which revealed left sided pneumothorax causing passive atelectasis of left upper lobe.

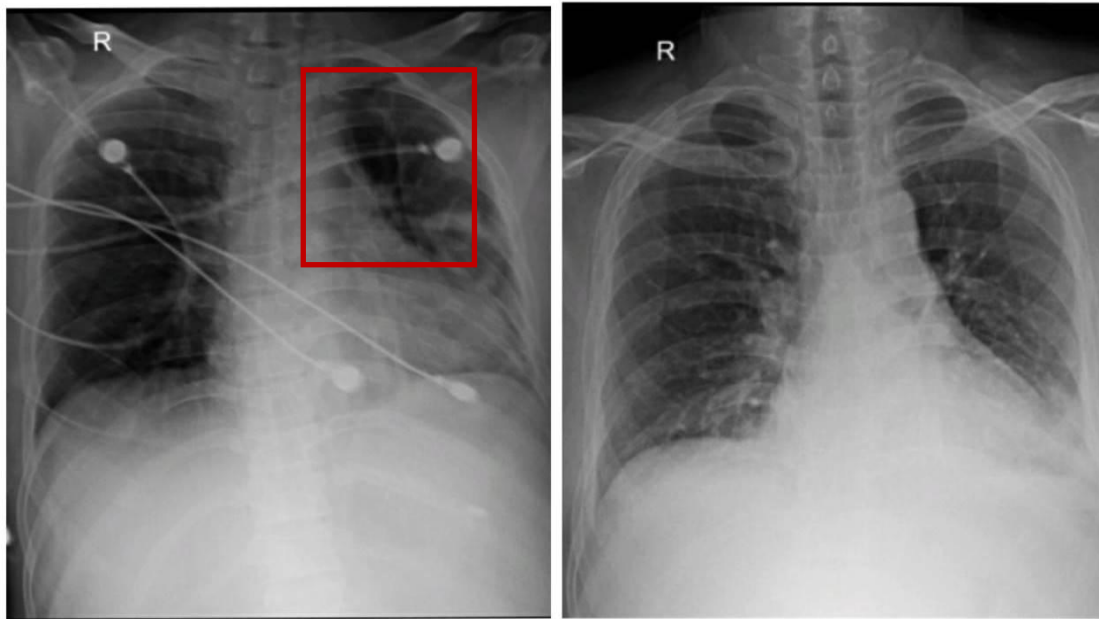

Figure: 1.2 Pre-rehabilitation (12/09/2021) and Post Rehabilitation Chest X-ray (24/09/2021).

### **Therapeutic intervention:**

Medical management along with oxygen therapy was started with adequate fluid intake by saline. Physiotherapy treatment was started. Patient care givers were educated and train about importance of positioning and bed mobility. Active assisted range of motion exercises were given to the patient 10 repetition 3 times per day for bilateral upper and lower limb to maintain the joint and connective tissues mobility, maintain the mechanical elasticity of the muscle, assist the circulation and the vascular dynamics, maintain the patient's awareness of movement and to perceive the memory of movements patterns by stimulating the receptors of kinesthetic sense.

The goals of cardiovascular and pulmonary physiotherapy was to prevent the airway obstruction, to re-inflate atelectasis lung areas, improve distribution of ventilation, increase oxygenation maintain airway clearance and enhance overall wellbeing. The postural drainage followed by chest physiotherapy was given 2 times a day to drain the accumulation of the pulmonary secretion, the breathing exercises in which the segmental, diaphragmatic and pursed lip breathing are done 10 repetition 3 times per day.

During 2<sup>nd</sup> week the patient was on 4 L O<sub>2</sub> min via nasal prongs, the intercostal drainage tube was removed and patient vitals were stabled. To reduce work of breathing, body positioning like sitting (with thorax angulation >30° from the horizontal plane)(6) were taught, breathing control exercises and Jacobson relaxation technique were incorporated to the existing management. In order to improve ventilation, thoracic expansion exercise, active cycle of breathing technique was given twice a day along with Incentive Spirometer. To maintain muscle and joint integrity and strength, progressive resisted exercise was incorporated 10 repetitions twice a day with half litre water bottle soon progressed to 1 litre. At the end of week, the patient's general condition was improved gradually, mild exercise training was started maintaining 3-4 on Borg's scale which includes standing, marching exercises and progressive in ward ambulation with vitals monitoring.

**Follow-up and outcomes:**

Pre and Post rehabilitation outcome variables such as 6 MWT along with vitals and rate of perceived exertion (RPE) level using Borg’s scale showed improvement in the walking distance in week 2 and decrease in the perception of difficulty in breathing [Table 1.2].Physiotherapy was given to patient for 2 weeks; each day consisted of 20 to 30 minutes session in which the above mentioned treatment was provided. Physiotherapy management has shown satisfactory results in regaining pulmonary function.After the completion of the treatment the patient gained maximum re-expansion of the lungs, had no breathing difficulties, the lungs were clear of sputum and was functionally independent.

Outcome measures	Pre rehabilitation	WEEK 1	WEEK 2
Numerical Pain Rating Scale (NPRS)	5/10 on rest 8/10 on activity	2/10 on rest 5/10 on activity	No pain on rest 3/10 on activity
Functional independence measure Score	Maximal assistance	Moderate assistance	Minimal assistance

**Table: 1.1 Showing Outcome Measures**

6 minute walk distance test	Pre- Vitals				Post-Vitals				Recovery			
	PR	RR	SPO <sub>2</sub>	RPE	PR	RR	SPO <sub>2</sub>	RPE	PR	RR	SPO <sub>2</sub>	RPE
<b>Week 1</b> (210 meters with 4 pause interval)	95	15	95%	0	110	18	95%	3	95	15	98%	0
	(After 3 minutes of rest)											
<b>Week 2</b> (350 meters)	88	17	98%	0	126	24	92%	4	89	18	98%	0
	(After 3 minutes of rest)											

**Table 1.2: Showing distance walked and vitals response during 6 MWT.**

**Discussion:**

This case report demonstrated the effect of physiotherapy as an adjunct for the treatment of Pneumothorax following Dengue encephalitis along with medical management. Respiratory physiotherapy has a wide range of applications; its goals are both preventative and therapeutic. The procedure is used as a preventative measure in all patients who are confined to bed and are at danger of bronchial blockage or ventilatory failure, especially those who have had a major operation or are traumatized. It is an essential part of the overall treatment plan of various clinical symptoms for respiratory conditions. It is a multidisciplinary approach for patients with respiratory conditions which have often decreased their overall physical activities. (6, 7) The early approach of rehabilitation may act as a preventive measure for associated disuse syndrome making physiotherapy a potentially important aspect of treatment in consideration the patient's prognoses and times under hospitalization. Also, physical therapy has shown promising effects in facilitating patient's discharge by adding functional recovery including patient ambulation. (9)

**Conclusion:**

The aim of physiotherapy was to return the patient to his best possible-functional recovery. Well monitored in-patient physiotherapy management shows brilliant results in bettering the lung function, quality of life, inducing relaxation and early return to pre-disease life in our patient.

**Informed consent:** A proper informed consent was taken from the patient prior.

**Abbreviations:**

**ICU:** Intensive Care unit

**CT :** Computed Topography

**MWT:** Minute walk test

**NPRS:** Numerical Pain Rating Scale

**PR:** Pulse rate

**RR:** Respiratory rate

**RPE:** Rate of perceived exertion

## References:

1. A study to assess pulmonary manifestations among dengue patients | International Journal of Health and Clinical Research [Internet]. [cited 2021 Nov 3]. Available from: <https://ijhcr.com/index.php/ijhcr/article/view/417>
2. Borawake K, Prayag P, Wagh A, Dole S. Dengue encephalitis. *Indian J Crit Care Med.* 2011;15(3):190–3.
3. Lum LCS, Thong MK, Cheah YK, Lam SK. Dengue-associated adult respiratory distress syndrome. *Annals of Tropical Paediatrics.* 1995 Dec 1;15(4):335–9.
4. Garrod R, Lasserson T. Role of physiotherapy in the management of chronic lung diseases: An overview of systematic reviews. *Respiratory Medicine.* 2007 Dec 1;101(12):2429–36.
5. Yadav V, Naqvi WM, Burhani T. Pandemics and physiotherapy: An overview of the role of the physiotherapists in restoring functions and quality of life. *International Journal of Research in Pharmaceutical Sciences* [Internet]. 2020 Jan 1 [cited 2021 Jun 14];11(Special Issue 1). Available from: <https://covid19.elsevierpure.com/en/publications/pandemics-and-physiotherapy-an-overview-of-the-role-of-the-physio>
6. Mezidi M, Guérin C. Effects of patient positioning on respiratory mechanics in mechanically ventilated ICU patients. *Ann Transl Med.* 2018 Oct;6(19):384.
7. Current devices of respiratory physiotherapy - PubMed [Internet]. [cited 2021 Oct 30]. Available from: <https://pubmed.ncbi.nlm.nih.gov/19158964/>
8. Saifee SS, Yadav\* V, Jain M, Kulkarni CA, Naqvi WM. A COMPREHENSIVE PULMONARY REHABILITATION PROGRAM FOR THE MANAGEMENT OF POST- TUBERCULOSIS PNEUMOTHORAX: A CASE STUDY. 1 [Internet]. [cited 2021 Aug 3];MAY-JUNE 2021(VOLUME-10 ISSUE-3 MAY-JUNE 2021). Available from: <https://jmpas.com/abstract/551>
9. Aepli R. [The role of respiratory physiotherapy in an intensive care unit]. *Schweiz Med Wochenschr.* 1979 Oct 20;109(40):1518–22.