

Case study

Early mobilization is the key towards early functional independence in patient undergone Aortic valve replacement: A case study

ABSTRACT –

Heart disease due to valvular anomaly has increased prevalence along with increasing age. Rheumatic heart disease is a condition in which the heart valves have been permanently damaged post rheumatic fever. We report a patient with Aortic valve replacement using TTK CH 25 prosthetic valve who underwent post-operative physiotherapy which comprises 2 weeks of phase I cardiac rehabilitation, a home exercise program after discharge, and follow-up after 2 weeks. During follow up patient has a high level of independence, improvement in quality of life, lung function and symptoms. This case report aims to highlight the significance of prompt diagnosis; treatment and most importantly rehabilitation to get the patient back to his functional state. A scheduled exercise program benefits the patient and also minimizes complications after surgery.

Comment [a1]: s.m.

KEYWORDS – Aortic valve replacement, Rheumatic heart disease, Rheumatic Aortic stenosis, Phase 1 Cardiac Rehabilitation

Comment [a2]: Early mobilization, functional independence / state

INTRODUCTION

Rheumatic valve infection is prevalent in developing countries. According to World Health Organisation, it results from insult to the heart valves by one or several episodes of rheumatic fever, an autoimmune inflammatory infection in throat due to Group A streptococci. (1) Rheumatic fever (RF) commonly affects school-aged children and is preceded by a group A streptococcus infection that causes a slew of symptoms. Poverty, hunger, congestion, inadequate housing, and a lack of healthcare resources are all risk factors for streptococcal infection, highlighting the significant prevalence in underdeveloped nations. Except for heart valvular damage, which is the hallmark of RHD, other indications of RF disappear entirely. The most common cause of heart failure in children and young people is post-rheumatic valvulopathies. (2) This predominantly, later in life leads to heart valves damage with mitral valve being the most common followed by aortic valve. Standard aortic

valve replacement (SAVR) is the classic commonly used approach for aortic valve surgery and is performed through a median sternotomy with cardiopulmonary bypass with excellent outcomes. (3)

Because of the evolving disease trend and the anticipated rise in healthcare burden for patient who undergo heart valve surgery, a well-established after-care service is needed to look after the patient's post-surgical issues. Physical and psychological problems, as well as the difficulty in getting to work, are among them. Post-surgical complications like physical, mental or social might delay the recovery process and negatively impact health related quality of life leading to increased risk of mortality and morbidity, re-admission and overall increase healthcare cost. (4)

PATIENT INFORMATION –

A 26 year old male **studentname** in medicine OPD with complain of breathlessness on exertion (New York heart association grade II) which was on and off in course and dizziness. It was gradual in onset and progressive in nature. Dyspnea aggravates while performing any physical activity which results in fatigue and palpitations and relieved at rest. He was then underwent various investigations including Chest X-ray, electrocardiography and Echocardiography. Patient diagnosed with RHD with severe Aortic stenosis with mild tricuspid regurgitation. So patient was advice admission in **Cardiovascular and thoracic surgery** (CVTS) unit for Aortic valve replacement surgery. All routine investigation and monitoring was done then he was operated on 14/05/2021 for Aortic valve replacement surgery using TTK CH 25 prosthetic valve. On post-operative day (POD) 1, patient reported with complaint of pain at incision site, cough and difficulty breathing for which he refer for Physiotherapy.

Comment [a3]: s.m.

Comment [a4]: Cardiovascular and Thoracic Surgery

CLINICAL FINDING -

Patient was visited by physiotherapist on POD 1, the patient was conscious, cooperative, and well oriented to time, place, and person. On inspection he was on 4L O₂/min via nasal prongs, central line, peripheral line and mid sternal drain was in situ. On anterior aspect of the chest median sternotomy incision dressing is present. On systemic cardiovascular examination pulse rate was 119 beats/min with regular rate and rhythm, blood pressure - 121/82 mm Hg, on

auscultation S1 and S2 sounds heard along with click sound. On respiratory system examination, respiratory rate was 23 breaths /min with regular rhythm and diminished chest wall movement noted on the left side. On auscultation, air entry was diminished bilaterally in lower zones and occasional crepitations were present.

Comment [a5]: S₁ and S₂

Comment [a6]: S.M.

Timeline:

Table 1. Timeline of the patient

Date of admission:	10 /05/2021
Date of Aortic valve replacement surgery:	14/05/2021
Date of Physiotherapy Rehabilitation:	15/05/2021
Date of discharge:	28/05/2021
Date of follow up:	20/06/2021

DIAGNOSTIC ASSESSMENT –

The routine blood reports and urine examination did not reveal any abnormality. Pre-operative echocardiography revealed severe aortic stenosis, mild tricuspid regurgitation secondary to rheumatic heart disease. Intra operative findings revealed severe calcified aortic valve leaflets and mild tricuspid regurgitation. Post-operative posterior-anterior view Chest X-ray shows cardiomegaly, sternal sutures, and prosthetic heart valve. (Fig: 1)



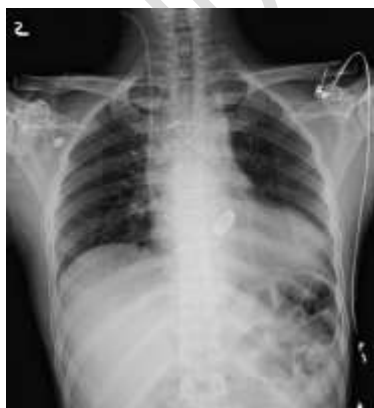

Fig 1: Post-operative posterior-anterior view Chest X-ray shows cardiomegaly, sternal sutures, and prosthetic heart valve noted.

THERAPEUTIC INTERVENTION –

Post operatively physiotherapy sessions were commenced twice a day with each session of 20 to 30 minutes along with medical management. Physical therapy intervention follow-up assessments were focused on the patient's stated impairments and functional limits. The in-patient, individually tailored cardiac rehabilitation regimen begins in the hospital and continues in a supervised setting after discharge, eventually moving to a home-based programme. Evaluation and patient education was done. Patient was introduced to in patient cardiac rehabilitation and role of physical therapy and importance of adherence to exercise regime.

On POD 1 to 3, Patient was on 4 liter oxygen via face mask on CVTS ICU, nebulization followed by chest physiotherapy in modified postural drainage position was given for airway clearance. Posture training, splinted coughing, deep breathing exercises along with in bed mobility exercises were given with proper sternal precautions. Incentive spirometer initiated with 3 to 4 times a day and he was able to perform up to 600 cc with less than 1 second hold. Sitting was practiced by the patient for 15-30 minutes for 2-4 times a day. Leg exercises, reclining upright chair and limited ADLs were performed.

On POD 4, Patient was shifted to CVTS ward and he was maintaining saturation on room air. Edge of bed standing and walking initiated with minimal assistance along with previous exercises with increased repetitions was done. On POD 6 ambulation along the hallway upto 5 minutes as tolerated by the patient for 3-4 times a day was done with regular vitals monitoring. Standing leg exercises. On POD 8 and 9, patient was able to practice independent ambulation in hallway. Teaching the patient use of Borg's scale for perceived exertion and appropriate parameters with activity was done. Monitoring of vitals in sitting and standing prior to activity, immediately following activity and 5mins after activity was continued.

Hall ambulation was practiced for 10 minutes for 3-4 times a day on POD 10 to 14 along with previous exercises. Patient was able to perform incentive spirometer more than 900 cc Standing trunk and arm exercises and thoracic mobility exercises and stair climbing was

initiated. Patient was educated about wound cleaning and dressing along with sternal precautions. He was trained about home exercise program and monitoring of vitals and symptom recognition and appropriate activity guidelines. Along with this he was provided with written information on outpatient cardiac rehabilitation and home exercise program.

Refer for Physiotherapy on POD 1 [Cardiac rehabilitation Phase 1]



POD 1-3: Patient was on 4 litre oxygen via face mask on CVTS ICU, nebulisation followed by chest physiotherapy, posture training, splinted coughing, deep breathing exercises with in-bed exercises were given.



POD 4-7: Patient shifted to CVTS ward and maintaining saturation on room air. Incentive spirometry, standing and walking initiated along with previous exercises.



POD 8-14: Supervised graded mobilisation training along with gait training, ADL training was performed.



Patient got discharged with complete instruction for home exercise program and was monitored over a telephonic conversation. Advised for follow up after one month to Cardiac Rehabilitation OPD

Follow up and outcome:

At the end of 2 weeks of cardiac rehabilitation, the patient was able to perform all activities of daily living and doesn't complain of any pain or breathlessness. Follow up after 2 weeks he was well motivated and was willing to continue physiotherapy. He visited the Physiotherapy OPD frequently and was introduced to a home exercise program.

Table 2. shows outcome measures:

Outcome measures	Pre-Rehabilitation	At the time of discharge	Follow up
New York Heart Association Functional Classification grade	Grade IV	Grade II	Grade I
Spirometric measurement	600cc	1200cc	1200cc
Kansas City Cardiomyopathy Questionnaire (KCCQ).	28 (Poor to fair)	67 (fair to good)	82 (good to excellent)

Discussion:

Rheumatic heart disease causing symptoms either pre-operatively or post-operatively adversely decline patient's quality of life irrespective of choice of treatment either repair or replacement. The clinical guideline for such patients emphasizing the importance of rehabilitation post valvular operation is still rare. (5,6)The goal of cardiac rehabilitation is to improve an individual's exercise capacity, exercise efficiency, exercise tolerance, self-management, and improve quality of life. In the aspect of rehabilitation, we started phase-1 Cardiac rehabilitation on POD 1 in the hospital and continue after discharge in a supervised setting eventually transitioning to a home-based program along with follow up every 2 weeks. (7)

This case study is mainly focused on early rehabilitation and the prevention of complications. In this case, our management focused in line with the previous studies which states that cardiac rehabilitation increases exercise capacity and quality of life, and facilitates return to work, with minimal risk of significant adverse effects. Initiation of early physiotherapy post-operatively soon led to improvement in the patient's activities of daily

Comment [a7]: S.m.

living. (8,9) Several studies on this aspect are reflected including Evaluation of functional capacity post valvular operation also shows positive changes in ejection fraction and decline of New York Heart Association dyspnea grades. (9, 10)Cardiac rehabilitation is a tried-and-true treatment for people who have had heart surgery. The current single case study adds to the existing evidence on the efficacy of cardiac rehabilitation in improving the patient's overall condition post Aortic valve replacement in young adult. Outcome measures revealed an improvement in the patient's overall quality of life as well as lung capacity. Thus, tailored phase I cardiac rehabilitation can be used effectively in patients who have had aortic valve replacement surgeries.

Comment [a8]: S.m

Conclusion:

This case report aims to highlight the significance of prompt diagnosis; treatment and most importantly rehabilitation to get the patient back to his functional state. A scheduled exercise program benefits the patient and also minimizes complications after surgery.

Informed consent: A proper informed consent was taken from the patient prior.

Reference

1. Rheumatic Heart Disease [Internet]. [cited 2021 Mar 26]. Available from: <https://www.who.int/news-room/fact-sheets/detail/rheumatic-heart-disease>
2. Sharma P, Shakya U, Kc S, Shrestha M. Clinical Profile and Management in Children with Rheumatic Heart Disease in a Tertiary Cardiac Care Center of Nepal. *Nepalese Heart Journal*. 2016 Aug 27;13(2):33–6.
3. Spadaccio C, Alkhamees K, Al-Attar N. Recent advances in aortic valve replacement. *F1000Res*. 2019 Jul 22;8:F1000 Faculty Rev-1159.
4. Sibilitz KL, Berg SK, Tang LH, Risom SS, Gluud C, Lindschou J, et al. Exercise- based cardiac rehabilitation for adults after heart valve surgery. *Cochrane Database of Systematic Reviews* [Internet]. 2016 [cited 2021 Mar 26];(3). Available from: <https://www.readcube.com/articles/10.1002%2F14651858.CD010876.pub2>
5. Rehabilitation Program in a Patient Undergoing Mitral and Aortic Valve Replacement Surgery | Rio | ACI (ActaCardiologiaIndonesiana) [Internet]. [cited 2021 Mar 21]. Available from: <https://jurnal.ugm.ac.id/jaci/article/view/29759/17850>
6. ViewSpecialArticleDetail [Internet]. [cited 2021 Mar 26]. Available from: <http://www.ijpronline.com/ViewSpecialArticleDetail.aspx?ID=321>
7. Yadav V, Naqvi WM, Burhani T. Pandemics and physiotherapy: An overview of the role of the physiotherapists in restoring functions and quality of life. *International Journal of Research in Pharmaceutical Sciences* [Internet]. 2020 Jan 1 [cited 2021 Jun 14];11(Special Issue 1). Available from:

<https://covid19.elsevierpure.com/en/publications/pandemics-and-physiotherapy-an-overview-of-the-role-of-the-physio>

8. Kiel MK. Cardiac Rehabilitation After Heart Valve Surgery. *PM&R*. 2011 Oct;3(10):962–7.
9. Cureus | Kinesiophobia in a Patient With Postoperative Midshaft Fracture: A Case Report of Its Impact on Rehabilitation in a 16-Year-Old Girl [Internet]. [cited 2021 Mar 26]. Available from: <https://www.cureus.com/articles/42869-kinesiophobia-in-a-patient-with-postoperative-midshaft-fracture-a-case-report-of-its-impact-on-rehabilitation-in-a-16-year-old-girl>
10. Effect of comprehensive cardiac rehabilitation after heart valve surgery (CopenHeartVR): study protocol for a randomised clinical trial | *Trials* | Full Text [Internet]. [cited 2021 Mar 21]. Available from: <https://trialsjournal.biomedcentral.com/articles/10.1186/1745-6215-14-104>

UNDER PEER REVIEW