

## **Original Research Article**

### **All variants of lichen planus are triggering factors for squamous cell carcinoma**

**Comment [m1]:**

Title:  
A possible new triggering factors for squamous cell carcinoma (SCC): All variants of lichen planus.

#### **Abstract**

##### **Background:**

Lichen planus is common dermatological disorder where oral lichen planus is the most commonly incriminated to have the possible risk to change into squamous cell carcinoma.

##### **Objective:**

To recognize squamous cell carcinoma as a possible complication of all variants of lichen planus and to increase dermatologists' awareness about this complication.

##### **Patients and methods:**

All patients with lichen planus who developed squamous cell carcinoma during the period from July 2012 –July 2021 were collected and included in this case series descriptive observational study. Full history and clinical, systemic and cutaneous, examination were performed. Lymph nodes were inspected and palpated and biopsy was carried out to confirm diagnosis.

##### **Results:**

The data of eight patients were evaluated with 5 (62.5%) males and 3 (37.5%) females, and their ages at presentation was ranged from 45-71 years with mean  $58.3 \pm 8.3$  years. All patients were suffering from squamous cell carcinoma complicating previously diagnosed lichen planus during nine years' time period. The variants of lichen planus that observed in the present study were as follow: 3 (37.5%) classic lichen planus, 2 (25%) oral lichen planus, 2 (25%) lichen planus actinicus and one(12.5%) with hypertrophic lichen planus. Also this study revealed that the sites of squamous cell carcinoma were observed in oral in 5 (62.5%) patients, nose in 1 (12.5%)patient, penis in 1(12.5%) patient, and dorsal foot in1 (12.5%)patient

##### **Conclusion:**

Squamous cell carcinoma as a complication of lichen planus in its mucosal and cutaneous variant is a rare and non-documented issue but according to daily clinical practice, it can present and can complicate all variants of lichen planus on contrary to previous reports where the main

site was oral cavity. This observation should be kept in mind while evaluate longstanding non healed or poorly responding lesions of all varieties of lichen planus.

**Comment [m2]:** Please, distribute your text evenly between the margins.

**Keywords:** oral lichen planus, classic lichen planus, actinic lichen planus, hypertrophic lichen planus, squamous cell carcinoma.

**Comment [m3]:** Please, justify your text & edges.

**Comment [m4]:** Is this keyword? Please, choose at least more effective 3 words to get more citations.

### Introduction:

Lichen planus(LP) is a relatively common, chronic, inflammatory, idiopathic dermatosis of the skin, nail, hair and mucous membrane including oral and genital mucosa. Although its rare, esophageal and conjunctival lichen planus had also been reported [1]. The worldwide prevalence of LP is estimated to be in the range of 0.22% to 5% . It usually affects middle-aged adults with slight female predominance in some reports [2]. The etiology of LP remains not clarified and several hypotheses had been suggested, including genetic, infective and autoimmune factors . The disease is thought to be the result of a cell-mediated reaction [3].

Although many factors had been proposed as potential trigger to the development of LP ,none of these factors had been confirmed [4]. An association between hepatitis C virus infection and lichen planus had also been reported [2,4].

**Comment [m5]:** Please mention more about that relation.... Reallily v. important.

Lichen planus can be divided into cutaneous and mucosal disease. Furthermore, cutaneous lichen planus can be subdivided into many variants including the classic (papular) LP which usually characterized by pruritic, purplish, flat-topped, papules and plaques with a whitish streak on its surface called Wickhams striae [5]. The hypertrophic LP presented as intensely pruritic, thick hyperkeratotic purplish or reddish plaques and nodules observed primarily on the shins or dorsal feet [6]. Actinic LP primarily affects young adults and older children in spring and early summer presented as a dark brown hyperpigmented patches affecting the face particularly the cheeks, nose, and around the eye brows with mild to severe itching aggravated by sun light [7,8]. The other variants of cutaneous LP include annular, linear, atrophic, follicular, LP pigmentosus and LP pigmentosus-inversus [5].

In the mucosal LP ,oral LP is the most common form with risk of malignant transformation in 0.4-3.7% of cases [9]. It has more chronic course and commonly affecting females. The buccal mucosa, tongue, and gingiva is the commonly affected sites .Oral LP is sub classified into six variants: reticular, papular, plaque, atrophic, erosive, and bullous with reticular variant is the most common type [4]. The other mucosal sites that can be involved by LP is the vulvovaginal area and rarely the esophagus, larynx, and conjunctiva [5].

Development of squamous cell carcinoma(SCC) on cutaneous LP is rare with estimated incidence between 0.4% and 1.74% .It developed mostly on the lower legs in hypertrophic or verrucous LP lesions [10].

Although the malignancy potential of oral LP lesions has been a subject of debate [5]. An increased incidence of oral SCC had been reported in oral LP patients, particularly those with erosive lesions, and should be followed regularly [11].

So the aim of the present study to recognize the SCC as a possible, although rare, complication of all variant of LP and to increase dermatologists awareness about this complication.

**Comment [m6]:** Please clarify your study purposes or re-write it.

### Patients and methods:

In this case series descriptive observational study where eight patients who was previously diagnosed with many variants of LP who developed SCC on various body regions were enrolled during the period from July 2012 – July 2021 . Oral consent was obtained from each patient after explanation of the nature of the study. Close-up photographs were taken at the same place with constant distance and illumination. A full history with regard to the duration and progression of disease, cutaneous and systemic associated diseases, smoking, alcohol drink and treatment history was obtained.

Complete cutaneous examination for any skin lesions was done in each patients. The mouth and genital mucosae were carefully examined. Careful inspection of oral mucosal site including tongue, buccal mucosa and palate for any persistent non healed lesions were performed. The draining lymph nodes were also inspected and palpated. Biopsy was done in each case to confirm the diagnosis.

### Statistical analysis

Statistical package for social science (SPSS) version 23 was used for data input and analysis. Data were statistically described in terms of mean, frequencies (no.of cases), standard deviation (SD), male to female ratio and percentage (%).

**Comment [m7]:** Not enough? Please give a enough description about your S. analysis

### Results:

Eight patients, 5 (62.5%) males and 3 (37.5%) females, suffering from SCC complicating previously diagnosed LP patients during nine years' time period were enrolled in the present study. Their age at presentation was ranged from 45-71 years with mean 58.3±8.3 years. The mean duration of LP in the affected patients was 11 years.

The variants of LP observed in the present study were as follow: 3 (37.5%) classic lichen planus , 2 (25%)oral LP, 2 (25%)LP actinicus and one(12.5%)with hypertrophic LP. The variants of LP in correlation with patients' demographic features and diagnosed squamous cell carcinoma were shown in table (1).

Oral SCC was observed in 5 (62.5%) of patients (Figure 1, 2),of them, 2 patients previously diagnosed with predominantly oral LP and 2 patients had classic LP affecting oral mucosa with typical LP lesions on the skin (Figure 3 A) and the fifth patients had actinic lesions affecting forehead, bilateral cheeks, nose and lip. Biopsy of the lesions showed hydropic degeneration of the basal layer, with sever epithelial atypia and dysplasia(Figure 3 B). The oral mucosal sites affected by SCC in relation to the no. and gender of the patients were illustrated in table (2).The lip was the commonly affected site in 2 (40%) oral LP patient. In all 5 patients, the lesion starts as asymptomatic small, slowly growing plaques or nodules that were underestimated by the patient trying only over the counter medications, until they became interfering with mouth function, with bleeding and pain in many patients, then the patients seek medical professional help.

The variants of oral LP in the presented patients were erosive in 3 patients, plaque in 1 patient, and reticular type in one.

One (12.5%) old aged female with light skin and history of chronic sun exposure presented with slowly growing non healed erosion of the nose on chronic patch of actinic LP with no response to different treatment approaches given the diagnosis of SCC in this patient.

One (12.5%) patient with history of classic LP involving the glans penis for long duration presents with long history of slowly progressive verrucous penile plaque with later erosion and ulceration. The diagnosis of penile SCC was finally documented (Figure 4).

One (12.5%) patient who was previously diagnosed with hypertrophic LP for 11 years duration, presented with slowly growing, verrucous plaques and nodules on the dorsum of the right foot, ulceration with pain developed later in the course of disease. Biopsy of the lesion showed epidermal hyperplasia, hyper orthokeratosis with squamous proliferation, a finding consistent with diagnosis of SCC (Figure 5.A,B).

**Table (1).** The variants of lichen planus in correlation with patient demographic features and diagnosed squamous cell carcinoma (SCC).

Comment [m8]: GOOD

Variant of lichen planus	No. of patients (%)	SCC and patient characteristics			
		Primary site involved	No. (%)	Gender	
				Male	Female
Classic lichen planus	3(37.5%)	- Oral SCC	2(25%)	1	1
		- Penile SCC	1(12.5%)	1	
Oral lichen planus	2(25%)	Oral SCC	2(25%)	1	1
Actinic lichen planus	2(25%)	- SCC of the nose	1(12.5%)		1
		Oral SCC of the lip	1(12.5%)	1	
Hypertrophic lichen planus	1 (12.5%)	SCC of the dorsum of the right foot	1(12.5%)	1	
Total	8 (100%)		8(100%)	5(62.5%)	3(37.5%)

**Table (2):** Lichen planus squamous cell carcinoma of oral mucosal sites.

<b>Patients</b>	<b>Gender</b>	<b>Extra oral</b>	<b>Primary location for oral squamous cell carcinoma</b>
1	Male	Actinic lesions	Lip
2	Female	None	Lip
3	Male	None	Buccal
4	Male	Skin ,Genital	Tongue
5	Female	Skin	Floor of the mouth



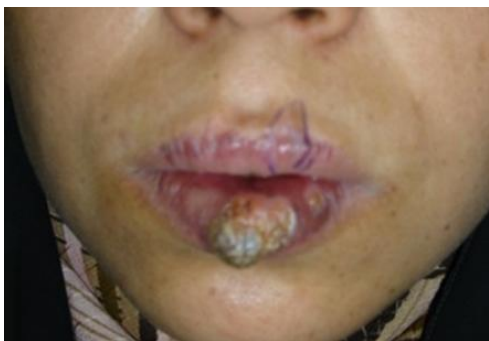

Figure (1): showing slowly growing large nodular crusted and verrucous lesion on the lower lip in 45 years old female.



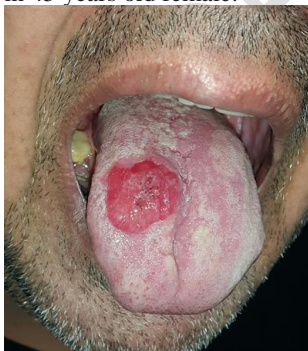

Figure (2): showing longstanding mildly painful with minimal bleeding hypertrophied erythematous lesion of the dorsum of tongue with poor response to different topically applied medicine.

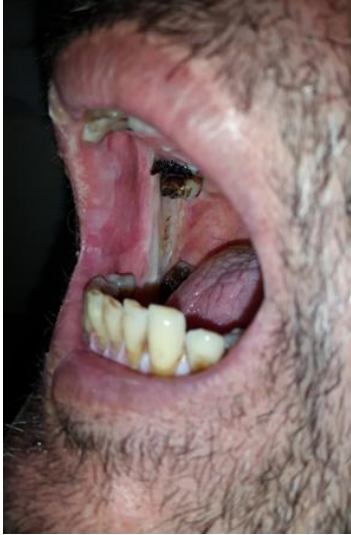

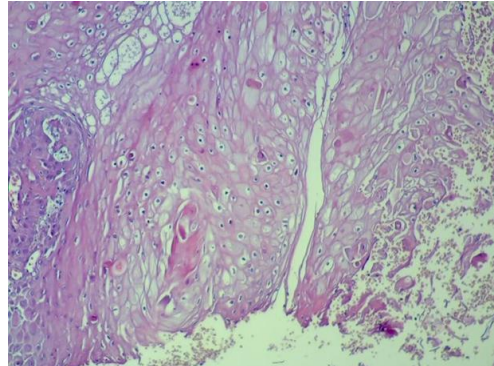

Figure (3. A&B): A. Showing leukoplakic plaque with erosion on buccal mucosa and lip. B. Showing hydropic degeneration of the basal layer, with sever epithelial atypia and dysplasia.

**Comment [m9]:** Please, put another photomicrographs for 20x and 40x to show histopathological changes clearly.



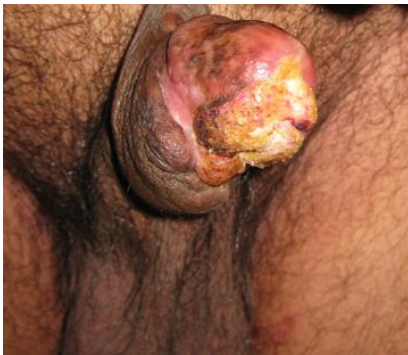

Figure (4): showing longstanding verrucous lesion on the glans penis in 57 years old patient with classic lichen planus.

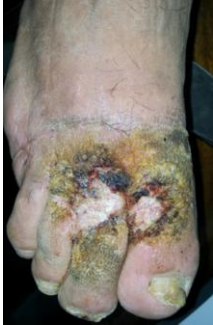

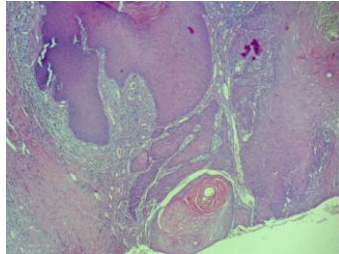

Figure (5.A&B): A. Showing large hypertrophied verrucous lesion with ulceration and bleeding upon walking in patient with hypertrophic lichen planus.  
B. showing epidermal hyperplasia, hyper-orthokeratosis with squamous proliferation , a finding consistent with diagnosis of squamous cell carcinoma in patient with hypertrophic lichen planus.

#### Discussion:

Lichen planus (LP) is an idiopathic dermatosis with proposed immune mediated etiology with chronic course affects the skin, nails, hair, and mucosa commonly of middle-aged adults. The main forms of LP are cutaneous and mucosal lichen planus [2].

By far, although still controversial, many studies suggest increased risk of malignant transformation in patients with oral LP [11,12]. World Health Organization (WHO) defines oral LP as a "potentially malignant disorder" , and recommends close monitoring of oral LP patients [13].

While cutaneous LP does not associated with an increased risk of malignancy, still neoplastic transformation of cutaneous LP lesions can occurs very rarely and should be considered in non-healed longstanding lesions [14].

In the present study, oral LP was responsible for the majority of SCC patients as affecting 5 (62.5%) patients, 3 of them had erosive LP, this finding in agreement with other study where the oral LP particularly the erosive lesions have the higher risk for malignant transformation [5,11]. Also in the present study, the lip was the commonly affected site in 2 (40%) lichen planus patients with oral involvement in contrary to other reports where the tongue were the mostly affected site followed by buccal mucosa [12,15]. The sunny climate of Iraq all over the year and little, if any, health orientation regarding sun screen might explain in part the higher frequency of lip involvement in the present study as both can be additive factors for earlier development of SCC on the lip [16].

Lichen planus actinicus is an inflammatory disease and important etiology of facial melanosis affecting mainly female patients. The rash mainly facial in butterfly distribution . Sun exposure play a role in pathogenesis of the disease [17]. None of the available studies reported actinic LP as a cause of SCC except in one published study by Sharquie et al. where SCC of the lip had been recorded in 2 patients with actinic lichen planus which assumed by the author as to be a risk rather than causal factor and this report corroborates our observation in the present study [16]. While the patient with SCC was elderly light skinned female with prominent sign of photoaging

**Comment [m10]:** 4x magnification not enough to explain the pathological changes.

**Comment [m11]:** Please, distribute your text evenly between the margins.

**Comment [m12]:** Perfect, also you can add the Pollutants resulting from wars as a good predisposing agents.

in form of lentigines and wrinkles. The one can speculate that the SCC may be coincidental finding as both condition can be precipitated by sunlight [16,17].

Although no clear association between penile LP and penile SCC can be confirmed, it had been reported in extremely limited case reports [18,19,20,21]. As far as we know, the first reported case of SCC arising on the LP lesion of the penis presented by Leal khouri et al.in 1994 [21]. In the present study, penile SCC developed in 1 (12.5%)patient with classic LP ,a finding consistent with previous report [18,19,20,21].

Hypertrophic LP is a variant of LP with chronic course presents with itchy, hyperkeratotic, or verrucous plaques usually affects the lower extremities. The development of SCC in hypertrophic LP had been reported in few studies[22].

In the present study, 1 (12.5%)male patient developed biopsy proven SCC in longstanding lesion of hypertrophic LP on dorsum of the right foot, a finding that is in line and also can be added to other reported literature [22].

#### **Study Limitation**

Limited number of patients with only one ethnic background was the main limitation of the study.

#### **Conclusion:**

Although SCC as a complication of LP in its mucosal and cutaneous variant is a rare and non-documented issue but in daily clinical practice, it presents and can complicate all variants of LP. This observation should be kept in mind while evaluate longstanding non healed or poorly responding lesions of LP.The present study provides new information regarding the malignant potential of different variants of LP, not the oral variant only, where all variants had been associated with development of SCC either directly or with other additive factors. This finding should initiate new larger study to confirm or to abort our observation.

#### **Ethics Committee Approval**

The study followed the Declaration of Helsinki Principles and it was approved by the Ethics Committee of Fallujah Teaching Hospital (approval number 1170, date:29/7/2021).

#### **References:**

1. Le Cleach L, Chosidow O. Clinical practice. Lichen planus. N Engl J Med. 2012 ;366(8):723-32.
2. Sharquie KE, Noaimi AA, Zeena AA. Upsurge of cases of lichen planus in Iraqi population in Baghdad City with frequency of hepatitis viruses. IOSR J Dent Med Sci. 2015;14(12):78–81.
3. Bhattacharya M, Kaur I, Kumar B. Lichen planus: a clinical and epidemiological study. J Dermatol. 2000 ;27(9):576-82.
4. Olson MA, Rogers RS 3rd, Bruce AJ. Oral lichen planus. Clin Dermatol. 2016; 34(4):495-504.
5. Gorouhi F, Davari P, Fazel N. Cutaneous and mucosal lichen planus: a comprehensive review of clinical subtypes, risk factors, diagnosis, and prognosis. ScientificWorld Journal. 2014 ;2014:742826.

**Comment [m13]:** Please re-write the bibliographies according the journal styling.

6. Ankad BS, Beergouder SL. Hypertrophic lichen planus versus prurigo nodularis: a dermoscopic perspective. *Dermatol Pract Concept*. 2016;6(2):9-15.
7. Sharquie KE, Noaimi AA. Gazelle eye like facial melanosis (clinico histopathological study). *Pigmentary Disorders*. 2014; 1(2): 1-4.
8. Sharquie KE, Al-Azzawy KK. Lichenoid dermatosis. A clinical and histopathological study. *Saudi Med J*. 2002 ;23(11):1335-8.
9. Sharquie KE, Noaimi AA, and Al-Shukri MA. Melasma, Melasma-Like Lichen Planus Actinicus, and Butterfly Lichen Planus Actinicus Build up One Spectrum (Clinico-Histopathological Study). *J Cosmetic Dermatol Sci Appls*. 2015; 5:212-22.
10. Wagner G, Rose C, Sachse MM. Clinical variants of lichen planus. *J Dtsch Dermatol Ges*. 2013 ;11(4):309-19.
11. Wollina U, Krönert C, Schönlebe J, Vojvodic A, Lotti T. Giant Squamous Cell Carcinoma on Chronic Lichen Planus on the Ankle - A Case Report and Short Literature Review. *Open Access Maced J Med Sci*. 2019;7(18):3061-3063.
12. Laniosz V, Torgerson RR, Ramos-Rodriguez AJ, Ma JE, Mara KC, Weaver AL, Bruce AJ. Incidence of squamous cell carcinoma in oral lichen planus: a 25-year population-based study. *Int J Dermatol*. 2019 ;58(3):296-301.
13. Bombeccari GP, Guzzi G, Tettamanti M, Giannì AB, Baj A, Pallotti F, Spadari F. Oral lichen planus and malignant transformation: a longitudinal cohort study. *Oral Surg Oral Med Oral Pathol Oral Radiol Endod*. 2011;112(3):328-34.
14. Agha-Hosseini F, Sheykhbahaei N, SadrZadeh-Afshar MS. Evaluation of Potential Risk Factors that contribute to Malignant Transformation of Oral Lichen Planus: A Literature Review. *J Contemp Dent Pract*. 2016 1;17(8):692-701.
15. Ghosh S, Kotne S, Ananda Rao PB, Turlapati SP, Kumar Soren D. Squamous cell carcinoma developing in a cutaneous lichen planus lesion: a rare case. *Case Rep Dermatol Med*. 2014;2014:205638
16. Shirasuna K: Oral lichen planus: Malignant potential and diagnosis. *Oral Sci Int* 2014;11:1-7.
17. Sharquie KE, Al-Janabi W. Squamous cell carcinoma of lower lip: Topical podophyllin is an alternative therapy for early cases. *Am J DermatolVenereol*. 2019; 8(4): 61-65.
18. De Oliveira Leal ML, Alencar LRPJ, Santana S C, de Souza BCA, Athanazio DA. Penile squamous cell carcinoma and lichen planus. *Surg Exp Pathol*. 2020 ;3: 1.
19. Cox NH. Squamous cell carcinoma arising in lichen planus of the penis during topical cyclosporin therapy. *Clin Exp Dermatol* 1996 ;21(4):323-4.
20. Hoshi A, Usui Y, Terachi T. Penile carcinoma originating from lichen planus on glans penis. *Urology*. 2008 ;71(5):816-7.
21. Leal-Khoury S, Hruza GJ. Squamous cell carcinoma developing within lichen planus of the penis. Treatment with Mohs micrographic surgery. *J Dermatol Surg Oncol*. 1994 ;20(4):272-6.
22. Knackstedt TJ, Collins LK, Li Z, Yan S, Samie FH. Squamous Cell Carcinoma Arising in Hypertrophic Lichen Planus: A Review and Analysis of 38 Cases. *Dermatol Surg*. 2015 ;41(12):1411-8.