

Case study

INTESTINAL TYPE OF CYSTITIS GLANDULARIS – A CASE REPORT

ABSTRACT

Cystitis glandularis (CG) is an unusual proliferative disorder of the urinary bladder, which is characterized by transitional cells that have undergone glandular metaplasia. Cystitis glandularis has occasionally been proposed as a precursor of adenocarcinoma by various studies. Also, the intestinal subtype of cystitis glandularis has been described as premalignant. Here, we report a case of 37 year old female presenting with hematuria and acute retention of urine with cystoscopy revealing a pedunculated growth arising from the anterior wall of the bladder. Transurethral resection of the bladder tumour was performed and histopathology suggested cystitis glandularis with intestinal metaplasia.

Immunohistochemical study was done using CDX2 and CK20 which showed nuclear and cytoplasmic positivity respectively and hence the diagnosis was confirmed.

INTRODUCTION

In 1761, Morgagni first described cystitis glandularis as a benign proliferative disorder of the bladder for which the pathogenesis was thought to be either congenital due to partial origin of the bladder from embryonal cloaca or due to longstanding irritation causing metaplasia of the urothelium(1).

Two types of cystitis glandularis have been identified on microscopy - the usual type and intestinal type. Cystitis glandularis of intestinal type is a relatively rare condition and has often been misdiagnosed as bladder tumour (1). With similar clinical features as other bladder tumours, It has an unclear pathogenesis and its role as a precursor of adenocarcinoma has long been debated.

Therefore we report a case of Intestinal type of Cystitis Glandularis in a 37 year old female patient.

CLINICAL DETAILS

37 year old female patient presented with acute retention of urine . She also gave a history of total painless hematuria associated with passing of clots since 2 weeks. Microscopic examination of urine revealed presence of plenty of RBCs/HPF. Patient is a known case of Type 2 Diabetes mellitus on treatment with oral hypoglycaemic drugs. Other lab investigations like CBC and RFT were within normal limits.

Helical CECT study of urinary bladder showed an enhancing soft tissue density lesion arising from antero-lateral wall of urinary bladder measuring 3.0x1.1 cm with associated focal wall thickening and minimal peri-vesical fat stranding.

Cystoscopy was performed which revealed a 2x2cm pedunculated growth on the anterior wall suggestive of inflammatory or neoplastic aetiology. The rest of the mucosa had catheter related cystitis changes. Transurethral resection of the bladder tumour was done.

GROSS AND MICROSCOPIC FEATURES

On gross examination there were two grey white irregular, mamillated soft tissue masses larger one measuring 1x1x0.5cm and the other one measuring less than 1cc. Cut section was fleshy. (Figure-1).



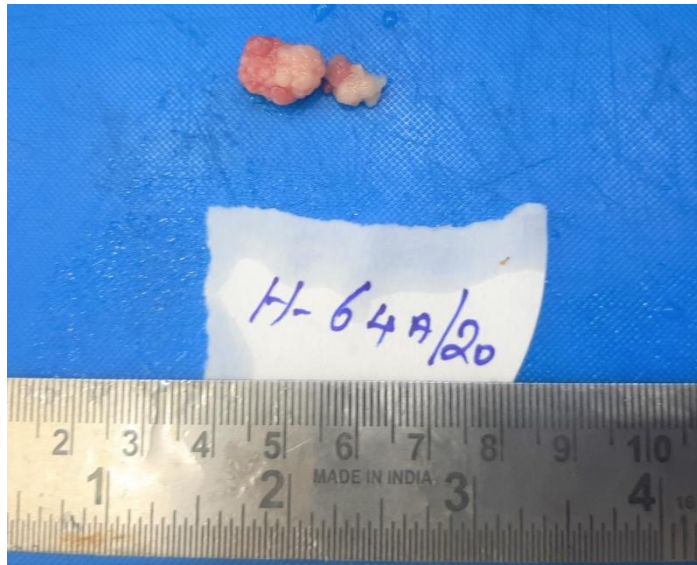

Figure-1: E/S showing two irregular soft tissue masses

Microscopy showed a polypoidal lesion lined by transitional epithelium with underlying lamina propria showing glandular and cystic spaces lined by basal urothelial cells with superficial layer of vacuolated tall columnar cells interspersed with occasional goblet cells. Some of the cystic glands showed central mucin collection. Sub epithelial stroma showed marked oedema with scattered lymphoplasmacytic infiltrate (Figure 2,3).

PAS stain showed positivity in luminal secretions and tall columnar cells (Figure 4 and 5).

A diagnosis of Cystitis glandularis of intestinal type was made on histopathological examination.

Immunohistochemical study was done using CDX2 and CK20 which showed nuclear and cytoplasmic positivity respectively and hence the diagnosis was confirmed (Figure 6,7).

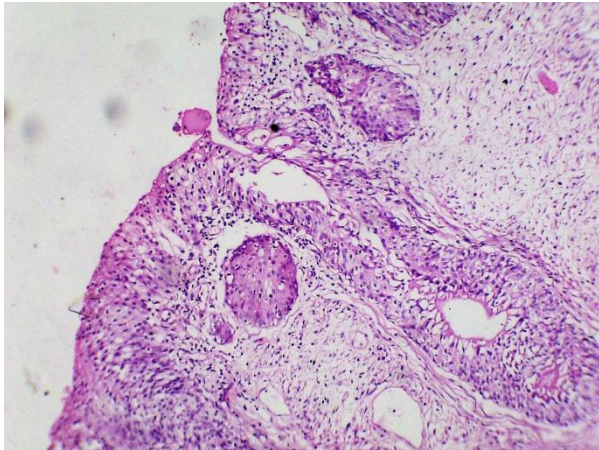

Figure-2: H & E, 4X showing glandular spaces lined by goblet cells in continuity with superficial epithelium

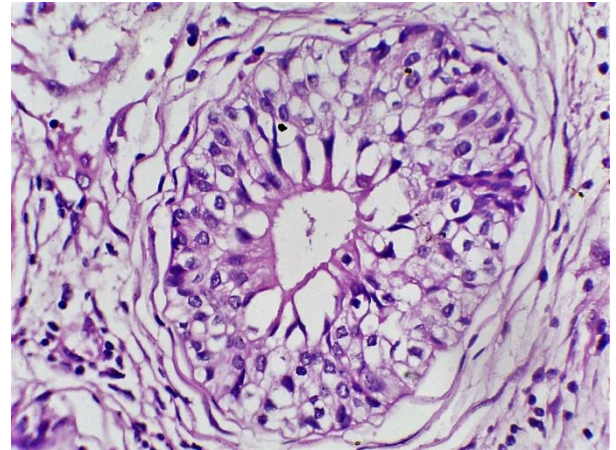

Figure-3: H & E, 10X showing glands lined by basal urothelial cells with inner tall columnar cells with goblet cell metaplasia

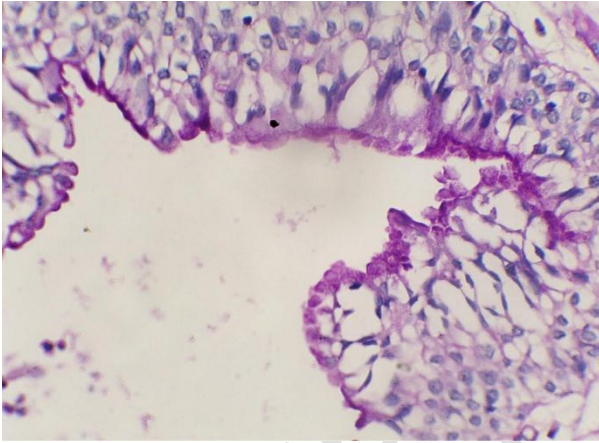

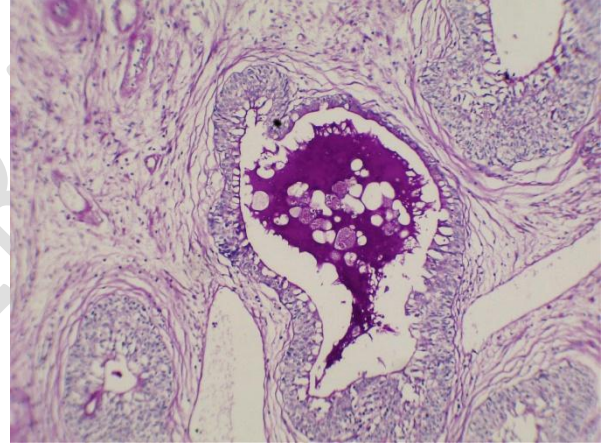

Figure-4 and 5 : H & E, 40X and 10X showing PAS positivity in goblet cells and luminal secretions

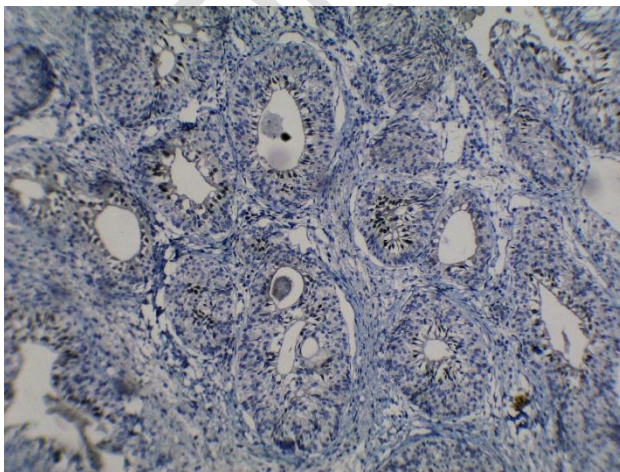

Figure- 6 : 10x showing nuclear positivity for CdX2

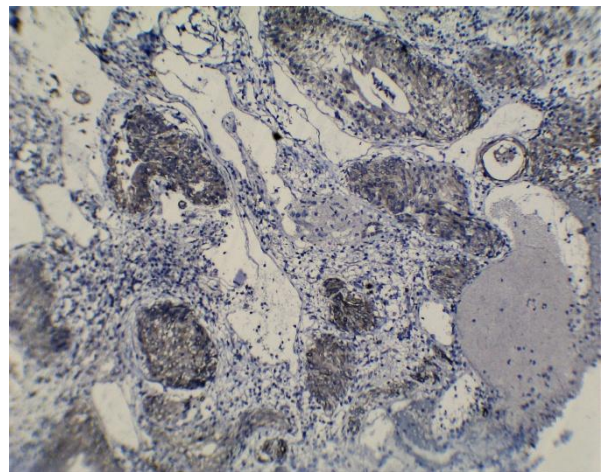

Figure- 7 : 10x showing cytoplasmic positivity for CK20

DISCUSSION

Cystitis glandularis is a rare tumour which shows a male preponderance, with peak incidence in the age of 50 years(1). However, our patient is a female who presented at the age of 37 years.

Even though patients are usually asymptomatic, some may present clinically with dysuria, urgency and frequency which are symptoms arising from bladder irritation and also haematuria or abdominal pain (2). Our patient also presented with haematuria and acute retention of urine.

Two subtypes of cystitis glandularis are recognised with distinct morphology(2). The first type i.e. the typical type is characterised by glands lined by inner columnar or cuboidal epithelium with overlying layers of urothelial epithelium. The second type i.e. the intestinal type, also referred to as cystitis glandularis with intestinal metaplasia is characterised by glands lined with mucinous columnar epithelium with basally located nuclei and frequent goblet cells (2). Cystitis glandularis of intestinal type appears to be much less common than the typical type (2).

In the urinary bladder, intestinal type of cystitis glandularis has been proposed to be a precursor lesion of adenocarcinoma(3). Also, florid cystitis glandularis of intestinal type may sometimes resemble adenocarcinoma. (3)

Clinically and radiologically, it is difficult to differentiate cystitis glandularis from other tumorous conditions, especially when they manifest as a mass or polypoid like lesion which mimics a neoplasm(2,4) such as in our case.

Hence, evaluation of the histological features and correct categorization of such lesions is necessary to differentiate it from adenocarcinoma of the bladder (4).

The main differential diagnosis is low grade adenocarcinoma of the urinary bladder. Intestinal type of cystitis glandularis especially when extensive may present as exophytic masses and mimic well differentiated adenocarcinoma (4). Another differential diagnosis is endocervicosis of urinary bladder which is a benign glandular lesion seen in urinary bladder of women in reproductive age group (4). Haphazard proliferation of irregularly shaped endocervical type mucinous glands is seen in the bladder wall in endocervicosis.

Intestinal metaplasia is characterized by reactivity for CDX2 and CK20, a reflection of the regulatory role of CDX2 in intestinal differentiation and the frequent expression of CK20 by intestinal-type tissue. Cystitis glandularis with intestinal metaplasia shows nuclear staining for CDX2, but is not characteristic of typical cystitis glandularis. Absence of CK7 and expression of CK20 typifies most cases of intestinal metaplasia.

CDX2 has a critical role in regulating intestinal metaplasia in cystitis glandularis. It is a homeobox gene that encodes an intestine-specific transcription factor, expressed in the nuclei of epithelial cells throughout the intestine(5). CDX2, a master regulator of intestinal

phenotype, was shown to play a tumor-suppressive role in colon cancer. However, it was reported to be expressed in nearly all gastric intestinal metaplasia. (6)

Expression of CK20 is present in majority of cases of cystitis glandularis with intestinal metaplasia. CK20 is one of the cytoskeletal-associated intermediate filaments and its immunohistochemical expression has been reported in gastrointestinal epithelium, as well as in superficial urothelium, and to a lesser extent, intermediate urothelium and is also regarded as a useful marker in the diagnosis of metastatic urothelial carcinomas (7).

In our case, immunohistochemical study was done using CDX2 and CK20 which showed nuclear and cytoplasmic positivity respectively and hence the diagnosis of cystitis glandularis with intestinal metaplasia was confirmed.

Transurethral resection of the mass is the treatment of choice in cystitis glandularis however, the disease has a tendency to recur (2).

CONCLUSION

Cystitis Glandularis of intestinal type is a very rare proliferative disorder of the urinary bladder which can mimic a neoplasm and appears to represent a different part of the metaplastic spectrum, with morphologic and immunohistochemical characteristics that are markedly different from those of typical cystitis glandularis.

Florid cystitis glandularis of intestinal type may at times resemble adenocarcinoma, and intestinal metaplasia is a risk factor and a putative precursor of adenocarcinoma. Hence, proper evaluation of the histological features and immunohistochemical studies of cystitis glandularis, especially intestinal type helps in correct categorization of this lesion.

Due to similarities in their pathogenesis and the increased occurrence of adenocarcinoma in patients with cystitis glandularis, it is recommended to have a close follow up of the patients as cystitis glandularis may be a premalignant lesion

REFERENCES:

1. Sukriti, Loungani L, Roplekar PM, Mukharji S. Intestinal Type of cystitis glandularis mimicking bladder tumor- case report and review of literature. Trop J Path Micro 2017;3(1):09-12.doi: 10.17511/jopm.2017.i1.02.
2. Song YS, Jang KS, Jang SH, Min KW, Na W, Song SY, Moon HS, Lee TY, Paik SS. The Intestinal Type of Florid Cystitis Glandularis Mimics Bladder Tumor. The Korean Journal of Pathology. 2007;41:116-8.

3. Sung MT, Lopez-Beltran A, Eble JN, MacLennan GT, Tan PH, Montironi R, Jones TD, Ulbright TM, Blair JE, Cheng L. Divergent pathway of intestinal metaplasia and cystitis glandularis of the urinary bladder. *Modern pathology*. 2006 Nov;19(11):1395-401.
4. Rau AR, Kini H, Pai RR. Morphological evaluation of cystitis glandularis. *Indian Journal of Pathology and Microbiology*. 2009 Apr 1;52(2):203.
5. - Werling RW, Yaziji H, Bacchi CE, Gown AM. CDX2, a highly sensitive and specific marker of adenocarcinomas of intestinal origin: an immunohistochemical survey of 476 primary and metastatic carcinomas. *The American journal of surgical pathology*. 2003 Mar 1;27(3):303-10.
6. 6- Liu Q, Teh M, Ito K, Shah N, Ito Y, Yeoh KG. CDX2 expression is progressively decreased in human gastric intestinal metaplasia, dysplasia and cancer. *Modern Pathology*. 2007 Dec;20(12):1286-97.
7. 7- Akhtar M, Rashid S, Gashir MB, Taha NM, Al Bozom I. CK20 and CK5/6 Immunohistochemical Staining of Urothelial Neoplasms: A Perspective. *Advances in Urology*. 2020 Nov 4;2020.