

Case study

Physiotherapy Rehabilitation in Subject with Left Scapular Osteochondroma: A Case Report

Abstract

Introduction-The most prevalent benign tumour affecting the metaphysis of long bone is osteochondroma, a form of cartilaginous tumour. Solitary or multiple osteochondromas can prevail. Hereditary multiple exostosis (HME) or familial osteochondromatosis is the multiple variant, which is an autosomal dominant syndrome.

Case Presentation-A 35-year old female with right-hand dominance was referred to department of physiotherapy. On palpation small nodular swelling of marble size was present in left axilla. X-rays findings showed increased scapular mass and ribs were compressed laterally.

Discussion- The most widespread benign tumour is osteochondroma. In 3.0-6.4 percent of all instances, the scapula is implicated. The osteochondroma normally develops on the scapula's anterior aspect. The scapula osteochondroma induces pain and a grating sound when the scapula is moved. Mechanic irritation of muscle, tendon, or soft tissue, emergence of a pseudoaneurysm or bursa, fracture, or malignant transformation are all causes of symptoms.

Conclusions-Osteochondroma is a common benign tumor. Management of osteochondroma is important to improve the quality of life. Physiotherapy plays an important role in managing Scapular osteochondroma.

Key words – Scapular, Osteochondroma, Sub pectoral approach, soft tissue reconstruction, Physiotherapy.

Introduction-

The most prevalent benign tumour affecting the metaphysis of long bone is osteochondroma, a form of cartilaginous tumour(1). Solitary or multiple osteochondromas can prevail(2). Hereditary multiple exostosis (HME) or familial osteochondromatosis is the multiple variant, which is an autosomal dominant syndrome(3). The knee, proximal aspect of humerus, and pelvis are the most frequent sites for osteochondromatous tumours, whereas the scapular region is only infrequently concerned(1). Exostosis is another term for osteochondroma(35-46%)(4). It usually strikes between second and third decade (10-30 years), affects both the genders equally, and only rarely manifests as symptoms following the skeletal maturation(5). Scapular osteochondroma cause symptoms as a result of pressure directly on the overlying anatomic structures or indirectly as a result of bursitis which is reactive ,(6) with the prior one inducing snapping scapular syndrome and a limitation in scapular range(7). Bone deformities, fractures, formation of bursa including or excluding bursitis, vascular impairment, symptoms associated with neurological impairments and malignant transformation are all usually occurring complications accompanied with osteochondroma(3). Scapulohumeral rhythm is affected.

Osteochondromas that are situated dorsally can cause discomfort when lying supine, whereas those that are located laterally potentially elicit subacromial impingement syndrome(6). Most commonly tumours occurs on scapular ventral aspect, about 63%(6)(7). Osteochondromas are typically asymptomatic and uncomplicated, but they require surgical resection to be treated(1). Following resection, the rate of recurrence is minimal(5). The case presented in this report is of left scapular osteochondroma with left upper back pain and swelling over left axilla. Physiotherapy plays crucial role in increasing ROM, vital capacity and pain reduction.

Case Presentation-

A 35-year old female with right-hand dominance was referred to department of physiotherapy. The patient stated that she was apparently alright 1 month back when she started complaining of pain in left axillary region with painful movement of left shoulder. She noticed a small nodular swelling in left axilla which was initially the size of a marble and has not progressed over a period of 1 month and is of same size at present. Swelling was

associated with pain while carrying out shoulder movement. Patient also complains of deformity in back left side since birth. No history of loss of weight, or loss of appetite.

Patient had initially visited a homeopathic practitioner and was managed conservatively. Patient then visited a private hospital and was advised surgical management but patient was not willing then and patient went to AVBRH for definitive management. No associated illness was seen. Patient had history of deformity over upper back since birth for which she did not seek any medical advice. Patient had similar family history of swelling over knee and wrist of her father, uncle, and cousin siblings.

Clinical findings-

After taking consent from the patient, her examination was done. On palpation small nodular swelling of marble size was present in left axilla. X-rays findings showed increased scapular mass and ribs were compressed laterally (figure 1,2,3). There was no rise in local temperature. On examination, chest expansion was mildly decreased. Range of motion assessment was done by goniometer (Table no.1). Severe pain was present in left shoulder and axillary region.



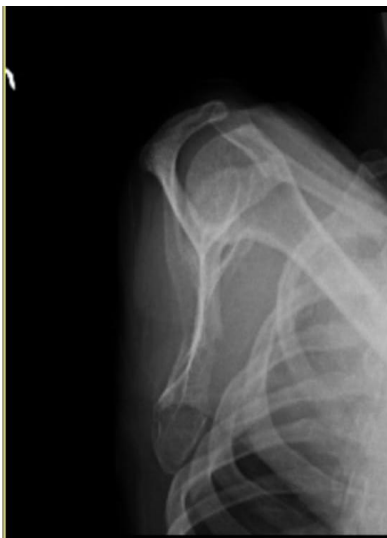

FIGURE 1:-X-ray of scapula



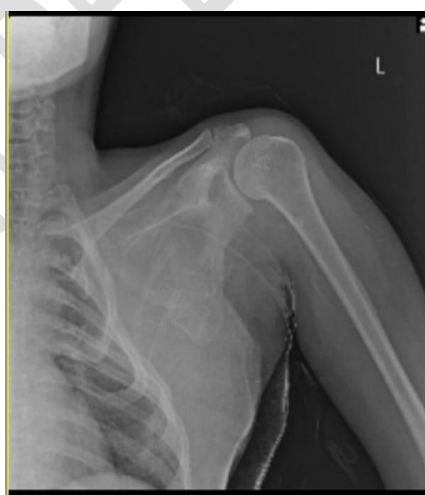

FIGURE 2:- X-ray of scapula (anterior-posterior view) scapular mass is enlarged. Ribs are seen compressed.



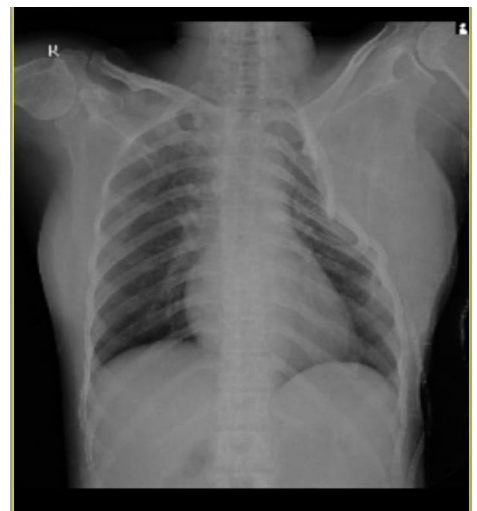

FIGURE 3:- X-ray of scapula (anterior-posterior view left side)scapular mass is enlarged. Ribs are seen compressed.

Action	Active ROM	Passive ROM
Shoulder flexion	0-70 ⁰	0-70 ⁰
Shoulder abduction	0-70 ⁰	0-70 ⁰

TABLE 1:- Assessment of ROM of joint on first day of rehabilitation.

Therapeutic Intervention-

Phase 1(0-2 weeks)

The primary goal of physiotherapy management is to maintain the mobility.

To maintain the range of motion, active exercises were given for distal joints for initial one week. In second week range of motion exercises were given for shoulder including shoulder flexion, extension, abduction and adduction. Isometric exercises for deltoid and biceps were given 10 repetition with 10 seconds of hold 3 times a day. Breathing exercises were given. Breathing exercises included Thoracic expansion exercises were given with 7 repetition 3 times a day

Phase 2 (3-4 weeks)

In phase 2 the goal was to maintain the goals achieved in phase one and to increase upper limb strength as well as of scapular muscles.

To increase upper limb muscle strength , resistance band exercises were given starting with yellow resistance band and progressing to red resistance band strengthening exercises included shoulder flexors strengthening, extensions abductors and adductors. 10 repetitions were given 3 times a day. For serratus anterior pushing and punching actions were given 10 repetition 3 times a day.

Phase 3 (4-8 weeks)

Phase 3 focused on maintaining the goals achieved in first two phases and progressing in strength training

In This phase the resistance exercises will be given with resistance band which initially will be the green resistance band progressed to blue resistance band. Breathing exercises were continued. Rhomboids strengthening exercises were 10 repetition 3 times a day. In this phase management was plan in order to improve the quality of life

Action	Active ROM	Passive ROM
Shoulder flexion	0-180	0-180
Shoulder abduction	0-180	0-180

TABLE 2:- Assessment of ROM of joint on last day of rehabilitation.

Discussion-

In this case report we are discussing a case of 35 year old female with abnormal mass in the scapular region. The primary goal of physiotherapy management was to maintain the mobility and the intervention was planned accordingly.

The most widespread benign tumour is osteochondroma. In 3.0-6.4 percent of all instances, the scapula is implicated. The osteochondroma normally develops on the scapula's anterior aspect. The scapula osteochondroma induces pain and a grating sound when the scapula is moved. Mechanic irritation of muscle, tendon, or soft tissue, emergence of a pseudoaneurysm or bursa, fracture, or malignant transformation are all causes of symptoms. There are secondary complications of osteochondroma including scapular dyskinesia, scapular alata and reduced range of motion. Physiotherapy rehabilitation focused on maintaining the available range and to increase the range of motion(8).

Because tumour growth normally stops when the physis closes, and most osteochondromas are asymptomatic, the vast majority of osteochondromas are discovered in the first or second decade of life. The patient in our current case, on the other hand, arrived with a symptomatic scapular lesion in his fourth decade of life, and had not witnessed a growing lesion during maturation (9). Unless the skeleton is juvenile, osteochondroma is usually treated surgically. Following the excision of a lesion on the ventral portion of the scapula, Kwon recommended open approach surgery and reported satisfactory outcomes and significant reduction in the patient's mechanical complaints.

Conclusions-

Osteochondroma is a common benign tumor. Management of osteochondroma is important to improve the quality of life. Physiotherapy plays an important role in managing Scapular osteochondroma.

References-

1. Alatassi R, Koaban S, Almugebel I, Alshehri A. Scapular osteochondroma with winging: A case report. *Int J Surg Case Rep.* 2018;45:138–42.
2. Riahi H, Barsaoui M, Zitouna K. Symptomatic Scapular Osteochondromas: Case report. *Tunis Med.* 2019 Jul;97(7):870–3.
3. The unusual osteochondroma: A case of snapping scapula syndrome and review of the literature. *Orthop Traumatol Surg Res.* 2017 Dec 1;103(8):1295–8.
4. Vaishya R, Dhakal S, Vaish A. A solitary osteochondroma of the scapula. *BMJ Case Rep.* 2014 Feb 21;2014:bcr2013202273.
5. McClain MG, Rainey CE. Scapular Osteochondroma in a Skeletally Mature Man. *J Orthop Sports Phys Ther.* 2020 Mar;50(3):168–168.
6. Prakash S, Kalra P, Khan Y, Dhal A. Ventral scapular osteochondroma excision through ‘triangle of auscultation’: A case series. *J Orthop Surg.* 2020 Jan 1;28(1):230949901989284.
7. Bektas YE, Ozmanevra R. An Unusual Location of Osteochondroma: Dorsal Scapula. *Cureus.* 11(12):e6464.
8. Kulkarni CA, Naqvi WM. Impact of Virtual Reality on Rehabilitation of Distal Radial Fracture with head mounted device [Internet]. *Protocol Exchange*; 2021 Feb [cited 2021 Aug 11]. Available from: <https://protocolexchange.researchsquare.com/article/pex-1341/v1>
9. Alatassi R, Koaban S, Almugebel I, Alshehri A. Scapular osteochondroma with winging: A case report. *Int J Surg Case Rep.* 2018 Mar 28;45:138–42.