

## **Case report**

“A pattern based approach to diagnosis of Juvenile Ossifying Fibroma : A Case report and review of literature”

### **Abstract**

Juvenile ossifying fibroma is a rare, benign and aggressive osteogenic neoplasm of the jaws commonly occurring in children and young adults. It required a postoperative follow-up over the years to rule out recurrence of the lesion. **Case report:** In this report, we present a case of a 12-year-old girl presented with a swelling in the face at the upper right maxillary region. After clinical, radiological, and histopathological examinations the diagnosis of trabecular juvenile ossifying fibroma was made. The lesion was surgically excised and followed up for two years with no evidence of recurrence.

Key words : juvenile, trabecular , psammomatoid

### **Introduction**

Replacement of cancellous bone by a neoplastic mass of fibrous component results to fibroosseous lesion (FOL) will causing osteolysis with bony expansion.<sup>(1)</sup> The FOL comprised a diverse, and challenging group of lesions that proposed difficulties in classification and treatment.<sup>(2)</sup> Waldron has defined FOL as, “a group of pathological changes of jaw bones in which normal bone is replaced by fibrous tissue, with or without calcification.”<sup>(3)</sup>

Juvenile Ossifying Fibroma (JOF) is an rare, benign FOL, that is distinguished from other lesion by onset, clinical demonstration and potential behaviour. These lesions usually appears between 5 and 15 years of age<sup>(4)</sup> and does not have any significant gender predilection.<sup>(5)</sup>

This report designates a case of a JOF of a 12 year-old girl without evidence of recurrence.

### **Case report**

A 12-yr-old female patient reported with chief complaint of painless, progressive swelling in the upper right side of face. Initially noticed as a small swelling which grew to the present size within a span of 2 yrs. There was no history of trauma. Past medical and dental history not significant.

Extra-oral examination revealed a diffuse, non-tender, bony hard swelling on the right side of face extending from right ala of nose to mid region of cheek, approx. 3-4 cm in size causing marked facial asymmetry [Figure 1]. Color and temperature of the overlying skin was normal. On intra-oral examination, a single diffuse bony hard, localized swelling extended from 11 to 15 region

with obliteration of buccal vestibule and palate. 13 tooth was missing. There was no significant intraoral finding seen (figure 2).

In radiographic evaluation, Orthopantomograph (OPG) revealed a mixed radiolucent-radiopaque lesion of size approximately 4 × 4 cm extending from 12 to 15 region. The borders of the lesion were non-corticated, well defined and showed some amount of scalloping especially in the supero-lateral aspect [Figure 3]. CBCT scan revealed irregular expansion of buccal and lingual cortical plates with central foci of calcification [Figures 3].

The lesion was excised with conservative approach with the provisional diagnosis of adenomatoid odontogenic tumor. On gross examination, the biopsy specimen was in multiple pieces, Brownish white in color and firm-to-gritty in consistency (figure 4). On microscopic examination, H and E stained section revealed equal amount of calcified material and fibroblastic stroma. The calcified structures consist of irregularly shaped bony trabeculae with a osteoblastic rimming. Focal areas shows clusters of multinucleated giant cells (MNGC) (figure 7). Osteoid tissue lying in cellular fibrous connective tissue stroma with plump fibroblast and spindle-shaped arranged in storiform pattern without much cytoplasm (figure 5 and 6). Focal areas of mineralization and haemorrhage.

Based on the clinical, radiographic and histological features consistent with “trabecular type of juvenile ossifying fibroma (JOF)” to be the definitive diagnosis. 2 yrs follow-up showed no signs of recurrence.

## Discussion

FOL literally means replacement of normal bony architecture by fibrous tissues, which may mineralize in various forms like woven, lamellar bone or cementum. They include a broad spectrum of distinct entities like fibrous dysplasia (FD), ossifying fibroma, paget disease, cemento-osseous dysplasia etc.

Lawton et al, speculated that JOFs originate from the maldevelopment of the tissue generating the bony septa between the roots of molar teeth.<sup>(6)</sup> Pimenta et al, suggested that haploinsufficiency of HRPT2 gene is responsible for occurrence of JOF.<sup>(7)</sup>

JOFs are benign, aggressive, asymptomatic and osteolytic lesion commonly seen in children and young adults. Trauma suggested as a possible etiologic factor but not seen in present patient. In total reviews published by HAMNER et al.<sup>(4)</sup> and SLOOTWEG et al.<sup>(8)</sup>, the mean age of onset was 11.5 and 11.8 yrs old, respectively. It may exhibit rapid growth at the involved anatomic site, resulting in considerable facial disfigurement.<sup>(9)</sup> Clinically, this lesion has in general a more aggressive growth rate than ossifying fibroma. Most cases of maxillary JOF are asymptomatic. The first clinical manifestation is a swelling of locally involved bony architecture. Sometimes exophthalmos, bulbar displacement and nasal obstruction when involving orbital bone and paranasal sinuses.<sup>(4)</sup>

Radiological JOF looks as a uninoculated / multiloculated radiolucent lesion in early stage of development followed by radiopaque appearance and is surrounded by a uniform radiolucent rimming at later stages.<sup>(5)</sup>

On gross examination, the specimen appear as whitish yellow, homogeneous mass with variable amount of calcified material.<sup>(5)</sup> The characteristic histologic features include a benign osteogenic, well-demarcated neoplasm composed of calcified material and a fibroblastic stroma, which may be cellular. The calcified component is usually a combination of bone trabeculae and strongly basophilic cementum-like structures with variable osteoblastic rimming. No malignant changes was observed.<sup>(10)</sup> Surgical excision is the treatment of choice. The clinical, radiographic and histopathological presentations of our patient were consistent with the features of juvenile ossifying fibroma.

Based on the pattern of mineralization, JOFs are classified into two distinct entities<sup>(4)</sup>: Trabecular and Psammomatoid types.<sup>(9)</sup> The trabecular variant is usually affects the jaws with an age range of 2–12 years and distinguished by fibrous trabeculae and osteoid with woven bone formation.<sup>(10)</sup> The psammomatoid variant is mainly located around paranasal sinuses, orbits with proliferation of benign spindle-shaped fibroblastic cells interspersed with small uniform spherical ossicles resembling psammoma bodies.<sup>(11)</sup> It affects in wide age range 3 months–72 years.<sup>(10)</sup>

The differential diagnosis of FOL is a challenging task to pathologists because of their similar clinical, radiographic and histopathological behaviour. Fibrous dysplasia (FD) was ruled out, as it typically blends with the normal bone at the margins of the lesion. FD is characterized by a less cellular stroma which comprising osteoid with do not show osteoblastic rimming.<sup>(9)</sup> The case discussed here presented a well-demarcated lesion from the surrounding bone with highly cellular fibrous stroma and prominent osteoblastic rimming, clinicopathologically indicative of JOF. Absence of cytological atypia and infiltration to adjacent structures in the present case ruled out osteosarcoma.<sup>(4)</sup> Cemento-ossifying fibroma (COF) considered a histological variant of ossifying fibroma, i.e. giant cells which are evidently found in JOFs are not present in COF.<sup>(12)</sup> Aspiration yielded negative result, ruling out cystic lesion.

The treatment of JOFs remains controversial. Abuzinad and Alyamani et al; proposed that conservative management with less aggressive approach must be considered.<sup>(13)</sup> Bohn et al. reported the diagnostic and therapeutic difficulties encountered in their management of JOF with dual histologic features of the trabecular and psammomatoid variants affecting the basal skull in a 15-year-old patient.<sup>(11)</sup> However, many studies reported a high recurrence rate after conservative with mini-invasive treatment (in 30–56% of cases) and thus, a complete surgical resection remains the preferred line of treatment.<sup>(14)</sup> Post-operative follow up of patients with JOF is indefinite, especially in the first two years as it is considered to be period of greatest recurrence rate.

## **Conclusion**

JOF is a rare clinical entity. It is locally aggressive & high recurrence rate mean that it is important to make early diagnosis. A careful evaluation of the clinical, radiological, and histological parameter to rule out other FOL.



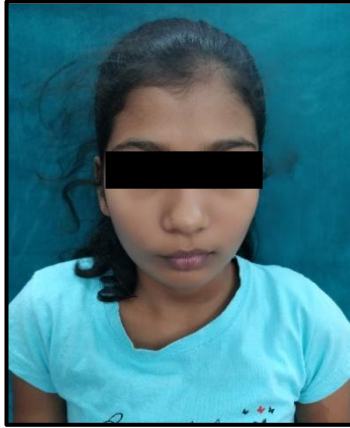

Figure 1: Extraoral view showing a diffuse swelling on right side of maxilla resulting in a slight facial asymmetry



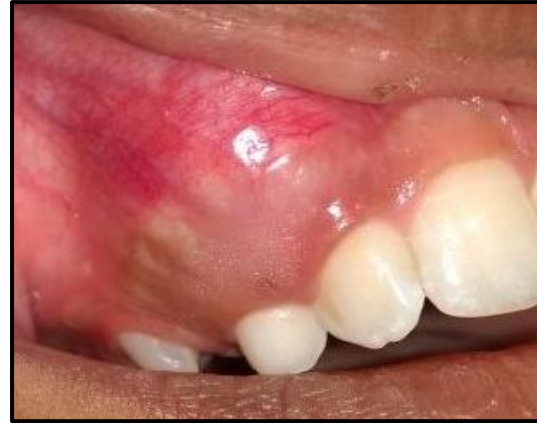

Figure 2: Intraoral view showing swelling at right buccal extending from 12 to 14 region, with displacement of 12

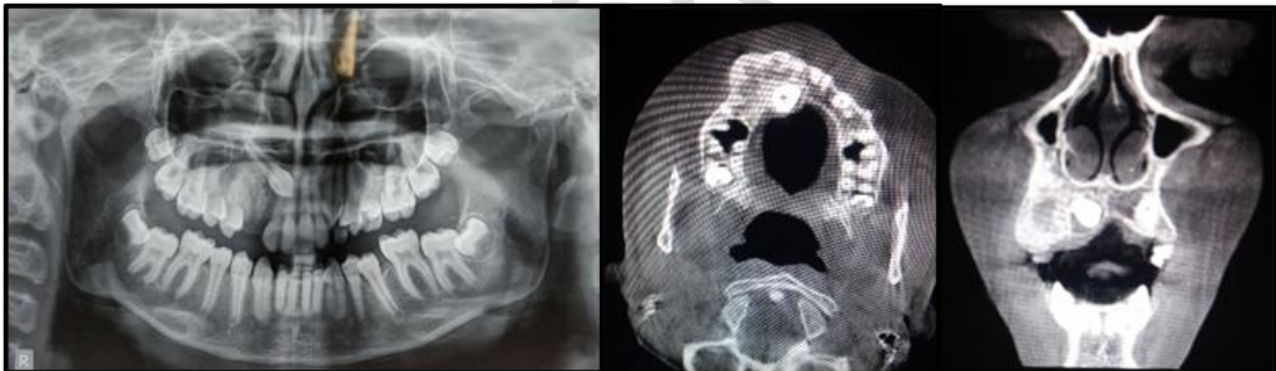

Figure 3 : OPG and CBCT showing a well defined multilocular radiolucency surrounding 13 , extending from the midline to 14 region causing cortical expansion as well as root resorption of 53

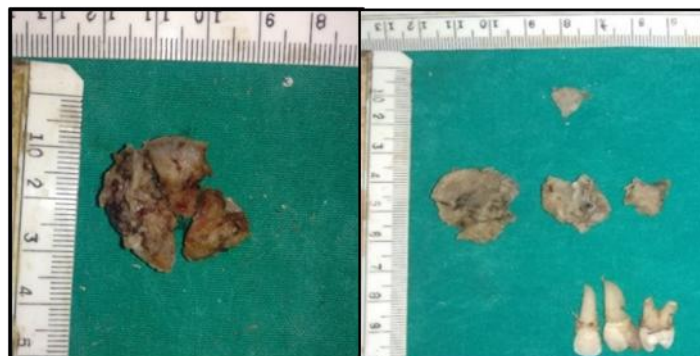

Figure 4 : On macroscopic examination, the biopsy specimen in multiple pieces 2cmx1cm in size, whitish in color, transparent and soft-to-gritty in consistency

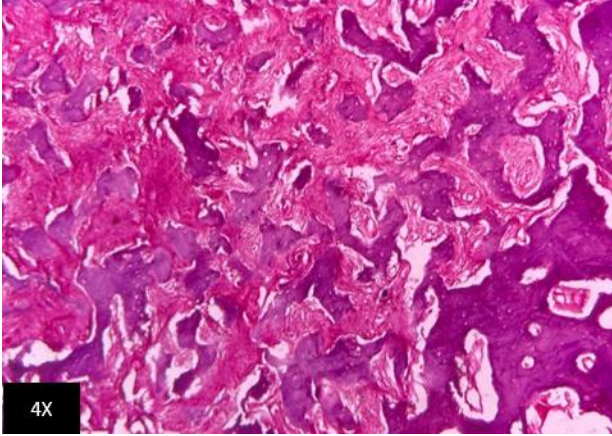

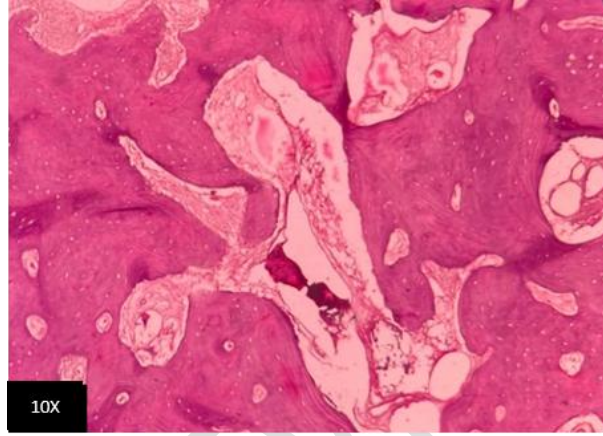

Figure 5 and 6: On microscopic examination, osteoid lying in a cellular fibrous connective tissue stroma with fibroblast without much cytoplasm

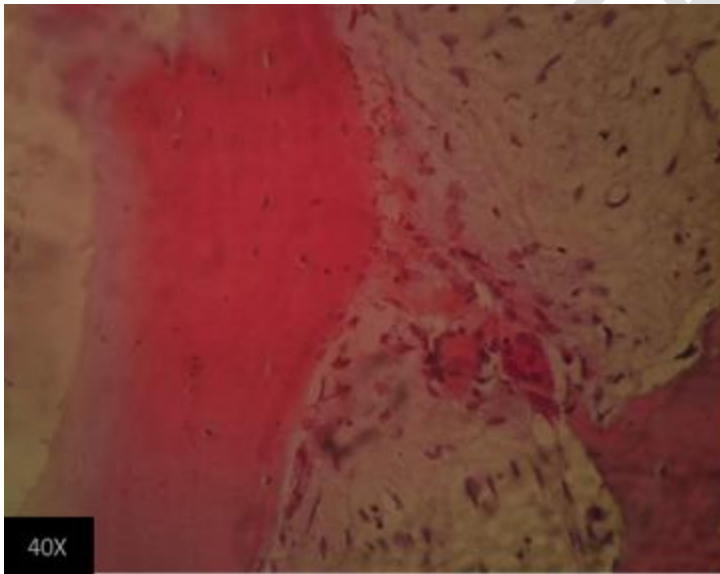

Figure 7 : On microscopic examination, osteoid lining by osteoblast and multinucleated giant cell present

**Table 1 : comparison of Clinical Presentation of total 17 cases & Review of literature**

Clinical presentation	Number of cases (Percentage)
Buccal Expansion	9 (52%)
Mobility of tooth	3 (17.64%)
Tooth Displacement	2 (11.76%)
Previous reactive stimuli at the site of the lesion	1 (5.88%)
Radiology	10 MLRL (58.82%) 07 ULRL (41.2%)
ULRL : unilocular radiolucency, MLRL : multilocular radiolucency	

### References :

1. Mosier KM. Lesions of the Jaw. Seminars in Ultrasound, CT and MRI. 2015 Oct 1;36(5):444–50.
2. Prabhu S, Sharanya S, Naik PM, Reddy A, Patil V, Pandey S, et al. Fibro-osseous lesions of the oral and maxillo-facial region: Retrospective analysis for 20 years. Journal of Oral and Maxillofacial Pathology : JOMFP. 2013 Apr;17(1):36.
3. Waldron CA. Fibro-osseous lesions of the jaws. J Oral Maxillofac Surg. 1993 Aug;51(8):828–35.
4. Sun G, Chen X, Tang E, Li Z, Li J. Juvenile ossifying fibroma of the maxilla. Int J Oral Maxillofac Surg. 2007 Jan;36(1):82–5.
5. Shekhar MG, Bokhari K. Juvenile aggressive ossifying fibroma of the maxilla. Journal of Indian Society of Pedodontics and Preventive Dentistry. 2009 Jul 1;27(3):170.
6. Lawton MT, Heiserman JE, Coons SW, Ragsdale BD, Spetzler RF. Juvenile active ossifying fibroma: Report of four cases. Journal of Neurosurgery. 1997 Feb 1;86(2):279–85.
7. Pimenta FJ, Gontijo Silveira LF, Tavares GC, Silva AC, Perdigão PF, Castro WH, et al. HRPT2 gene alterations in ossifying fibroma of the jaws. Oral Oncol. 2006 Aug;42(7):735–9.
8. Slootweg PJ, Panders AK, Koopmans R, Nikkels PG. Juvenile ossifying fibroma. An analysis of 33 cases with emphasis on histopathological aspects. J Oral Pathol Med. 1994 Oct;23(9):385–8.
9. Bertrand B, Eloy P, Cornelis JP, Gosseye S, Clotuche J, Gilliard C. Juvenile aggressive cemento-ossifying fibroma: case report and review of the literature. Laryngoscope. 1993 Dec;103(12):1385–90.
10. Aboujaoude S, Aoun G. Juvenile Trabecular Ossifying Fibroma of the Maxilla: a Case Report. Medical Archives. 2016 Dec;70(6):470.
11. Ol B, Jr K, Cm A, C K, D W, Me L. Trabecular and psammomatoid juvenile ossifying fibroma of the skull base mimicking psammomatoid meningioma. Head Neck Pathol. 2010 Oct 16;5(1):71–5.

12. Williams HK, Mangham C, Speight PM. Juvenile ossifying fibroma. An analysis of eight cases and a comparison with other fibro-osseous lesions. *J Oral Pathol Med*. 2000 Jan;29(1):13–8.
13. Abuzinada S, Alyamani A. Management of juvenile ossifying fibroma in the maxilla and mandible. *J Maxillofac Oral Surg*. 2010 Mar;9(1):91–5.
14. MacDonald-Jankowski DS. Fibro-osseous lesions of the face and jaws. *Clin Radiol*. 2004 Jan;59(1):11–25.

UNDER PEER REVIEW