

### **Effect of *Kalanchoe crenata* Extract on Renal and Liver Impairment, Dyslipidemia and Glycemia in Streptozotocin Induced Diabetic Rats**

#### **ABSTRACT**

**Introduction:** Diabetes mellitus (DM) or diabetes is a metabolic ailment which occurs as a result of insulin insufficiency or defect in insulin function, or both that leads to hyperglycemia. Diabetes mellitus is a worldwide disease even though its prevalence in other countries vary. *Kalanchoe crenata* (crassulaceae also known as miracle plant is often utilized in Africa for medicinal purposes. The study was designed to ascertain the antidiabetic and dyslipidemic activity and effects of the ethanolic extract of both the leaves and stem of *Kalanchoe crenata* (EEKC) on streptozotocin (STZ) incite diabetic rats for three (3) weeks.

**Methodology:** 6-8 weeks old Sprague dawley rats received multiple injection of streptozotocin intraperitoneally (40mg/kg body weight) to induce diabetes melitus. DM was observed and confirmed after six days of induction. The rats were given EEKC (10, 30 and 100mg/kg) and 5mg/kg glibenclamide orally twice daily for three weeks. Blood glucose, lipids, creatinine, urea, were then determined.

**Results:** After week three of treatment 5mg/kg glibenclamide, 30 and 100mg/kg EEKC remarkably ( $p < 0.05$ ) decrease glycemia and improved lipidemia by decreasing overall cholesterol, LDL-C and increasing HDL-C likened to the control diabetic group. Also results from treated rats remarkably decrease blood urea nitrogen and creatinine. However, the affirmative control and the sampled treated groups showed curative and regenerative effect in the cells responsible for producing endocrine insulin "beta cells of the islets of Langerhans" located in the pancreas. Kidney and liver tissue sections of treatment groups showed a reversal of diseased insults made by the STZ.

**Conclusion:** The outcome of the research indicate that EEKC contains the necessary phytochemicals for the development of a standard and effective herbal medicine for DM and related complications and also with no toxic effects on the tissues of the liver, pancreas and kidney.

**Keywords:** Diabetes mellitus, Dyslipidemia, *Kalanchoe crenata* , Streptozotocin

## INTRODUCTION

Diabetes mellitus (DM) is a metabolic ailment which happens as a snapshot of insulin insufficiency or defect in insulin function, or both that leads to hyperglycemia[1]. Insulin insufficiency leads to prolonged hyperglycemia with the malfunctioning in fat, protein and carbohydrate metabolism[2]. DM is a worldwide disease even though its prevalence in other countries vary [3]. DM can basically be grouped into type 1 and type 2 diabetes but there are some other types such as gestational diabetes[2]. Type 1 DM results from failure of the islet cells in the pancreas to yield insulin, and presently requires the patient involved to be inoculated with insulin[3]. Type 2 DM on the other hand results from resistance to insulin production, a disorder in which target cells of insulin fail to utilize insulin efficiently, occasionally pooled with complete insulin shortage[1]. Gestational diabetes is a temporary type of DM where the cells located in the pancreas yield inadequate amount of insulin to deal with blood glucose during pregnancy[4].

Increase in ageing populations, intake of food with high calorie, obesity, and sedentary lifestyles has led to the high surge in the number of Diabetic patients globally[5]. India, China, and United State of America are the countries leading in terms of the number of diabetic mellitus patients[6]. Prevalence of type two diabetes worldwide is about 200 million and has been predicted to increase to 366 million by 2030 [7]. There is little or less information on the occurrence of DM in Ghana. The Crude prevalence rate (6.3%) was estimated for Ghanaians of the aged twenty five years upwards from the greater Accra regions of Ghana[8]. All forms of DM have the risk of a long-term health difficulties. These difficulties may appear after so many years about (11 to 20) and might be an early symptom in people who have not been diagnosed in many years[9]. The main long-term problems of DM are the macro and micro blood vessel damage[10]. DM upsurges the menace of cardiovascular diseases[11]. The major macrovascular diseases (atherosclerosis of large arteries) are coronary artery diseases such as angina and myocardial infarction, stroke, and peripheral vascular disease[12]. Most deaths in DM are as a result of complications like coronary artery disease[13].

DM also results in renal disorders that are the cause of many death of diabetic patients[14]. The impaired renal functions result in the development of diabetes nephropathy[15]. There

is also a strong correlation between renal dysfunction and oxidative stress in DM which has been reported in several studies[16].

Many of the oral agents such as metformin, repaglinide, glipizide, saxagliptin that are currently used in the management of DM are expensive[17]. Some of the diabetic patients in Ghana have resorted to the use of medicinal plants believed to contain anti-diabetic properties for the management of diabetes[18, 19]. Therefore, there is the need to research into the biologically active components of some plants such as *Kalanchoe crenata*.

Biologically active components such as, alkaloids, glycosides, flavonoids, polysaccharides and peptidoglycans are found in some herbs and mushrooms [20]. Flavonoid compounds are a large group that occurs in most plants and fungi. The daily intake of flavonoids typically present in herbs and fruits in the diet of humans vary, with approximations of about 23 mg/day to 500 mg/day and beyond[21]. Flavonoids on the other hand have several physiological activities, which are mainly their ability to inhibit enzyme actions that control glycolysis and gluconeogenesis in the liver and muscle, such that glycolysis becomes favored[22]. Flavonoids also have antioxidant properties which prevent oxidative stress and regulate the immune system response [23].

*Kalanchoe crenata* (crassulaceae) known as the miracle plant (a vegetable) is used in African countries for the management of inflammatory conditions[24]. The antihyperglycemic, dyslipidemic and toxicity of the extract of both the leaves and stem of *Kalanchoe crenata* was investigated in this research.

## **MATERIALS AND METHOD**

### **Study Design.**

Rats (Sprague Dawley) of both male and female weighing between 114 to 200g were chosen at random for the research. Twenty-five (25) rats were obtained from the “Animal House of the University of Cape Coast” (UCC).

### **Study Site.**

All animal methods/procedures were carried out at the research facilities of the “Department of Biomedical Sciences (DBS), University of Cape Coast (UCC)”.

The leaves and stem of *Kalanchoe crenata* were taken from the “University of Cape Coast (UCC) Science Botanical Garden at Amamoma and were verified and authenticated at the Cape Coast University’s herbarium” by Mr. Otoo.

Map 1: Study area



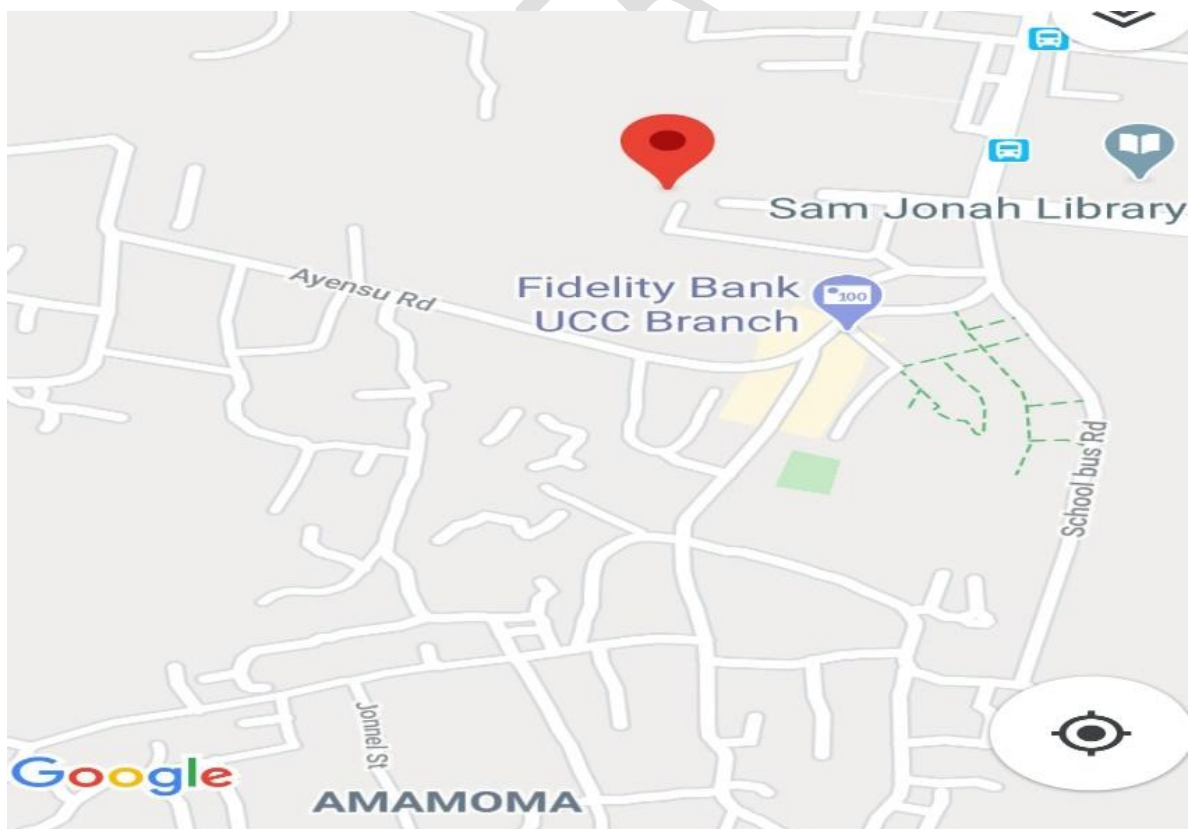

### **Maintenance of Animals.**

The rats were kept in the animal house at a temperature around  $27 \pm 3^\circ\text{C}$  under a 12hr light-dark cycle. The mice were placed in aluminium cages ( $12.5 \times 16.6 \times 7.5$  inches) with soft wood shreds as bedding.

The rats were fed on food and water *ad libitum*. The test materials were then administered orally using an oral gavage. Rat identification was done using picric acid and fur dye. All animal procedures, techniques and experiments were conducted to comply with the “National Institute of Health Guidelines for Care and Use of Laboratory Animals”.

The research was approved by the Institutional Review Board, University of Cape Coast, Ghana (ethical clearance number.....)

### **Drugs and Chemical.**

Triglycerides, Total cholesterol (TC), high density lipoprotein cholesterol (HDL-C), low density lipoprotein cholesterol (LDL-C), and very low-density lipoprotein cholesterol (VLDL-C) assay kits (Fortress Diagnostic, UK) were used to determine blood biochemistry.

All other chemicals such as glibenclamide (Arzneimittelwerk Godecke, Freiburg, Germany), normal saline, and streptozotocin “(STZ) (Sigma-Aldrich Inc., St. Louis, MO, USA) were of high purity grade”.

### **PREPARATION OF EXTRACT**

Fresh leaves and stem of *Kalanchoe. crenata* were washed in water and soaked in a mixture of 400ml of water and 400ml ethanol. The leaf samples were blended using Sanyo SM (G300) Japan blender. The leaf and stem extracts were then strained using muslin cloth. The ethanolic extract were concentrated under reduced pressure using the rotary evaporator at a temperature of  $40^\circ\text{C}$ . The extract was lyophilized (freeze-dried) to dryness using a freeze drier and the powdered portion of the sample was stored at  $4^\circ\text{C}$  and used. The extract of the *Kalanchoe crenata* was then prepared by dissolving 10, 30 and 100mg of freeze-dried extract in 1000ml of water [25].

### **PHYTOCHEMICAL SCREENING TEST**

The phytochemical constituents of the ethanolic extract was determined using standard phytochemical reagents and procedures as described previously [26, 27].

## **ANIMAL EXPERIMENTATION AND INDUCTION OF DIABETES MELLITUS**

A total of Twenty-five (25) STZ induced diabetic rats at 6-8 weeks of age were used in the experiment to assess the effect of *K. crenata* extract on diabetes. The animals were grouped five (5) per cage and housed under controlled environmental conditions.

Aqueous extract of *K. crenata* was administered by oral gavage. In the diabetic control group normal saline was employed[28].

DM was induced in the mice by the intraperitoneal multiple injection of STZ (10mg/kg) dissolved in 0.9% NaCl daily for six (6) days. Age-matched control rats were also injected with the vehicle alone (thus 0.9% NaCl). After the sixth day of STZ treatment, blood samples were taken from tail veins of the mice using a tail clip and glucose levels measured with a glucometer (one touch). Mice with fasting glucose levels higher than 6.3mmol/l. were considered as diabetic.[28].

Rats were divided into the following groups:

Group 1 (negative control), STZ induced diabetic rats: normal saline.

Group 2 (positive control), STZ induced diabetic rats: glibenclamide, 10mg/kg

Group 3 STZmade diabetic rats: extract of *kalanchoe crenata*, 10mg/kg

Group 4 STZ made diabetic rats: extract of *kalanchoe crenata*, 30mg/kg

Group 5 STZ made diabetic rats: extract of *kalanchoe crenata*, 100mg/kg

## **FASTING BLOOD GLUCOSE**

Rats were starved overnight for 10-12 hours. After the fasting, blood was obtained from vein of their tails using a tail clip. Blood glucose levels from each rat were determined using a glucometer (one touch). Some of the blood samples were placed into an EDTA tubes for haematology analysis. Some were centrifuged in vacutainer tubes to obtain the serum for biochemistry analysis.

## **BIOCHEMICAL ANALYSIS**

Serum blood samples were analysed for total cholesterol, Low Density Lipoprotein (LDL), High Density Lipoprotein (HDL), triglycerides, creatinine, blood urea nitrogen, alkaline phosphatase (ALP), Alanine Transaminase (ALT), Gamma-glutamyl Transferase (GGT),



+ + + + + + + + + +

+ indicates presence

Phytochemical investigations of *Kalanchoe crenata* ethanol extract (EEKC) indicated presence of numerous bioactive components including triterpenes (Tri), anthraquinones (Ant),steroids (Ste),tannins (Tan),flavonoids (Fla),alkaloids (Alk), glycosides (Gly), phenolic (Phe), terpenoids (Ter) and saponins (Sap).

### Glucose levels within 3 weeks of treatment after induction

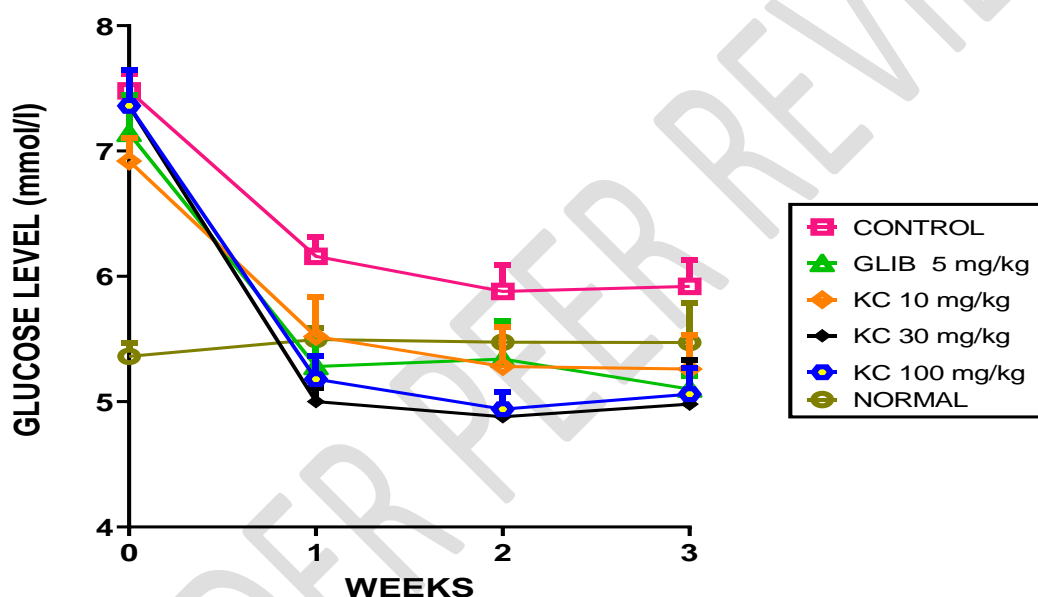

Figure 1: Changes in glucose levels in mmol/l within 3 weeks of treatment after induction.

Normal saline was administered to the control, nothing was given to the normal control glibenclamide to diabetic control and 10mg/kg, 30mg/kg, 100mg/kg *kalanchoe crenata* extract to the test groups.

Error bars denote SEM, n = 5, significant difference:  $p < 0.05$ .

Diabetic rats treated with 5mg/kg Glibenclamide showed a sharp reduction in glucose level from induction day to week one. There was no decline in glucose level in the second week and there was also a slight decrease in glucose level in the third week. Both 30 and 100mg/kg

KC treated diabetic rats also showed a very sharp drop in glucose levels after the third week of treatment compared to the glibenclamide treated diabetic rats. The 10mg/kg KC treated rats also showed a sharp reduction in glucose levels within the first week after treatment. The level reduced further in the third week after treatment but not to the level as compared to the glibenclamide treated rats. After three weeks of treatment there were no significant differences in the change of blood glucose levels between the 5mg/kg Glibenclamide control and 10 mg/kg KC, 30mg/kg KC and 100mg/kg KC ( $p=0.7191$ ).

### Changes in glucose level after treatments



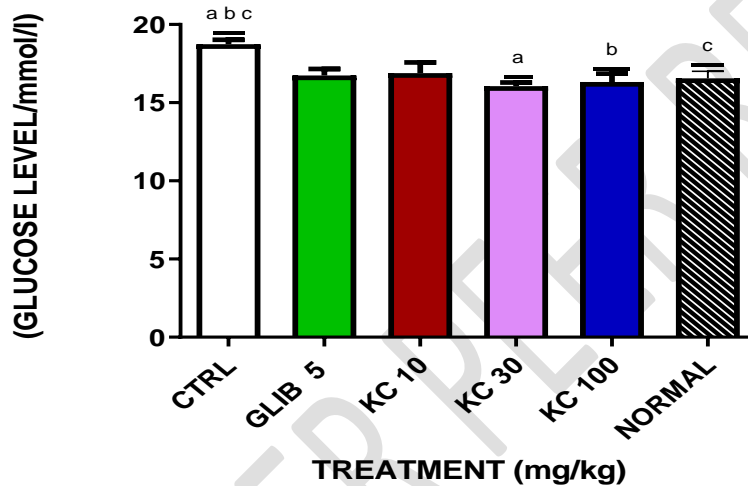

**Figure 2: Changes in glucose levels after third week of treatment.**

Normal saline was administered to the negative control, nothing was administered to the normal control, glibenclamide to diabetic control and 10mg/kg, 30mg/kg, 100mg/kg *kalanchoe crenata* extract to the test groups.

Error bars denote SEM,  $n = 5$ .

After the third week of treatment, there was a significant difference between the 5mg/kg and control ( $p < 0.05$ ) and between 100mg/kg KC ( $p < 0.05$ ) compared with the control. There was a highly significant difference between the 30mg/kg KC and the control group ( $p < 0.0001$ ).

### Changes in lipid levels after treatments



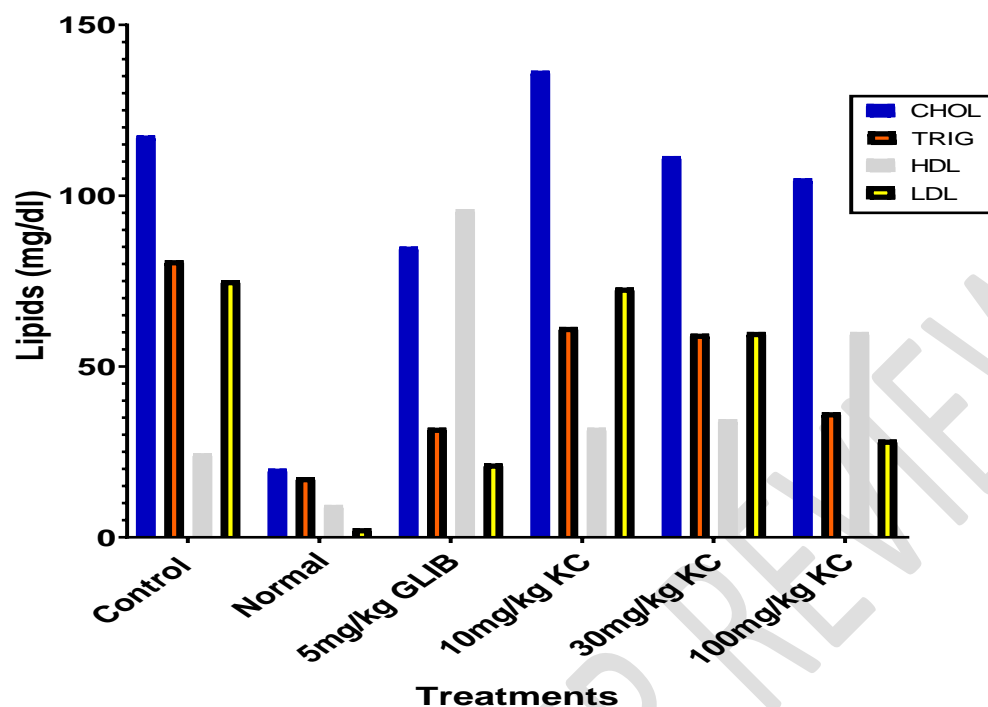

**Figure 3: changes in lipid levels in mg/dl after the third week of treatment.**

Error bars denote SEM, n = 5.

It was observed that there was a significant decrease in the total cholesterol, LDL-C, triglycerides and significant increase in HDL-C in the 5mg/kg Glibenclamide treated rats compared with the control. In the 10mg/kg KC treated rats there was non-significant increase in total cholesterol and HDL-C but a significant decrease in triglycerides and LDL-C compared with the diabetic control. There was significant decrease in total cholesterol LDL-C and triglycerides but significant increase in HDL-C in the 30mg/kg KC treated rats compared with the control.

Comparing the 100mg/kg KC treated rats there was a significant decrease in LDL-C, total cholesterol, triglycerides and significant increase in HDL-C compared with the normal control.

A; changes in creatinine after treatments and B; changes in blood urea nitrogen after



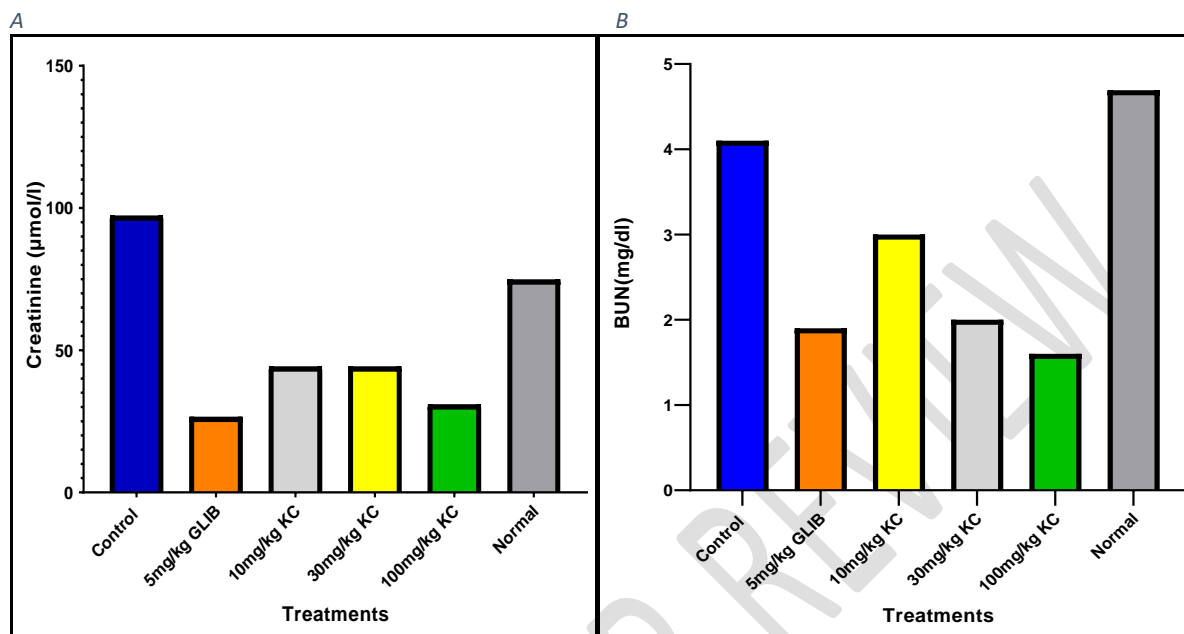

**Figure 4: A; changes in creatinine levels after third week of treatment, B; changes in blood urea nitrogen after third week of treatment.**

Creatinine levels decreased within each treatment group compared with the normal control (Fig 5A). There was a significant change in plasma creatinine levels between the 5mg/kg Glibenclamide, 10mg/kg KC, 30mg/kg KC and 100mg/kg KC compared with the normal control ( $p < 0.0001$ ). From figure 5B the blood urea nitrogen decreased within each treatment group compared with the normal control. There was a significant change in the blood urea nitrogen levels within the 5mg/kg Glib, 30 and the 100mg/kg KC treatment groups ( $p < 0.0001$ ). There was a non-significant change in the blood urea nitrogen in the 10 mg/kg KC compared with the control group ( $p > 0.0001$ ).

**Fig 5. A; Changes in Alkaline phosphatase (ALP), B; Gamma-glutamyl transferase (GGT), C; Aspartate transaminase (AST), D; Alanine transaminase (ALT) and E; Total bilirubin (BIT) levels**



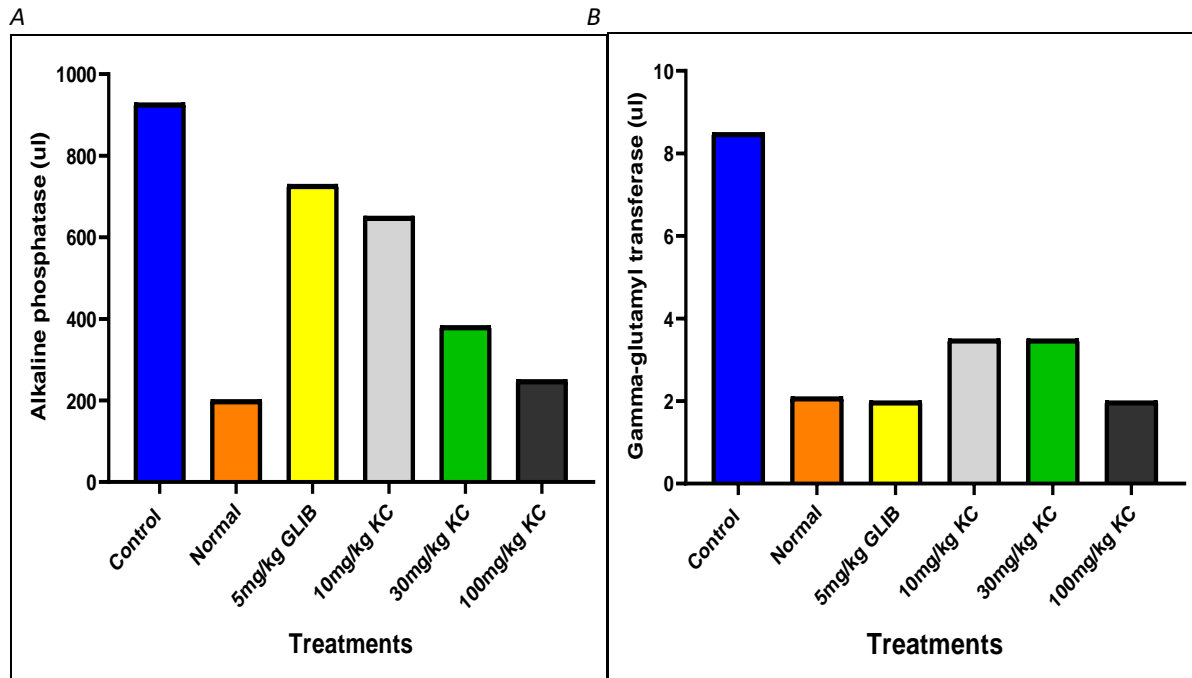

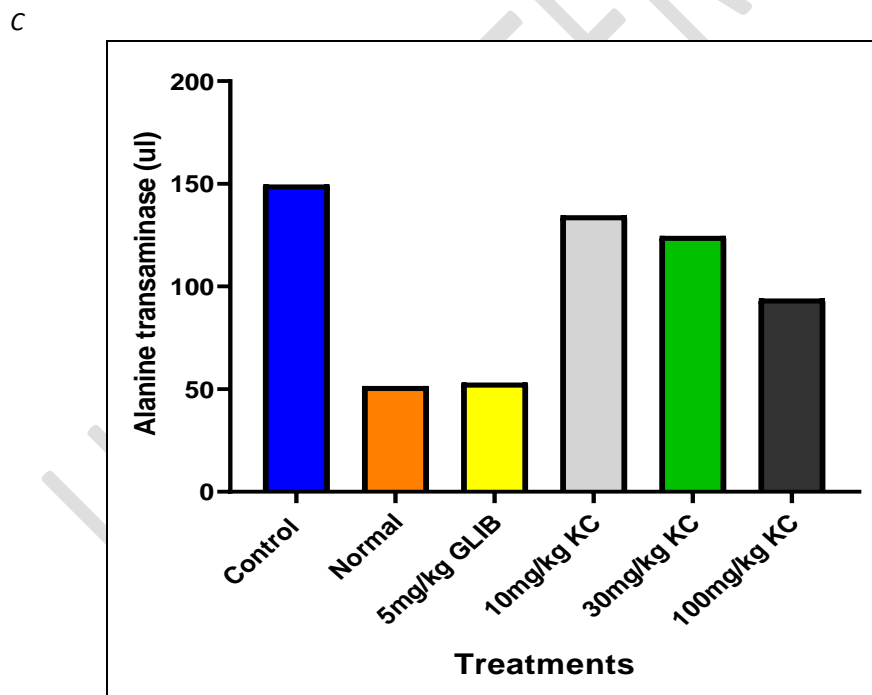

**D**

**E**



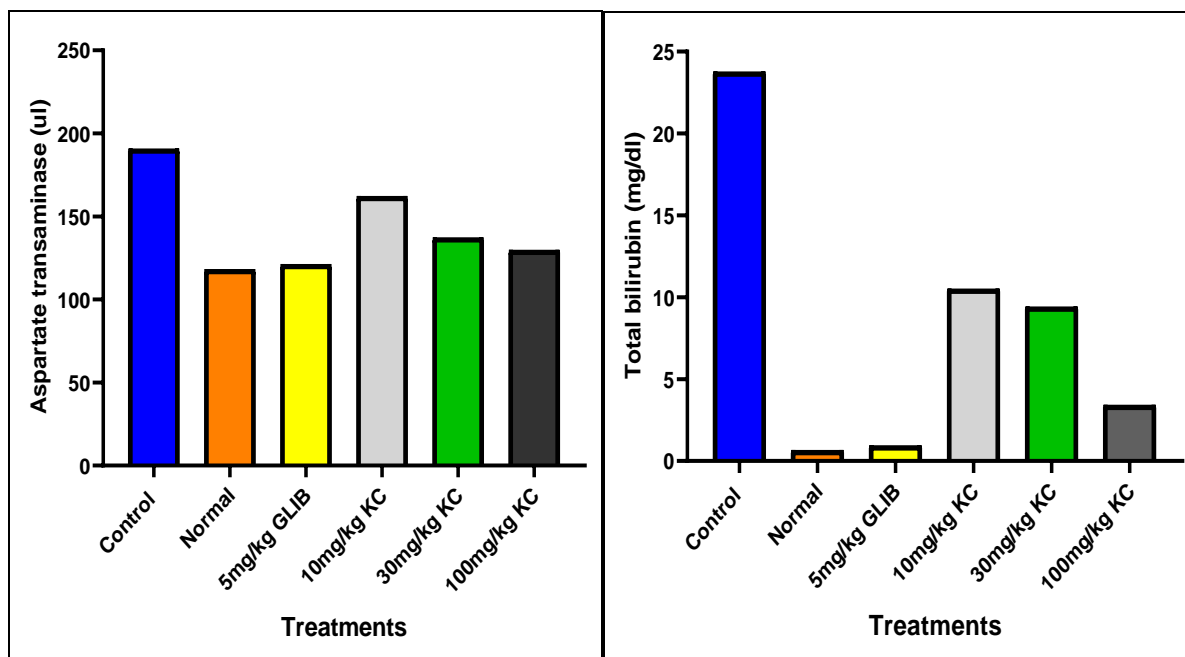

Changes in Alkaline phosphatase (ALP), Gamma-glutamyl transferase (GGT), Aspartate transaminase (AST) and Alanine transaminase (ALT) in u/l and Total bilirubin (BIT) in mg/dl after third week of treatment.

ALP levels decreased significantly in all the treatment groups (5mg/kg glib, 10mg/kg, 30mg/kg and 100mg/kg KC treated rats) compared with the control. ( $p < 0.005$ ). GGT levels decreased significantly in all the test groups (5mg/kg glib, 10mg/kg KC, 30mg/kg KC and 100mg/kg KC) compared with the control group. ( $p < 0.005$ ). Alanine transaminase (ALT) and Aspartate aminotransferase (AST) both decreased significantly in 5mg/kg Glibenclamide, 10mg/kg KC, 30mg/kg KC and 100mg/kg KC compared with the diabetic control. ( $p < 0.05$ ). Total bilirubin (BIT) decreased significantly in all the treatment groups (5mg/kg glib, 10, 30 and 100mg/kg KC). ( $p < 0.005$ )

### Histopathology

- A:** Normal rats
- B:** Diabetic untreated rat
- C:** 100mg/kg extract treated rat
- D:** 30mg/kg extract treated rat
- E:** 10mg/kg extract treated rat
- F:** Glibenclamide treated rat

## Liver



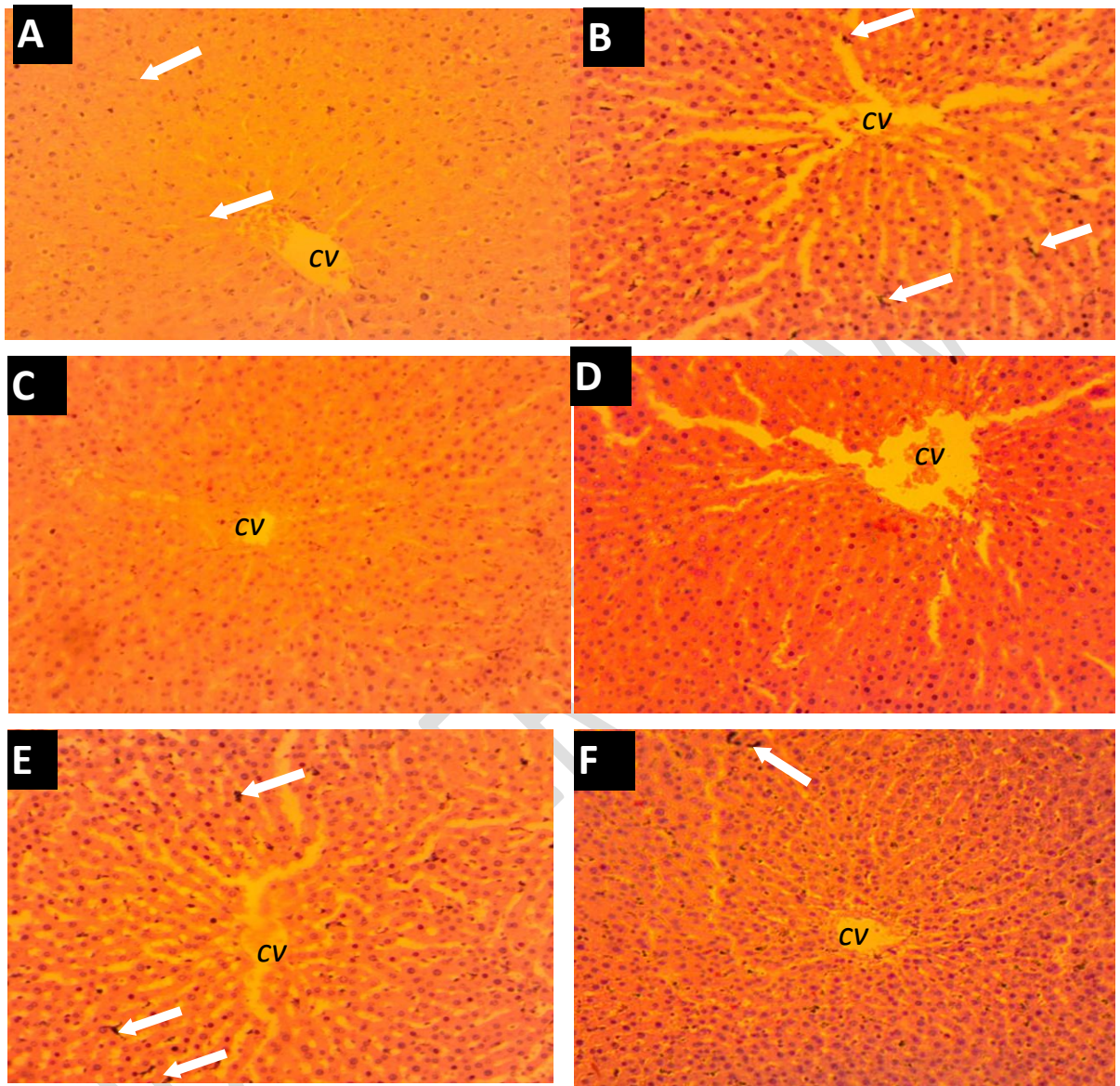

**Figure 6:** Photomicrograph of liver sections of albino rats. (A) Normal histology with non-activate Kupffer cells (white arrows. (B) Tissue section appears edematous, with the presence of activated Kupffer cells (white arrows) with some highly basophilic nuclei of some hepatocytes. (C) Section appears normal. (D) Slightly edematous with few highly basophilic nuclei of hepatocytes (E) Eodematous with few highly basophilic nuclei of hepatocytes and activated Kupffer cells (white arrow). (F) Section appears normal with few activated Kupffer cells (H&E stain 100X).

## Kidney



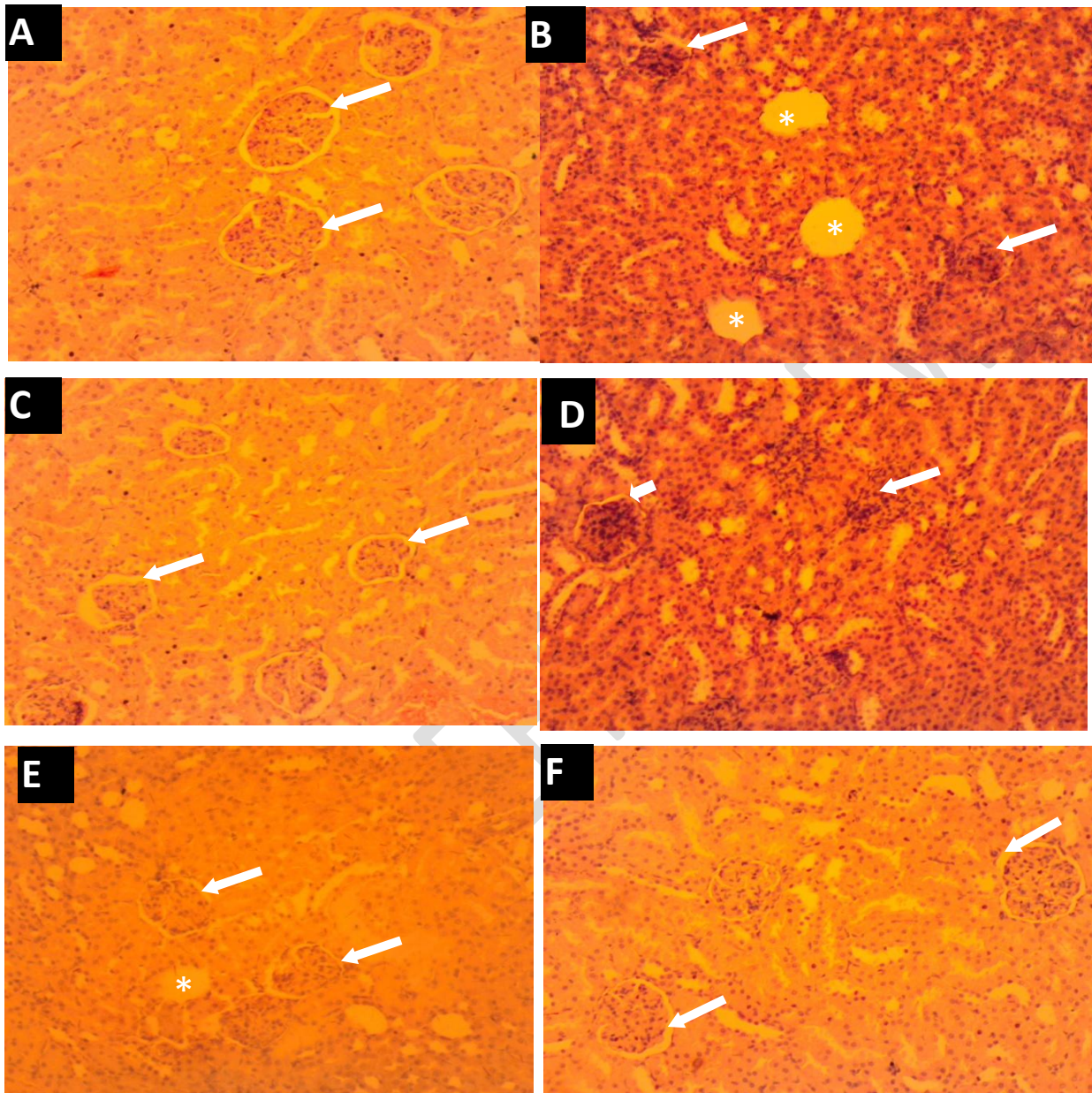

**Figure 7:** Photomicrograph of kidney sections of albino rats. (A) Normal histology of tubules, renal corpuscles and a well-defined capsular space (white arrows). (B) diminished outline of renal corpuscles and absence of capsular space (white arrows), with loss of the glomerular in some corpuscles (asterisks). (C) Atrophy of tubules and corpuscles with intact capsular space (white arrow). (D) diminished outline of renal corpuscles (long white arrow) and absence of capsular space (short white arrow). (E) A semi-capsular space (white arrows) around the glomerulus of the corpuscles, and loss of glomerulus represented by an empty space ( asteriks) in corpuscle and signs of atrophy of the corpuscles. (F) Normal histology of tubules, renal corpuscles and a well-defined capsular space (white arrows)

## Pancreas



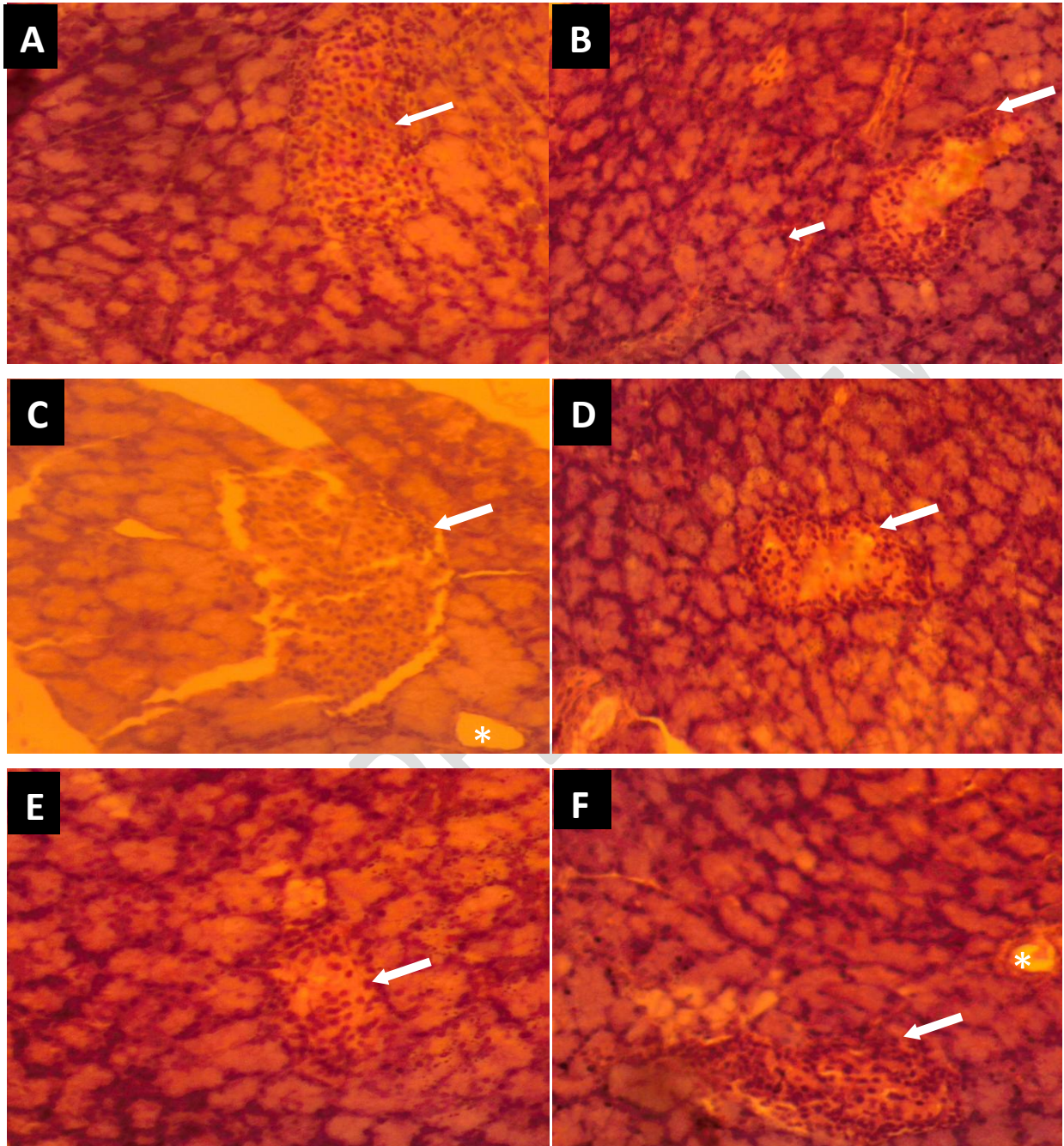

**Figure 8:** Photomicrograph of histological sections of the pancreas of albino rats. (A) section of the pancreas with normal histology of the Islets of Langerhans (white arrows). (B) Loss of cells mostly from the middle portion of the endocrine Islets of Langerhans (long white arrows), with highly basophilic nuclei of surrounding secretory exocrine acinar cells (short white arrow). (C) histological section appears normal with normal Islet of Langerhans (white arrow) and the presence of an intralobular duct (asterisks) of the exocrine acinar. (D) Reduction of cells in the middle portion of the Islets of Langerhans (white arrows). Sign of little regeneration.(E) Regeneration of cells in the middle portion of the Islets of Langerhans (white arrows). (F) Total regeneration of Islet cells (white arrows). Presence of intralobular duct of the exocrine acinar (asterisks) (H&E stain 100X).

### **Histological analysis**

Examined liver sections from the normal rats revealed normal histological structure of hepatocytes; hepatocytes were polygonal in shape, tightly packed, containing basophilic central rounded nuclei separated by the hepatic sinusoids which radiates from the central vein (CV), and with the presence of non-activated spindle shaped Kupffer cells within the sinusoids (Figure 6A). Liver sections from negative control diabetic rats showed activation of Kupffer cells, tissue section appears edematous, showing marked dilatation of CV and hepatic sinusoids, with the presence of highly basophilic nuclei of some hepatocytes (Figure 6B). In figure 6C, section appears normal, with 6D being slightly edematous with few highly basophilic nuclei of hepatocytes. Figure 6E also showed edematous tissue sections with dilatation of CV and sinusoids, and the presence of few highly basophilic nuclei of hepatocytes and activated Kupffer cells. For 6F, sections appear normal with few activated Kupffer cells and with most of the hepatocytes being slightly basophilic than normal, with nuclei being more conspicuous than the ones in 6A and 6C.

Examined sections of the cortex of the kidney from the normal rats (Figure 7A), revealed normal histological structure of tubules and renal corpuscles (with well-defined capsular space). Kidney sections from negative control diabetic rats (Figure 7B), showed diminished outline of renal corpuscles, absence of capsular space and with loss of the glomerular in some corpuscles from the cortex, which predicts degeneration of cells in the kidney of this group. In figure 7C, the sections had atrophied renal tubules and corpuscles with intact capsular space, predictive of regeneration of kidney tubules. Figure 7D, had diminished outline of renal corpuscles and absence of capsular space, with 7E having a semi-capsular space around the glomerulus of the corpuscles, and loss of glomerulus represented by an empty space in corpuscle and signs of atrophy of the corpuscles. Histological sections from this group (7F), showed normal histology of renal tubules and corpuscles with well-defined capsular space, which reveals regeneration of cells.

Examined section of the pancreas from the normal rats show normal histology of the endocrine islets of Langerhans, exocrine acinar cells and pancreatic connective tissue septa (Figure 8A). In the diabetic control experimental rats (Figure 8B), damage of cells mostly from the midpart of the endocrine islets of Langerhans, thus displayed localized degeneration

of cells at the centre, with highly basophilic nuclei of surrounding secretory exocrine acinar cells. Irregularly arranged peripherally placed islet cells. Also both islet of langerhans displaying degenerative and necrotic changes in diabetic control rats. Figure **8C** shows histological section which appears normal with normal Islet of langerhans associated with the ordinary control group. Decrease of cells within the center parcel of the islets of langerhans (Figure **8D**). Islet of Langerhans displaying decrease in size with degenerative cells with sign of little regeneration in the middle, with regularly arranged peripheral islet cells, with **8E** showing regeneration of cells in the mid part of the islets of Langerhans, with intact and uniformly arranged peripheral islet cells. Figure **8F** shows total regeneration of cells at the centre of the islet of Langerhans

## DISCUSSION

DM is a global health problem and which many developing countries are looking for new ways of managing this condition. Many have resorted to the use of herbal medicine. Thus, it has become necessary for scientist to research into the efficacy of plants with anti-diabetic properties for medicinal purposes.

The study assessed the effect of leaves and stem of *K. crenata* (KC) ethanolic extract on renal and liver impairment, dyslipidemia and glycemia in streptozotocin induced diabetic rats. Phytochemical examination revealed the presence of Alkaloids, Glycosides, Phenolics, Flavonoids, Triterpenes, Anthraquinones, Steroids, Tannins, Terpenoids and Saponins which supports work done by [31], which showed the presence of all these compounds in a methanol extract of *kalanchoe sp.*

In the study, 5mg/kg glibenclamide, 30mg/kg and 100mg/kg ethanolic extract of KC showed a significant reduction in blood glucose levels compared with the control group in the STZ induced diabetic rats. The 10mg/kg KC extract also showed a non-significant reduction in the blood glucose levels compared with the control group. The decrease in the blood glucose was as a result of the presence of terpenoids in the extract. Terpenoids are known to reduce blood glucose through many mechanisms which include insulin-like activity, inhibition of gluconeogenesis and glycogenolysis [32].

KC also contains flavonoids and tannins that are known to decrease blood glucose through reduction in the intestinal absorption of glucose [33].

With lipidemia, rats treated with KC (30,100mg/kg) and 5mg/kg glibenclamide showed decreased total cholesterol, triglycerides and LDL-C and increased HDL-C. The 10mg/kg KC showed a non-significant increase in total cholesterol and HDL-C but decrease in triglycerides and LDL-C. This suggest that 30mg/kg and 100mg/kg KC extract has a dyslipidemic effect due to the presence of flavonoids which play a role in decreasing LDL-C and total cholesterol and increasing HDL-C [34], and that 10mg/kg KC was not effective in controlling these parameters.

Renal function was assessed by measuring creatinine and blood urea nitrogen (BUN). Creatinine levels in the blood decreased in all the treatment groups (5mg/kg glibenclamide, 10, 30,100mg/kg KC) after week 3 compared with the control which suggests the effectiveness of these treatments in recovering kidney tissue damage after the third week of induction of DM and also suggests a non-toxic effect of the extract on the kidney. This supports work done by [34], which showed a significant decrease in blood creatinine levels after administration of flavonoids to induced diabetic rats since flavonoid was also screened in the KC extract in this study.

Blood urea nitrogen (BUN) also decreased in all the treatment groups (5mg/kg glibenclamide, 10, 30and 100mg/kg KC), which suggests that 10, 30 and 100mg/kg KC treatment groups reduced kidney tissue damage due to the presence of tannins and flavonoids in the KC extract[35].

Liver function test (LFT) was assessed by measuring Aspartate transaminase (AST), Alanine transaminase (ALT), Alkaline phosphatase (ALP), Gamma-glutamyl transferase (GGT) and Total bilirubin (BIT) after week 3 of treatment.

After the third week of treatment AST, ALT, ALP, GGT and BIT all decreased significantly in all the treatment groups (5mg/kg v glibenclamide, 10, 30 and 100mg/kg KC) compared with the control group which suggests improved liver functioning. It further explains the fact that damaged liver tissues of the control group were improved in the treatment groups from week 1 to week 3 explaining the effective treatment actions on liver repair by all the test groups which confirms work done by[36]. Decrease in AST and ALT suggest no hepatocellular damage to the liver tissues, whereas decrease in GGT and ALP suggest no cholestasis.

From the results negative untreated diabetic rats showed marked histological changes of liver sections. It was also observed that an increase in dose of extract (30-100mg/kg) of extract showed different degrees of hepatoprotective and regenerative effects on the hepatocytes of

the rats, with high dose (100mg/kg) showing the highest signs of regenerative potential of the extract. This finding agrees with work done by [14, 37].

The histopathological changes observed in the pancreas revealed islet degeneration of the negative control groups, while in the extract treated diabetic rats, the higher dose (100mg/kg) showed the highest degree of regeneration with cyto-architecture resembling that of the normal rats. The other doses (10 and 30 mg/kg extract), however showed moderate signs of regeneration (**figure 3**). Thus, the higher the dose, the greater the degree of regeneration of the beta cells of the islet. This finding agrees with other research works carried elsewhere<sup>24</sup> using different plant extract.

Histology of kidney sections of negative control rats showed tubular degeneration, necrosis, and distortion of cyto-architecture of renal corpuscles which seems to be reversed in the extract treated diabetic rats. This finding agrees with a work done by [38]

## CONCLUSION

The outcome of the experiment showed that the ethanol extract of *K. Crenata*, at 30 and 100 mg/kg body weight doses, lowered blood glucose and improved lipidemia by decreasing total cholesterol and LDL-C and increasing HDL-C. These dosages showed decrease in ALP, GGT, ALT, and AST and also showed reduction in total bilirubin. Therefore, the extract therefore contains anti-diabetic and some anti-nephropathic properties which may explain the herbal use of this plant for the treatment and management of DM and its other health complications. Hence, the active components of the extract hold promise for the production of a potent and standard herbal medicine for the management of DM, kidney and liver diseases and also has no toxic effect on the liver, pancreas and the kidney.

## COMPETING INTERESTS DISCLAIMER:

Authors have declared that no competing interests exist. The products used for this research are commonly and predominantly used products in our area of research and

country. There is absolutely no conflict of interest between the authors and producers of the products because we do not intend to use these products as an avenue for any litigation but for the advancement of knowledge. Also, the research was not funded by the producing company rather it was funded by personal efforts of the authors.

#### REFERENCES

1. Gale, J., *India's diabetes epidemic cuts down millions who escape poverty*. Bloomberg. Retrieved, 2012. **8**.
2. Giri, B., et al., *Chronic hyperglycemia mediated physiological alteration and metabolic distortion leads to organ dysfunction, infection, cancer progression and other pathophysiological consequences: an update on glucose toxicity*. *Biomedicine & Pharmacotherapy*, 2018. **107**: p. 306-328.
3. Koye, D.N., et al., *The global epidemiology of diabetes and kidney disease*. *Advances in chronic kidney disease*, 2018. **25**(2): p. 121-132.
4. Nouh, F., M. Omar, and M. Younis, *Gestational Diabetes Mellitus; Mother and Infancy outcome*. *pancreas*, 2017. **20**: p. 28-29.
5. Sarkar, B.K., et al., *Diabetes mellitus: A comprehensive review*. *Journal of Pharmacognosy and Phytochemistry*, 2019. **8**(6): p. 2362-2371.
6. Zhou, B., et al., *Worldwide trends in diabetes since 1980: a pooled analysis of 751 population-based studies with 4· 4 million participants*. *The Lancet*, 2016. **387**(10027): p. 1513-1530.

7. Zheng, Y., S.H. Ley, and F.B. Hu, *Global aetiology and epidemiology of type 2 diabetes mellitus and its complications*. Nature Reviews Endocrinology, 2018. **14**(2): p. 88.
8. Amoah, A.G., S.K. Owusu, and S. Adjei, *Diabetes in Ghana: a community based prevalence study in Greater Accra*. Diabetes research and clinical practice, 2002. **56**(3): p. 197-205.
9. Thomas, M.C., M.E. Cooper, and P. Zimmet, *Changing epidemiology of type 2 diabetes mellitus and associated chronic kidney disease*. Nature Reviews Nephrology, 2016. **12**(2): p. 73.
10. Bawah, A.T., et al., *A community based prevalence of type 2 diabetes mellitus in the Ho municipality of Ghana*. Journal of Public Health, 2019: p. 1-7.
11. Hernandez, A.F., et al., *Albiglutide and cardiovascular outcomes in patients with type 2 diabetes and cardiovascular disease (Harmony Outcomes): a double-blind, randomised placebo-controlled trial*. The Lancet, 2018. **392**(10157): p. 1519-1529.
12. Katsiki, N., D.P. Mikhailidis, and M. Banach, *Leptin, cardiovascular diseases and type 2 diabetes mellitus*. Acta Pharmacologica Sinica, 2018. **39**(7): p. 1176-1188.
13. Tavares, C.A.F., et al., *Screening for asymptomatic coronary artery disease in patients with type 2 diabetes mellitus*. Archives of Endocrinology and Metabolism, 2016. **60**(2): p. 143-151.
14. Khattab, H.A., N.S. Al-Amoudi, and A. Al-Faleh, *Effect of ginger, curcumin and their mixture on blood glucose and lipids in diabetic rats*. Life Science Journal, 2013. **10**(4): p. 428-442.
15. Schiffer, T.A. and M. Friederich-Persson, *Mitochondrial reactive oxygen species and kidney hypoxia in the development of diabetic nephropathy*. Frontiers in physiology, 2017. **8**: p. 211.

16. Yaribeygi, H., et al., *Oxidative stress induces renal failure: A review of possible molecular pathways*. Journal of cellular biochemistry, 2018. **119**(4): p. 2990-2998.
17. Chaudhury, A., et al., *Clinical review of antidiabetic drugs: implications for type 2 diabetes mellitus management*. Frontiers in endocrinology, 2017. **8**: p. 6.
18. Adinortey, M.B., et al., *Phytomedicines used for diabetes mellitus in Ghana: a systematic search and review of preclinical and clinical evidence*. Evidence-Based Complementary and Alternative Medicine, 2019. **2019**.
19. Mohammed, A., N.A. Koorbanally, and M.S. Islam, *Anti-diabetic effect of Xylopia aethiopica (Dunal) A. Rich.(Annonaceae) fruit acetone fraction in a type 2 diabetes model of rats*. Journal of ethnopharmacology, 2016. **180**: p. 131-139.
20. Iddrisu, I. and P. Chikwere, *Plants and mushrooms in the management of diabetes*. World Nutrition, 2020. **11**(1): p. 190-209.
21. Comalada, M., et al., *In vivo quercitrin anti-inflammatory effect involves release of quercetin, which inhibits inflammation through down-regulation of the NF- $\kappa$ B pathway*. European journal of immunology, 2005. **35**(2): p. 584-592.
22. Yalcin, H. and T.D. Çapar, *Bioactive compounds of fruits and vegetables, in Minimally Processed Refrigerated Fruits and Vegetables*. 2017, Springer. p. 723-745.
23. Zaidun, N.H., Z.C. Thent, and A. Abd Latiff, *Combating oxidative stress disorders with citrus flavonoid: Naringenin*. Life sciences, 2018. **208**: p. 111-122.
24. Uhegbu, F.O., et al., *Renal Protective Properties of Aqueous Extract of Bryophyllum pinnatum (Lam.) Oken Leaf against Petrol Vapour–Induced Toxicity on Male Albino Rats*. European Journal of Medicinal Plants, 2017: p. 1-8.
25. Crenata, K.I.V., *Vascular Effects of an Aqueous Extract of Kalanchoe Integra Var. Crenata (Andr.) Cuf Leaves: Reversal of Postischaemic Dysautoregulation in a Rat Model of Cerebral Ischaemia*. 2013.

26. Harbone, J., *Methods of Plant Analysis Chapter II In: Phytochemical methods: A guide to modern techniques of plant analysis* Toppan Company Ltd. Japan, 1973. **1**: p. 4-5.
27. Marinova, D., F. Ribarova, and M. Atanassova, *Total phenolics and total flavonoids in Bulgarian fruits and vegetables*. Journal of the university of chemical technology and metallurgy, 2005. **40**(3): p. 255-260.
28. Smith, J., et al., *Principles and practice in ethical review of animal experiments across Europe: summary of the report of a FELASA working group on ethical evaluation of animal experiments*. Laboratory Animals, 2007. **41**(2): p. 143-160.
29. Rao, G.M.M., et al., *Hepatoprotective effects of rubiadin, a major constituent of Rubia cordifolia Linn*. Journal of ethnopharmacology, 2006. **103**(3): p. 484-490.
30. Mezban, N.A. and A.M. Hussein, *Comparative study to some of the biochemical and histological effects of alkaloids extracts from Nerium oleander and Apium graveolens in females mice Mus musculus l*. 2015.
31. Ayoola, G., et al., *Phytochemical screening and antioxidant activities of some selected medicinal plants used for malaria therapy in Southwestern Nigeria*. Tropical Journal of Pharmaceutical Research, 2008. **7**(3): p. 1019-1024.
32. Grover, J., S. Yadav, and V. Vats, *Medicinal plants of India with anti-diabetic potential*. Journal of ethnopharmacology, 2002. **81**(1): p. 81-100.
33. Montilla, M.P., et al., *Antioxidant activity of maslinic acid, a triterpene derivative obtained from Olea europaea*. Planta medica, 2003. **69**(05): p. 472-474.
34. Wang, Y., et al., *Progressive adriamycin nephropathy in mice: sequence of histologic and immunohistochemical events*. Kidney international, 2000. **58**(4): p. 1797-1804.

35. Marwat, S.K., et al., *Useful ethnophytomedicinal recipes of angiosperms used against diabetes in South East Asian Countries (India, Pakistan & Sri Lanka)*. Pakistan journal of pharmaceutical sciences, 2014. **27**(5).
36. Nyblom, H., et al., *High AST/ALT ratio may indicate advanced alcoholic liver disease rather than heavy drinking*. Alcohol and alcoholism, 2004. **39**(4): p. 336-339.
37. Murugan, P. and L. Pari, *Antioxidant effect of tetrahydrocurcumin in streptozotocin–nicotinamide induced diabetic rats*. Life sciences, 2006. **79**(18): p. 1720-1728.
38. Gwim, E.C. and O.B. Eand oloyede, *Ethanollic extract of cashew leaves restores hepatic and renal integrity in streptozotocin-induced diabetic rats*. . Journal of pharmaceutical and biomedical sciences, 2011. **6**(01).

UNDER PEER REVIEW