

Case report

A SLOW FLOW ORAL VASCULAR MALFORMATION MANAGED BY SCLEROTHERAPY AND DIODE LASER - A CASE REPORT

Abstract

Low-flow vascular malformation includes capillary, venous and lymphatic malformation. Venous malformations commonly seen in the oral region affecting lips, tongue, buccal mucosa, and palate, appear as bluish to deep purple, soft, compressible, pulsatile lesion. Various treatment modalities such as sclerotherapy, surgical resection, laser therapy, cryotherapy, medical therapy can be utilized to manage low-flow vascular malformations. Sclerotherapy and laser are both effective in the management of vascular malformation. We are reporting a case of low flow vascular malformation managed by sclerotherapy with 3% sodium tetradecyl sulphate followed by diode laser 980nm. No case has been published in which sclerotherapy and laser has been utilized in the same lesion, making this case unique.

Introduction

Vascular anomalies or lesions consist of wide spectrum of congenital lesions of vascular origin.¹ Broadly it is classified into proliferative vascular tumors and nonproliferative vascular malformations.² In contrast to vascular tumour, vascular malformations (VM) are structural anomalies of blood vessels without endothelial proliferation.¹ VMs are usually present at birth but manifest at later age due to precipitating factors like localised trauma, classified into simple (capillary, venous, lymphatic arteriovenous malformation and arteriovenous fistulas) and combined (combination of two or more simple VMs).¹⁻³ Based on their hemodynamic flow characteristics, VMs can also be classified as high (arteriovenous malformation and arteriovenous fistulas) and low-flow lesions (capillary, venous, lymphatic).¹⁻³ These lesions can occur anywhere in the body including oral cavity. VMs are commonly found in the oral region, which encompasses the lips, tongue, buccal mucosa, and palate.¹ Capillary

malformation, sometimes termed as port wine stain, manifests as a large patch of purple or dark red.² Venous malformation appear as bluish to deep purple, soft, compressible, pulsatile lesion. Clinically these lesions blanch on pressure i.e. positive diascopy test. ^{1,2} Before beginning any intervention, the flow of these lesions must be confirmed with imaging modalities such as Doppler ultrasound and MRI angiography.³⁻⁴ Various treatment modalities such as sclerotherapy, surgical resection, laser therapy, cryotherapy, medical therapy can be utilized to manage low-flow vascular malformations.⁵ Factors like type, location, depth, and progression of the lesion determine the treatment method. Surgical resection usually has various potential limitations such as bleeding, incomplete resection, esthetic concern, scarring and functional impairment. Considering these limitations, alternative treatment modalities such as sclerotherapy, laser treatment are nowadays preferred.^{5,6}

Sclerotherapy involves injecting a sclerosant solution intralesionally, which causes tissue irritation, inflammation, endothelial damage with minimal thrombosis and tissue necrosis. These events eventually lead to fibrosis and tissue contracture, resulting in the disappearance of the lesion.⁶ There are different types of sclerosing agents that can be categorized by the chemical properties and method of action.⁷

Bleomycin, polidocanol (POL), and sodium tetradecyl sulfate (STS) are the most commonly used sclerosants for oral and maxillofacial vascular lesions.¹ Sodium 1-isobutyl-4-ethyl octyl sulfate (STS) is manufactured synthetically and commonly used as synthetic surfactant (soap).⁶ STS has shown its efficacy in the management of various oral lesions such as vascular malformation, pyogenic granuloma, lymphangioma, mucocele and Ranula.^{6,8}

Laser machine emits electromagnetic radiation through optical amplification, following the principle of spontaneous emission.⁹ The laser is absorbed selectively by hemoglobin and it also generates heat within the tissue, causing blood to coagulate, which is known as photocoagulation.^{5,10} Laser is utilized in managing VMs by laser excision, Transmucosal thermocoagulation and/or intralesional photocoagulation (ILP).^{11,12} Commonly used lasers in the management of vascular malformations include diode laser,

potassium–titanium phosphate (KTP) laser, neodymium–yttrium–aluminum–garnet (Nd:YAG) laser, pulsed dye laser, argon laser, and carbon dioxide (CO₂) laser.⁵

We are presenting a case of large venous malformation of buccal mucosa, successfully managed with sclerotherapy (3% Sodium tetradecyl sulphate) followed by transmucosal thermocoagulation with diode laser therapy (980nm).

Case presentation

A 24-year male patient reported to our department of dentistry, with complaint of bluish swelling of right inner surface of cheek for 1 year. The size was gradually increased until it reached its current size, and it is slowly increasing in size. On examination, multi-lobulated bluish purple swelling was appreciated in relation to right buccal mucosa measuring about 3.5x2cm in size, extending anteroposteriorly from retrocommissural region from 3.5cm posteriorly upto 45 region. Superoinferiorly extends from the 0.5cm superior to occlusal plane to 1.5cm inferiorly (Figure 1a). It was soft in consistency, nontender with feebly pulsatile. The lesion blanched on pressure (Positive diascopy test). Clinically, vascular malformation was given as provisional diagnosis. On Doppler ultrasound, few vascular structures with venous pattern are seen within hypoechoic lesion suggestive of slow flow vascular malformation (Figure 1b).

Sclerotherapy with 3% Sodium Tetradecyl Sulfate

After radiographic confirmation, Sclerotherapy was planned with 3% Sodium Tetradecyl Sulfate. The surgical procedure and its potential complications were thoroughly explained, along with their consent. After applying the surface anesthesia with 15% xylocaine spray, the patient was given an intralesional injection of 3 % STS solution. Once the lesion was clinically confirmed with positive aspiration of blood, the sclerosing agent was injected intralesionally at multiple sites. Using an insulin syringe, the injection begins at the periphery and then proceeds to the center of the lesion till the point of blanching. The lesion turns dark blue soon after injection (Figure 1c). Postoperatively, antibiotics and analgesics were prescribed. The patient experienced severe pain (VAS score 8) without any other complications. The patient was recalled two weeks later and there

was a 20% reduction in area (Figure 1d). This injection was repeated with 0.2ml STS (Figure 1e). The patient was reassessed every 10 days (Figure 1e-1i). A small ulcerative lesion was noticed 10 days after the second injection, which eventually healed (Figure 1f, 1g).

After 2 months of the second injection, a 50% reduction was appreciated (Figure 1i). Third session of injection was planned with 0.2ml. Soon after injection, ecchymosis with local edema was appreciated with moderate pain (VAS score 6) (Figure 1j). The patient was assessed on 10th and 21st day after 3rd injection. 80 % reduction was appreciated (Figure 1k.l). For residual lesion, transmucosal thermocoagulation with diode laser (980nm) was planned due to postoperative complications caused by sclerotherapy.

Transmucosal thermocoagulation with diode laser (980nm)

After Perilesional infiltration of local anaesthetic (2% lignocaine without epinephrine) treatment was performed with 980-nm diode laser (Ga-Al-As, DILAS, Germany; IndiLase, MEDSOL, Hosur, India) using the parameters listed in Table 1. The laser tip has kept 2mm distance from the lesion with glass slide, to prevent accidental perforation (Figure 2a). Irradiation was delivered in continuous and noncontact mode with initiated tip. The treatment progressed from the periphery to the central region with quick circular movements. To avoid deeper thermal damage, the tip was not held for long time at the same location. The laser site was also irrigated with cold physiological solution. The laser beam was moved to other areas, once the clinical sign of whitening was appreciated. The procedure was completed with whitening of the entire lesion along with 1-2 mm beyond the visible margins (Figure 2b). We ensured complete aseptic conditions, with both the patient and operators wearing protective eyeglasses. Analgesics were prescribed postoperatively. We prescribed a topical antiseptic solution (i.e., Betadine 2%) for oral rinsing. Patient was asked to refrain from eating hard or hot foods for the first 3 days post-intervention. Complete disappearance of the lesion was seen after 20 days of laser treatment (Figure 2c, 3). Only mild pain (VAS-02) was appreciated as post-surgical complications compared to sclerotherapy. No recurrence was appreciated in follow up period of 1.5year.

Discussion

For oral lesions, Sclerotherapy and laser therapy, both is proven to be a potent alternative to traditional surgical excision due to their various advantages.^{5,6} The advantages of sclerotherapy described in various literatures are simple, easily available, negligible blood loss, comparatively safe, no requirement of local anesthetic or postoperative dressing.⁶

A retrospective study concluded that the 3% STS sclerotherapy is effective in the treatment of various oral lesions including vascular malformations.⁶ Considering patients with VM, complete response seen in 55.6%, good response in 22.2%, moderate response in 11.1% and mild response in 11.1%.⁶ The results of another study showed complete resolution in 28.57, good response in 35.7 %, moderate response in 14.28 %, mild response in 14.28 % and no response in 7.14 % in VMs patients treated with intralesional injections of 3% STS.¹³

Transmucosal thermocoagulation involves the temperature (heat) induced coagulation through the mucosa. While passing through tissues, the lasers beam absorbes by hemoglobin and also produce heat that causes coagulation, thus termed as “photocoagulation”. Laser tip is kept at a distance of 2-3mm (noncontact mode).¹⁰ In contrast to this, intralesional photocoagulation (ILP) includes insertion of tip directly inside the lesion. Thus the energy released directly within the lesion.¹² The chances of bleeding and scarring is high in ILP¹⁴, thus we preferred TTP in our case.

In general, the advantages of laser therapy are increased patient comfort, bloodless dry operating field, bactericidal effect, lesser post-operative pain, lesser chances of scarring, lesser post-operative swelling and minimal local anaesthesia and lesser recurrence rate than scalpel surgery. Diode laser has an additional biostimulatory effect compared to other laser, which increases growth promoting tissue.⁹

Various literatures favored “Transmucosal thermocoagulation” for the management of low flow vascular malformation.^{5,14,15} A study compared the efficacy of sclerotherapy and

diode laser (TTP) in the management of low flow vascular malformation. Sclerotherapy group showed complete response in 90% and good response in 10% cases while laser group showed complete response in 80% and good response in 20% cases. Both modalities were effective in reducing size of the lesion although recurrences were observed more on laser group.⁵

Compared to laser treatment, Intralesional sclerotherapy may present with postoperative complications such as pain, ulceration, edema, Nicolau syndrome (ecchymosis followed by tissue necrosis) and chances of anaphylaxis.⁶⁻⁸ Postoperative complications like postoperative pain, edema was more on sclerotherapy group compared to laser group in a study.⁵ Sclerotherapy showed severe pain (VAS score-7-10) in 70 % cases, while most of the cases in laser group had only mild pain (VAS Score-1-4).⁵ Our case was in accordance of this study, our case also showed severe pain with edema with sclerotherapy compared to mild pain with laser.

Conclusion

Sclerotherapy and laser are both effective in the management of vascular malformation. Both can be used as a single treatment modality. If the lesion is extensive and if 2-3 injections cannot give complete elimination sclerotherapy, it can be followed by laser treatment similar to our case. No case has been published in which sclerotherapy and laser has been utilized in the same lesion, making this case unique. Further publication is required to make this technique more valid.

References

1. Shivhare P, Parihar A. Pigmented lesions. In: Shivhare P, Parihar A, editors. Textbook of Oral Medicine and Radiology. 2nd ed. Hyderabad: Paras Publisher; 2021. p. 329-362.
2. Wassef M, Borsik M, Cerceau P, Faucon B, Laurian C, Le Clerc N et al. Classification of vascular tumours and vascular malformations. Contribution of the ISSVA 2014/2018 classification. Ann Pathol. 2021;41(1):58-70.

3. Das A, Goyal A, Sangwan A, Bhalla AS, Kumar A, Kandasamy D et al. Vascular anomalies: nomenclature, classification, and imaging algorithms. *Acta Radiologica*. 2023;64(2):837-849.
4. Brahmbhatt AN, Skalski KA, Bhatt AA. Vascular lesions of the head and neck: an update on classification and imaging review. *Insights Imaging*. 2020;11(1):19.
5. Shivhare P, Haidry N, Sah N, Kumar A, Gupta A, Singh A et al. Comparative Evaluation of Efficacy and Safety of the Diode Laser (980 nm) and Sclerotherapy in the Treatment of Oral Vascular Malformations. *Int J Vasc Med*. 2022;2022:2785859.
6. Shivhare P, Singh V, Singh A. Use of Sodium Tetradecyl Sulphate for the Treatment of Oral Lesions. *JCMS Nepal*. 2019; 15(4) :276-80
7. Khunger N, Sacchidanand S. Standard guidelines for care: sclerotherapy in dermatology. *Indian J Dermatol Venereol Leprol*. 2011;77(2) :222-31.
8. Subramanyam S, Shivhare P. "Pyogenic Granuloma - A Simple Treatment Approach with Sclerotherapy". *Acta Scientific Dental Sciences*. 2021;5(3): 111-114.
9. Shivhare P, Haidry N, Sah N, Kumar A, Gupta A, et al. Comparative Evaluation of Efficacy and Safety of the Diode Laser (980 nm) and Sclerotherapy for the Treatment of Oral Pyogenic Granuloma. *Int J Dent*. 2022 Sep 17;2022:8269221
10. Angiero F, Benedicenti S, Romanos GE, Crippa R. Treatment of Hemangioma of the Head and Neck with Diode Laser and Forced Dehydration with Induced Photocoagulation. *Photomedicine and Laser Surgery*. 2008;26(2): 113-118.
11. Romeo U, Del Vecchio A, Russo C, Gaspare P, Gaimari G, Dominguez JA et al. Laser treatment of 13 benign oral vascular lesions by three different surgical techniques. *Med Oral Patol Oral Cir Bucal*. 2013;18(2):e279-e284.
12. Miyazaki H, Kato J, Watanabe H, Harada H, Kakizaki H, Tetsumura A et al. Intralesional laser treatment of voluminous vascular lesions in the oral cavity. *Oral Surg Oral Med Oral Pathol Oral Radiol Endod*. 2009 Feb;107(2):164-72.
13. Alakailly X, Kummoona R, Quereshy FA, Baur DA, González AE. The use of sodium tetradecyl sulphate for the treatment of venous malformations of the head and neck. *J Maxillofac Oral Surg*. 2015;14(2): 332-338.

14. Bacci C, Sacchetto L, Zanette G, Sivolella S. Diode laser to treat small oral vascular malformations: A prospective case series study. *Lasers Surg Med.* 2018;50(2):111-116.
15. Sarfi D, Adnane S, Haitami S, Ben Yahya I. Diode laser photocoagulation of intraoral (and perioral) venous malformations: Cases series. *Int J Surg Case Rep.* 2021;88:106436.

Tables

Table 1- The parameters used for the diode laser device

Type of laser	Diode laser (Ga-Al-As, DILAS, Germany; IndiLase, MEDSOL, Hosur, India)
Emission mode	Continuous mode with initiated tip
Contact/noncontact mode	Noncontact mode
Delivery system	400 µm, Polyamide coated Optical fiber
Wavelength	980-nm
power	2 watt
Energy density	1592.35 Jule/cm ²
Tip initiation	Yes
Voice confirmation	Yes

FIGURES

Figures

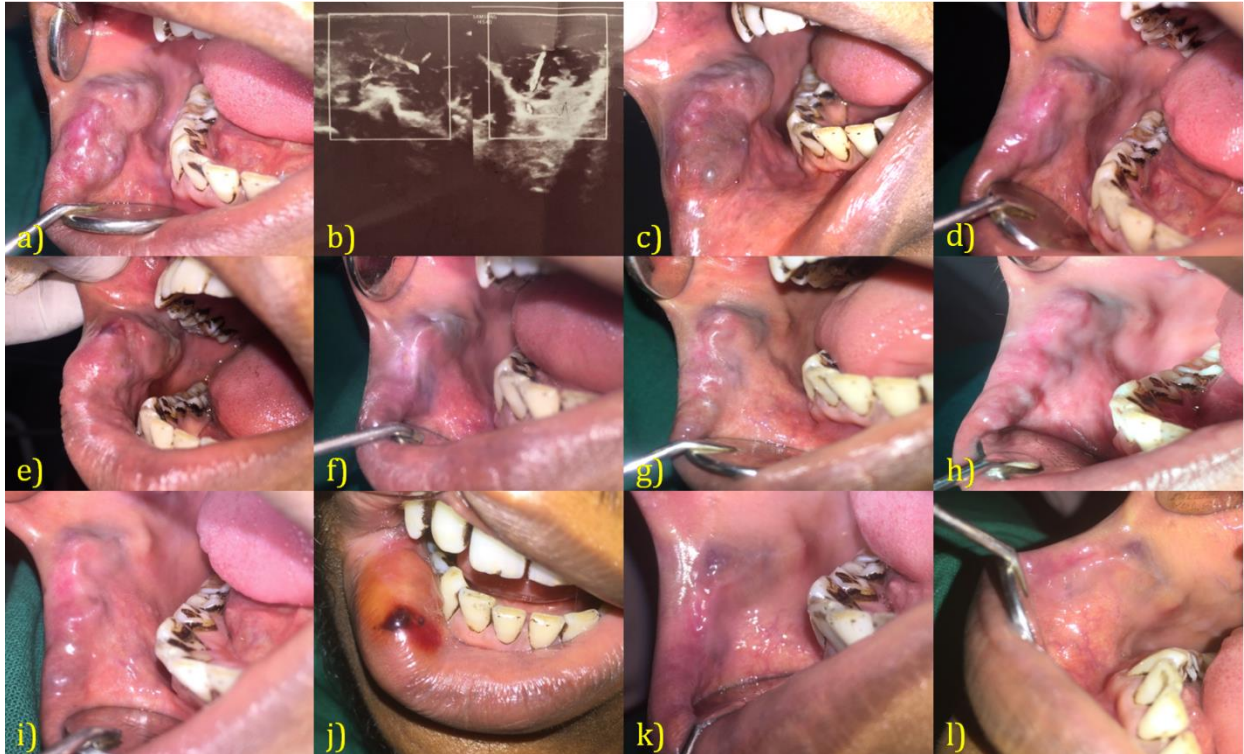

Figure 1- a) Presence of vascular malformation of right buccal mucosa. b) Doppler ultrasound suggestive of slow flow malformation c) The lesion turns dark blue soon after injection d) 20% reduction after 2 week e) post injection soon after second session f) 10 days after second session g) 20 days after second session h) 30 days after second session i) 40 days after second session j) third session of injection - Ecchymosis with local edema was appreciated k) 10 days after third session l) 21 days after third session.



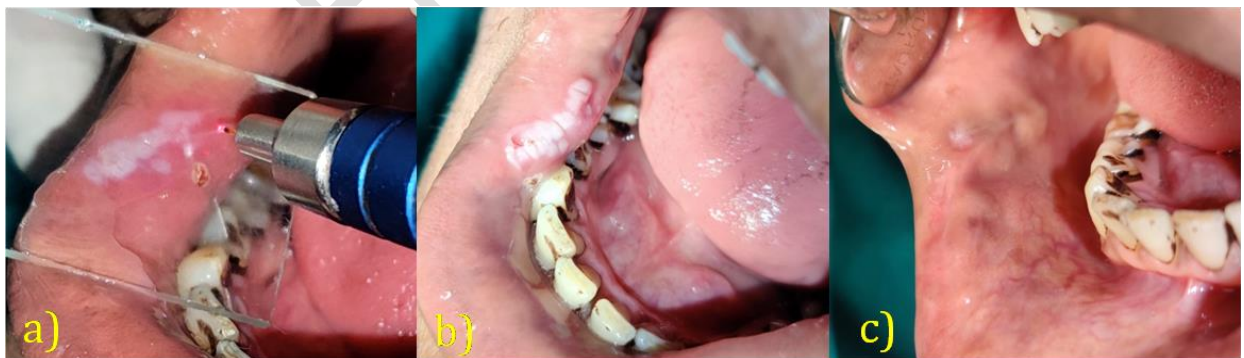

Figure 2- a) To perform TTP, The laser tip has kept 2mm distance from the lesion with glass slide, to prevent accidental perforation b) Procedure was completed with whitening of the entire lesion c) Complete disappearance of the lesion was seen after 20 days of laser treatment

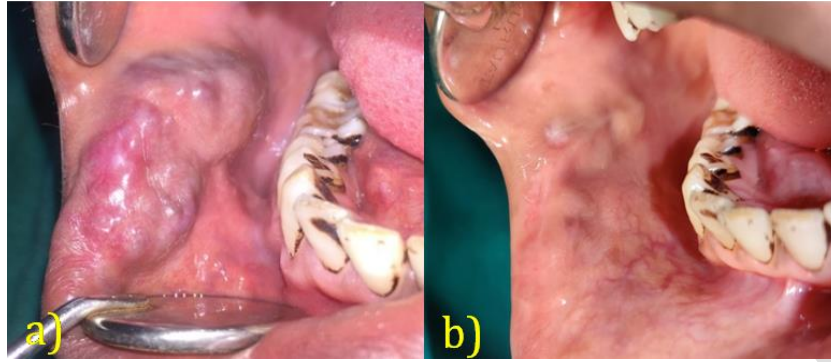

Figure 3- Pre and Post Treatment - Complete disappearance of the lesion

UNDER PEER REVIEW