

**Pheochromocytoma presenting as
decompensated dilated cardiomyopathy:**

A rare case report

ABSTRACT

A 57-year-old female patient was admitted to the hospital with symptoms of dyspnoea, oedema of the lower extremities, and atrial fibrillation.

Echocardiography demonstrated a dilated left ventricle with global hypokinesia and a left ventricular ejection fraction of 10%. The patient was treated for acute systolic heart failure decompensation with diuresis and afterload reduction. Unexpectedly, an abdominal CT scan revealed bilateral adrenal mass, and subsequent serum/urinary metanephrine tests indicated the presence of pheochromocytoma.

In conclusion, the presence of acute congestive heart failure resulting from the development of dilated cardiomyopathy, the aetiology of which remains uncertain, should prompt consideration of the potential existence of a pheochromocytoma. It is important to note that pheochromocytomas do not always manifest in accordance with the established triad of symptoms, which includes headache, palpitations and diaphoresis. Furthermore, catecholamines have been demonstrated to induce cardiomyopathy and, subsequently, to progress to congestive heart failure.

Keywords: acute congestive heart failure; pheochromocytoma; dilated cardiomyopathy;

1. INTRODUCTION

Pheochromocytoma is a rare tumour composed of chromaffin cells which secrete catecholamines. It is found in the adrenal medulla in 85% of cases.

The diagnosis is typically established as part of a comprehensive evaluation for hypertension or in the presence of the Menard's triad of symptoms (1).

In rare instances, pheochromocytoma may be identified through the investigation of dilated cardiomyopathy.

We present the case of a 57-year-old woman in whom a pheochromocytoma was identified subsequent to left heart decompensation with atrial tachycardia and dilated cardiomyopathy.

2. CASE PRESENTATION

This case study presents the case of a 57-year-old female patient with no specific pathological history and no cardiovascular risk factors other than age and menopause.

The patient was admitted for decompensation of the left heart, which was attributed to dilated cardiomyopathy with atrial fibrillation.

Upon examination, the patient was found to be conscious, dyspneic at rest, and to exhibit epigastric tenderness.

The patient's blood pressure was 16/10 mmHg, heart rate was 120 bpm/min, and the free oxygen saturation was 96%.

The patient exhibited crackles between the bases and mid-chest, as well as bilateral oedema of the lower limbs extending to the ankles.

An electrocardiogram was conducted, which revealed atrial fibrillation tachycardia at 139 beats per minute, with no additional concomitant indications (Figure 1).

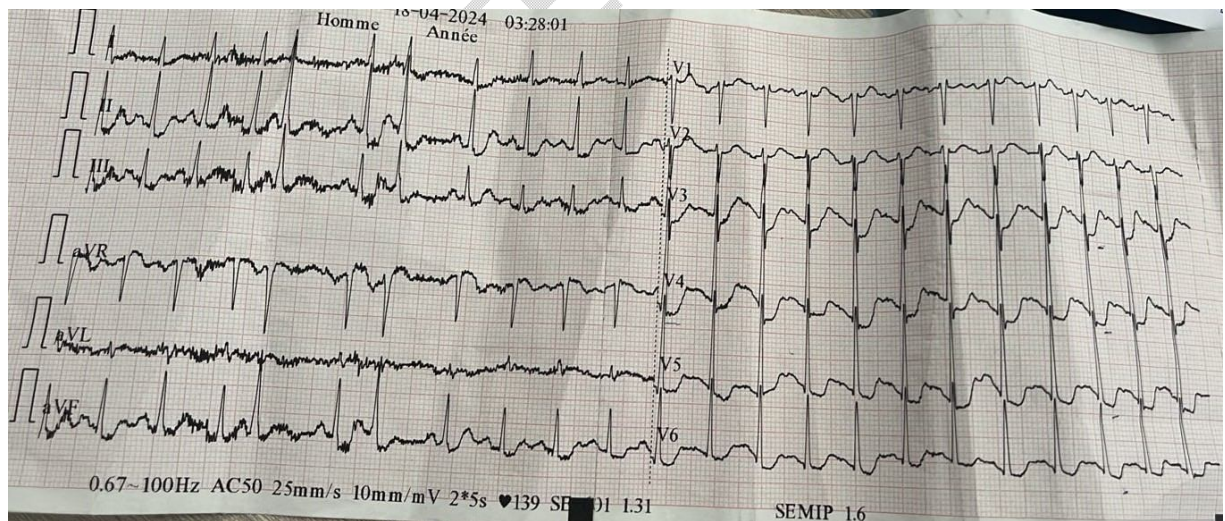

Figure 1: The electrocardiogram (ECG) demonstrates atrial tachycardia-fibrillation at a heart rate of 139 beats per minute (bpm).

An echocardiogram was conducted, which revealed a dilated left ventricle with global hypokinesia, LVEF 10%, with an intermediate probability of PAH (PAPS 60 mmHg), and no additional associated signs (Figure 2).

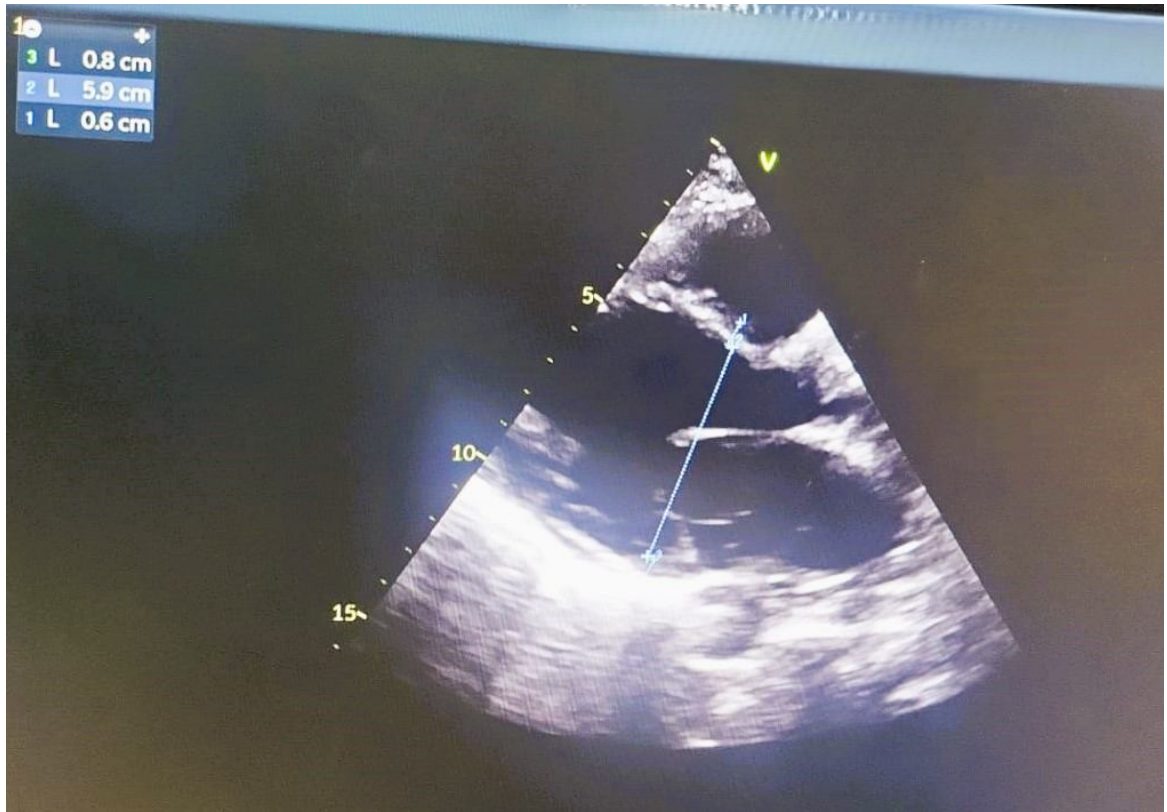

Figure 2: The ultrasound image demonstrates a dilated left ventricle.

The patient was initiated on Lasilix 240 mg SAP, with potassium supplementation, and a course of treatment for heart failure has been prescribed.

From a biological perspective, the patient exhibited hyperleukocytosis, reaching 12,000/mm³, and elevated CRP levels, at 160 mg/L. Additionally, the patient displayed normocytic normochromic anaemia, with a haemoglobin concentration of 10 g/dL.

The natremia and haemogram were within the normal range. The lipid profile was within the normal range.

The patient reported paroxysmal palpitations, sweating, and headaches.

An abdominal CT scan revealed the presence of bilateral adrenal adenomas, which may be indicative of a pheochromocytoma.

The urinary catecholamines revealed markedly elevated levels of adrenaline and noradrenaline, at 8.68 micromol/24h and 3.51 µmol/24h, respectively. The patient was initiated on oral antibiotics. It was recommended that this work-up be completed by coronary angiography, with the aim of investigating the aetiology of her dilated cardiomyopathy, before she underwent surgery.

3. DISCUSSION

A pheochromocytoma is a rare tumour of chromaffin cells, which are known to produce excess catecholamines. The prevalence of this tumour among patients with sustained hypertension is 0.05–0.1% (2).

It has been established that the majority of cases of heart failure in patients diagnosed with pheochromocytomas are indicative of a stress-induced cardiomyopathy, which is more commonly known as Takotsubo cardiomyopathy or broken heart syndrome (3).

The diagnosis of an unrecognised pheochromocytoma can prove challenging in this context.

Delby and colleagues reported the late discovery of a pheochromocytoma in two patients who had undergone heart transplantation for ischaemic dilated cardiomyopathy (4).

The diagnosis is typically made as part of an investigation into the cause of arterial hypertension or in the presence of the Ménard triad of symptoms.

Although the prognosis is often favourable following the removal of the tumour, it can also give rise to cardiovascular complications, some of which can be dramatic.

The pathophysiological mechanisms of adrenergic cardiomyopathy associated with pheochromocytoma remain unclear, giving rise to several hypotheses (5).

It remains uncertain as to the precise aetiology of cardiomyopathy in patients presenting with pheochromocytoma. There is evidence to suggest that the administration of exogenous epinephrine and norepinephrine has the potential to elicit a cardiotoxic effect, which is dependent on dosage (6).

The curative treatment is based on surgical removal of the tumour.

In several cases, the reversibility of cardiomyopathy after removal of the pheochromocytoma has been reported; however, this is only seen in cases of minimal myocardial damage and absence of generalised myocardial fibrosis (7).

Although surgical resection of the tumour is the optimal treatment, it is essential that patients be stabilised with sufficient α and β blockade prior to undergoing surgery.

As previously reported, cardiomyopathy associated with pheochromocytoma can be reversed by surgical removal of the tumour (8). It has been demonstrated that the heart failure induced by pheochromocytoma can be reversed by medical treatment alone, with the ejection fraction increasing from 10% to 55% over the course of 10 days of treatment with α -blockers and β -blockers (9).

4. CONCLUSION

This case study illustrates the importance of considering dilated cardiomyopathy as a potential indicator of pheochromocytoma. Early diagnosis and prompt treatment are crucial, given the significant risk of morbidity and mortality associated with these conditions.

DECLARATIONS :

CONSENT FOR PUBLICATION :

Written informed consent was obtained from the patients for publication of this case report and any accompanying images.

AVAILABILITY OF DATA AND MATERIAL :

All data generated or analysed during this study are included in this published article.

REFERENCES

1. Plouin PF, Degoulet P, Tugaye A, Ducrocq MB, Menard J. Dépistage du phéochromocytome chez quels hypertendus? Étude sémiologique chez 2585 hypertendus dont 11 ayant un phéochromocytome. *Nouv Presse Med.* 1981 Mar 7;10(11):869–72.
2. Manger WM. An overview of pheochromocytoma: history, current concepts, vagaries, and diagnostic challenges. *Ann N Y Acad Sci* 2006;1073:1–20.
3. Park JH, Kim KS, Sul JY, et al. Prevalence and patterns of left ventricular dysfunction in patients with pheochromocytoma. *J Cardiovasc Ultrasound* 2011;19:76–82.
4. Miles Dalby C, Burke M, Radley-Smith R, Banner NR. Pheochromocytoma Presenting After Cardiac Transplantation for Dilated Cardiomyopathy. *J Heart Lung Transplant.* 2001 Jul;20(7):773–5.
5. Tréguer F, Jeanneteau J, Rouleau F, Furber A. La myocardite aiguë, un mode de révélation peu fréquent du Phéochromocytome. *Rev Med Interne.* 2008 Dec;29(12):1050–3.
6. Mobine HR, Baker AB, Wang L, et al. Pheochromocytoma-induced cardiomyopathy is modulated by the synergistic effects of cell-secreted factors. *Circ Heart Fail* 2009;2:121–8.
7. Schürmeyer TH, Engeroff B, Dralle H, von zurMühlen A. Cardiological effects of catecholaminesecretingtumours. *Eur J Clin Invest.* 1997;27(3):189-195.
8. Salinas CL, Gomez Beltran OD, Sanchez-Hidalgo JM, et al. Emergency adrenalectomy due to acute heart failure secondary to complicated pheochromocytoma: a case report. *World J Surg Oncol* 2011;9:49.
9. Mulla CM, Marik PE. Pheochromocytoma presenting as acute decompensated heart failure reversed with medical therapy. *BMJ Case Rep.* 2012 Jul 19;2012:bcr2012006319. doi: 10.1136/bcr-2012-006319.