

Case report

Cystic lesion of the liver causing an extreme elevation in carbohydrate antigen 19-9: Simple biliary cyst

ABSTRACT

Aims: Carbohydrate antigen (CA) 19-9 is produced by epithelial cells in the pancreas, bile ducts, stomach, colon, uterus and salivary glands. It has been shown that CA 19-9 levels are also detected high in ovarian cysts, chronic renal failure, rheumatic diseases, thyroid diseases and some lung diseases, in addition to hepato-pancreatobiliary diseases. However, it is not clearly known whether there is a relationship between very high CA 19-9 results and the presence or severity of the disease.

Presentation of Case: In the case we present, a 56-year-old female patient underwent hepatectomy surgery due to a CA 19-9 value of 8634 U/mL and a giant cystic lesion detected in her liver. The pathology result was consistent with a "simple biliary cyst". CA 19-9 levels rapidly decreased in the postoperative period and were observed to have returned to normal in follow-ups.

Discussion and Conclusion: We frequently observe that CA 19-9 is elevated in healthy individuals due to unnecessary test requests. Since CA 19-9 is also known as a tumor marker, malignancy screenings or follow-up protocols are performed when high CA 19-9 levels are detected. Routine use of the CA 19-9 test as a screening tool is not recommended. However, it is beneficial to perform further examinations in patients with unexpectedly high levels.

Keywords: Biliary cyst, Carbohydrate Antigen 19-9, liver cyst, tumor marker

1. INTRODUCTION

Tumor markers are produced by the tumor itself or in response to the tumor. These can be measured in the blood or body secretions. An ideal tumor marker is expected to be tumor specific. However, it is desired that it does not increase in healthy individuals or benign diseases (1).

Carbohydrate antigen 19-9 (CA 19-9), also known as Sialyl Lewis-a, is one of the most commonly used tumor markers. CA 19-9 is produced by the pancreas, ductal cells in the biliary system, stomach, colon, endometrium and epithelial cells in the salivary glands. It can be detected high in pancreatic, biliary tract, hepatocellular and gastrointestinal malignant diseases. However, it is also known to increase in pancreatitis, pancreatic cysts, liver cysts, cholestasis, and some urological, pulmonary and gynecological benign diseases (2).

We present our case, who underwent surgery with a preliminary diagnosis of biliary cystadenoma, which showed a progressive increase in blood tests and a very high CA 19-9 level, and whose pathology result revealed a simple biliary cyst.

2. PRESENTATION OF CASE

A 56-year-old female patient with no history of any abnormalities was admitted to the general surgery clinic with intermittent right upper quadrant abdominal pain for a long time. Physical examination revealed no findings other than minimal tenderness in the right upper quadrant, and routine laboratory tests were within the normal reference range. Abdominal ultrasonography (USG) revealed an anechoic cystic lesion measuring 70 x 50 mm in the posterior right lobe of the liver. Indirect hemagglutination test performed for possible hydatid cyst was negative. CA 19-9 was measured as 3991 U/mL (0-27), alpha feto protein (AFP): 4.64 ng/mL (0-7), and carcinoembryonic agent (CEA): 3.44 µg/L (0-3.8). In thoracoabdominal computed tomography (CT), the cystic lesion in the liver was evaluated in favor of hydatid cyst, while abdominal magnetic resonance imaging (MRI) was evaluated as suspicious for biliary cystadenoma (Figure 1).

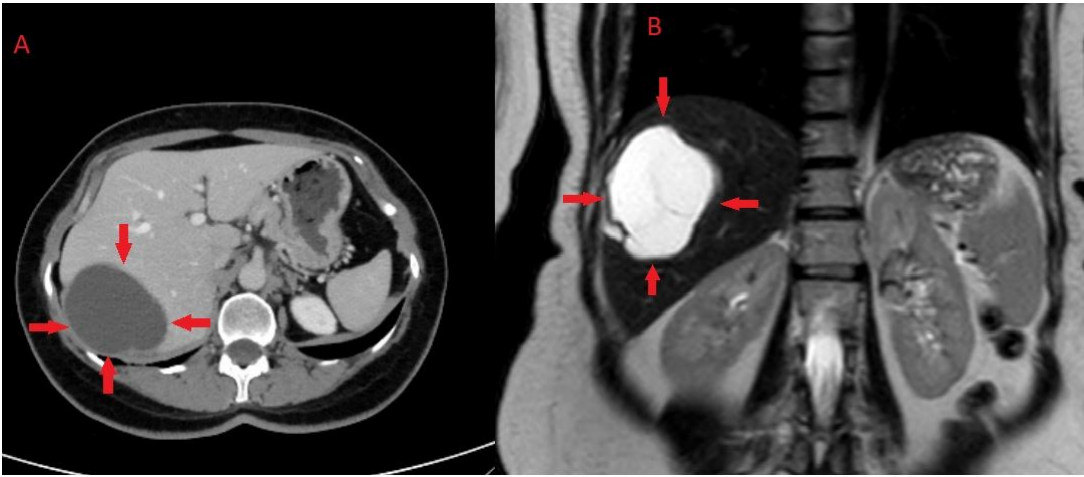

Figure 1. Image of cystic lesion in the liver by computed tomography(A) and magnetic resonance imaging(B).

The patient, whose CA 19-9 value increased to 8634 U/mL in a period of approximately six weeks, was taken to surgery with a liver resection plan. The patient was given adequate information before the surgery and an informed consent form was obtained for the surgery. A laparotomy was performed with a reverse L incision and posterior sectionectomy surgery was performed including liver segments 6 and 7 where the cyst was located. No complications were observed in the patient, who was followed up in the ward during the postoperative (PO) period. The CA 19-9 level studied at the 72nd hour PO was determined as 2946 U/mL. The patient, whose general condition was stable, was discharged on the 5th day PO. CA 19-9 values measured on the 10th and 20th days PO were determined as 1095 U/mL and 245 U/mL, respectively (Table 1).

Table 1. Preoperative and postoperative CA 19-9 laboratory results

CA 19-9 U/mL (0-27)			
Preoperatif		Postoperative	
First Measurement	3991	Day 3	2946
2nd week control	5698	Day 10	1095
4th week control	6192	Day 20	245
5th week control	7902	Day 90	21.2
6th week control	8634	Day 180	19.3

The pathology result of the surgical material was reported as "simple biliary cyst" (Figure 2).

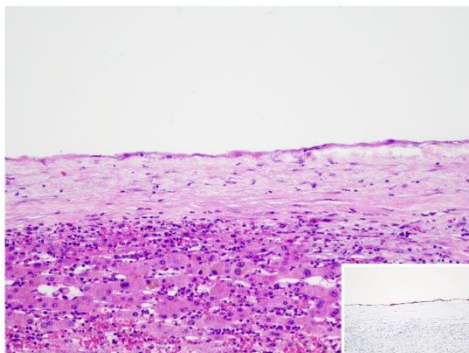

Figure 2. Positive cyst epithelium with keratin. (Hematoxylin-Eosin staining)

In the patient's PO 3rd and 6th month results, CA 19-9 was measured as 21.2 U/mL and 19.3 U/mL, respectively. The patient continues to be followed up without any problems.

3. DISCUSSION

CA 19-9 is not a specific marker for cancer, as it can be detected in both malignant and benign pathologies. Therefore, routine CA 19-9 testing is generally not recommended. In a study in which 33,867 people were screened, CA19-9 (>37 U/mL) elevation was detected in only 572 (1.7%) individuals. Only nine of these (1.8%) showed malignancy (3). Kim et al. reported in their study that cancer suspicion should be investigated if the initial CA 19-9 level is ≥ 80 U/mL or if there is a significant increase in CA 19-9 during the 3-month follow-up period (4). In patients with elevated CA 19-9, cystic liver lesions can be detected with abdominal imaging techniques such as USG, CT and MRI. Although simple cysts are the most common cystic liver disease, it is not always possible to distinguish complicated cysts, hydatid cysts, cystadenoma and cystadenocarcinoma (5). In the case we presented, both thoracoabdominal CT and abdominal MRI were used as a screening for possible malignancy due to the presence of very high CA 19-9. The prevalence of simple liver cysts (SHC) in the general population varies between 2.5% and 18%. It has been reported that the incidence of premalignant or neoplastic lesions in patients with symptomatic SHC can be up to 5% (5, 6). Polette et al. found in their study including 50 patients with radiological SHC that intracystic CA 19-9 value did not distinguish between simple cysts and cystic liver neoplasms. Therefore, they recommended surgical removal of the cyst wall and pathological analysis as the most effective treatment for symptomatic SHCs (6). Since the preliminary diagnosis of our case was evaluated as "biliary cystadenoma" in the multidisciplinary clinical council, a decision for surgical resection was made. Therefore, no intervention was required to measure intracystic CA 19-9 levels.

In recent years, laparoscopic fenestration technique has become prominent in the removal of SHCs. However, in these cases, there is an approximately 8% risk of conversion to open surgery and a 10-25% risk of recurrence during follow-up. Therefore, laparoscopic fenestration is recommended for easily accessible, superficial cysts, while open surgery is recommended for posteriorly located cysts or potentially malignant cases (7). We preferred the open surgical approach in our case because the cystic liver lesion was in the posterior segments. In a case where a right hepatectomy was performed with a preliminary diagnosis of biliary cystadenocarcinoma with a CA 19-9 level of 68.661 U/mL, a benign cyst adenoma was detected as a result of pathology. The CA 19-9 value of the same patient decreased to 484 U/mL on the 5th day of PO (8). Similarly, in our case, we found that the CA 19-9 levels, which increased progressively in the preoperative period, rapidly decreased in the postoperative period (Table 1).

4. CONCLUSION

Since the CA 19-9 test alone does not indicate the presence of a malignant or benign lesion, routine testing is not recommended. It is useful to perform radiological screening of patients with elevated CA 19-9 or to perform tumor marker

studies of patients with cystic lesions in the liver. Lesions considered premalignant or malignant should be surgically removed and the diagnosis should be confirmed with pathology.

CONSENT

"All authors declare that 'written informed consent was obtained from the patient (or other approved parties) for publication of this case report and accompanying images. A copy of the written consent is available for review by the Editorial office/Chief Editor/Editorial Board members of this journal.'"

ETHICAL APPROVAL (WHEREEVER APPLICABLE)

"All authors declare that this case report was approved by the Clinical Chief and was carried out in accordance with the ethical standards set forth in the 1964 Helsinki Declaration."

REFERENCES

- 1.Souza-Gallardo LM, de la Fuente-Lira M, Galaso-Trujillo R, Martínez-Ordaz JL. Persistent elevation of Ca 19-9 and an unexpected finding. A case report. *Cir Cir.* 2017 Sep-Oct;85(5):449-453 doi: 10.1016/j.circir.2016.07.003
- 2.Lee T, Teng TZJ, Shelat VG. Carbohydrate antigen 19-9 - tumor marker: Past, present, and future. *World J Gastrointest Surg.* 2020 Dec 27;12(12):468-490. doi: 10.4240/wjgs.v12.i12.468
- 3.Galli C, Basso D, Plebani M. CA 19-9: handle with care. *Clin Chem Lab Med.* 2013 Jul;51(7):1369-83. doi: 10.1515/cclm-2012-0744. PMID: 23370912.
- 4.Kim S, Park BK, Seo JH, Choi J, Choi JW, Lee CK, Chung JB, Park Y, Kim DW. Carbohydrate antigen 19-9 elevation without evidence of malignant or pancreatobiliary diseases. *Sci Rep.* 2020;10:8820.
- 5.Lantinga MA, Gevers TJ, Drenth JP. Evaluation of hepatic cystic lesions. *World J Gastroenterol.* 2013 Jun 21;19(23):3543-54. doi: 10.3748/wjg.v19.i23.3543. PMID: 23801855; PMCID: PMC3691048.
- 6.Polette D, Mills K, López-Domínguez F, Barrios O, Leiva D, Puig I, Ramos E, Lladó L. Diagnosis and treatment of hepatic cysts. Usefulness of intracystic tumor markers (CEA and CA 19.9). *Cir Esp (Engl Ed).* 2024 Jan;102(1):19-24. doi: 10.1016/j.cireng.2023.08.005. Epub 2023 Nov 20. PMID: 37980963.
- 7.Ozbalci GS, Tanrikulu Y, Erel S, Kismet K, Akkus MA. Giant simple hepatic cyst (a case report) and review of the literature. *Eur J Surg Sci.* 2010;1(2):53–57.
- 8.Scoggins CR, Moore D, Washington K, Wright JK, Chari RS. Supra-elevated CA 19-9 in a benign hepatic cyst adenoma. *HPB (Oxford).* 2004;6(1):43-4. doi: 10.1080/13651820310015806. PMID: 18333046; PMCID: PMC2020653.