A Caseof Severe CMV Colitis Complicatedwith MegacolonandPerforationinanImmunocompetent Prisoner

.

ABSTRACT

Aims and introduction: Cytomegalovirus (CMV) colitis often occurs in immunocompromised patients and those with inflammatory bowel disease, but only occurs occasionally in those without previous medical illness. Here we report on a patient without previous medical illness who presented acutely and was eventually diagnosed as CMV colitis.

Case presentation: A 44 year old prisoner had a one week history of diarrhea and abdominal pain, and presented in septic shock. Abdominal X-rays and CT scan showed marked colon dilatation. Although he had transient clinical improvement with intravenous Meropenem, he experienced clinical deterioration after 2 weeks, including episodes of acute lower gastrointestinal bleeding. Limited sigmoidoscopy revealed friable mucosa with diffuse ulceration. He then developed colon perforation and required partial colectomy, but died of septic shock shortly after. Histopathological examination of the biopsy and colectomy specimens revealed the diagnosis of CMV colitis.

Discussion: CMV colitis most often presents with diarrhea which can be acute or chronic, and may lead to lower gastrointestinal bleeding. Severe CMV colitis may result in toxic megacolon or perforation. Tissue biopsy for histopathological examination and immunostaining is the gold standard for diagnosis of CMV colitis. Once diagnosed, timely treatment with IV Ganciclovir is recommended.

Conclusion: This case highlights that CMV colitis should be considered in the differential diagnosis of severe colitis with colon dilatation, including in immunocompetent patients. Sigmoidoscopy should be considered in such cases to obtain tissue biopsies to confirm the diagnosis**.**

Keywords: Cytomegalovirus, colitis, megacolon, perforation, inclusion bodies

1. INTRODUCTION

Cytomegalovirus (CMV) is a common virus which infects between 60-70% of adults in industrialized countries[1,2]. It is a double-stranded DNA virus from the Herpesvirus family[1]. CMV infection is usually asymptomatic or causes only mild self-limiting symptoms in previously healthy people, with most infections occurring early in life[1,2]. After initial infection, CMV remains in a latent state in the body, but reactivation may then occur in patients who later become immunosuppressed[1,2]. The colon is among the commonest sites of CMV reactivation. CMV infection most commonly occurs in immunocompromised patients or those with underlying inflammatory bowel disease[3-8], in whom severe complications may occur. We report a case of severe CMV colitis presenting with toxic megacolon and perforation in a previously healthy prisoner.

2. CASE PRESENTATION

A 44 year old male with no prior medical illness presented to our emergency department with a 1 week history of watery diarrhea up to 12 times per day, and generalized abdominal pain. This was associated with vomiting for 1 day. He also claimed that he had fever for the past 3 days. There was no history of weight loss or appetite loss prior to that. At that

time, he was incarcerated in the local prison for 9 months for drug peddling. He admitted to a history of sexual promiscuity with multiple female partners, but denied intravenous drug abuse.

Upon presentation, he was in septic shock with an initial heart rate of 113 beats per minute and blood pressure of 73/59 mm Hgwhich required IV Noradrenaline infusion of 0.3 mcg/kg/min. He also had low grade fever of 37.6^{0} C. Physical examination revealed a mildly distended and diffusely tender abdomen with sluggish bowel sounds. Initial blood tests revealed a borderline raised white cell count (TWC) of 11.76 x 10^{9}/L which was neutrophil predominant, raised C reactive protein (CRP) of 248 mg/L, hypoalbuminemia of 22 g/L, hyponatremia(serum sodium of 118 mmol/L), and renal impairment (serum urea of 40.4 mmol/L and creatinine of 386 □ mol/L). He also had lactic acidosis with initial serum lactate of 5.5 mmol/L, pH of 7.35 and bicarbonates of 12.4 mmol/L. A plain abdominal X-ray showed loops of dilated and featureless large bowel. He then underwent a contrast enhanced CT abdomen which revealed adilated ascending colon and transverse colon, with enhancing mildly thickened walls in these parts of the colon and also the distal ileum, but no obstruction. At this point, he was diagnosed as infective enterocolitis, given fluid resuscitation, and started on intravenous Ceftriaxone and Metronidazole.

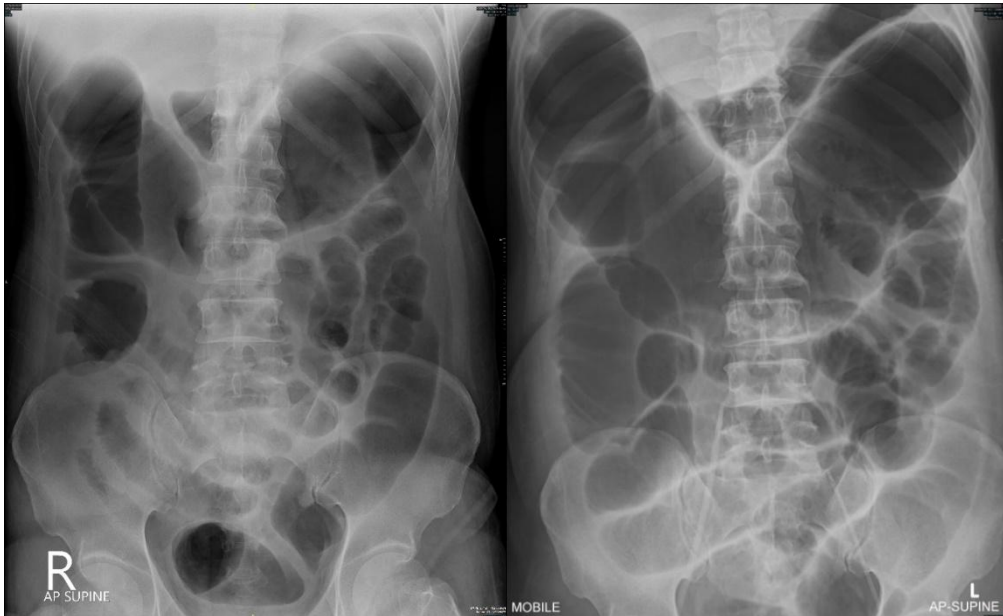

Figures 1 A and 1B: Patient abdominal X-ray on day 1 of admission (left) and day 6 of admission (right) showing grossly dilated and featureless colon

On the second day of admission, he had worsening abdominal distension and tenderness. He also had hypotension requiring uptitration of IV Noradrenaline infusion to 1.1 mcg/kg/min. Because of this, his antibiotics were changed to IV Meropenem. Haemodialysis was also performed due to persistent metabolic acidosis and uremia. Over the next few days, he developed thrombocytopenia whereby his platelet count dropped to a nadir of 41 x 10^{9}/L, and also coagulopathy with a prothrombin time ofup to 53.8 secs and INR of 4.41. His initial set of blood and stool cultures did not grow any pathogens. He was also found to be hepatitis B surface antigen (HBs Ag) positive, with an ALT of 22 IU/L and HBV DNA viral load of 53 IU/ml, while his anti-HCV and HIV antibodies were non reactive. He underwent a CT mesenteric angiography on day 4 of admission which showed generalized colon and distal ileum dilatation, but no features of mesenteric vessel thrombosis.

Subsequently, he appeared to show transient clinical improvement with reduced abdominal pain, and the treating physician was able to wean down his IV Noradrenaline infusion and wean off his oxygen. However, his abdomen was persistently distended with sluggish bowel sounds, and he had nasogastric tube aspirate of 50-100 mls per shift. Abdominal X-ray on day 6 of admission revealed increased dilatation of his transverse and ascending colon exceeding 8 cm, indicating megacolon. He was then started on total parenteral nutrition for 5 days, until he could tolerate small volumes of nasogastric tube feeding. His TWC decreased to 4.73 x 10^{9}/L and CRP reduced to 85 mg/L on day 6 of admission, with platelet count, coagulation profile and renal profile improving. On day 10 of admission, his antibiotics were de-escalated to IV Cefotaxime and Metronidazole.

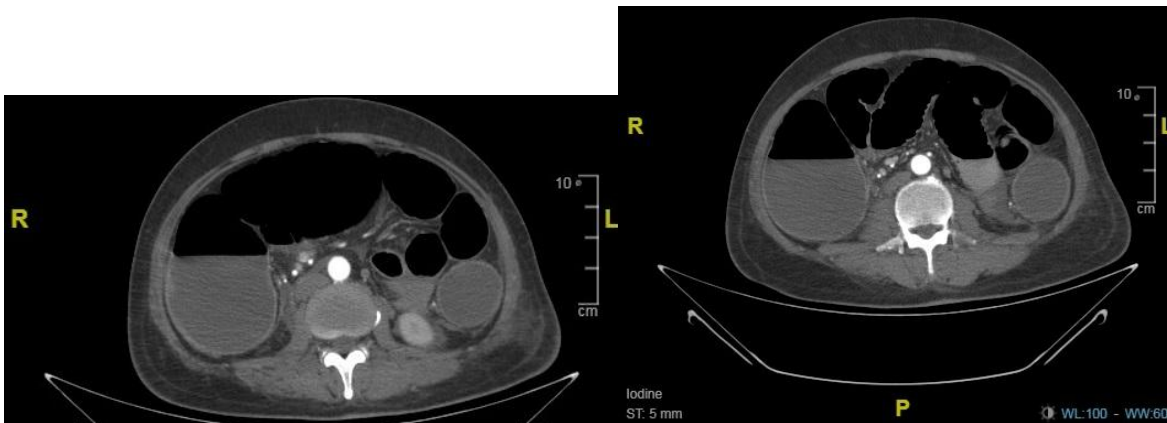

Figures 2A and 2B: Patient CT images showing dilated colon, taken on day 4 of admission

However, he then developed persistent high grade fever and tachycardia with hypotension from day 14 of admission, and had diarrhea of 3-5 episodes per day again from day 15. This was associated with leukopenia whereby his lowest TWC was 3.52 x 10^9/L, and CRP rise to 129 mg/L. Repeated blood and stool cultures did not grow any pathogens, and *Clostridium difficile* antigen was not detected in hisstool.

On day 20 of admission, he developed haematochezia associated with abdominal pain and lower abdominal tenderness upon palpation. His haemoglobin dropped to 7.9 g/dL, necessitating blood transfusion, with deterioration of renal function. After a repeat X-ray to rule out perforation, a limited sigmoidoscopy was performed on day 21 of admission, which showed diffuse ulceration and friable mucosa in his sigmoid colon and rectum, including deep ulcers. Biopsies were taken from theulcer edges. Based on these findings which could suggest ulcerative colitis, he was empirically started on IV Hydrocortisone 300 mg/day.

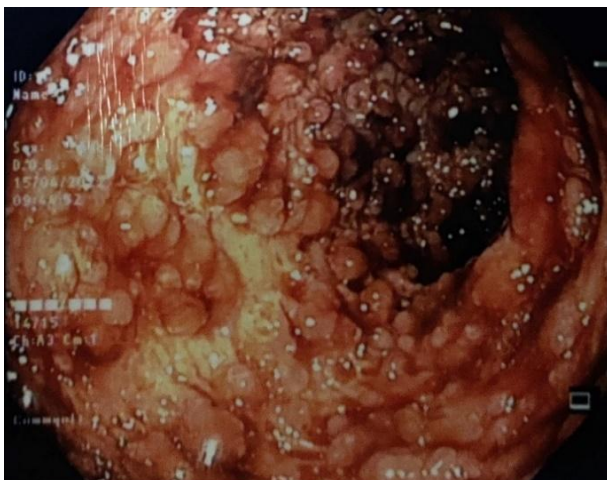

Figure 3. Patient endoscopy image showing many large deep ulcers with fissures in sigmoid colon.

On day 23 of admission, he had further episodes of haematochezia, and also worsening abdominal tenderness and distension with guarding. His hemoglobin dropped further to 6.2 g/dL, and he developed worsening coagulopathy and lactic acidosis. An urgent abdominal X-ray showed diffuse large bowel dilatation with double wall sign, indicating pneumoperitoneum. He was referred to theSurgical team, and a CT mesenteric angiography was then performed which showed extensive pneumoperitoneum indicating perforated viscus, but no active bleed into thebowel visualized. After blood and fresh frozen plasma transfusions, urgent laparotomy was performed. During surgery, long segment perforation of 5 cm in thedescending colon and a smaller perforation in thetransverse colon were noted, with friable and diffusely ulcerated colon wall. Primary closure of the perforation failed due to fragile colon wall, and thus a left hemicolectomybeginning from the mid transverse colon with stoma creation was performed. Following that, he developed fungemia with septic shock, persistent lactic acidosis and oliguric acute kidney injury. He rapidly deteriorated despite haemodynamicsupport with multiple vasopressors, change of antibioticsto Meropenem, addition of Anidulafungin, and haemofiltration on day 24. He died of septic shock on day 25.

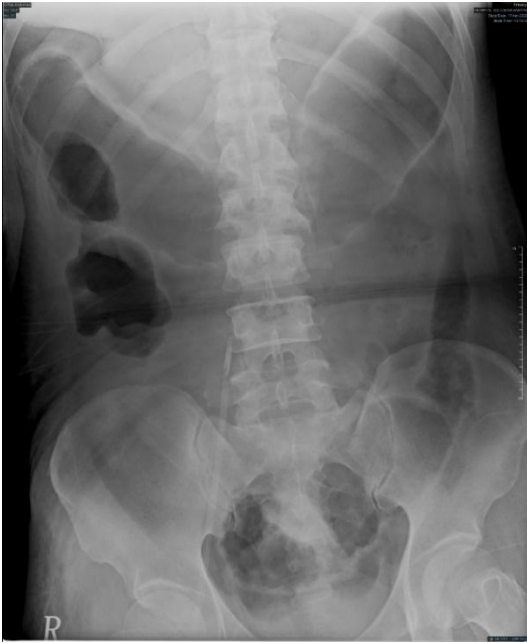

Figure 4: Abdominal X-ray taken on day 23 showing double wall sign

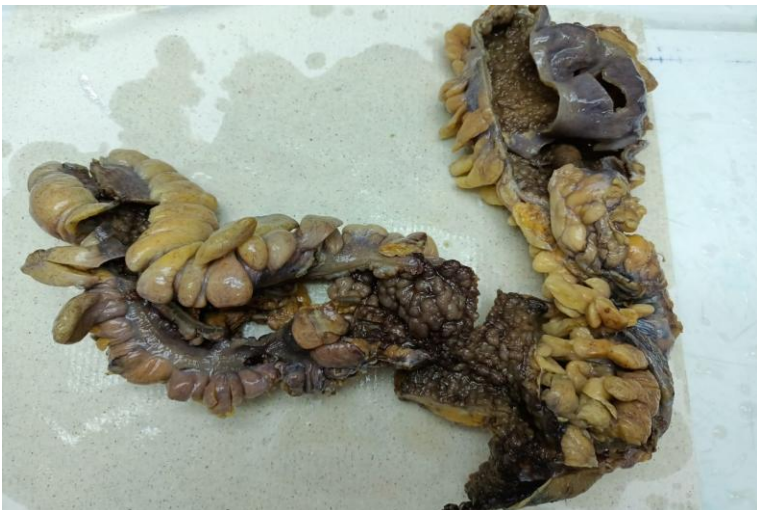

Figure 5. Partial colectomy specimen of left and transverse colon showing deep ulcers, fissuring and perforations.

Posthumously, histopathological examination of his colon biopsy showed fibrogranulation tissue with mixed inflammatory cell infiltration, occasional CMV inclusion bodies (these highlighted on haematoxylin and eosin staining) and positive CMV immunostaining, indicating CMV colitis. Subsequently, examination of his colon resection specimen showed several perforations, with the perforated edges displaying transmural necrosis with granulation tissue formation. There was also extensive mucosal ulceration including deep fissuring ulcers, and pseudopolyps ofthe intervening mucosa. Histopathological examination of the surgical specimen showed heavy ulcer infiltration by mixed inflammatory cells, many CMV inclusions at the ulcer bases, and positive CMV immunostaining. This confirms the diagnosis of severe CMV colitis.

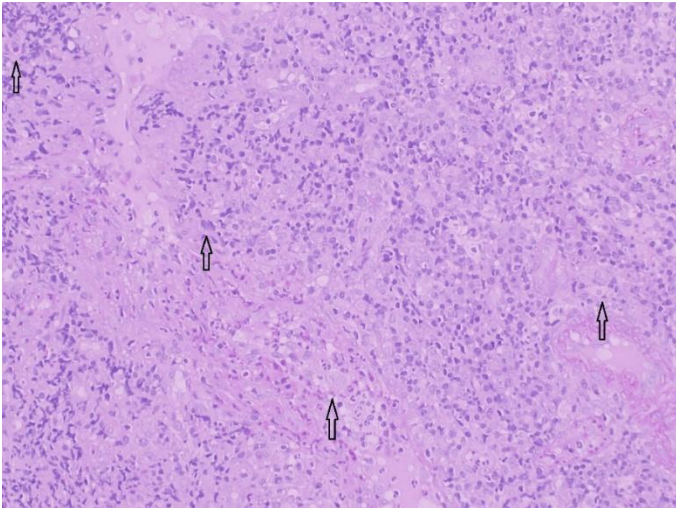

Figure 6. Occasional CMV inclusion bodies identified (arrows), with a background of mixed inflammatory cell infiltration, on histopathological examination (H&E staining, 20x magnification).

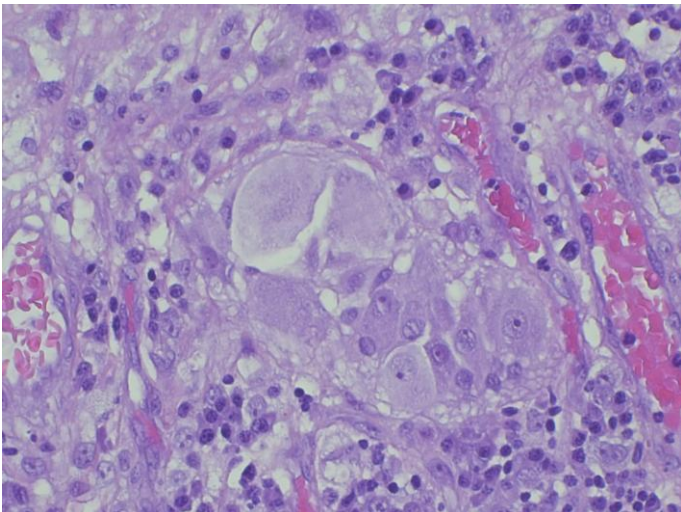

Figure 7. Close-up of CMV inclusion body (H&E staining, 100x magnification).

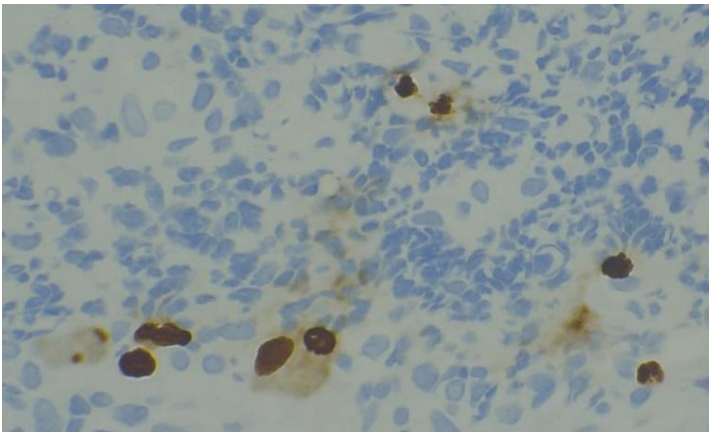

Figure 8. Positive CMV immunostaining on patient's colon biopsy sample

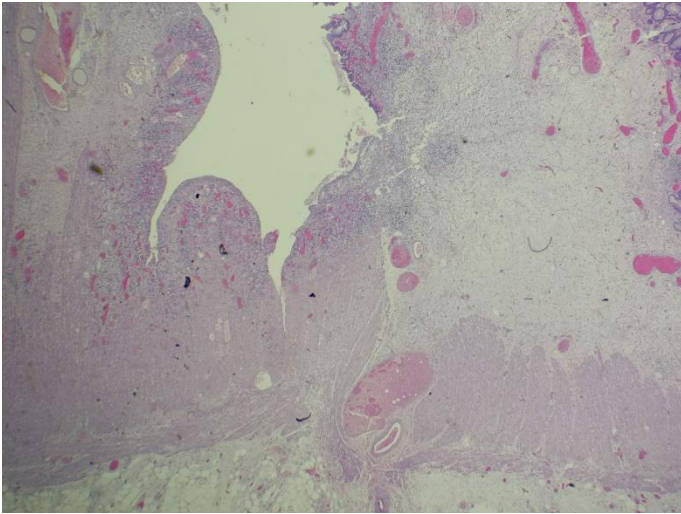

Figure 9. Microscopy of colon resection specimen showing a deep ulcer with transmural inflammatory infiltrate and areas of necrosis (H&E staining, 10x magnification).

3. DISCUSSION

Cytomegalovirus (CMV)infection of the gastrointestinal (GI) tract is usually associated with animmunocompromised state. CMV infection of almost every part of the GI tract has been reported. The majority of CMV infection of the GI tract is thought to be due to reactivation of latent infection, although primary infection may occur in severely immunocompromised patients[2]. Clinically manifested CMV disease in HIV infected patients usually presents in those with a CD4 count < 100 / □ L, with colitis being observed in 7.3% of these patients[3]. CMV infection of the GI tract often occurs in solid organ transplant recipients[4] and stem cell transplant recipients[5], who would have received intensive immunosuppressive therapy. Corticosteroid use within the last 1 month was also found to be associated with CMV colitis[6]. Use of anti-TNF necrosis alpha inhibitors was also reported to be associated with CMV colitis[7]. Localized mucosal immunosuppression can also lead to reactivation as CMV colitis, such as in underlying inflammatory bowel disease (IBD). In this setting, superimposed CMV infection was found to occur in 4.5% of patients with new onset ulcerative colitis (UC)[8], 13.8% in severe UC[9], and 25-27.3% in steroid refractory UC[9,10]. CMV colitis in immunocompetent patients who do not have underlying inflammatory bowel disease has been reported in the literature[11-13] but is uncommon.

Among the symptoms often reported in CMV colitis are acute diarrhea, chronic diarrhea, and often bloody diarrhea[1,6,14,15]. Concurrent fever has also been reported[6,15]. Some cases presented with acute lower gastrointestinal bleeding[14,15]. Findings seen on colonoscopy include mucosal inflammatory changes, friable mucosa, isolated or multiple discrete ulcers, aphthous ulcers, exudates, and mucosal sloughing[14,16]. Deep fissuring ulcers and pseudopolypoidal appearance have been reported in immunocompromised patients with CMV colitis[17], although these findings are more commonly seen in IBD. These findings may be superimposed on pre-existing IBD[18]. Toxic megacolon and perforation are complications of severe CMV colitis[14,15], and have been occasionally reported in immunocompetent patients[12]. These complications may be fatal.

Tissue biopsy is the gold standard for definitive diagnosis of CMV colitis[15,18,20]. CMV colitis is diagnosed by the presence of “owl-eye” basophilic intranuclear inclusion bodies in enlarged cells which can be seen onhaematoxylin and eosin staining, as well as positivity for CMV immunostaining[1,14]. Detection of CMV DNA by PCR in tissue biopsies and in the blood is another method to diagnose CMV infection[15,20]. However, in this case, as patient had diffusely dilated colon and ill conditionleading to increased risk of perforation, a gentle limited sigmoidoscopy will suffice. According to the 3rd European Consensus on Diagnosis and Management of Ulcerative Colitis, a flexible sigmoidoscopy is recommended to confirm the diagnosis of severe colitis and exclude CMV infection[18].

Once diagnosed, IV Ganciclovir at a dose of 5 mg/kg every 12 hourly for 2-3 weeks is the treatment of choice[19]. The 2014 European Evidence-based Consensus also recommends Ganciclovir for 2–3 weeks as the therapy of choice for CMV infections in IBD patients[20]. After 3–5 days, a switch to oral Valganciclovir for the rest of the 2- to 3-week course may be considered[20].

This case highlights that in non-resolving acute infective colitis despite adequate duration of broad spectrum antibiotics, a colonoscopy, or sigmoidoscopy if patient is unfit for colonoscopy, has a role to ensure that other forms of colitis such as CMV colitis in this case, or ulcerative colitis are not missed. The possibility of CMV colitis should be kept in mind in patients who have toxic megacolon. Timely treatment is recommended once CMV colitis is diagnosed, to avoid poor outcomes as in our patient.

Another point to highlight is that our patient initially presented in septic shock with a slightly raised white cell count but he had a transient improvement with IV antibiotics. It may be possible that he initially had a bacterial colitis, but his severe condition and septicemia caused a reactivation of CMV in his colon, subsequently leading to CMV colitis.

Reactivation of CMV infection at various sites have been reported in the literature in patients with critical illness, including those with sepsis[21]. There have been numerous studies indicating that immunocompetent but critically ill patients developed CMV reactivation as defined as detection of CMV DNA or antigen in blood samples[21,22]. There is evidence that CMV reactivation in immunocompetent adults with critical illness is associated with worse clinical outcomes, including increased all-cause mortality, increased duration of mechanical ventilation, and longer length of stay[23].

4. CONCLUSION

Severe CMV colitis in an immunocompetent patient is rare, but can lead to complications of megacolon, septic shock and perforation. This case highlights that CMV colitis should be considered as a differential diagnosis in severe infective colitis with colon dilatation, even in an immunocompetent patient. High index of suspicion is important, and after abdominal imaging, sigmoidoscopy with biopsies should be cautiously performed to confirm the diagnosis. Early diagnosis with early initiation of antiviral treatment once CMV infection is confirmed, is recommended.

ACKNOWLEDGEMENTS

We sincerely thank the endoscopy unit, radiology department and pathology department of Hospital Sultanah Bahiyah, Alor Setar, Malaysia, for providing the images used in this article. There are no sponsors for the production of this article.

CONSENT

We declare that written consent was obtained from the patient's next-of-kin for the publication of this case report and the accompanying images.

REFERENCES

1 Gupta M, Shorman M. Cytomegalovirus in StatPearls. http://ncbi.nlm.nih.gov/NBK459185 Accessed on 2 July 2023

2 Dioverti MV, Razonable RR. Cytomegalovirus. *MicrobiolSpectr.*2016 Aug; 4(4). doi: 10.1128/microbiolspec.DMIH2-0022-2015

3 Cheung TW, Teich SA. Cytomegalovirus infection in patients with HIV infection. *Mt Sinai J Med*, 1999 Mar; 66(2):113-24

4 Lumbreras C and Manuel O et. al. Cytomegalovirus infection in solid organ transplant recipients. *Clin Microbiol Infect*, 2014; 20(7): 19-26

5 Vivek Bhat et. al. Cytomegalovirus infection in the bone marrow transplant patient. *World J Transplant*, 2015 Dec; 5(4): 287-291

6 Jae-Hoon Ko and Kyong Ran Peck et. al. Clinical presentation and risk factors for cytomegalovirus colitis in immunocompetent adult patients. *Clin Infect Dis*, 2015 Mar; 60(6): e20-e26

7 Ismail Sari and Merih Birlik et. al. Cytomegalovirus colitis in a patient with Behcet's disease receiving tumour necrosis alpha inhibitory treatment. *World J Gastroenterol*., 2008 May; 14(18): 2912–2914

8 Kim JJ, Simpson N, Klipfel N. Cytomegalovirus infection in patients with active inflammatory bowel disease. *Dig Dis Sci*, 2010; 55: 1059-1065

9 Maconi G, Colombo E, Zerbi P. Prevalence, detection rate and outcome of cytomegalovirus infection in ulcerative colitis patients requiring colonic resection. *Dig Liver Dis*, 2005; 37(6): 418-423.

10 Kambham et. al. Cytomegalovirus infection in steroid-refractory ulcerative colitis: A case-control study. *Am J Surg. Pathol*., 2004 Mar; 28(3): 365-373

11 Al Mahdy H. Cytomegalovirus colitis in immunocompetent individual. *J. Clin. Patho*, 1998; 51: 475-476

12 Inayat F et. al. Cytomegalovirus colitis in immunocompetent patients. *Cureus*, 2016 Nov; 8(11): e869

13 Klauber E, Briski LE, Khatib R. Cytomegalovirus colitis in the immunocompetent host: an overview. *Scand J Infect Dis.* 1998; 30:559-564
14 Einbinder Y, Wolf D.G. et. al. The clinical spectrum of cytomegalovirus colitis in adults. *Aliment. Pharmacol Ther*., 2008; 27: 578-587
15 Baniak N, Kanthan R. Cytomegalovirus Colitis: An uncommon mimicker of common colitides. *Arch Pathol Lab Med*., 2016; 140(8): 854-858
16 Yoon, J., Lee, J., Kim, D.S. et al. Endoscopic features and clinical outcomes of cytomegalovirus gastroenterocolitis in immunocompetent patients. *Sci Rep*, 2021; **11**: 6284
17 Roskell D. E. et. al. HIV associated cytomegalovirus colitis as a mimic of inflammatory bowel disease. *Gut,* 1995;37**:**148-150.
18 Magro F et. al. Third European evidence based consensus on diagnosis and management of ulcerative colitis: Part 1. *J Crohn's Colitis*. 2017: 649-670.
19 Kandiel A, Lashner B. Cytomegalovirus colitis complicating inflammatory bowel disease. *Am J Gastroenterol.* 2006; 101:2857–2865
20 Rahier JF, Magro F, Abreu C, et al. Second European evidence-based consensus on the prevention, diagnosis and management of opportunistic infections in inflammatory bowel disease. *J Crohns Colitis.* 2014;8:443–468
21 Alyazidi et al. The potential harm of cytomegalovirus infection in immunocompetent critically ill children. *Front. Pediatr.* 2018, April; 10:6:96
22 Frantzeskaki FG et al. Cytomegalovirus reactivation in a general, non-immunosuppressed intensive care unit population: incidence, risk factors, associations with organ dysfunction, and inflammatory biomarkers. *J Crit Care*, 2015 Apr; 30(2):276-81.
23 Limaye AP, Boeckh M. CMV in critically ill patients. *Rev Med Virol.*, 2010; 20:372-9