

MYOCARDIAL INFARCTION SEEN TARDIVELY COMPLICATED BY VENTRICULAR SEPTAL RUPTURE EXTENDING TO THE RIGHT VENTRICLE: A DILEMMATIC SCENARIO

Abstract

Ventricular septal rupture (VSR) is an uncommon but well-recognized mechanical complication of acute myocardial infarction (MI). Mortality without intervention is 70% in intrahospital at 30 days, and 90% at one year due to cardiogenic shock. Transthoracic echocardiography (TTE) is the choice tool in the diagnosis and evaluation of VSR. We report an original case of a 72-year-old patient diagnosed with myocardial infarction of the inferior wall of the left ventricle, complicated by the rupture of its basal segment aneurysm extending to the right ventricle. After which standard drug treatment was prescribed. Inferior wall myocardial infarction complicated with VSR at its basal segment is a rare mechanical complication of MI and this clinical case shows a rare location of VSR compared to forms described in the literatures. On the third day, the patient died from refractory cardiogenic shock, and neurological complications which could have been prevented by surgery. Treatment of VSR secondary to MI is an emergency based on either an open heart surgery or percutaneous intervention in order to reduce morbi-mortality rate.

Keywords: False aneurysm, Ventricular septal Rupture, Myocardial Infarction, Echocardiography.

Introduction

The incidence of ventricular septal rupture (VSR) represents 0.2% of all ST segment elevation Myocardial Infarction (STEMI), compared to 1-2% before the start of the revascularization era percutaneous [1,2,3]. Ventricular septal rupture (VSR) is an uncommon but well-recognized mechanical complication of acute myocardial infarction (MI). Seen with anterior or inferior MI, it carries a poor prognosis [4]. Mortality without intervention is 70% in intrahospital at 30 days, and 90% at one year. After surgical or percutaneous closure, mortality is 30-40% at 30 days [1,5]. Risk factors for development of a post-infarction VSR are advanced age, female sex, high blood pressure, no history heart attack and late presentation to emergency [6]. Advances in echocardiography, including Doppler and multiplane transesophageal imaging, now enable the reliable diagnosis, localization and quantification of intracardiac shunting in patients with VSR [4,7]. Despite the increasing use of surgery and the reasonable long-term prognosis for most surgical survivors, most patients with VSR secondary to myocardial infarction and cardiogenic shock (CS) do not survive [4,8]. We hereby report a case of an adult man who consulted lately at the emergency department for chest pain and dyspnoea complicated with cerebral vascular accident, diagnosed with VSR secondary to an infero-basal myocardial infarction seen tardively. Patient died 72 hours prior to admission due to refractory cardiogenic shock.

Case Report

A 72 years-old male patient, known active smoker for 40 packet years with a 3 years medical history of poorly monitored hypertension due to non-adherence to his medical treatment, admitted to the emergency room for atypical chest pain with acute dyspnea.

The onset of symptoms dates 10 days prior to his admission with the appearance of non-typical anginal chest pain with stage III dyspnea according to the NYHA-scale (New York Heart Association) in a context of apyrexia and deterioration in general condition (anorexia, weight loss of 10kg). Due to rapid worsening of symptoms patient finally consults at the emergency department.

The patient was initially attended at the emergency room, the clinical evaluation of which showed a conscious patient with a Glasgow score of 15/15, with neither sensory nor motor deficit. His systolic blood pressure was 110mmHg and diastolic of 80mmHg, a heart rate of 90 beats per minute(bpm), saturation of 93% ambient air, oliguria, without signs of cardiogenic shock. Patient was orthopnea with a persistent localized Basi thoracic chest pain, associated with signs of left heart failure, bilateral and symmetrical crackles at the bases and mid fields of the lungs. Cardiac auscultation reveals a left parasternal holosystolic murmur audible at left bord of the manubrium.

The rest of the clinical examination notes a cachectic state and a diffuse mucocutaneous subicter.

The electrocardiogram shows a regular sinus rhythm, with non-progressive ST segment elevation at the infero-basal leads with lateral mirror image, electrical left ventricular hypertrophy (LVH) with secondary repolarization disorders (Figure 1).

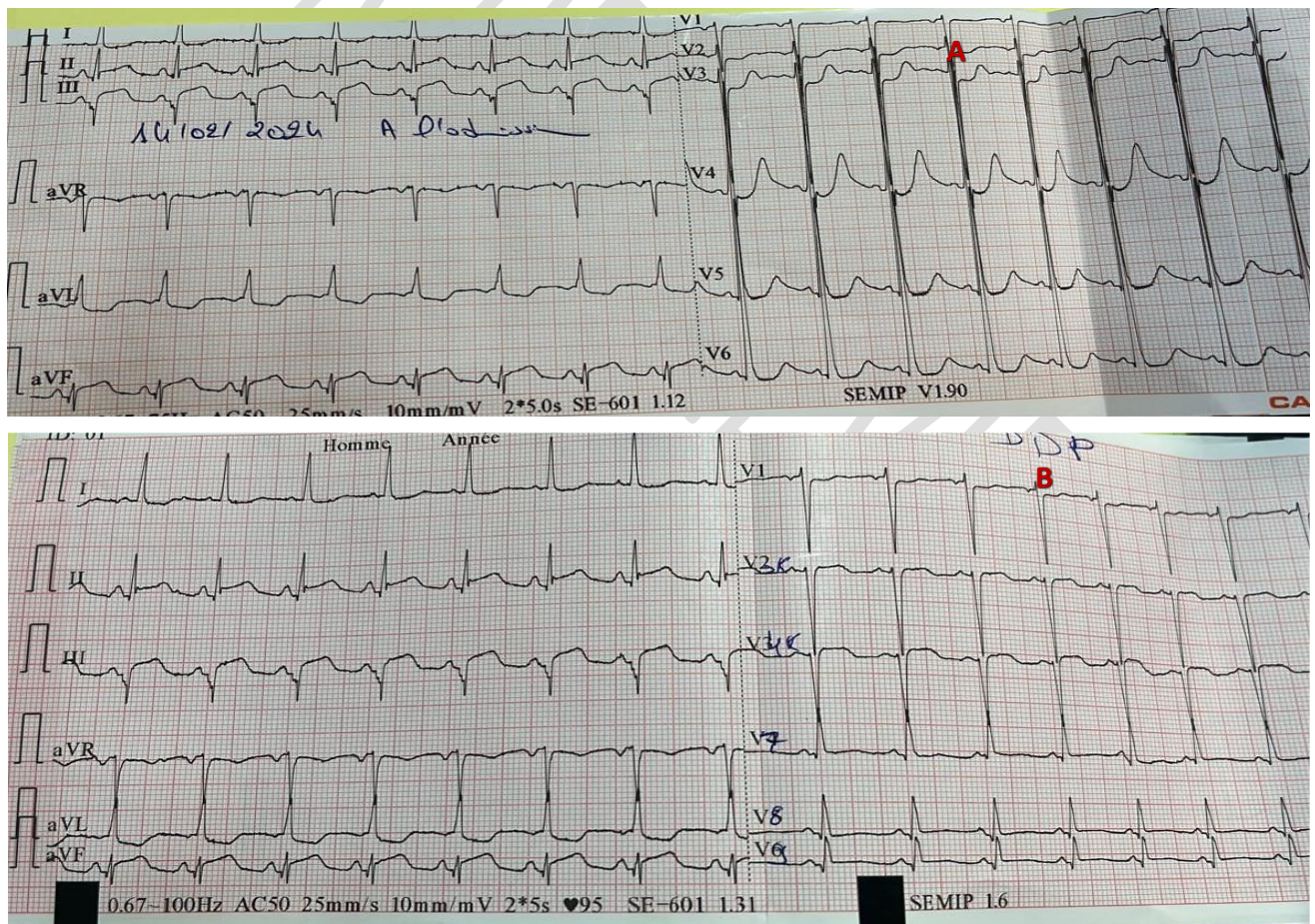

Figure 1A and B: 12 leads Electrocardiogram (EKG): Showing a regular sinus rhythm, with non-progressive ST segment elevation at the infero-basal leads with lateral mirror image, electrical left ventricular hypertrophy (LVH) with secondary repolarization disorders

The transthoracic echocardiography performed showed a hyperkinetic left ventricle with a left ventricular ejection(LVEF) fraction of 64%,Global longitudinal strain of -16.3%, concentric left ventricle hyperthrophy (septal wall mesaured 12mm and Posterior wall 14mm) with a brilliant appearance of the interventricular septum (Figure 2).

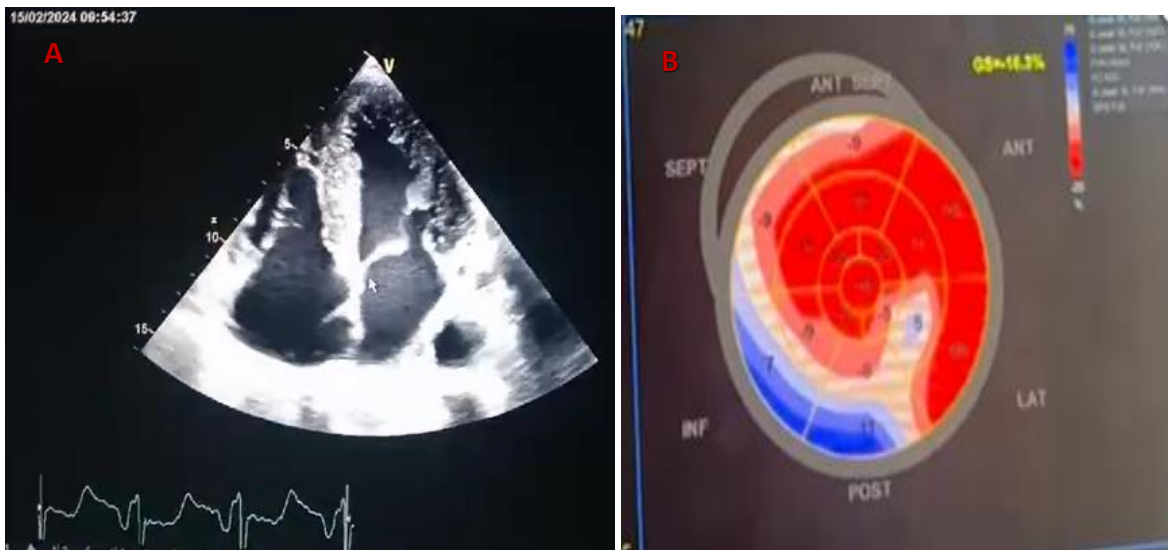

Figure 2 A and B : Transthoracic echocardiography (TTE) showing a hyperkinetic left ventricle with a left ventricular ejection(LVEF) fraction of 64%,Global longitudinal strain of -16.3%, concentric left ventricle hyperthrophy with a brilliant appearance of the interventricular septum.

We noted a false aneurysm of the basal segment of the infrieur wall of the left ventricle with a surface area of 21cm², ruptured in the right ventricle (RV) creating a restrictive muscular ventricular septal defect (VSD) with a trans defect Gradient of 94mmHg (Figure 3, 4).

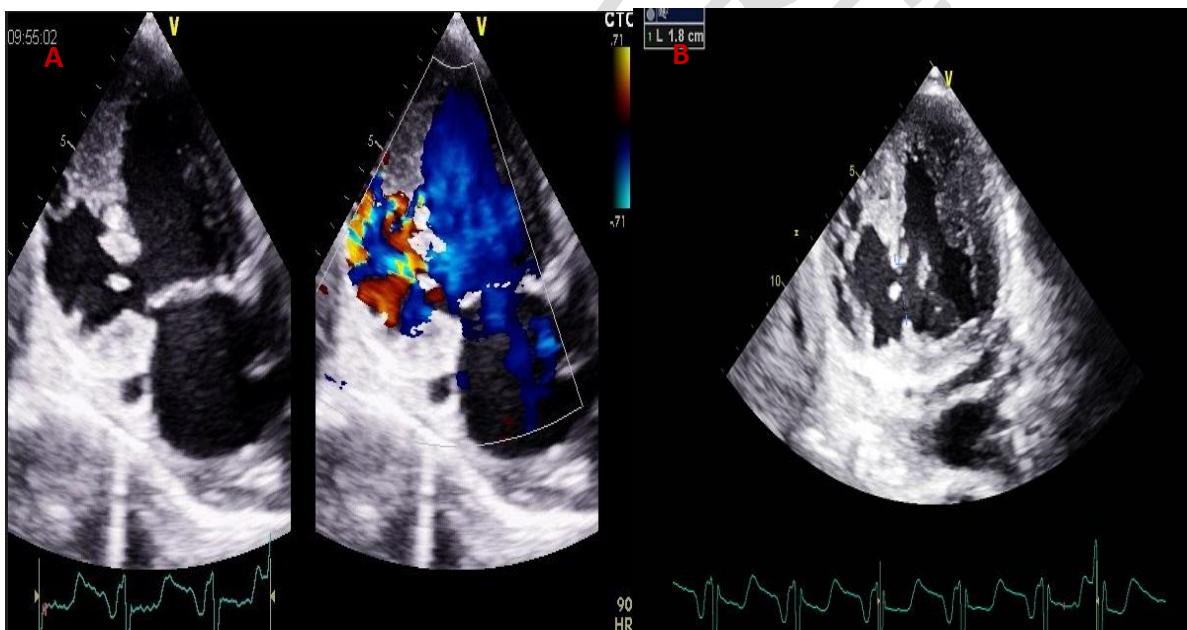

Figure 3 A and B : Transthoracic Echocardiography : Apical section modified 2 chambers view : shows false aneurysm of the basal segment of the infrieur wall of the left ventricle

with a surface area of 21cm², ruptured in the right ventricle (RV) creating a restrictive muscular ventricular septal defect measuring 1,8cm.

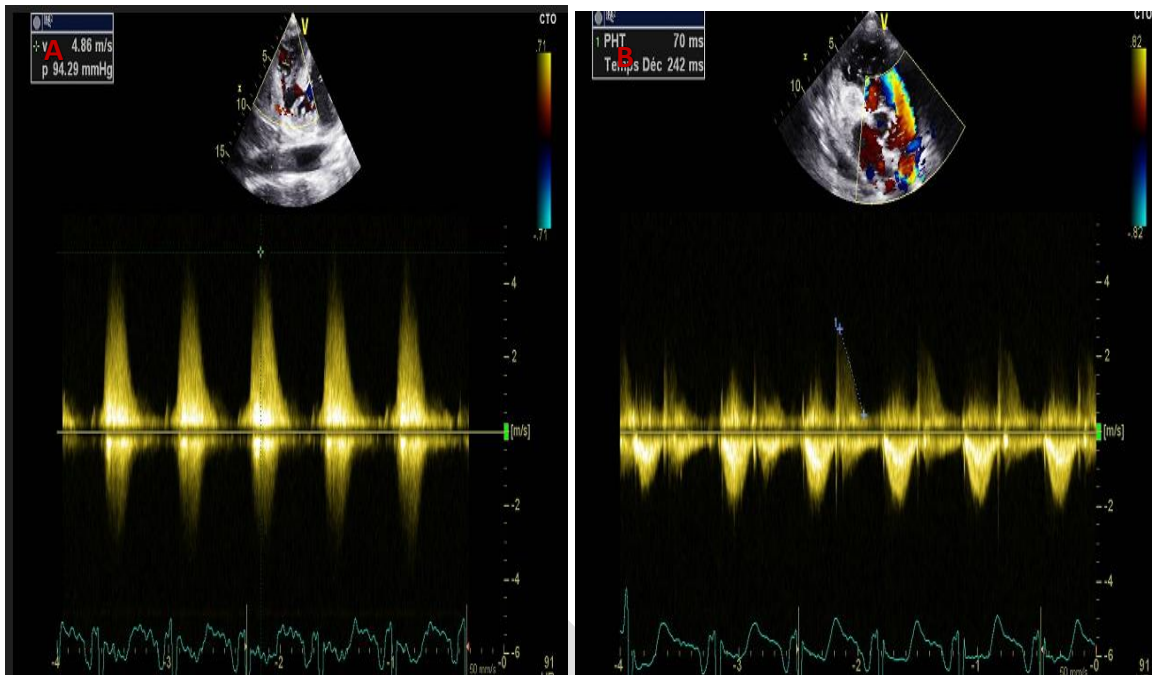

Figure 4 A and B : Color doppler and Continous wave doppler : Gradient a trans Ventricular septal defect of 94mmHg and a PHT value of 70ms.

This defect was partially closed by the pericardial wall of the RV associated with akinesia of the free wall of the RV. Altered systolic longitudinal function of the right ventricle with a systolique pressure of 39mmHg +10mmHg of right atrial pressure (RAP).We also noted an elevated filling pressure of the right ventricle. Absence of mitral and aortic valve diseases and also absence of pericardial effusion with a dilated inferior vena cava (Diameter 22mm) Figure 5.

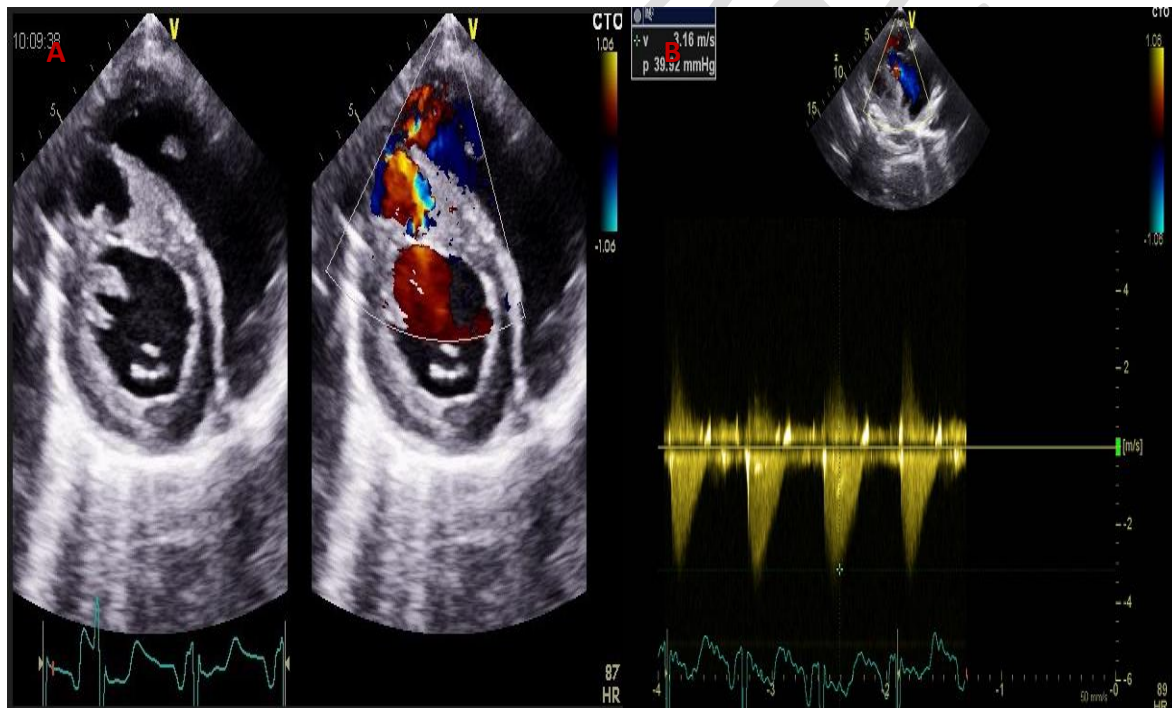

Figure 5A and B: Transthoracic echocardiography : subcostal view : showing VSD defect partially closed by the pericardial wall of the RV associated with akinesia of the free wall of the RV. **B-** Altered systolic longitudinal function of the right ventricle with a systolic pressure of 39mmHg +10mmHg of right atrial pressure (RAP).

Biological assessment showed a blood level of troponin IC of 13 (normal range <0.001), impaired renal function (GFR: 23ml/min/m²), hepatic cytolysis with elevated hepatic enzymes (ASAT, ALAT) of values 30 times the normal and c-reactive protein (CRP) at 76ng/l. The rest of the assessment showed a hemoglobin (HB) value of 12.2g/dl with hyperleukocytosis of 18020/ul predominately neutrophils at 15990/ul with Platelets levels at 187000/ul. Spontaneous low prothrombin level of 40% with normal fibrinogen value and a high value of prostate specific antigen of 12 (Normal less than 4ng/l).

At this stage, the diagnosis retained was myocardial Infarction of the inferior wall of the left ventricle complicated by aneurysmal rupture of the basal segment, extending to the RV.

The patient was placed on double anti-platelet aggregation(DAPT) treatment based on acetyl-salicylic acid 100 mg/day and Clopidogrel 75 mg/day, anticoagulation based on heparin sodium 7500 IU/D, intravenous loop diuretic 40 mg three times a day and hypolipimiant treatment based on artovastatine at 80 mg a day.

Four hours upon admission to the intensive care unit (ICU), the patient suddenly presented a right hemiparesis with contralateral facial paralysis of which he recovered totally. A cerebral MRI imaging was conducted showing a multiple-age ischemia vascular cerebral accident (IVCA), one acute, localized at the level of the left PICA and the right AICA, associated with significant vascular leukopathy.

A renal ultrason was conducted which showed kidneys of normal anatomic size, well differentiated without other structural abnormalities.

Patient was stable 48 hrs after a transient vascular cerebral accident under monitoring. Surgery was to be performed at day 3 of hospitalization before which the patient presented a state of shock made up of neurological distress with hemodynamic and respiratory instability requiring the use of vasoactive drugs and mechanical respiration. Biological assessment showed worsening of renal function, GFR 11ml/min/m² consistent with clinical oliguria despite the increase of loop diuretics doses ; an elevation of CRP at 290ng/l, hyperleucocytosis of 220000/ul predominately neutrophils and fall in the level of platelets at 80000u/l. Blood cultures, chest X-ray and urinary analyse were conducted and a prophylactic antibiotherapy based on 3rd generation ceftriaxon IV was started. Few hours later patient presented a cardio-respiratory arrest refractory despite resuscitation measures.

Discussion

Ventricular septal rupture secondary to Myocardial infarction diagnose tardively corresponds to the rupture of the ventricular septum between the healthy and infarcted tissue. It is a rare complication still associated with a high mortality rate [1]. The impact of this complication has been estimated between 1% and 2% of MIs, but it is responsible for 5% of deaths in the acute phase of Myocardial infarction [9]. The incidence of VSR secondary to MI is lower (0.2%) as stipulated in the GUSTO-I study of the benefit of early

thrombolysis in acute MI [10]. VSRs can appear within a few hours to one week after necrosis, with a majority between the second and fourth day [9, 11]. This period is, however, ten days in our patient due negligence of symptoms.

MI can be complicated by right ventricular heart failure in 45% of cases, left ventricular heart failure in 35% of cases and global heart failure in 20% of cases. Cardiogenic shock is described in 60% of cases [11], which is the cause of death in our patient three days prior to hospitalization.

Anamnesis typically reveals retrosternal pain often in 2 stages (the first being the infarction and the second, rupture of the interventricular septum) and dyspnea. Physical exams is marked by the presence of a holosystolic murmur of high rasping intensity predominantly in the parasternal left-side of the manubrium, radiating like a chariot wheel associated with signs of right heart failure (mainly turgor jugular) [12]. Our patient presented the same symptoms and signs except clinical left side heart failure.

Transthoracic echocardiography (TTE) is the choice in the diagnosis and evaluation of VSR complicating a myocardial infarction with a very high sensitivity and specificity [9, 13]. The TTE will make it possible to objectify the VSR, to locate it, to measure its size, to observe the direction of the shunt, to calculate the shunt, to estimate the systolic pressures functions of the left ventricle and that of systolic function of the right ventricle. As in our patient, TTE helps in confirming the diagnosis; what's peculiar in our findings was a false aneurysm complicated into VSR located at basal segment of inferior wall of left ventricle compared to apical localization-forms in the literature [4]. Angiography has better sensitivity, but remains a technique invasive and irradiating. The scanner allows to obtain also a good spatial definition as well as cardiac magnetic resonance imaging [14].

The recommendations of the European Society of cardiology regarding coronary revascularization of 2014 report; that urgent cardiac surgery must be carried out in the event of a mechanical complication of myocardial infarction and cardiogenic shock (1C) [15]. Mortality after surgery is 30-50% when surgery to close VSR is carried out within the first 3 weeks, however, many studies show that mortality is lower when surgical closure is carried out beyond these 3 weeks, with the bias that unstable patients die before intervention [1]. As in our case, patient died after refractory cardiogenic shock 3 days prior to hospitalization. This shows the unpredictable mortality in patients considered stable, hence the necessity of rapid treatment. Percutaneous VSR closure is another less aggressive alternative treatment with good results with the use of Amplatzer type devices in the absence of poor prognostic factors for percutaneous closure of VSR, which are [2, 3, 12];

- VSR more than 15 mm in diameter,
- an apical localization without banks,
- a winding pathway between the VSR and infarcted tissue.

Despite adequate management, the prognosis of this pathology is poor, as narrated in the literature that medical management resulted in almost 100% mortality, and surgical outcome is poor once cardiogenic shock developed [4, 16].

Ethical Approval:

As per international standards or university standards written ethical approval has been collected and preserved by the author(s).

Consent

As per international standards or university standards, patient(s) written consent has been collected and preserved by the author(s).

Conclusion

The association of VSR and LV myocardial infarction is a rare entity and usually occurs within two weeks after a MI as shown in this case, however complications may occur several weeks later. A rapid diagnosis and urgent surgical or percutaneous closure of the VSR treatment significantly improves the patient's prognosis. Mortality rate is almost 100% in patients under medical therapy only.

References

1. Florian Rey, Fabio Rigamonti, Jawad Chacara, Hajo Müller, Pascal Meier, Marco Rof-fi et Stéphane noble. Communication interventriculaire postinfarctus du myocarde: mise au point Rev Med Suisse 2017; 13: 1088-93.
2. Jones BM, Kapadia SR, Smedira NG, et al. Ventricular septal rupture complicating acute myocardial infarction: a contemporary review. *Eur Heart J* 2014; 35: 2060-8.
3. Schlotter F, de Waha S, Eitel I, et al. Interventional post-myocardial infarction ventricular septal defect closure: a systematic review of current evidence. *Eurointervention* 2016; 12: 94-102.
4. V Menon, J G Webb, L D Hillis, L A Sleeper, R Abboud, V Dzavik, J N Slater, R Forman, E S Monrad, J D Talley, J S Hochman. Outcome and profile of ventricular septal rupture with cardiogenic shock after myocardial infarction: a report from the SHOCK Trial Registry. Should we emergently revascularize Occluded Coronaries in cardiogenic shock? *J Am Coll Cardiol* 2000; 36:1110-6.
5. Arnaoutakis GJ, Zhao Y, George TJ et al. Surgical repair of ventricular septal defect after myocardial infarction: Outcomes from The Society of Thoracic Surgeons National Database. *Ann Thorac Surg* 2012; 94: 436-44.
6. Calvert PA, Cockburn J, Wynne D, et al. Percutaneous closure of postinfarction ventricular septal defect in-hospital outcomes and long-term follow-up of UK experience. *Circulation* 2014; 129: 2395-402.
7. T. Nebhani, S. Zidouh, N. Chouaib, A. Belkouck, L. Belyamani. Communication interventriculaire post infarctus et revue de la littérature. *Annales marocaines de médecine d'urgence et de réanimation* 2018: 18.
8. Ryan TJ, Antman EM, Brooks NH, et al. 1999 update: ACC/AHA guidelines for the management of patients with acute myocardial infarction. A report of the American College of Cardiology/American Heart Association Task Force on Practice Guidelines (Committee on Management of Acute Myocardial Infarction). *J Am Coll Cardiol* 1999; 34: 890-911.
9. Mohammed Belkhadir, Younes MoutakiAllah, Zainab Raissouni, Abdessamad Abdou, Mehdi Bamous, Fouad Nya, Nouredine Atmani, Mahdi Ait Houssa, Youssef El Bek-kali, and Abdellatif Boulahya. Left ventricular aneurysm and interventricular communication complicating myocardial infarction. *Pan Afr Med J.* 2014; 17:321.

10. Crenshaw BS, Granger CB, Birnbaum Y, Pieper KS, Morris DC, Kleiman NS, et al. Risk factors, angiographic patterns, and outcomes in patients with ventricular septal defect complicating acute myocardial infarction; GUSTO-I (Global Utilization of Streptokinase and TPA for Occluded Coronary Arteries) Trial Investigators. *Circulation*. 2000; 101: 27-32.
11. Kalyani R et al. Sequential takeover of interventricular communications post myocardial infarction. *Archives of cardiovascular disease* 2015; 108: 321-3
12. Douglas M, Douglas Z, Peter L, Robert B. Braunwald's heart disease: a textbook of cardiovascular medicine. 10th ed. Philadelphia: Saunders, 2014.
13. Lazopoulos G, Manns-Kantartzis M, Kantartzis. Giant Left Ventricular Aneurysm and Intraventricular Septal Defect After Silent Myocardial Infarction. *Hellenic J Cardiol*. 2009;50:142–3.
14. Rare complication du acute coronary syndrome. Survival of a left ventricular pseudoaneurysm Benoit A, Davin L, Bruyère PJ, Lancellotti P, D'Orio V. *Rev Med Liege* 2019; 74.
15. Windecker S, Kolh P, Alfonso F, et al. 2014 ESC/EACTS Guidelines on myocardial re-vascularization. *Eur Heart J* 2014; 35:2541-6
16. Saraschandra Vallabhajosyula, Aditi Shankar, Rahul Vojjini MD, Visiting Cheungpasitporn, Pranathi R. Sundaragiri MD, Hilary M. DuBrock, Hiros-hi Sekiguchi, Robert P. Frantz MD, Hector R. Cajigas, Garvan C. Kane, Jae Q. Oh. Im-pact of right ventricular dysfunction on short- and long-term mortality in cases of sepsis: a meta-analysis of 1,373 patients. *Chest ; Rev*. 2021: 159:2254–2