

EPIDEMIOLOGICAL ANALYSIS OF PATIENTS WITH VITREORETINAL DISEASES UNDERGOING INTRAVITREAL THERAPY AT A REFERRAL HOSPITAL IN THE STATE OF PARÁ

ABSTRACT

Introduction: The intravitreal injection has become one of the most frequently performed invasive procedures in ophthalmology in the last few years, and the intravitreal therapy with antiangiogenics considered the first line of treatment for several retinal diseases through the inhibition of messenger RNA synthesis, transcription or direct blockade of action of vascular endothelial growth factor (VEGF). The most used antiangiogenic agents today are: ranibizumab, bevacizumab, aflibercept and faricimab. According to the Brazilian Retina and Vitreous Society, the pathologies most treated with anti-VEGF were AMD, followed by Diabetic Macular Edema (DME) and RVO. **Objective:** To analyze the epidemiological impact of intravitreal therapy on patients with vitreoretinal diseases treated at the Hospital Universitário Bettina Ferro de Souza in Belém, Pará. **Methods:** An observational, cross-sectional, descriptive study with a quantitative approach was carried out. The medical records of 419 patients with vitreoretinal disease and indication of intravitreal therapy were analyzed between January 2018 and August 2023 in an Ophthalmological Reference Centre, evaluating visual acuity, sex, origin, age, injected eye, number of injections, substance injected and underlying disease, using the Chi-Square test of independence with the help of Excel (Microsoft Office) and Epi Info programs. **Results:** Among the 419 patients evaluated and 540 eyes injected, the average age observed was 66.6 years, there was no predominance of sex and the majority of patients came from the State of Pará. Diabetic retinopathy was the most prevalent disease, followed by AMD and retinal occlusion. 68.3% at least started treatment and received one or more substances. AMD and DR correspond to 81.6% of injections administered and Ranibizumab is the most used drug, corresponding to 93% of injections. Considering visual acuity, some type of improvement was evident after therapy. **Conclusion:** This work reinforced the difficulty in accessing ocular health and availability of treatment faced by these patients, worsening their visual prognosis. It is a medication with a high financial cost, therefore it is necessary to manage these patients, as well as the early diagnosis of different vitreoretinal disorders that can be treated with these medications, allowing the identification of the main etiologies prevalent in the Amazon region and helping to prevent these diseases.

Keywords: Ophthalmology; vitreoretinal diseases; intravitreal injections; antiangiogenics; VEGF.

INTRODUCTION

Comment [KJ1]: Too long of a sentence. Can be re-written and broken up as two for more clarity and ease of reading for the readers

Comment [KJ2]: Is considered

Comment [KJ3]: Most commonly used ?

Comment [KJ4]: Authors should also mention use of Triamcinolone in the abstract as it is clearly a part of their inclusion criteria in methodology section

Comment [KJ5]: Please donot state acronym without previous mention. What does AMD and RVO stand for.

Comment [KJ6]: Mention the acronym (DR) in brackets

Comment [KJ7]: Scientifically incorrect wording

Comment [KJ8]: Challenges faced ?

Comment [KJ9]: Please mention which medication for more clarity.

Comment [KJ10]: Lack of clarity- The link between the high financial cost of the medication and the necessity of patient management could be better articulated for stronger coherence.

Intravitreal injection has become one of the most commonly performed invasive procedures in ophthalmology in recent years¹⁻⁵, since the blood-retinal barrier prevents adequate intraocular concentration of various drugs⁶⁻⁸. With the increase in drugs available to treat a growing number of pathologies and patients, interest in studying the best techniques for administering medications has grown⁸.

Comment [KJ11]: This part of the sentence sets the stage for discussing the growing interest in studying medication administration techniques. However, it might benefit from specifying which types of drugs or pathologies are being referred to, as well as providing context on why the increase in drugs and pathologies has occurred.

Antiangiogenic therapy, considered one of the greatest revolutions in modern medicine², has been considered the first line of treatment for several retinal diseases of worldwide relevance, such as age-related macular degeneration (AMD), retinal vein occlusion (RVO), neovascular glaucoma and diabetic retinopathy (DR)^{1,3}.

Comment [KJ12]: No comma. "Is" considered.

Comment [KJ13]: Rewriting considered is making the sentence redundant and repetitive

Brazil is a participating country in the *VISION 2020: The Right to Sight: a global initiative to eliminate avoidable blindness* project, and in order to be able to plan and monitor actions to eliminate avoidable blindness, it is essential to have accurate data on the profile of blindness and visual impairment in the population⁴. The use of anti-angiogenic drugs in retinal diseases began in 2014 and has had a positive impact on important causes of blindness in adults⁵⁻⁹.

Comment [KJ14]: Need for clarity "The sentence could be clearer by specifying the retinal diseases being treated and the specific impact of anti-angiogenic drugs on those diseases." - A revised version for example "The introduction of anti-angiogenic therapy for retinal diseases has significantly advanced in recent years, offering promising outcomes in the management of conditions such as age-related macular degeneration and diabetic retinopathy. Studies have shown that these therapies have contributed to reducing the progression of vision loss and preserving visual function in affected adults."

Vascular endothelial growth factor (VEGF) plays an important role in physiological angiogenesis and pathological neovascularization, as well as being a potent endothelial cell mitogen and having a pro-inflammatory effect. The VEGF family includes VEGF-A, VEGF-B, VEGF-C, VEGF-D and placental growth factor (PlGF) 1 and 2¹⁰. Its synthesis is increased in various chorioretinal vascular conditions⁶, which generate hypoxia and release these growth factors and nitric oxide (NO), stimulating receptors located on the vascular endothelium of the cells, generating a cascade of regulation and thus allowing retinal neovascularisation¹⁰.

Anti-vascular endothelial growth factor (anti-VEGF) is the first-line treatment for many retinal diseases. Anti-angiogenic drugs act by inhibiting the synthesis of their messenger RNA (mRNA), by inhibiting transcription or by directly blocking the action of the protein⁷, preventing their potential damage to vascular permeability and the biochemical cascade involved in the pathology of retinal diseases⁹.

Among the most commonly used medications currently four anti-angiogenic agents are cited: ranibizumab, bevacizumab, aflibercept and

faricimab. Triamcinolone is also used as a drug therapy for various retinal pathologies. All are administered via pars plana with 27 to 31 gauge needles⁸.

Ranibizumab (Lucentis®) is a humanized recombinant Fab fragment that inhibits angiogenesis by selectively inhibiting VEGF-A¹⁰. Aflibercept (Eylea®) is a soluble protein composed of VEGF receptors 1 and 2 fused to the Fc portion of an IgG1. In addition to inhibiting VEGF A, it also binds to VEGF B and placental growth factor (PIGF)¹⁰. Bevacizumab (Avastin®) is a humanized monoclonal antibody that selectively inhibits VEGF-A¹⁰. It was initially approved by the Food and Drug Administration (FDA) as a treatment for metastatic colorectal cancer and trials were started for the treatment of exudative AMD with systemic bevacizumab with good results¹¹⁻¹⁶, allowing the use of this drug, albeit off-label.¹¹⁻²⁰

Triamcinolone Acetate, a potent steroid corticosteroid with anti-inflammatory action, has been widely used in various retinal pathologies with excellent results²¹⁻²². It is a hydrophobic solution, maintaining therapeutic levels in the vitreous for more than 3 months²³ and stabilizing the blood-retinal barrier²⁴. Complications include cataracts and glaucoma²³.

Comment [KJ15]: A few

With regard to retinal diseases treated with anti-VEGF, age-related macular degeneration (AMD) in developed countries is considered the main cause of irreversible blindness and has a prevalence of approximately 6.5 per cent of the population over 40¹³. AMD can be classified as dry and exudative. The exudative form is characterized by a neovascular membrane, corresponding to neovascularization below the retinal pigment epithelium (RPE), which can penetrate Bruch's membrane¹⁴. The use of anti-VEGF is considered the gold standard for treating exudative AMD, showing a similar effect between drugs^{12,15}.

Diabetic retinopathy is a major cause of blindness, accounting for 2.6 per cent of all blind people worldwide¹⁶. Diabetic macular edema occurs in around 12% of patients with diabetic retinopathy. In patients with type 1 diabetes, the prevalence of edema rises progressively with years of diabetes, reaching 40% with 30 years of the disease. In type 2 diabetics, 5% already have edema at the time of diagnosis¹⁷.

Retinal venous occlusions are the second most common cause of retinal vascular disease¹⁸, and can occur at the level of the central retinal vein or focally at an arteriovenous junction¹⁹ and accompany macular oedema¹⁹.

And according to the Brazilian Retina and Vitreous Society, the pathologies most treated with anti-VEGF were AMD, followed by Diabetic Macular Edema (DME) and RVO²⁰. Furthermore, the main pathologies requiring anti-angiogenic therapy in Brazil are a serious social, economic and public health problem. Therefore, the main etiological determinants in the country are AMD, OVR, neovascular glaucoma and DR. In addition, the use of anti-angiogenic drugs to treat retinal diseases has had a positive impact on important causes of blindness in adults.

In this context of treatment for vitreoretinal diseases, the Bettina Ferro de Souza University Hospital, located in Belém-Pará, is a tertiary reference center in the region, providing ophthalmological care to the entire population of the region and even neighboring states such as the state of Amapá.

It was therefore important to carry out this research to add knowledge in the field of ophthalmology and improve the therapeutic process in the training of new residents in order to optimize therapy and facilitate and speed up access for patients who need it.

MATERIALS AND METHODS

TYPE OF STUDY

This was an observational, cross-sectional, descriptive study with a quantitative approach. The observational study makes it possible to passively assess the magnitude and prevalence of a particular condition or pathology at a given moment in time²⁵. Descriptive research only aims to observe, record and describe the characteristics of a particular phenomenon occurring in a sample or population, without, however, analyzing the merits of its content. Quantitative research works with variables expressed in the form of numerical data and uses strict statistical resources and techniques to classify and analyze them²⁶.

Comment [KJ16]: Statement cannot be started with "And"

Comment [KJ17]: This does not reflect ophthalmologic implication. Please mention which pathologies.

Comment [KJ18]: Without a specific citation or reference to this information, it's unclear where this data comes from and whether it is accurate.

Comment [KJ19]: Does the article comply with the STROBE Checklists.

Comment [KJ20]: Authors need to Justify. How does it correlate to a single time point if the methodology includes "visual acuity with correction before the first dose and at the end of intravitreal treatment, using the Snellen or Light House chart?"

Comment [KJ21]: it's more appropriate to briefly mention the type of study being conducted, such as "This study utilizes a descriptive research design" or "The research employs quantitative methods to analyze numerical data." This provides readers with a clear understanding of the overall approach without delving into unnecessary detail.

STUDY SITE

The Bettina Ferro de Souza University Hospital is located in the city of Belém, capital of the State of Pará in the Eastern Amazon, and is a reference center of Ophthalmology in the State of Pará. All procedures and consultations carried out at the hospital are exclusively linked to the SUS (in Brazilian Portuguese - Sistema Único de Saúde). This hospital is the only SUS site where this treatment is carried out in the state of Pará, receiving patients from many locations, including several neighboring states. The study was carried out in the Retina Department at the Vision Unit of the Bettina Ferro de Souza University Hospital. This sector is where vitreoretinal diseases are treated.

STUDY PARTICIPANTS

Patients with vitreoretinal diseases with a clinical indication for intravitreal therapy with anti-angiogenic drugs or Triamcinolone Acetate registered at the hospital for the treatment of vitreoretinal diseases.

Inclusion criteria: The study included all patients with retinal diseases and a clinical indication for intravitreal therapy with antiangiogenic drugs or Triamcinolone Acetate, regardless of age, gender, race or length of treatment, from January 2018 to August 2023, seen in the Retina Department at the Vision Unit of the Bettina Ferro de Souza University Hospital.

Comment [KJ22]: Age group > adult or pediatric. Please clarify.

Exclusion criteria: Patients who died, those without a clinical indication for intravitreal antiangiogenic therapy or who were lost to clinical follow-up for any reason were excluded from the study.

DATA COLLECTION

The study was based on the medical records of patients treated at the Retina Department of the Vision Unit of the Bettina Ferro de Souza University Hospital, in accordance with the inclusion criteria. As a data collection tool, data available in the participants' medical records was collected, such as: gender, origin, age, eye and/or eyes injected, number of injections, underlying disease, substance injected, visual acuity with correction before the first dose and at the

end of intravitreal treatment, using the Snellen or Light House chart (if illiterate). Also included is a biomicroscopic examination to assess the anterior and posterior segments (with the aid of a Volk 78 D condenser lens), as well as a fundus examination carried out using indirect binocular ophthalmoscopy (with the aid of a Volk 20 D condenser lens).

Complementary examinations and specialist assessment were required for a final visual diagnosis for the patients. An optical coherence tomography (OCT) was used as a complementary test to help with the clinical indication for antiangiogenic therapy, which measures the thickness of the retina using a Cirrus 5000 tomograph (*Carl Zeiss®*) in the macular region. All patients with a clinical indication for antiangiogenic therapy underwent OCT to decide whether or not to continue treatment. Data was collected between July and August 2023.

ANALYSING THE DATA

After collecting data based on the research protocol, the data obtained was analyzed and applied to the Microsoft Office Excel program to make charts, graphs and tables. The Chi-Square test of independence was used for statistical analysis with the aid of the *Epi Info* program. The data was analyzed by a professional statistician.

A total of 419 medical records of patients undergoing intravitreal injection treatment for retinal diseases at the Ophthalmology Unit of the Bettina Ferro de Souza University Hospital between January 2018 and August 2023, in one eye or both eyes, were included for analysis.

ETHICAL ASPECTS OF THE STUDY

In accordance with Resolution 466/12 of the National Health Council, this study was submitted to the Brazil Platform and was assessed by the Research Ethics Committee (CEP) of the Bettina Ferro de Souza University Hospital of the Federal University of Pará, and was approved under process no. 6.165.215. After approval by the CEP, data was collected.

Comment [KJ23]: Which Statistical analysis software was used. Authors need to mention

RESEARCH RISKS AND BENEFITS

The risk inherent in the research is the loss of patient confidentiality. In order to minimize this risk, by using medical records, there was no direct contact with the patients, but rather with their existing records in the medical archives of the Bettina Ferro de Souza University Hospital, which is why it was not necessary to draw up an Informed Consent Form (ICF). However, the Term of Commitment for the Use of Data (TCUD) was used, which is a term of commitment from the researcher responsible and the institution to comply with the provisions of Resolution 466/12. The information collected from the patients' medical records was used exclusively for the purposes of this study, and the privacy of the medical records used in the study was guaranteed.

And after statistical analysis, a database was created based on the information obtained from this study, based on the etiological profile of the participants during the study period, with the aim of prevention and improving access to eye health care for patients undergoing intravitreal therapy with antiangiogenic drugs at this reference center in the state of Pará. Another benefit is that it will make health professionals aware of the research carried out through publication in the form of a scientific article.

Comment [KJ24]: Sentence cannot begin with AND

RESULTS

The study included 419 patients seen at the Retina ambulatory of the Vision Unit of the Bettina Ferro de Souza University Hospital at the Federal University of Pará between January 2018 and August 2023, whose mean age was 66.6 years (95%CI: 65.4 - 67.7), ranging from 17 to 100 years, with no predominance in relation to gender (female: 51.8% and male: 48.2%; $p=0.4941$).

As for underlying diseases, whether they occurred alone or in association with another, the most common was diabetic retinopathy (174/419, 41.5%; 95%CI: 36.9 - 46.3), followed by AMD (142/419, 33.9%; 95%CI: 29.5 - 38.6) and retinal vein occlusion (69/419, 16.5%; 95%CI: 13.2 - 20.3). Six patients (1.4%; 95%CI: 0.7 - 3.1) had associated eye diseases: three had both diabetic retinopathy and retinal vein occlusion, one had a diagnosis of AMD and angioid streaks, one had retinal vein occlusion and Irvine Gass Syndrome concomitantly and one had diabetic retinopathy and cystoid macular edema.

Figure 1 illustrates the distribution of underlying diseases diagnosed in isolation or in association.

Figure 1. Eye diseases diagnosed in patients treated at the Retina Outpatient Clinic of the Vision Unit of the Bettina Ferro de Souza University Hospital. Belém, 2018-2023



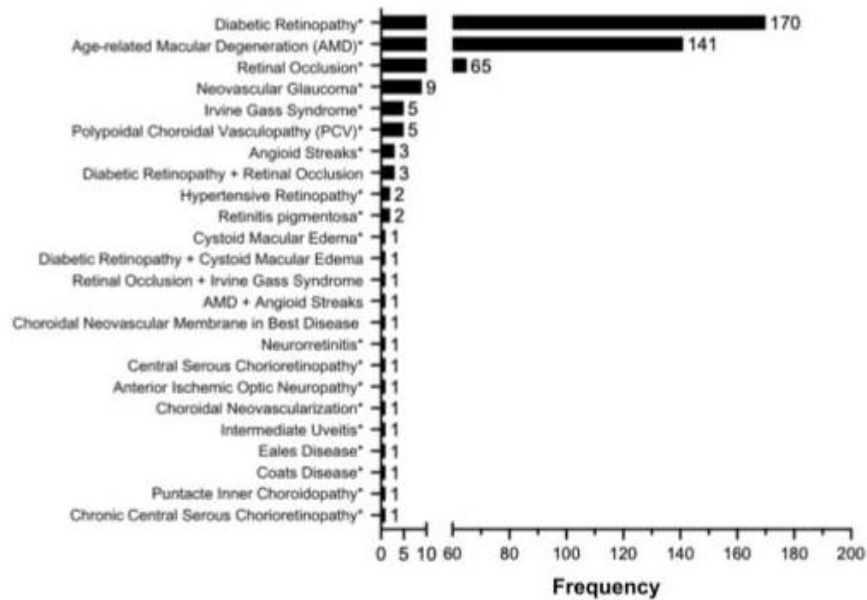

The (*) indicates an isolated diagnosis.

Source: Patient records evaluation form, 2018-2023.

All 419 patients were referred for anti-angiogenic therapy at the Retina Outpatient Clinic of the HUBFS Vision Unit, according to the following clinical indications: 140 patients with an indication for therapy for the right eye only, of whom 68.6% (96/140) at least started therapy; 156 patients with an indication for therapy for the left eye only, of whom 64.1% (100/156) started therapy and 123 patients with an indication for therapy for both eyes, of whom 73.2% (90/123) carried out at least one application, totaling 286 (68.3%; 286/419) patients who started treatment and received one or more substances.

Table 1 shows the distribution of patients who started treatment, according to the eye and the type of substance injected.

Comment [KJ25]: Table 1 shows Anti-angiogenic and Triamcinolone acetate injections. Please clarify

Table 1. Distribution of patients who started treatment at the Retina Outpatient Clinic of the Vision Unit of the Bettina Ferro de Souza University Hospital, according to eye and type of substance injected. Belém, 2018-2023.

Eye and injected substance	Number of patients	Injections administered	
		Minimum - Maximum	Average (Median)
Right eye only	n=96	1 - 9	3,0 (3,0)
Ranibizumab	85	1 - 9	2,9 (3,0)
Ranibizumab + Aflibercept	4	4 - 9	5,8 (5,0)
Aflibercept	7	1 - 3	2,7 (3,0)
Left eye only	n=100	1 - 17	3,7 (3,0)
Ranibizumab	81	1 - 11	3,4 (3,0)
Aflibercept	9	1 - 3	2,6 (3,0)
Ranibizumab + Bevacizumab	2	4 - 17	10,5 (10,5)
Ranibizumab + Aflibercept	5	4 - 9	6,6 (7,0)
Ranibizumab + Triamcinolone	2	4 - 8	6,0 (6,0)
Bevacizumab	1	3 - 3	3,0 (3,0)
Both eyes			
Right eye	n=90	1 - 25	3,6 (3,0)
Ranibizumab	72	1 - 25	3,3 (3,0)
Ranibizumab + Bevacizumab	2	1 - 4	2,5 (2,5)
Ranibizumab + Aflibercept	13	1 - 12	5,2 (4,0)
Ranibizumab + Triamcinolone	3	4 - 6	4,7 (4,0)
Left eye	n=90	1 - 25	3,5 (3,0)
Ranibizumab	72	1 - 25	3,3 (3,0)
Ranibizumab + Bevacizumab	2	4 - 5	4,5 (4,5)
Ranibizumab + Aflibercept	13	1 - 8	4,2 (3,0)
Ranibizumab + Triamcinolone	3	4 - 5	4,3 (4,0)

Source: Patient records evaluation form, 2018-2023.

Table 2 summarizes the substances injected into the patients who started treatment and Table 3 shows the distribution of these patients according to age

group and number of eyes injected. The eyes of patients aged between 60 and 79 together accounted for 62.4 per cent (n=337) of the 540 eyes injected.

Table 2. Substances injected into patients who started treatment at the Retina Outpatient Clinic of the Vision Unit of the Bettina Ferro de Souza University Hospital. Belém, 2018-2023.

Substance injected alone or in combination	Frequency (n; %)		Injections administered	
	Patients n=286	Injections	Minimum – Maximum	Average (Median)
Ranibizumab	269; 94,1	1182; 91,1	1 – 50	4,4 (3,0)
Bevacizumab	5; 1,8	12; 0,9	1 – 3	2,4 (3,0)
Aflibercept	38; 13,3	94; 7,3	1 – 6	2,5 (3,0)
Triamcinolone	5; 1,8	9; 0,7	1 – 2	1,8 (2,0)
Total		1297; 100	1 – 50	4,1 (3,0)

Source: Patient records evaluation form, 2018-2023.

Table 3. Age group of patients who started treatment at the Retina Outpatient Clinic of the Vision Unit of the Bettina Ferro de Souza University Hospital and number of eyes injected. Belém, 2018-2023.

Age group (years)	Injected eyes	%
< 40	18	3,3
40 - 49	24	4,4
50 - 59	99	18,3
60 - 69	177	32,8
70 - 79	160	29,6
80 - 89	53	9,8
90+	9	1,7
Total	540	100

Source: Patient records evaluation form, 2018-2023.

Table 4 shows the frequency of injections given to patients who started treatment at the Retina Outpatient Clinic of the Vision Unit at the Bettina Ferro de Souza University Hospital, according to the underlying disease. AMD and diabetic retinopathy together accounted for 81.6% (1058/1297) of the injections administered.

Table 4 Frequency of injections given to patients who started treatment at the Retina Outpatient Clinic of the Vision Unit of the Bettina Ferro de Souza University Hospital, according to underlying disease. Belém, 2018-2023.

Baseline disease	Number of injections	%
AMD	569	43,9
Diabetic retinopathy	489	37,7
Retinal occlusion	143	11,0
Neovascular glaucoma	11	0,8
Polypoidal choroidal vasculopathy	11	0,8
Irvine Gass Syndrome	11	0,8
Angioid Streaks	11	0,8
Irvine Gass syndrome + retinal occlusion	8	0,6
Coats' disease	7	0,5
Hypertensive retinopathy	7	0,5
CME + diabetic retinopathy	7	0,5
Angioid Streaks + AMD	6	0,6
Intermediate uveitis	4	0,3
Diabetic retinopathy + retinal occlusion	4	0,3
Anterior ischemic optic neuropathy	3	0,3
Eales Disease	3	0,3
CME	2	0,2
Punctate Inner Choroidopathy	1	0,1
Total	1297	100

AMD: Age-Related Macular Disease. **CME:** Cystoid macular oedema. **Source:** Patient records, 2018-2023.

Of the 286 patients who started treatment, complete follow-up data was available for 86.4% (247/286) of the patients, corresponding to 59.0% (247/419) of the patients initially included in the study. Table 5 shows the substances injected into these patients and the frequency of each, and Table 6 shows the substances injected into these patients according to their underlying disease.

Table 5: Substances injected in patients who started treatment at the Retina Outpatient Clinic of the Vision Unit of the Bettina Ferro de Souza University Hospital and have registered follow-up. Belém, 2018-2023.

Substance injected alone or in combination	Frequency (n; %)		Injections administered	
	Patients n=247	Injections	Min. - Max.	Average (Median)
Ranibizumab	232; 93,9	1054; 91,3	1 - 50	4,5 (3,0)
Bevacizumab	3; 1,2	7; 0,6	1 - 3	2,3 (3,0)
Aflibercept	36; 14,6	87; 7,5	1 - 6	2,4 (3,0)
Triamcinolone	4; 1,6	7; 0,6	1 - 2	1,8 (2,0)
Total		1155; 100	1 - 50	4,7 (3,0)

Source: Patient records evaluation form, 2018-2023.

Table 6. Substances injected in patients who started treatment at the Retina Outpatient Clinic of the Vision Unit of the Bettina Ferro de Souza University Hospital and have registered follow-up, according to underlying disease. Belém, 2018-2023

Baseline disease and substance used	Patients (n; %)	Injections (n; %)	Injections administered	
			Min. - Max.	Average (Median)
AMD	n=97	n=534	1 - 50	5,5 (4,0)
Ranibizumab	90; 92,8	486; 91,0	1 - 50	5,4 (4,0)
Bevacizumab	1; 1,0	3; 0,6	3 - 3	3,0 (3,0)
Aflibercept	21; 21,7	45; 8,4	1 - 3	2,1 (2,0)
Diabetic retinopathy (DR)	n=90	n=409	1 - 14	4,5 (4,0)
Ranibizumab	87; 96,7	382; 93,4	1 - 12	4,4 (3,0)
Bevacizumab	2; 2,2	4; 1,0	1 - 3	2,0 (2,0)

Aflibercept	7; 7,8	21; 5,1	1 - 6	3,0 (3,0)
Triamcinolone	1; 1,1	2; 0,5	2 - 2	2,0 (2,0)
Retinal occlusion (RO)	n=36	n=131	1 - 8	3,7 (3,0)
Ranibizumab	33; 91,7	121; 92,4	1 - 8	3,7 (3,0)
Aflibercept	4; 11,1	10; 7,6	1 - 3	2,5 (3,0)
Neovascular glaucoma	n=5	n=8	1 - 3	1,6 (1,0)
Ranibizumab	5; 100	8; 100	1 - 3	1,6 (1,0)
Irvine Gass Syndrome (IGS)	n=3	n=11	1 - 8	3,7 (2,0)
Ranibizumab	3; 100	9; 81,8	1 - 6	3,0 (2,0)
Triamcinolone	1; 33,3	2; 18,2	2 - 2	2,0 (2,0)
Hypertensive retinopathy	n=2	n=7	1 - 6	3,5 (3,5)
Ranibizumab	2; 100	7; 100	1 - 6	3,5 (3,5)
Polypoidal choroidal vasculopathy (PVC)	n=2	n=6	3 - 3	3,0 (3,0)
Ranibizumab	2; 100	6; 100	3 - 3	3,0 (3,0)
RDM + OR	n=2	n=4	1 - 2	2,0 (2,0)
Ranibizumab	2; 100	4; 100	1 - 2	2,0 (2,0)
Angioid Streaks (AS)	n=2	n=11	4 - 7	5,5 (5,5)
Ranibizumab	2; 100	10; 90,9	3 - 7	5,0 (5,0)
Aflibercept	1; 50	1; 9,1	1 - 1	1,0 (1,0)
AMD + AS	n=1	n=6	6 - 6	6,0 (6,0)
Ranibizumab	1; 100	6; 100	6 - 6	6,0 (6,0)
Choroidopathy puntata	n=1	n=1	1 - 1	1,0 (1,0)
Ranibizumab	1; 100	1; 100	1 - 1	1,0 (1,0)
Coats' disease	n=1	n=7	7 - 7	7,0 (7,0)
Ranibizumab	1; 100	3; 42,9	3 - 3	3,0 (3,0)
Aflibercept	1; 100	4; 57,1	4 - 4	4,0 (4,0)
Eales disease	n=1	n=3	3 - 3	3,0 (3,0)
Aflibercept	1; 100	3; 100	3 - 3	3,0 (3,0)
Cystoid macular edema	n=1	n=2	2 - 2	2,0 (2,0)
Ranibizumab	1; 100	2; 100	2 - 2	2,0 (2,0)
Anterior ischemic optic neuropathy	n=1	n=3	3 - 3	3,0 (3,0)

Aflibercept	1; 100	3; 100	3 - 3	3,0 (3,0)
DR + IGS	n=1	n=8	8 - 8	8,0 (8,0)
Ranibizumab	1; 100	6; 75	6 - 6	6,0 (6,0)
Triamcinolone	1; 100	2; 25	2 - 2	2,0 (2,0)
Intermediate uveitis	n=1	n=4	4 - 4	4,0 (4,0)
Ranibizumab	1; 100	3; 75	3 - 3	3,0 (3,0)
Triamcinolone	1; 100	1; 25	1 - 1	1,0 (1,0)

AMD: Age-related macular disease. **Source:** Patient records, 2018-2023.

Table 7 shows the distribution of the 286 patients followed up at the Retina Outpatient Clinic of the HUBFF Vision Unit, according to age group, gender and frequency of eyes injected.

Comment [KJ26]: 246 patients ?

Table 7. Distribution of patients with follow-up registered at the Retina Outpatient Clinic of the Vision Unit of the Bettina Ferro de Souza University Hospital, according to age group, gender and frequency of eyes injected. Belém, 2018-2023.

Variable	Patients (n; %)	Injected eyes (n; %)
Age group (years)*		
< 40	3; 1,2	3; 0,9
40 - 49	11; 4,5	11; 3,4
50 - 59	45; 18,3	61; 19,1
60 - 69	73; 29,7	96; 30,1
70 - 79	80; 32,5	106; 33,2
80 - 89	29; 11,8	37; 11,6
90+	5; 2,0	5; 1,6
Total	246; 100	319; 100
Sex		
Female	133; 53,9	172; 53,6
Male	114; 46,1	149; 46,4
Total	247; 100	321; 100

*No data on a patient's age. **Source:** Patient records evaluation form, 2018-2023.

Table 8 and figure 2 show the distribution of these patients according to visual acuity before and after injections, by laterality of the treated eye. No statistical difference was observed, although the frequency of eyes with acuity $\geq 20/400$ after injections was higher for both right and left eyes.

Table 8. Distribution of patients followed up at the Retina Outpatient Clinic of the Vision Unit of the Bettina Ferro de Souza University Hospital, according to visual acuity before and after injections, by laterality of the treated eye. Belém, 2018-2023.

Before	After		Total before	p-value (McNemar)
	$\geq 20/400$	$< 20/400$		
Right eye				
$\geq 20/400$	85	13	98; 63,2%	0,0547
$< 20/400$	26	31	57; 36,8%	
Total after	111; 71,6%	44; 28,4%	155; 100%	
Left eye				
$\geq 20/400$	96	16	112; 67,5%	0,2684
$< 20/400$	24	30	54; 32,5%	
Total after	120; 72,3%	46; 27,7%	166; 100%	

Source: Patient records evaluation form, 2018-2023.

Figure 2. Distribution of patients with follow-up recorded at the Retina Outpatient Clinic of the Vision Unit of the Bettina Ferro de Souza University Hospital,

according to visual acuity before and after injections, by laterality of the treated eye. Belém, 2018-2023.



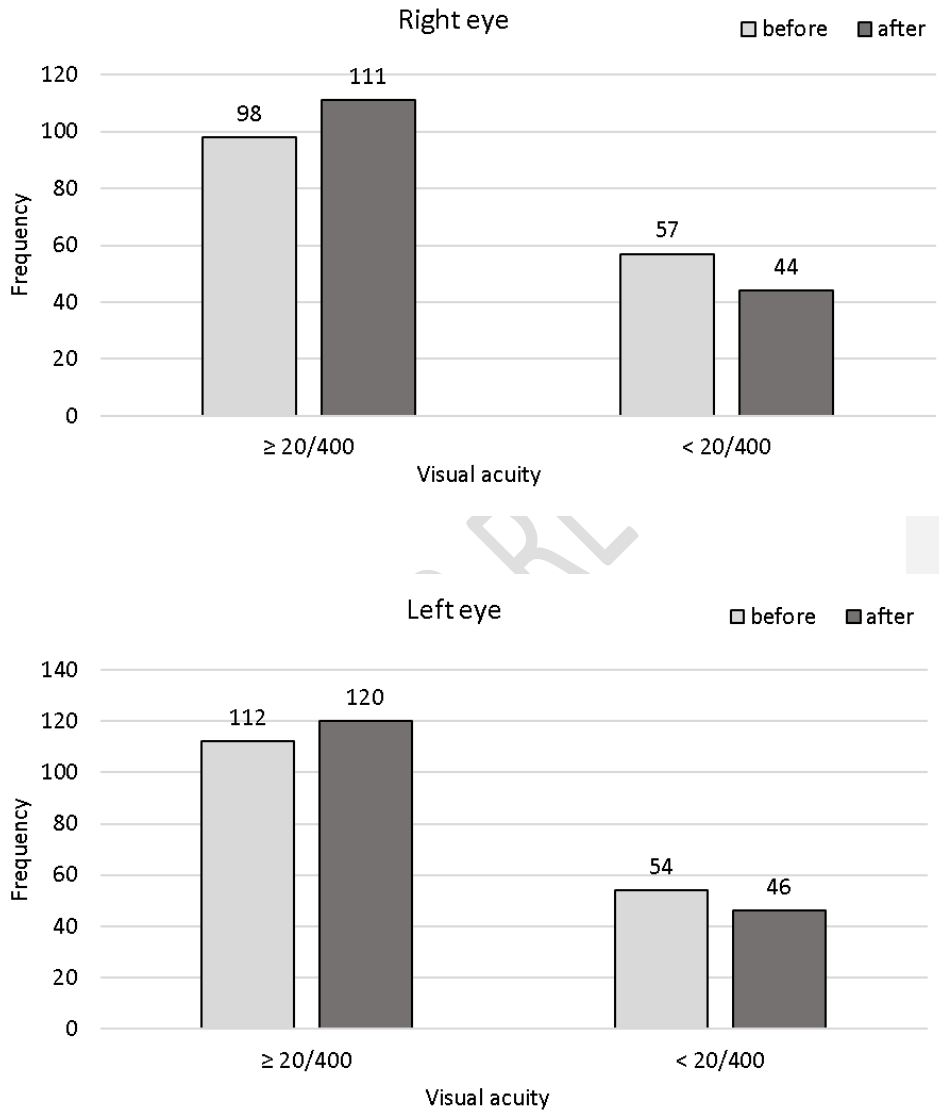

Source: Patient records evaluation form, 2018-2023.

However, considering the evolution of visual acuity without setting the cut-off point at 20/400, it was observed that the frequency of eyes that evolved

with some kind of improvement after treatment was significantly higher than the cases without alterations or with worsening for both the right and left eyes, although there was no significant difference in relation to the number of applications administered (Table 9).

Table 9. Visual acuity evolution of patients followed up at the Retina Outpatient Clinic of the Vision Unit of the Bettina Ferro de Souza University Hospital after intravitreal therapy, according to the laterality of the treated eye. Belém, 2018-2023.

Variable	Eyes (n; %)	95% CI	p- value*	Average (Median) number of injections	p- value**
Right eye (n=155)					
No change	29; 18,7	13,3 - 25,6		3,2 (3,0)	
It gets better	91; 58,7	50,9 - 66,2	<0,0001	3,5 (3,0)	0,2267
It gets worse	35; 22,6	16,7 - 29,8		3,7 (3,0)	
Left eye (n=166)					
No change	36; 21,7	16,1 - 28,6		3,6 (3,0)	
It gets better	91; 54,8	47,2 - 62,2	<0,0001	3,6 (3,0)	0,2244
It gets worse	39; 23,5	17,7 - 30,5		4,0 (3,0)	

* Chi-Square test of adherence. **Kruskall-Wallis test.

Source: Patient records evaluation form, 2018-2023.

Table 10 shows the frequency of injections given to patients according to the underlying disease and Table 11 shows the distribution of patients after intravitreal therapy according to the substance used, the underlying disease and the outcome, with no significant association being observed in the outcome considering the substance used and the underlying disease.

Table 10. Frequency of injections given to patients seen at the Retina Outpatient Clinic of the Vision Unit of the Bettina Ferro de Souza University Hospital, according to underlying disease. Belém, 2018-2023.

Baseline disease (isolated or associated)	Number of injections	%
Started treatment (N=286)		
Age-related macular disease (n=110)	575	44,3
Diabetic retinopathy (n=111)	500	38,6
Retinal vein occlusion (n=44)	155	12,0
Other (n=26)	92	7,1
Total	1297	
Finished treatment (N=247)		
Age-related macular disease (n=98)	540	46,8
Diabetic retinopathy (n=92)	413	35,8
Retinal vein occlusion (n=39)	143	13,4
Other (n=22)	77	6,7
Total	1155	

Source: Patient records evaluation form, 2018-2023.

Table 11. Distribution of patients with follow-up recorded at the Retina Outpatient Clinic of the Vision Unit of the Bettina Ferro de Souza University Hospital after intravitreal therapy, according to the substance used, underlying disease and outcome. Belém, 2018-2023.

Substance used and underlying disease	Outcome			p-value*
	Unchanged	It gets better	It gets worse	
Ranibizumab				
Age-Related Macular Disease	30	64	28	0,3122
Diabetic retinopathy	27	71	25	
Retinal occlusion	3	26	11	
Other	4	14	6	
Bevacizumab				
Age-Related Macular Disease	1	0	0	1,0000

Diabetic retinopathy	0	3	0	
Retinal occlusion	0	0	0	
Other	0	0	0	
Aflibercept				
Age-Related Macular Disease	12	16	3	
Diabetic retinopathy	4	5	0	0,6956
Retinal occlusion	1	5	0	
Other	1	3	0	
Triamcinolone				
Age-Related Macular Disease	0	0	0	
Diabetic retinopathy	2	0	0	1,0000
Retinal occlusion	1	1	1	
Other	1	2	1	

*G-test for independence. **Source:** Patient records evaluation form, 2018-2023.

Tables 12 and 13 show the frequency of injections given to patients who started (table 12) and finished (table 13) treatment with intravitreal injections according to the underlying disease, shown both by patient and by eye.

Table 12. Frequency of injections given to patients who started treatment with intravitreal injections (n=286) at the Retina Outpatient Clinic of the Vision Unit of the Bettina Ferro de Souza University Hospital, according to underlying disease. Belém, 2018-2023.

Baseline disease (isolated or associated) and substance used	Patients (n; %)	Eyes (n; %)	Injections administered		
			n; %	Min. - Max.	Average (Median)
Age-Related Macular Disease	n=110	n=143	n=575	1 - 50	5,2 (3,0)
Ranibizumab	102	135	524	1 - 50	5,1 (3,5)
Bevacizumab	1	1	3	3 - 3	3,0 (3,0)

Aflibercept	22	32	48	1 - 3	2,2 (2,5)
Diabetic retinopathy	n=111	n=162	n=500		
Ranibizumab	108	159	467	1 - 12	4,3 (4,0)
Bevacizumab	3	5	6	1 - 3	2,0 (2,0)
Aflibercept	8	11	25	1 - 6	3,1 (3,0)
Triamcinolone	1	2	2	2 - 2	2,0 (2,0)
Retinal occlusion	n=44	n=49	n=155		
Ranibizumab	41	46	141	1 - 8	3,4 (3,0)
Aflibercept	4	4	10	1 - 3	2,5 (3,0)
Triamcinolone	4	4	4	2 - 2	2,0 (2,0)
Other	n=26	n=31	n=92		
Ranibizumab	23	28	73	1 - 7	3,2 (3,0)
Bevacizumab	1	1	3	3 - 3	3,0 (3,0)
Aflibercept	4	4	11	1 - 4	2,8 (3,0)
Triamcinolone	3	4	5	1 - 2	1,7 (2,0)

Source: Patient records evaluation form, 2018-2023.

Table 13. Frequency of injections given to patients who completed treatment with intravitreal injections (n=247) at the Retina Outpatient Clinic of the Vision Unit of the Bettina Ferro de Souza University Hospital, according to underlying disease. Belém, 2018-2023.

Baseline disease (isolated or associated) and substance used	Patients (n; %)	Eyes (n; %)	Injections administered		
			n; %	Min. - Max.	Average (Median)
Age-Related Macular Disease	n=98	n=129	n=540		
Ranibizumab	91	122	492	1 - 50	5,4 (4,0)
Bevacizumab	1	1	3	3 - 3	3,0 (3,0)
Aflibercept	21	31	45	1 - 3	2,1 (2,0)
Diabetic retinopathy	n=92	n=129	n=413		
Ranibizumab	89	126	386	1 - 12	4,3 (3,0)
Bevacizumab	2	3	4	1 - 3	2,0 (2,0)

Aflibercept	7	9	21	1 - 6	3,0 (3,0)
Triamcinolone	1	2	2	2 - 2	2,0 (2,0)
Retinal occlusion	n=39	n=43	n=143		
Ranibizumab	36	40	131	1 - 8	3,6 (3,0)
Aflibercept	4	4	10	1 - 3	2,5 (3,0)
Triamcinolone	1	2	2	2 - 2	2,0 (2,0)
Other	n=22	n=26	n=77		
Ranibizumab	20	24	61	1 - 7	3,1 (3,0)
Aflibercept	4	4	11	1 - 4	2,8 (3,0)
Triamcinolone	3	4	5	1 - 2	1,7 (2,0)

Source: Patient records evaluation form, 2018-2023.

The following table shows the frequency of intravitreal injections applied according to the condition (patients who started or finished treatment), the underlying disease and the substance used; it can be seen that ranibizumab was the most frequently used substance, alone or in combination, regardless of the underlying disease or condition (Table 14), as can also be seen in figure 03.

Table 14. Frequency of intravitreal injections given to patients seen at the Retina Outpatient Clinic of the Vision Unit of the Bettina Ferro de Souza University Hospital according to condition, underlying disease and substance used. Belém, 2018-2023.

Substance used and condition	Frequency (n; %)				Total
	AMD	RDM	OR	Other	
Started treatment					
Ranibizumab	524; 43,5	467; 38,8	141; 11,7	73; 6,0	1205
Bevacizumab	3; 25,0	6; 50,0	-	3; 25,0	12
Aflibercept	48; 51,1	25; 26,6	10; 10,6	11; 11,7	94
Triamcinolone	-	2; 18,1	4; 36,4	5; 45,5	11
Finalised the treatment					
Ranibizumab	492; 46,0	386; 36,1	131; 12,2	61; 5,7	1070

Bevacizumab	3; 42,9	4; 57,1	-	-	7
Aflibercept	45; 51,8	21; 24,1	10; 11,5	11; 12,6	87
Triamcinolone	-	2; 22,2	2; 22,2	5; 55,6	9

AMD: Age-Related Macular Disease. **DRM:** diabetic retinopathy. **RO:** retinal occlusion. **Source:** Patient records evaluation form, 2018-2023.

Figure 3: Frequency of intravitreal injections given to patients treated at the Retina Outpatient Clinic of the Vision Unit of the Bettina Ferro de Souza University Hospital, according to underlying disease and substance used. Belém, 2018-2023.



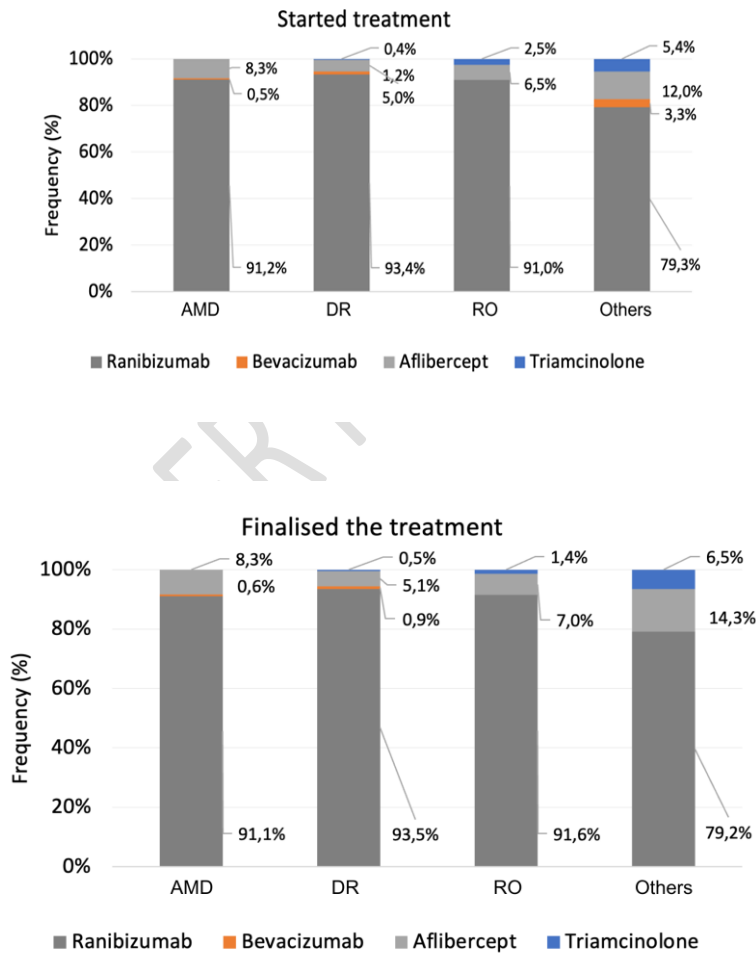

ac
each substance administered, alone or in combination with the others, and Table 16

d eyes,
:tions of

shows this data for those who finished treatment at the Retina Outpatient Clinic of the Vision Unit of the Bettina Ferro de Souza University Hospital.

Table 15. Number of patients and intravitreal injections given to patients who started at the Retina Outpatient Clinic of the Vision Unit of the Bettina Ferro de Souza University Hospital, according to underlying disease. Belém, 2018-2023.

Substance used and number of injections	Baseline disease and frequency (n)							
	AMD		RDM		OR		Other	
	Pcts	Eyes	Pcts	Eyes	Pcts	Eyes	Pcts	Eyes
Ranibizumab								
1	7	8	10	10	7	7	7	7
2	7	8	3	5	-	-	3	3
3	37	37	40	43	23	24	6	6
4	6	7	7	12	2	2	1	1
5	6	12	9	15	-	-	-	-
6	21	34	31	58	7	11	4	7
7	4	7	3	6	1	1	2	4
8	6	9	1	2	1	1	-	-
9	1	1	1	2	-	-	-	-
10	-	-	1	2	-	-	-	-
11	2	3	-	-	-	-	-	-
12	1	2	2	4	-	-	-	-
14	2	3	-	-	-	-	-	-
15	1	2	-	-	-	-	-	-
50	1	2	-	-	-	-	-	-
Bevacizumab								
1	-	-	1	1	-	-	-	-
2	-	-	1	2	-	-	-	-
3	1	1	1	2	-	-	1	1
Aflibercept								
1	7	10	1	1	1	1	1	1
2	4	8	1	2	-	-	-	-

3	11	14	4	4	3	3	2	2
4	-	-	1	2	-	-	1	1
6	-	-	1	2	-	-	-	-

Triamcinolone

1	-	-	-	-	-	-	1	1
2	-	-	1	2	2	4	2	3

AMD: Age-Related Macular Disease. **DRM:** diabetic retinopathy. **RO:** retinal occlusion. **Pcts:** patients. **Source:** Patient records evaluation form, 2018-2023.

Table 16. Number of patients and intravitreal injections given to patients who ended up in the Retina Outpatient Clinic of the Vision Unit of the Bettina Ferro de Souza University Hospital, according to underlying disease. Belém, 2018-2023.

Substance used and number of injections	Baseline disease and frequency (n)							
	AMD		RDM		OR		Other	
	Pcts	Eyes	Pcts	Eyes	Pcts	Eyes	Pcts	Eyes
Ranibizumab								
1	3	4	7	7	3	3	6	6
2	5	6	2	3	-	-	3	3
3	35	35	37	39	23	24	6	6
4	6	7	5	8	1	1	-	-
5	5	10	7	11	-	-	-	-
6	20	32	24	44	6	9	4	7
7	3	6	2	4	1	1	1	2
8	6	9	1	2	1	1	-	-
9	1	1	1	2	-	-	-	-
10	-	-	1	2	-	-	-	-
11	2	3	-	-	-	-	-	-
12	1	2	2	4	-	-	-	-
14	2	3	-	-	-	-	-	-
15	1	2	-	-	-	-	-	-
50	1	2	-	-	-	-	-	-
Bevacizumab								
1	-	-	1	1	-	-	-	-

3	1	1	1	2	-	-	-	-
Aflibercept								
1	7	10	1	1	1	1	1	1
2	4	8	1	2	-	-	-	-
3	10	13	4	4	3	3	2	2
4	-	-	-	-	-	-	1	1
6	-	-	1	2	-	-	-	-
Triamcinolone								
1	-	-	-	-	-	-	1	1
2	-	-	1	2	1	2	2	3

AMD: Age-Related Macular Disease. **DRM:** diabetic retinopathy. **RO:** retinal occlusion. **Pcts:** patients. **Source:** Patient records evaluation form, 2018-2023.

With regard to origin, figure 04 illustrates the distribution of patients seen at the Retina Outpatient Clinic of the Vision Unit of the Bettina Ferro de Souza University Hospital according to origin and treatment status, showing that the proportion of patients according to origin remained similar considering their treatment status, with the majority coming from the state of Pará.

Figure 4: Distribution of patients seen at the Retina Outpatient Clinic of the Vision Unit of the Bettina Ferro de Souza University Hospital according to origin and treatment status. Belém, 2018-2023



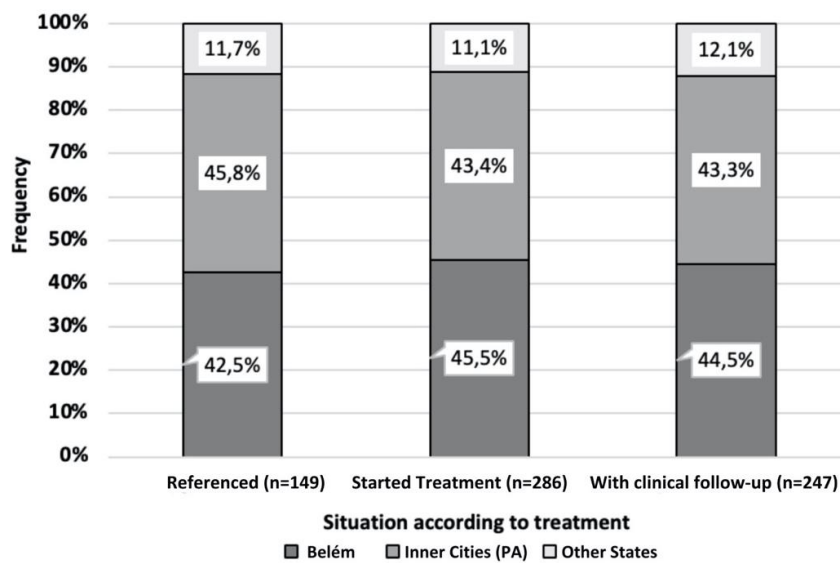

DISCUSSION

According to the data found in this study, among the 419 medical records of patients treated at the Retina's ambulatory of this Reference Ophthalmological Center, the average age of vitreoretinal diseases was 66.6 years (95%CI: 65.4 - 67.7), ranging from 17 to 100 years, with no predominance in relation to gender (female: 51.8% and male: 48.2%; $p=0.4941$). In agreement with this statistic and based on the most prevalent retinal diseases in the study, Kleinet *al.*¹³ and Clemonset *al.*²⁷ when discussing the epidemiology of Age-Related Macular Disease (AMD) agree that it is more prevalent in elderly, white, smoking patients with a high body mass index (BMI). In Diabetic Retinopathy (DR), based on data from the Ministry of Health's Surveillance of Risk and Protective Factors for Chronic Diseases by Telephone Survey (Vigitel)²⁸, it was observed an increase of 54 per cent in cases among men and 28 per cent among women, with a 24 per cent increase in patients over 65 years of age. According to the study by Solomonet *al.*¹⁵, DR is one of the main causes of irreversible visual loss in the world and is considered the biggest cause of blindness in the population aged between 16 and 64. According to Gutman and The Eye Disease Case-Control Study Group, retinal venous occlusions (RVO) are the second most common cause of retinal vascular

Comment [KJ27]: The sentences are lengthy and complex, making it challenging for readers to follow the information smoothly. Consider breaking down some of the longer sentences into shorter, more digestible ones to improve readability.

Comment [KJ28]: It is important to note that the existing body of literature, along with its authors, cannot presage or concur with findings in future articles. A correct sentence would be: "The results of our study are consistent with previous literature, corroborating the findings of Klein et al. and Clemons et al"

disease, second only to DR^{19,29}, affecting individuals of both sexes, and are most common between the ages of 60 and 70³⁰.

As for the underlying diseases assessed in this study, whether occurring alone or in combination with others, the most common was Diabetic retinopathy, followed by AMD and retinal vein occlusion. Evidence reinforced by the study by Bourne *et al.*¹⁶, Silveira *et al.*,³⁰ Alves *et al.*³¹ and Mendanha *et al.*³², who consider DR as an important cause of blindness, contributing 2.6% of all blind people worldwide and affecting around 35% to 40% of diabetics, being present after 20 years of the disease in around 90% of patients with insulin-dependent DM and in approximately 60% of patients with non-insulin-dependent DM. About AMD, Kleinet *et al.*¹³ emphasize that in developed countries it is considered the main cause of irreversible blindness and has a prevalence of approximately 6.5% of the population over 40. According to Gutman¹⁹, retinal venous occlusions are the second most common cause of retinal vascular disease, just behind the DR, and according to Rosa³³ they are correlated with high intraocular pressure, systemic arterial hypertension, high BMI, diabetes, cardiovascular disease and dyslipidemia, risk factors that are also directly correlated with DR, showing their high prevalence, especially in this population.

Six patients had associated eye diseases: three had both diabetic retinopathy and retinal vein occlusion, one had a diagnosis of AMD and angioid streaks, one had retinal vein occlusion and Irvine Gass Syndrome concomitantly and one had diabetic retinopathy and cystoid macular edema. In this study, even the patients who had associated diseases in their diagnosis had one of the most prevalent pathologies. This is in line with Shiroma²⁰, in an analysis by the Brazilian Retina and Vitreous Society, which states that the most prevalent pathologies treated with anti-angiogenic drugs were AMD, followed by DR with Diabetic Macular Edema (DME) and OVR.

In this study, of all the 419 patients who were referred for antiangiogenic therapy at the Retina Outpatient Clinic of the HUBFS-UFGA Vision Unit, the following clinical indications were given: 140 patients with an indication for therapy for the right eye only, of whom 68.6% (96/140) at least started therapy; 156 patients with an indication for therapy for the left eye only, of whom 64.1% (100/156) started therapy and 123 patients with an indication for therapy for

Comment [KJ29]: The Authors must ensure consistency in referencing studies and sources. For instance, in the paragraph discussing the prevalence of retinal diseases, there are multiple references cited within the same sentence, which can be confusing. Try to organize the references more clearly or cite them separately for each point.

both eyes, of whom 73.2% (90/123) carried out at least one application, totaling 286 (68.3%; 286/419) patients who started treatment and received one or more substances. Intravitreal therapy has been widely used due to the ease of surgical access to the eye and well-defined pharmacology³⁴. Furthermore, according to an analysis by Kurzet *al.*⁶¹, the drugs injected into the vitreous, due to the blood-retinal barrier, remain at constant therapeutic levels, minimizing systemic adverse effects. Classic ocular treatment routes include topical, periocular and systemic. Aiello *et al.*²⁴ emphasize that the greater use of the intravitreal route is due to its lower risk of complications compared to other invasive procedures and greater safety.

Lucena and Yamane³⁶ emphasize that intravitreal treatment with anti-angiogenic drugs aims to reduce VEGF, which is responsible for vascular alterations due to retinal ischemia, by blocking this protein that is essential to the pathological neovascularization process. According to studies by Aiello *et al.*²⁴ and Adamis *et al.*³⁷, of all the forms of VEGF, VEGF-A and its isoforms - especially the VEGF₁₆₅ isoform according to studies by Ferrara *et al.*³⁸, Parket *al.*³⁹ and Ishida *et al.*⁴⁰ - were considered to be the most closely related to pathological angiogenesis, because in addition to increasing vascular permeability and inducing the formation of neovessels, VEGF-A inhibits the apoptosis mechanism of these cells, and has therefore become the most important target of this therapy. Of the 286 patients who started treatment in this study, complete follow-up data was available for 86.4% (247/286) of the patients, corresponding to 59.0% (247/419) of the patients initially included in the study, reinforcing the difficulty of access to this therapy.

As for the substances injected into these patients, there was a predominance of Ranibizumab (232/247), the frequency of which totaled 1054/1144 injections. Ranibizumab continued to prevail according to the underlying disease and the substance injected, with a total of 90% of injections carried out for the treatment of AMD, 87% for the treatment of DR, 33% for the treatment of Retinal Vein Occlusion and 100% of cases for the treatment of Neovascular Glaucoma, Hypertensive Retinopathy, Polypoidal Choroidal Vasculopathy (PCV) and Cystoid Macular Edema (CME). This finding corroborates several studies that classify Ranibizumab as the drug of choice for

various widely prevalent pathologies such as exudative AMD through the Marina, Anchor and Pier studies, for example. According to Garcia *et al.*⁴¹, Rosenfeld *et al.*⁴² and Brown *et al.*⁴³ this drug is considered the gold standard for treatment due to its greater ease in crossing the vitreoretinal interface as it has a molecular weight of less than 48 kDa.

Behind Ranibizumab, a proportion of patients used Aflibercept (36/247), the frequency of which totaled 87/1144 injections, considered the second most used drug in this study. According to studies by Chappel *et al.*¹⁰, Papadopoulo *et al.*⁴⁴ and Stewart *et al.*⁴⁵, this drug, considered a fusion protein, is highly specific in inhibiting VEGF A, VEGF B and placental growth factor (PIGF) 1 and 2 with high affinity. As it has a higher molecular weight, it has a longer biological effect and lower retinal clearance.

In this study, only a small proportion used Triamcinolone Acetate (4/247). This drug is used as an adjuvant in the treatment of various proliferative and edematous intraocular diseases, or in cases of refractoriness to anti-angiogenic drugs according to Fialho *et al.*⁴⁶ and Schwartz *et al.*⁴⁷, which is why it was used in the treatment of Irvine Gass Syndrome, Intermediate Uveitis and an isolated case of an association of Diabetic Retinopathy and Irvine Gass, reinforcing the indications described in the literature.

Of the 286 patients followed up at the Retina Outpatient Clinic of the HUBFS-UFPA Vision Unit, according to the frequency of eyes injected, the "Treat and Extend" regime for intravitreal injections with anti-angiogenic drugs was followed, based mainly on the OCT of these patients. This regimen, highlighted by Engelbert⁴⁸ and Spaide⁴⁹, corresponds to extending the interval of injections as long as there is no macular fluid or at a fixed maximum interval of 3 months, with the aim of reducing recurrences and improving long-term prognosis. This scheme reduces patient costs, but also the consequences of excessive use of anti-angiogenic drugs, such as macular atrophy⁵⁰.

According to visual acuity before and after injections, by laterality of the treated eye, no statistical difference was observed, although the frequency of eyes with acuity $\geq 20/400$ after injections was higher for both right and left eyes,

Comment [KJ30]: Authors must use appropriate wording and rephrase this sentence for better understanding

reinforcing the efficiency of intravitreal injections with antiangiogenics as the gold standard for treating retinal diseases^{12,42,43, 46,47}.

CONCLUSION

After analyzing 419 patient records and 540 eyes injected, the epidemiological profile showed that the proportion of men and women in the sample was similar, with no gender predominance. Most of the patients were over 60 years old and had diabetic retinopathy, AMD or retinal occlusion. Just over half started intravitreal treatment indicated with anti-angiogenic drugs (286/419) and received one or more substances. Of the 286 patients who started treatment, 86.4 per cent were followed up, corresponding to 59 per cent of the patients initially included in the study.

With regard to the distribution of patients seen at the Retina Outpatient Clinic of this Ophthalmological Reference Center, most of the patients referred were from the interior of Pará (45.8%) and among those who started treatment with intravitreal therapy with antiangiogenics, the majority were from Belém - Pará, as were those who remained in clinical follow-up.

Among the patients who underwent follow-up treatment, the majority were aged 70-79 years, were female and had an average of 106 eyes injected. Among the substances injected, Ranibizumab was the drug with the highest number of injections (1182/1297), and the AMD and DR portion accounted for 81.6% of the injections administered (1058/1297).

Considering the evolution of visual acuity, it was observed that the frequency of eyes that evolved with some kind of improvement after treatment was significantly higher than the cases without alterations or with worsening, although there was no significant difference in relation to the number of applications administered.

This data reinforces the difficulty faced by these patients in accessing eye care and available treatment, especially in towns outside the state capital, which consequently worsens their visual prognosis. In addition, as this is a medication with a high financial cost, there is a need for greater targeting of

Comment [KJ31]: The conclusion section is extensive. Authors need to summarize the study's key findings, addressing important points could further strengthen its impact and relevance in the field of vitreoretinal medicine.

Also, providing specific recommendations or suggestions for improving access to care in underserved areas would enhance the practical implications of the study.

these patients, as well as early diagnosis of various vitreoretinal pathologies that can be treated with these medications, allowing the identification of the main etiologies prevalent in the Amazon Region and thus helping to prevent them.

REFERENCES

1. LAI TY, LIU S, DAS S, LAM DS. Intravitreal injection - technique and safety. *Asia Pac J Ophthalmol (Phila)*. 2015;4(6):321-8.
2. CHEUNG N, WONG IY, WONG TY. Ocular anti-VEGF therapy for diabetic retinopathy: overview of clinical efficacy and evolving applications. *Diabetes Care*. 2014 Apr; 37 (4):900-5.
3. BROWN DM, SCHMIDT-ERFURTH U, DO DV, HOLZ FG, BOYER DS, MIDENA E, *et al.*. Intravitreal aflibercept for diabetic macular oedema: 100-week results from the VISTA and VIVID studies. *Ophthalmology*. 2015 Oct; 122 (10):2044-52.
4. PIZZARELLO, LOUIS *et al.*. VISION 2020: The Right to Sight: a global initiative to eliminate avoidable blindness. *Archives of ophthalmology*, v. 122, n. 4, p. 615-620, 2004.
5. HOLZ FG, ROIDER J, OGURA Y, KOROBNELNIK JF, SIMADER C, GROETZBACH G, VITTI R, BERLINER AJ, HIEMEYER F, BECKMANN K, ZEITZ O, SANDBRINK R. VEGF Trap-Eye for macular oedema secondary to central retinal vein occlusion: 6-month results of the phase III GALILEO study. *Br J Ophthalmol*. 2013;97(3):278-84.
6. OGATA, MSP. Efficacy and safety of antiangiogenic drugs in the treatment of retinopathy of prematurity: systematic review and meta-analysis. Botucatu, 2018.
7. HERA R, Keramidas M. Expression of VEGF and angiopoietins in subfoveal membranes from patients with age-related macular degeneration. *Am J Ophthalmol*. 2005;139:589-96.
8. PEYMAN GA; LAD EM; MOSHFEGHI DM. Intravitreal injection of therapeutic agents. *Retina*. 2009;29(7):875-912.
9. CAMPOCHIARO PA. Ocular neovascularisation and excessive vascular permeability. *Expert Opin Biol Ther* 2004;4(9): 1395-402.

10. CHAPPELOW AV; KAISER PK. Neovascular age-related macular degeneration: potential therapies. *Drugs* 2008;68(8):1029-36.
11. MICHELS S, ROSENFELD PJ, PULIAFITO CA, MARCUS EN, VENKATRAMAN AS. Systemic bevacizumab (Avastin) therapy for neovascular age-related macular degeneration twelve-week results of an uncontrolled open-label clinical study. *Ophthalmology* 2005; 112(6):1035-47
12. THE CATT RESEARCH GROUP. Ranibizumab and bevacizumab for neovascular age-related macular degeneration. *Engl J Med* 2011;364(20):1897-908
13. KLEIN R; CHOU CF; KLEIN BE *et al.*. Prevalence of age-related macular degeneration in the US population. *Arch Ophthalmol* 2011;129(1):75-80.
14. MACULAR PHOTOCOAGULATION STUDY GROUP. Laser photocoagulation of subfoveal neovascular lesions in age-related macular degeneration. *Arch Ophthalmol* 1991;109(9):1220.
15. SOLOMON SD; LINDSLEY K; VEDULA SS; KRZYTOLIK MG; HAWKINS BS. Anti-vascular endothelial growth factor for neovascular age-related macular degeneration. *Cochrane Database Syst Rev* 2014; (8):CD005139.
16. BOURNE RR; STEVENS GA; WHITE RA; SMITH JL; FLAXMAN *et al.*. Causes of vision loss worldwide, 1990-2010: a systematic analysis. *Lancet Global Health* 2013;1:e339-e349
17. ZHANG X; ZENG H; BAO S; WANG N; GILLIES MC. Diabetic macular oedema: new concepts in patho-physiology and treatment. *Cell Biosci.* 2014;4:27. doi:10.1186/2045-3701-4-27.
18. THE BRANCH VEIN OCCULSION STUDY GROUP. Argon laser photocoagulation for macular oedema in branch vein occlusion. *Am J Ophthalmol* 1984;98:271-82.
19. GUTMAN FA; ZEGARRA H. The natural course of temporal retinal branch vein occlusion. *Trans Am Acad Ophthalmol Otolaryngol* 1974;78:OP178-92.
20. SHIROMA HF, FARAH ME, TAKAHASHI WY, GOMES AM, GOLDBAUM M, RODRIGUES EB. Survey: technique of performing intravitreal injection among members of the Brazilian Retina and Vitreous Society (SBRV). *Arq Bras Oftalmol.* 2015;78(1):32-5
21. ANDRADE RE, MUCCIOLI C, FARAH ME, NUSSENBLATT RB, BELFORT R JR. Intravitreal triamcinolone injection in the treatment of serous retinal

- detachment in Vogt-Koyanagi-Harada syndrome. *Am J Ophthalmol.* 2004;137(3):572-4.
22. MCCUEN BW 2ND, BESSLER M, TANO Y, CHANDLER D, MACHEMER R. The lack of toxicity of intravitreally administered triamcinolone acetonide. *Am J Ophthalmol.* 1981;91(6):785-8.
23. PEYMAN GA, MOSHFEGHI DM. Intravitreal triamcinolone acetonide. *Retina.* 2004;24(3):488-90.
24. AIELLO LP, AVERY RL, ARRIGG PG, KEYT BA, JAMPEL HD, SHAH ST, *et al.* Vascular endothelial growth factor in ocular fluid of patients with diabetic retinopathy and other retinal disorders. *N Engl J Med.* 1994;331(22):1480-7.
25. LAKATOS, E. M.; MARCONI, M. de A. *Fundamentals of scientific methodology.* 6. ed. 5. reimp. São Paulo: Atlas, 2007.
26. FONTELLES M.J, SIMÕES M.G., FARIAS, S.H., FONTELLES, R.G.S. *Scientific Research Methodology: Guidelines for Elaboration of a Research Protocol.* *Rev. para. me ;* 23(3)jul.-set. 2009.
27. CLEMONS TE, MILTON RC, KLEIN R, SEDDON JM, FERRIS FL 3rd; Age-Related Eye Disease Study Research Group. Risk factors for the incidence of Advanced Age-Related Macular Degeneration in the Age-Related Eye Disease Study (AREDS) AREDS report no. 19. *Ophthalmology.* 2005;112(4):533-9.
28. FONTELLES M.J, SIMÕES M.G., FARIAS, S.H., FONTELLES, R.G.S. *Scientific Research Methodology: Guidelines for Elaboration of a Research Protocol.* *Rev. para. me ;* 23(3)jul.-set. 2009.
29. HWANG HS, CHAE JB, KIM JY, KIM DY. Association Between Hyperreflective Dots on Spectral-Domain Optical Coherence Tomography in Macular Edema and Response to Treatment. *Invest Ophthalmol Vis Sci.* 2017 Jan; 58(13):5958-5967.
30. BARRIGA-SALAVERRY, Guillermo. Tomographic biomarkers in diabetic macular oedema. *Rev Med Hered, Lima, v. 33, n. 1, p. 56-63, enero 2022.*
31. ALVES AP, *et al.* Retinopathy in hypertensive and/or diabetic patients in a family health unit. *Revista Brasileira de Oftalmologia,* 2014; 73(2): 108-111.
32. MENDANHA DBA, *et al.* Risk factors and incidence of diabetic retinopathy. *Revista Brasileira de Oftalmologia,* 016; 75 (6): 443-446.
33. ROSA, AAM. Branch occlusion of the central retinal vein. *Arq Bras Oftalmol* 2003;66:897-90.

34. MCALLISTER IL. Central retinal vein occlusion: a review. *Clin Exp Ophthalmol*. 2012;40(1):48-58
35. KURZ D, CIULLA TA. Novel approaches for retinal drug delivery. *Ophthalmol Clin North Am*. 2002;15(3):405-10. Review.
36. LUCENA, DIOGO and YAMANE, RIUITIRO. Antiangiogenic agents in glaucoma. *Revista Brasileira de Oftalmologia* [online]. 2008, v. 67, n. 6 [Accessed 10 August 2023], pp. 313-320.
37. ADAMIS AP, MILLER JW, BERNAL MT, D'AMICO DJ, FOLKMAN J, YEO TK, *et al.*. Increased vascular endothelial growth factor levels in the vitreous of eyes with proliferative diabetic retinopathy. *Am J Ophthalmol*. 1994;118(4):445-50.
38. FERRARA N, GERBER HP, LECOUTER J. The biology of VEGF and its receptors. *Nat Med*. 2003;9(6):669-76.
39. PARK JE, KELLER GA, FERRARA N. The vascular endothelial growth factor (VEGF) isoforms: differential deposition into the subepithelial extracellular matrix and bioactivity of extracellular matrix-bound VEGF. *Mol Biol Cell*. 1993;4(12):1317-26.
40. ISHIDA S, USUI T, YAMASHIRO K, KAJI Y, AMANO S, OGURA Y, *et al.*. VEGF164-mediated inflammation is required for pathological, but not physiological, ischemia-induced retinal neovascularisation. *J Exp Med*. 2003;198(3):483-9.
41. GARCIA FILHO C.A, PENHA FM, GARCIA CA. Treatment of exudative AMD: review of antiangiogenic drugs. *Rev Bras Oftalmol*. 2012; 71 (1): 63-9
42. ROSENFELD PJ, BROWN DM, HEIER JS, BOYER DS, KAISER PK, CHUNG CY, KIM RY; MARINA STUDY GROUP. Ranibizumab for neovascular age-related macular degeneration. *Engl J Med*. 2006;355(14):1419-31. Comment in: *N Engl J Med*. 2006;355(14):1409-12. *N Engl J Med*. 2007;356(7):748-9; author reply 749-50. *N Engl J Med*. 2007;356(7):747-8; author reply 749-50. *Engl J Med*. 2006;355(14):1493-5.
43. BROWN DM, MICHELS M, KAISER PK, *et al.* - ANCHOR Study Group. Ranibizumab versus verteporfin photodynamic therapy for neovascular age-related macular degeneration: Two- 64 year results of the ANCHOR study. *Ophthalmology* 2009;116:57-65.

44. PAPADOPOULOS, N., MARTIN, J., RUAN, Q. *et al.* Binding and neutralisation of vascular endothelial growth factor (VEGF) and related ligands by VEGF Trap, ranibizumab and bevacizumab. *Angiogenesis* 15, 171-185 (2012).
45. STEWART MW, ROSENFELD PJ. Predicted biological activity of intravitreal VEGF Trap. *Br J Ophthalmol* 2008;92:667-8.
46. FIALHO, S. L.; SILVA-CUNHA, A. S. Drug transport system for the posterior segment of the eye: fundamental bases and applications. *Arquivo Brasileiro de Oftalmologia*, v.1, n.70, p.173-179, 2007.
47. SCHWARTZ S. G.; FLYNN JR. F. W. Pharmacotherapies for diabetic retinopathy: present and future. *Experimental Diabetes Research*, v.10, p. 52487-52495, 2007.
48. ENGELBERT M, ZWEIFEL SA, FREUND KB. "Treat and extend" dosing of intravitreal anti-vascular endothelial growth factor therapy for type 3 neovascularisation/retinal angiomatous proliferation. *Retina*. 2009;29(10):1424-31.
49. SPAIDE R. Ranibizumab according to need: a treatment for age-related macular degeneration. *Am J Ophthalmol*. 2007;143(4):679-80. Comment on: *Am J Ophthalmol*. 2007;143(4):566-83.
50. ÁVILA M, GARCIA JMBB, ISAAC DLC. Age-related macular degeneration: present and future. *e-Oftalmo.CBO: Rev Dig Oftalmol*. 2015;1(2):1-2.