

Case study

Chronic Myelomonocytic Leukaemia (CMML) and Vasculitis: A rare but known association

ABSTRACT

Aims: To illustrate the relationship between CMML and SIADs.

Presentation of Case: This report presents a case of a 68-year-old gentleman with newly-diagnosed CMML with SIADs. CMML was proven with bone marrow examination findings and a negative BCR-ABL. During hospitalization noted, the patient developed painless right inguinal swelling. Urgent imaging revealed focal arteritis of the right distal external iliac/proximal common femoral artery and a small focal dissection of the infrarenal abdominal aorta. However, he was asymptomatic and denied other connective tissue disorder symptoms. He was started on cytoreductive therapy for CMML and was treated conservatively for the arteritis and dissection of the infrarenal abdominal aorta. A follow-up scan revealed resolution of arteritis.

Discussion: Chronic myelomonocytic leukaemia (CMML) with systemic inflammatory and autoimmune diseases (SIADs) is rare. The mainstay of treatment is corticosteroids, immunosuppressants, and, most importantly, treating the root cause.

Conclusion: This case highlighted the importance of recognizing the possible SIADs associated with CMML. Treating the CMML might lead to resolution of SIADs.

Keywords: *Chronic myelomonocytic leukaemia; Systemic inflammatory and autoimmune diseases; vasculitis; cytoreduction*

INTRODUCTION

CMML is a rare form of haematological malignancy. According to World Health Organization (WHO) revised classification in 2016, it is classified as myelodysplastic syndrome/myeloproliferative neoplasm (MDS/MPN).¹ SIADs, including large vessel vasculitis, have been reported in 20% patients with CMML.² We reported a case of newly-diagnosed CMML associated with focal dissection of the infrarenal abdominal aorta and focal arteritis of the external iliac/common femoral artery. This case highlighted the importance of a high index of clinical suspicion of SIADs in newly diagnosed CMML/MDS patients.

PRESENTATION OF CASE

A 68-year-old Chinese gentleman, an ex-smoker who was previously healthy, presented to us with one-month history of lethargy and abdominal discomfort associated with early satiety. He was unemployed and had no family history of malignancy. Physical examination revealed a medium-built gentleman with normal vital signs. There were conjunctival pallor and moderate splenomegaly. Initial laboratory tests revealed hyperleukocytosis (total white count of $339.9 \times 10^9/L$) with monocytosis ($11.7 \times 10^3/mm$), as well as anaemia and mild thrombocytopenia (haemoglobin 8.3g/dL, platelet count $129 \times 10^9/L$). A full blood picture (FBP) showed 25% monocytes with 2% blast cells (figure 1,2). A bone marrow examination was performed, and the result was consistent with the diagnosis of CMML-1 (persistent monocytosis $>10\%$ in FBP, $<20\%$ blast in FBP and bone marrow with presence of trilineage dysplasia, negative BCR-ABL1). However, there were no cytogenetic abnormalities detected and next-generation sequencing (NGS) was not performed as it was not available in our centre.

The clinician incidentally noted a pulsatile right inguinal swelling of unknown duration during hospitalization. Clinically it was a painless, pulsatile and expansile swelling. The distal pulses in the lower limbs were present with good volume. Urgent ultrasound (USG) of the right inguinal region revealed focal segmental wall thickenings with soft tissue echogenicity involving the right external iliac artery and right common femoral artery (figure 3a, b). Computed tomography angiography (CTA) of the aorta and bilateral lower limbs was performed. It was reported as a small focal dissection in the infrarenal abdominal aorta at the L3 level with no evidence of leakage and focal arteritis of the right distal external iliac/proximal common femoral artery (figure 4a, b). Urgent vascular surgeon consultation was sought, and the patient was managed conservatively in view of no evidence of leaking.

The patient did not exhibit other connective tissue disorder symptoms. Biohazard screening revealed positive Hepatitis B core antibody with undetectable Hepatitis B viral load level. Tuberculosis workup, including sputum TB GeneXpert, were negative. In addition, vasculitis workup, including ANA, dsDNA, ENA and ANCA were all negative. He was started on cytoreductive therapy with hydroxyurea without corticosteroid. Repeated USG 3 weeks post-cytoreductive therapy demonstrated resolution of focal arteritis of the right external iliac and common femoral artery (figure 5). Currently, he is followed up closely in a local haematology clinic. Hyperleukocytosis has significantly reduced (total white count of $119 \times 10^9/L$) after initiation of hydroxyurea. However, he requires regular blood transfusion fortnightly. There are no recurrence of signs and symptoms suggestive of SIADs.

DISCUSSION

CMML is a complex heterogeneous condition with both myelodysplastic and myeloproliferative features. It is more common in the elderly and shows a male predominance. Diagnosis of CMML can be made through peripheral blood tests, bone marrow examination, chromosomal analysis, and genetic tests. Unlike BCR-ABL1 rearrangement in CML, CMML has no pathognomonic findings.³ CMML can be classified into three subtypes (WHO revised classification 2016) according to the

percentage of blast cells in peripheral blood (PB) and bone marrow (BM). Second classification includes proliferative or dysplastic type according to total white count in peripheral blood. Close monitoring is needed as CMML patients pose a risk of transforming into Acute Myeloid Leukaemia (AML).

SIADs have been reported in 20% of patients with CMML, especially CMML-1.^{2,5} However, the causal relationship between CMML and SIADs is unclear. The common SIADs include systemic vasculitis, arthritis, psoriasis, serositis, and chronic inflammatory demyelinating polyneuropathy.⁶ According to 2012 Revised International Chapel Hill Consensus Conference on Nomenclature of Vasculitides, systemic vasculitis of medium-sized vessels such as polyarteritis nodosa (PAN) and large-sized vessels such as giant-cell arteritis and Takayasu's disease are more likely associated with CMML.⁷

Mainstays of treatment for CMML include cytoreductive therapy, hypomethylating agents (HMA), and haematopoietic stem cell transplantation (HSCT). Novel therapeutic agents are still under research and not in clinical practice yet.³ Initiation of CMML treatment is based on appropriate risk classification. Asymptomatic patients with CMML-0 may be followed up until disease progression or until clinically significant symptoms develop. CMML patients with SIADs are generally treated with corticosteroids and immunosuppressants. However, steroid dependence and relapses remain an issue. Additional immunosuppressive therapy may further worsen cytopenia, which leads to infection. Nevertheless, the usage of HMAs shows positive results in reducing dependency on steroids.⁶

This patient was diagnosed with CMML-1 proliferative type based on WHO classification, with concurrent large-vessel vasculitis. After initiation of cytoreductive therapy, the vasculitis resolved spontaneously. Therefore, this case demonstrated that CMML is likely the antecedent entity and driver of SIADs, and that SIADs may improve or even resolve with the treatment of CMML. It is postulated that myeloid malignancies might trigger a cascade of inflammation leading to SIADs, which was reflected in this case. Since not all CMML patients require treatment, it is crucial to identify the presence of SIADs, which will influence the management of CMML.

CONCLUSION

SIADs associated with CMML are uncommon. The current knowledge regarding CMML with or without SIADs is extracted from studies conducted with small numbers of CMML patients. Further research and studies are required to better understand this disease and its association with SIADs in generating effective treatment plans.

Consent

- Written informed consent was obtained from the patient for publication of this case report and accompanying images and videos. A copy of the written consent is available for review by the Editor-in-Chief of this journal.

Ethics Approval

- Not applicable

References

- 1.) Arber DA, Orazi A, Hasserjian R, et al. The 2016 revision to the World Health Organization classification of myeloid neoplasms and acute leukemia. *Blood*. 2016;127(20):2391-2405. doi:10.1182/blood-2016-03-643544
- 2.) Ambinder AJ, Miller J, DeZern AE. Autoimmune disease in CMML-the chicken or the egg? *Best Pract Res Clin Haematol*. 2020 Jun;33(2):101136. doi: 10.1016/j.beha.2019.101136. Epub 2019 Dec 17. PMID: 32460986.
- 3.) Kwon J. Diagnosis and treatment of chronic myelomonocytic leukemia. *Blood Res*. 2021;56(S1):S5-S16. doi:10.5045/br.2021.2020321
- 4.) Mekinian, Arsène, et al. "Systemic inflammatory and autoimmune manifestations associated with myelodysplastic syndromes and chronic myelomonocytic leukemia: a French multicentre retrospective study." *Rheumatology (Oxford, England)* vol. 55,2 (2016): 291-300. doi:10.1093/rheumatology/kev294
- 5.) Zahid MF, Barraco D, Lasho TL, et al. Spectrum of autoimmune diseases and systemic inflammatory syndromes in patients with chronic myelomonocytic leukemia. *Leuk Lymphoma*. 2017;58(6):1488-1493. doi:10.1080/10428194.2016.1243681
- 6.) Fraison JB, Mekinian A, Grignano E, et al. Efficacy of Azacitidine in autoimmune and inflammatory disorders associated with myelodysplastic syndromes and chronic myelomonocytic leukemia. *Leuk Res*. 2016;43:13-17. doi:10.1016/j.leukres.2016.02.005
- 7.) Hunter, Anthony M et al. "Current Management and Recent Advances in the Treatment of Chronic Myelomonocytic Leukemia." *Current treatment options in oncology* vol. 19,12 67. 27 Oct. 2018, doi:10.1007/s11864-018-0581-6

Full Blood Picture Images

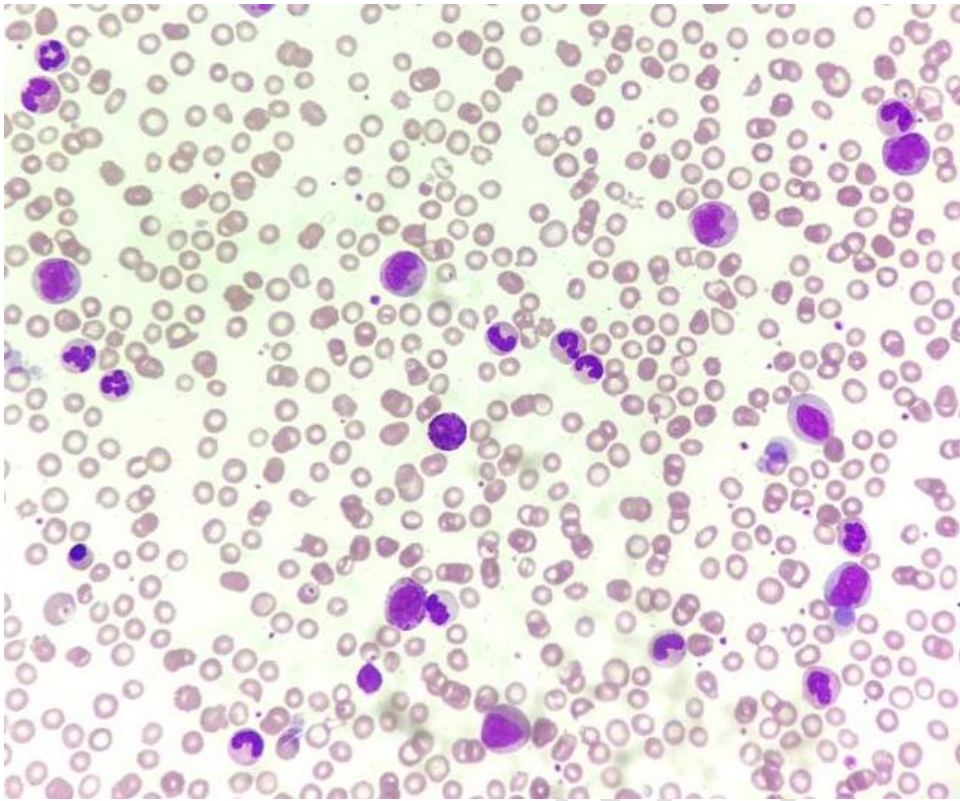

Figure 1: PBF shows neutrophilia and monocytosis. Dysplastic neutrophils with hyposegmentation and hypogranulation are seen (black arrow). A nucleated red cell (dashed arrow) and a myelocyte (arrowhead) are shown.

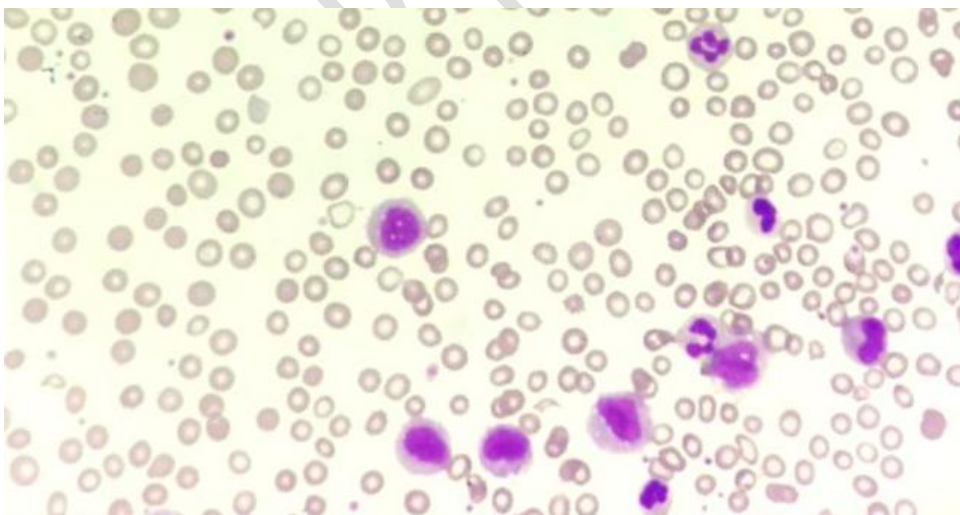

Figure 2: This figure shows monocytes with a few showing abnormal lobulation (black arrow). Macrocytes are prominent in the background red cells.

Radiological images

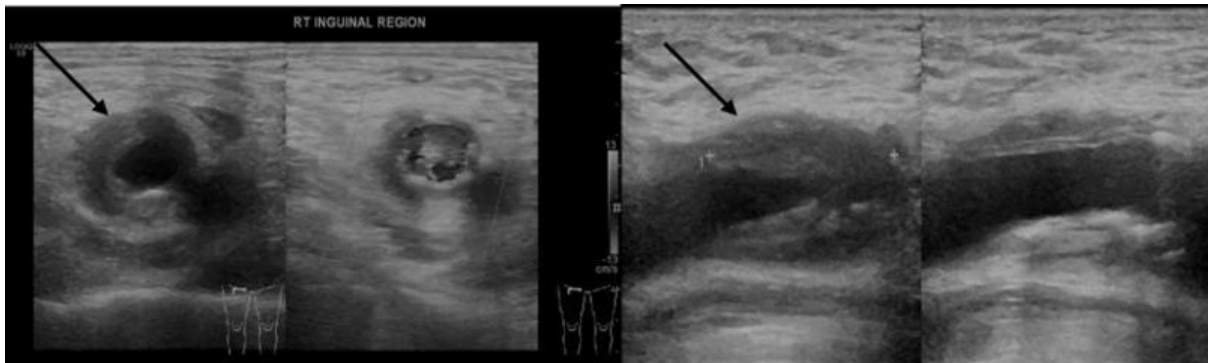

Figure 3a

Figure 3b

Figure 3a, 3b.Initial ultrasound finding of the right inguinal swelling on transverse (3a) view and longitudinal (3b) view shows focal area of wall thickenings (black arrows) associated with surrounding soft tissue echogenicity involving the right external iliac artery, which is confirmed on CT angiogram.

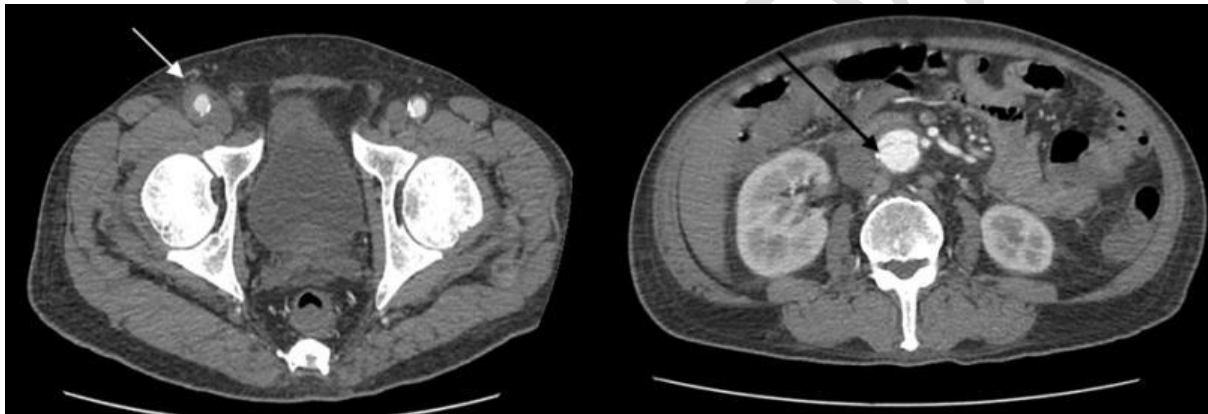

Figure 4a

Figure 4b

Figure 4a, 4b.CT angiogram of the aorta shows circumferential eccentric thickening with enhancement of the vessel wall (white arrow in Figure 4a) at the distal right external iliac artery extending to the proximal common femoral artery. Focal intimal flap at the anterior wall of the infrarenal abdominal aorta at L3 level (black arrow in Figure 4b) is suggestive of focal aortic dissection.

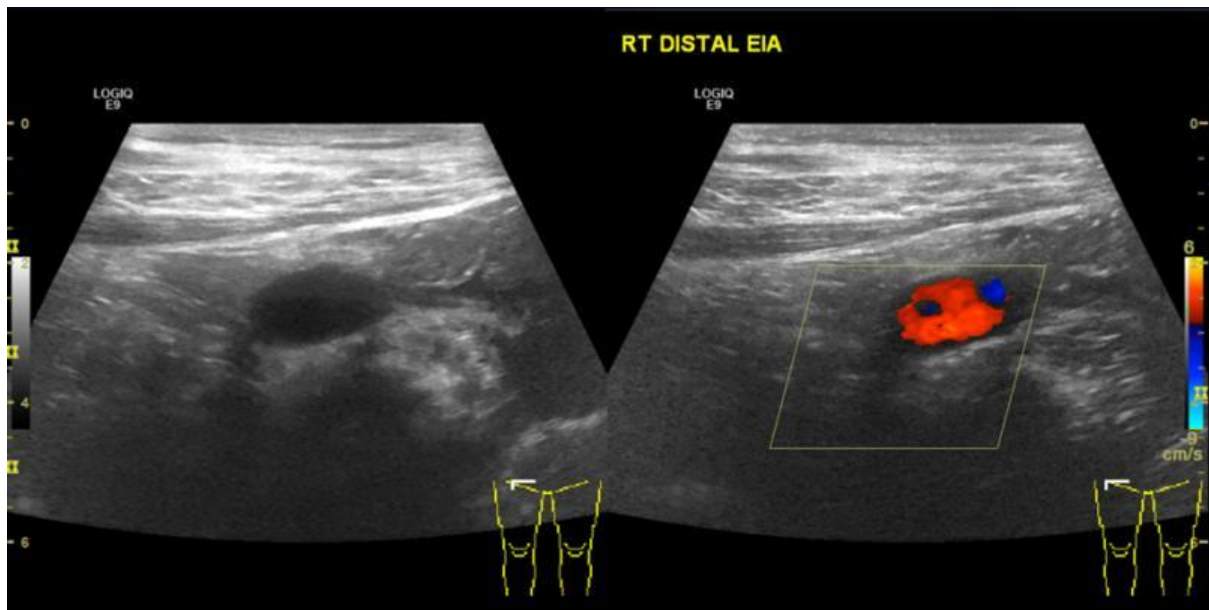

Figure 5: Follow up ultrasound of the right inguinal region shows resolved wall thickening of the right external iliac artery.

Abbreviation List

CMML	Chronic myelomonocytic leukaemia
SIADs	Systemic inflammatory and autoimmune diseases
WHO	World Health Organization
MDS/MPN	Myelodysplastic syndrome/myeloproliferative neoplasm
FBP	Full blood picture
NGS	Next-generation sequencing
USG	Ultrasound
CTA	Computed tomography angiography
ANA	Antinuclear antibody
dsDNA	Double stranded DNA
ENA	Extractable nuclear antigen
ANCA	Antineutrophil cytoplasmic antibody
BM	Bone marrow
AML	Acute myeloid leukaemia

HSCT	Haematopoietic stem cell transplantation
HMA	Hypomethylating agent

UNDER PEER REVIEW