

**Original Research Article**  
**Acute and Chronic Toxicological Assessment  
of the Aqueous Extract of *Khaya senegalensis*  
(Desr.) A. Juss.**

---

**ABSTRACT**

**Aim:** *Khaya senegalensis* is one of the key medicinal plants used discretionarily in folkloric medicine as remedies to several health conditions. This study aimed to establish the safety of *Khaya senegalensis* root aqueous extract in experimental animals with the purpose of optimizing its therapeutic value.

**Methodology:** A total of 74 animals (rats and mice) were randomly assigned into two main groups based on toxicity plan.

**Results:** Acute and the sub-chronic. The acute concentrations of the extract in rat induced dose-dependent clinical signs severities such as: twitching, increase rate of respiration, sedation, abdominal muscle contractions and increased motor activity. The lethal dose 50 value of the extract was estimated as 320mg/ kg body. The chronic concentrated grades especially the higher doses elicited significantly increased serum liver enzymes values when compared to the control, while at low dose the values were comparable to that of the control. Also observed were the evidences of renal cellular pathology ranging from mild to severe tubular cell degeneration, tubular cell depletion and congestion of the renal cortex. The liver pathologies such as hepatic portal congestion, cytoplasmic vacuolations and nuclear degeneration were strikingly visible mostly at the higher doses. The lymphocyte and platelet counts were the only haematological parameters that increased significantly more particularly at low dose when compared with the control.

**Conclusion:** This study has shown that *Khaya senegalensis* seems to be safe only at low doses. However, caution should be taking in its administration for therapeutic purposes especially when long-term usage is desired.

**Keywords:** LD<sub>50</sub>, medicinal plant, cellular pathology, haematology, *Khaya senegalensis*

### **1. INTRODUCTION**

The use of medicinal plants as therapeutic remedies for various diseases condition is a common norm in traditional medicine especially in African society (Tiwari *et al.*, 2004; Tauheed *et al.*, 2021). More than 70% of the African population utilizes medicinal plants to treat various conditions and over 85% of human and animal diseases are cured with herbs or naturally derived compounds (Newman *et al.*, 2016). The abundance of secondary metabolites with important therapeutic values and absence of synthetic preservation in medicinal plants also have improved their effectiveness in treating several life-style related disorders (Rashed *et al.*, 2013). Despite the wide use of medicinal plants in humans and animals as therapeutic remedies for treatment and prevention of diseases, scientific evidence of the quality, efficiency and safety are apparently lacking or not well documented (Jadeja *et al.*, 2011) especially in most of the African indigenous therapy where herbs are consumed crude without specific prescription and thoroughly evaluated toxicity profile

(Yakubu *et al.*, 2003). Even with their increasing acceptance as alternative to modern drugs for treating several disorders, little is known about their mode of action, safety as well as therapeutic dosage that can be ingested without being toxic to body cells. Thorough evaluation and assessment of crude extracts obtained from medicinal plants is therefore necessary to provide information needed for their safe use and subsequent standardization during drug processing into modern therapy.

*Khaya senegalensis* (Desr.) A. Juss. belonging to the family *Meliaceae* (Kolawole *et al.*, 2011) is a tree of African origin. It is majorly distributed in some areas in Nigeria and other West Africa countries such as the sub-Saharan savannah from Senegal to Sudan and Uganda. The West African species are commonly referred to as African mahogany (Okere and Adegeye, 2011). *Khaya senegalensis* is locally known as Ogonwo in Yoruba, Madachi in Hausa, Ono in Igbo (Orwa *et al.*, 2009) and dry zone Mahogany in English (Abubakah *et al.*, 2009).

*Khaya senegalensis* plant is highly reputed for its numerous medicinal purposes and was often used discretionarily in folkloric medicine for the treatment of several disease conditions. The decoction of the stem bark, roots and the leaves extracts are found effective against jaundice, dermatoses, malaria, fever, mucous diarrhea and venereal diseases (Iwu *et al.*, 1993; Onu *et al.*, 2013). The plant extracts also find its application in the treatment of catarrh, epilepsy, hysteria, rheumatic pains, haemorrhoids, painful menstruation, wounds and burns (Abdelgaleil *et al.*, 2004). Previous studies also documented the efficiency of *Khaya senegalensis* root extract in the management of mental illness, leprosy and syphilis (von Maydell, 1986; Aliyu *et al.*, 2018; Mounkoro *et al.*, 2020). Other therapeutic potential of *Khaya senegalensis* includes anti-inflammatory effects (Lompo *et al.*, 1998; Lompo *et al.*, 2007), antidiabetic (Ononamadu *et al.*, 2019; Atawodiet *et al.*, 2014; Mohammed *et al.*, 2014), anti-bacterial (Takin *et al.*, 2013), anti-cancer (Tauheed *et al.*, 2020), antioxidant (Allah *et al.*, 2018), anti-plasmodial activities (Egwimet *et al.*, 2002; Khalid *et al.*, 2016), antisickling (Fall *et al.*, 1999; Sahu *et al.*, 2012), anti-helminthic (Ademola *et al.*, 2004) and anti-trypanosomal activities (Tauheed *et al.*, 2020).

Despite wide use and varieties of health benefit from *Khaya senegalensis* plant, other parts of the plant like leaves, stem and fruit were reported as a remedy for several ailments (Onu *et al.*, 2013). However, there is paucity of information which scientifically confirm the safety of its root extract for therapeutic purposes and human consumption. This study, therefore, evaluated the safety of *Khaya senegalensis* root aqueous extract in experimental animals following acute and prolonged exposure in order to provide guidelines for establishing suitable dose range on further health product development.

## **2. MATERIAL AND METHODS**

### **2.1 Preparation of the Plant Extract**

The roots of *Khaya senegalensis* were collected from the locality of Ibadan in Oyo State, Nigeria. The plant was identified and authenticated as *Khaya senegalensis* at the Herbarium Unit of the Department of Botany, University of Ibadan, Oyo State, Nigeria where the voucher specimen number UIH- 22873 was deposited. The roots were washed in water, allowed to dry in the open laboratory air to a constant weight and grinded into powdery form with a milling machine. Two hundred and fifty grams (250g) of the pulverized root was soaked with two liters (2L) of water for 72 hours with constant agitation on a shaker, the preparation was then filtered using a muslin bag and cotton wool. The filtrate was concentrated to dryness in vacuum by rotary vacuum evaporation (Bibby Sterling®, Germany) and then lyophilized with a freeze dryer. The percentage yield of the extract was calculated. The lyophilized powder was scraped into an air tight container and kept at 4°C till needed.

### **2.2 Experimental Animals**

Twenty (20) apparently healthy Wistar male rats weighing between 100 – 120 grams and fifty-four (54) mice (weighing between 20 – 25 grams) of either sex used in this study were obtained from the Animal House of Ladoke Akintola University of Technology, Mercy land Campus, Osogbo. The experimental animals were maintained in well-ventilated cages, under hygienic condition. They were subjected to mandatory acclimatization in the animal house for two weeks before the commencement of the experiment and were fed with pelletized animal feed and water provided ad libitum. All rats received humane care in accordance to the “Guide for the care and use of laboratory animals” (National Academic Press, Washington DC, USA, 1996) and were approved by the Animal Ethical Committee of the Laboratory of Medical laboratory Sciences of the Faculty of Basic Medical Sciences, Ladoke Akintola University of Technology, Ogbomosh, Oyo State, Nigeria.

### 2.3 Preliminary Phytoconstituents Analysis

Standard methods were used to detect the phytochemical constituents present in the aqueous root extract of *Khaya senegalensis* (Khandelwal, 2005). The percentage alkaloid and phenol content were determined according to methods previously described by Krishnaiah *et al.* (2009). The flavonoids content was determined by aluminum trichloride method using quercetin as reference compound (Zhishen *et al.*, 1999) and the results were expressed as quercetin equivalents (mg quercetin/g dry leaves). The percentage yield of the alkaloid and phenol content was calculated as

$$\text{Percentage yield (\%)} = \frac{\text{Yield (difference)}}{\text{Weight of plant sample used (g)}} \times 100$$

### 2.4 Acute Oral Toxicity Study

The modified experimental procedure reported by Folarin *et al.* (2021) on *Vitellaria paradoxa*, was adopted for the determination of acute toxicity of *K. senegalensis*. Fifty-four (54) mice of either sex, weighing between 20 and 25g, were used for acute toxicity study. The mice were sorted randomly into eight treatment groups and a control group of six animals (n=6) per group. The animals were kept in well-ventilated wired cages. Sequel to an overnight fast, the control group received physiological saline, and each of the exposed groups received aqueous extract of *K. senegalensis* at doses of 10, 20, 40, 80, 160, 320, 640 and 1280 mg/kg, administered through oral gavage with a suitable intubation cannula. Animals were constantly monitored for changes in general behavior continuously for 30 minutes, after 3hr and 24hr post extract administration. Observations were focused on parameters such as piloerection, sensitivity to sound and touch, locomotion, aggressiveness and appearance of faeces. The number of survivors was noted after 24 hours. All surviving animals were humanely euthanized at the end of the study by administering ketamine (100mg/kg) and xylazine (10mg/kg) combination intraperitoneally.

### 2.5 Median Dose Calculation

This was predicated on the approach of Hodge and Sterner (2005). The Dose that kills 50% of the population of the animal was calculated as 320mg/kg and from this dose the low, median and high doses to be administered in the sub-chronic toxicity study were calculated as highlighted below:

$$\begin{aligned} \text{Median Dose} &= 1/10^{\text{th}} \text{ of the LD}_{50} \text{ i.e., } 320; \text{ Median dose} = 32\text{mg/kg} \\ \text{Low Dose} &= 1/2 \text{ of median dose} = 16\text{mg/kg} \\ \text{High dose} &= 2 \times \text{median dose} = 64\text{mg/kg} \end{aligned}$$

### 2.6 Sub-Chronic Toxicity Protocols

Sub-chronic toxicity study was also conducted as described by Folarin *et al.* (2021). Briefly, twenty (20) healthy male Wistar rats were divided into four (4) groups of five animals per group (n=5). The treatment groups received low (16 mg/kg), medium (32 mg/kg) and high (64 mg/kg) doses of the aqueous root extracts of *Khaya senegalensis* derived from the LD<sub>50</sub>. The extract was administered to the rats for a period of 28 consecutive days while the control group received the physiological saline. The animals were observed daily for deviation from normal behavioural signs.

## **2.7 Sample Collection**

Sequel to the termination of the experiment, blood was collected into EDTA and plain sample bottles via orbital sinus venipuncture, for haematological and biochemical analyses, respectively. Thereafter, the animals were humanely euthanized by administering the combination of xylazine (100mg/kg) and xylazine (10mg/kg) intraperitoneally. The liver and kidneys were subsequently excised for histopathological assessments.

## **2.8 Haematological Analysis**

The blood samples collected in the EDTA sample bottles were analyzed immediately after collection using automatic haematological analyzer Cell Dyn®3500 (Abbot Laboratories Ltd, USA). The haematological parameters evaluated include: packed cell volume, haemoglobin count, red blood cell count (RBC), mean cell volume (MCV), mean corpuscular haemoglobin (MCH), mean corpuscular haemoglobin concentration (MCHC), white blood cell count (WBC) and differential (neutrophil, eosinophil, lymphocyte, monocyte, basophil and platelet) counts.

## **2.9 Biochemical Analysis**

The blood samples collected in plain sample bottles were allowed to stand on laboratory bench in an inclined position for 15min and then centrifuged at 3000 rpm for 10minutes. The resultant sera obtained were transferred into an appropriately labeled Eppendorf tube and kept at -20°C before the analysis was conducted. The automatic chemistry analyzer Cobas®Integra 400 plus (Roche Diagnostics Ltd., Switzerland) was used to assay biochemical parameters such as alkaline phosphatase (ALP), alanine transaminase (ALT), aspartate transaminase (AST), albumin and total protein.

## **2.10 Histopathological Preparations of the Tissues**

The excised liver and kidneys tissues were fixed in 10% neutral buffered formalin. The tissues were furthered subjected to routine histological processing technique (dehydration, clearing, infiltration and embedment in paraffin wax). Sections of 5 µm were obtained by using Leica RM 2115-rotatory microtome. The obtained sections were subsequently stained with Haematoxylin and Eosin (H&E) for light microscopy. Photomicrographs were taken at ×400 magnification with the use of Olympus, China. The photomicrographs were evaluated for the presence of histopathological lesions.

## **2.11 Statistical Analysis**

Results were expressed as a mean ± standard error of the mean (SEM). Statistical analysis was performed using one-way analysis of variance and followed by Dunnett test to evaluate significant differences between groups.  $P < 0.05$  was considered statistically significant. All statistical analyses were carried out using GraphPad Prism version 5.00 for Windows (Graph Pad Software, San Diego, CA).

# **3. RESULTS AND DISCUSSION**

## **3.1 Phytochemical Studies**

The percentage yield of the aqueous root extract of *Khaya senegalensis* was 8.46% (w/w), in respect of the dried powder. Qualitative phytochemical analysis of the aqueous root extract of *Khaya senegalensis* revealed the presence of saponins, tannins, flavonoids, alkaloids, terpenoids, sterols and cardiac glycosides while, phlobatannins were, however, absent as presented in Table 1. Alkaloids had the highest yield of 48.68% compared to flavonoids and tannins with 22.53% and 3.14% respectively (Table 2).

**Table 1.** Qualitative phytochemical analysis of aqueous root extract of *Khaya senegalensis*

S/N	Phytochemicals	Detection
1	Saponins	+
2	Tannins	+
3	Flavonoids	+
4	Alkaloid	+
5	Sterol	+
6	Terpenoids	+
7	Cardiac glycoside	+
8	Phlobatannins	-
9	Carbohydrates	+

**Key:** + Present - Absent

**Table 2.** Quantitative phytochemical analysis showing percentage yield of phytochemicals.

Phytoconstituents	Yield	% Yield
Alkaloids	0.972 ± 0.004	48.60 ± 2.04
Flavonoids	0.456 ± 0.001	22.53 ± 1.01
Tannins	0.063 ± 0.002	3.14 ± 0.07

### 3.2 Acute Toxicity Study

The acute toxicity study results of root extract of *K senegalensis* was presented in Table 3. This study showed that severe toxicity of the aqueous root extract of *K senegalensis* was observed at the dose of 1280 mg/kg body weight of the treated animals. This particularly dose was the established LD<sub>100</sub> dose (Table 1) and was typified by complete mortality after 12 hours of extract administration. Also, the experimental animals displayed remarkable changes in behavioural signs such as severe twitching, increase respiratory rate, sedation, abdominal muscle contractions, elevated motor activity, bradypnea, cyanotic (purplish appearance) mucous membranes of the tail and nail and piloerection, comma and death.

Next to this dose in term of severity is 640 mg/kg which caused more than two-third of mortality. The varied doses of 40, 80 and 160 mg/kg elicited in the exposed animals mild to moderate twitching, salivation, abdominal muscle contraction, piloerection and minimally reduced mortality relative to the higher doses. Of note is the normal appearance of the survival animal after 24 hours of extract administration. On the contrary, the lower limit doses of 10 and 20 mg/kg body weight of *K senegalensis* revealed no remarkable changes in the behavioural signs in the surviving animals and more importantly there was no mortality.

**Table 3.** Acute Toxicological Profile of the Different Doses of Aqueous Extract of *Khaya senegalensis* Administered Orally in Mice.

Groups	Dose (mg/kg)	Number of mice	Number of deaths	Percentage (%) death
A	Saline (10ml/kg)	6	0	0
B	10	6	0	0
C	20	6	0	0
D	40	6	1	16.7
E	80	6	1	16.7
F	160	6	2	33.3
G	320	6	3	50
H	640	6	5	83.3
I	1280	6	6	100

### 3.3 Determination of LD<sub>50</sub> from Acute Toxicity Study

The LD<sub>50</sub> value of aqueous root extract of *Khaya senegalensis* was found to be 320mg/kg body weight (Table 3) based on the animal's observation and calculation by Karber. (1931). According to Hodge and Sterner (2005) toxicity scale, the LD<sub>50</sub> of *Khaya senegalensis* aqueous root extract was classified to be moderately toxic (Table 1).

### 3.4 Haematological Profile

The effect of sub chronic exposure of rats to graded doses (16 mg/kg, 32 mg/kg and 64 mg/kg) of *Khaya senegalensis* on the haematological parameters is shown in Table 4. With the exception of exclusive significant increase ( $p < 0.05$ ) in the lymphocyte and platelet counts in rats administered low dose (16mg/kg) of the extract compared to others, there was no significant difference ( $p > 0.05$ ) in the values of the entire haematological parameters (WBC and its differentials, RBC, Hb Conc., PCV, MCV, MCH, MCHC) of the various groups when compared with their respective controls (Table 4).

**Table 4.** Haematological profiles of Wistar rats exposed to sub-chronic administration of different doses of aqueous extract of *Khaya senegalensis*.

Blood	Doses of <i>Khaya senegalensis</i>
-------	------------------------------------

Parameters	Control	16mg/kg	32mg/kg	64mg/kg
PCV	37.20 ± 0.66 <sup>a</sup>	34.40 ± 1.97 <sup>a</sup>	38.60 ± 1.91 <sup>a</sup>	36.60 ± 0.51 <sup>a</sup>
Hb	10.86 ± 0.34 <sup>a</sup>	10.70 ± 0.47 <sup>a</sup>	10.98 ± 0.50 <sup>a</sup>	10.34 ± 0.31 <sup>a</sup>
RBC	6.260 ± 0.17 <sup>a</sup>	5.380 ± 0.47 <sup>a</sup>	6.520 ± 0.32 <sup>a</sup>	5.980 ± 0.30 <sup>a</sup>
MCV	62.00 ± 4.65 <sup>a</sup>	58.40 ± 1.21 <sup>a</sup>	59.00 ± 1.79 <sup>a</sup>	58.20 ± 1.43 <sup>a</sup>
MCH	16.10 ± 0.61 <sup>a</sup>	15.72 ± 0.21 <sup>a</sup>	16.28 ± 0.28 <sup>a</sup>	16.56 ± 0.56 <sup>a</sup>
MCHC	27.76 ± 0.16 <sup>a</sup>	26.92 ± 0.86 <sup>a</sup>	28.56 ± 0.43 <sup>a</sup>	28.06 ± 0.30 <sup>a</sup>
TWBC	3.92 ± 0.27 <sup>a</sup>	4.360 ± 0.17 <sup>a</sup>	4.080 ± 0.16 <sup>a</sup>	3.740 ± 0.28 <sup>a</sup>
NEUTRO	20.40 ± 1.54 <sup>a</sup>	23.60 ± 2.64 <sup>a</sup>	23.60 ± 3.71 <sup>a</sup>	20.00 ± 2.983 <sup>a</sup>
LYMPHO	65.00 ± 1.79 <sup>a</sup>	75.40 ± 2.56 <sup>b</sup>	58.20 ± 2.13 <sup>a</sup>	59.60 ± 1.03 <sup>a</sup>
BASOPHIL	15.20 ± 1.16 <sup>a</sup>	15.20 ± 1.50 <sup>a</sup>	18.20 ± 1.83 <sup>a</sup>	15.60 ± 1.50 <sup>a</sup>
PLATELET	406.6 ± 25.89 <sup>a</sup>	567.0 ± 72.28 <sup>b</sup>	464.4 ± 16.87 <sup>a</sup>	405.8 ± 27.92 <sup>a</sup>

Values in the same row with different superscripts are significantly different ( $p < 0.05$ ). **WBC**- White blood count, **MCV**- Mean corpuscular volume, **RBC**- Red blood cell count, **MCH** - Mean corpuscular haemoglobin, Hb Conc. - Haemoglobin concentration, **MCHC** - Mean corpuscular haemoglobin concentration, **PCV** - Pack cell volume, **PLT** - Platelet count.

### 3.5 Biochemical Parameters

The effect of sub chronic exposure of rats to graded doses (16 mg/kg, 32 mg/kg and 64 mg/kg) of *Khaya senegalensis* on the hepatic enzymes is shown in Table 5. There was no significant difference ( $p > 0.05$ ) in the level of the albumen and total protein of rats exposed to the graded doses of *Khaya senegalensis* when compared to the control. However, the serum hepatic enzymes (ALT, ALP and AST) were significantly elevated in the rat groups administered the medium (32 mg/kg) and high (64 mg/kg) doses of the extract of *Khaya senegalensis* when compared to the control (Table 5).

**Table 5.** Changes in the biochemical parameters of experimental animals sub-chronically exposed to different doses of ethanolic extract of *Khaya senegalensis*.

Biochemical Parameters	Doses of <i>Khaya senegalensis</i>			
	Control	16 mg/kg	32 mg/kg	64 mg/kg
AST (IU/L)	15.40 ± 0.40 <sup>a</sup>	15.20 ± 0.86 <sup>a</sup>	43.40 ± 1.21 <sup>b</sup>	45.20 ± 0.86 <sup>b</sup>

<b>ALP (IU/L)</b>	45.20 ± 1.65 <sup>a</sup>	49.60 ± 2.02 <sup>b</sup>	68.80 ± 2.71 <sup>c</sup>	69.20 ± 2.42 <sup>c</sup>
<b>TP (g/dL)</b>	6.58 ± 0.04 <sup>a</sup>	6.860 ± 0.12 <sup>a</sup>	6.80 ± 0.10 <sup>a</sup>	6.68 ± 0.10 <sup>a</sup>
<b>ALB (g/dL)</b>	3.48 ± 0.04 <sup>a</sup>	3.580 ± 0.03 <sup>a</sup>	3.62 ± 0.07 <sup>a</sup>	3.72 ± 0.11 <sup>a</sup>
<b>ALT (IU/L)</b>	11.60 ± 0.50 <sup>a</sup>	12.20 ± 0.86 <sup>a</sup>	41.00 ± 1.18 <sup>b</sup>	41.00 ± 0.63 <sup>b</sup>

Values in the same row with similar superscripts are not significantly different ( $p > 0.05$ ). **AST**- Aspartate Aminotransferase, **ALP** - Alkaline Phosphatase, **TP** – Total protein, **ALB** – Albumen, **ALT**- Alanine Aminotransferase.

### 3.6 Histopathology of the Liver and Kidneys of Rats Exposed to Graded Doses of Ethanolic Extract of *Khaya senegalensis*

#### 3.6.1 Liver

The results of the impact of sub-chronic exposure of grades of ethanolic extract of *Khaya senegalensis* on the liver of rats are presented in Plate 1A-D. The hepatic parenchyma of rats in the control groups showed no visible lesion and is characterized by nearly roundish nuclei within cytoplasmic hepatocytes with regular outline and intact central vein (Plate 1A). Similarly, the parenchyma of the liver of rat exposed to sub-chronic low dose (16 mg/kg) of *Khaya senegalensis* extract appeared to be devoid of histopathological lesions. However, the liver of rats that were chronically exposed to median (32 mg/kg) and high (64 mg/kg) doses of aqueous root extract of *Khaya senegalensis* showed mild to severe degrees of hepatic histoarchitectural alterations (portal congestion, cytoplasmic vacuolations, nuclear degeneration and necrotic cells). The liver of rats that was exposed to the highest dose of *Khaya senegalensis* (64 mg/kg) displayed markedly severe hepatic damage (Plate 1B-D).

#### 3.6.2 Kidneys

The renal histological results of rats sub-chronically exposed to graded doses of ethanolic extract of *Khaya senegalensis* are presented in Plate 2A-D. The renal histological appearance was devoid of lesion as typified by intact glomerulus within the Bowman's capsule and distinct normal renal tubule (Plate 2A). With the exception of normal histology observed in kidneys of rat exposed to 16 mg/kg of *Khaya senegalensis* (Plate 2B), the kidneys' parenchyma in other exposed groups (32 mg/kg and 64 mg/kg) displayed mild to moderate range of renal histo-architectural alterations including cortical congestion, tubular cell degeneration and tubular cell depletion (Plate 2C and 2D).



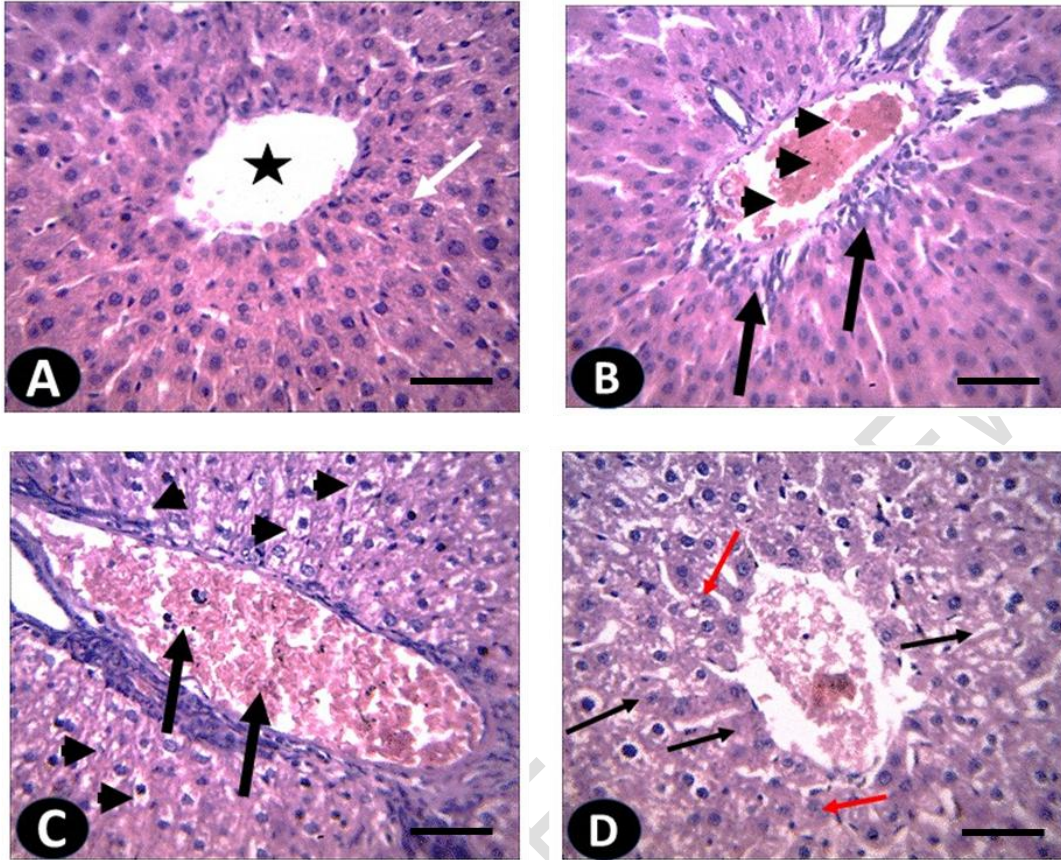

**Plate 1:** Light micrographs of the liver of rats sub-chronically exposed to graded doses of *Khaya senegalensis*. **A. Control:** The liver present normal hepatic histoarchitecture characterized by nearly roundish nuclei within cytoplasmic hepatocytes with regular outline (white arrow) and intact central vein (star) **B. 16 mg/kg:** with the exception of mild portal congestion (arrowheads) and peri-portal cellular infiltration (black arrow), hepatic histoarchitecture were similar to the control rats. **C. 32 mg/kg:** Mild to Moderate portal congestion (black arrows), marked hepatocyte cytoplasmic vacuolations (arrow heads) coupled with diffuse nuclear degeneration (red arrow) **D. 64 mg/kg:** severe diffuse vacuolar degeneration (black arrow) and necrosis of hepatocytes (red arrow). Stain: Haematoxylin and Eosin; magnification: x400; scale bar = 50  $\mu$ m.



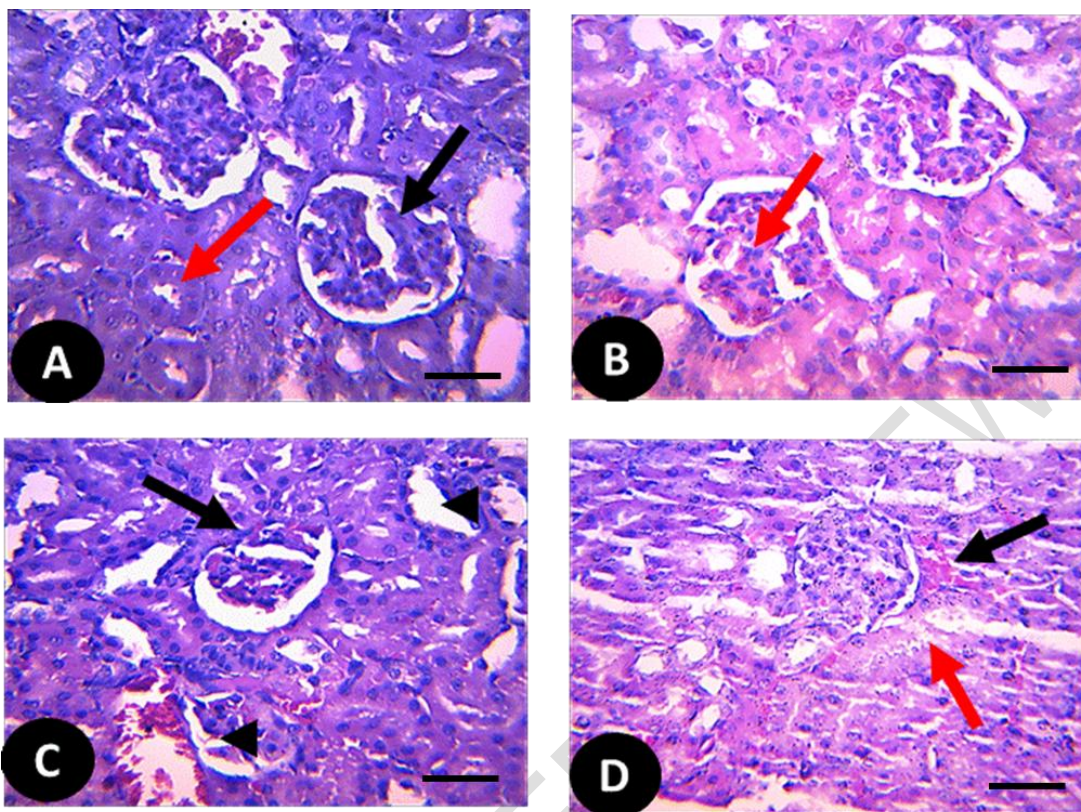

**Plate 2.** Light micrographs of the kidneys of rats sub-chronically exposed to graded doses of *Khaya senegalensis*. **A. Control:** Renal parenchyma bears normal histoarchitecture typified by intact glomerulus within the Bowman's capsule (black arrow) and distinct normal renal tubule (red arrow). **B. 16 mg/kg:** Renal parenchyma bear normal histological appearance of intact glomerulus (red arrow) and renal tubules. **C. 32 mg/kg:** moderate congestion of the renal cortex (black arrow) with intermittent foci of renal tubular depletion (arrowhead). **D. 64 mg/kg:** mild to moderate renal cortical congestion (black arrow), with moderate diffuse tubular degeneration (red arrow). Stain: Haematoxylin and Eosin; magnification: x400; scale bar = 50  $\mu$ m.

#### 4. DISCUSSION

The phytochemical screening of aqueous crude extracts from roots samples of *Khaya senegalensis* used in this study revealed that the crude extracts contained tannins, saponins, flavonoids, sterols, alkaloids and terpenoids which represent essential metabolites of the plant. This is similar to the findings of Kankia and Zainab (2015) who discovered these phytonutrients as the major bioactive compounds found in different crude root extracts of *Khaya senegalensis*. These compounds are found to have numerous therapeutic purposes (Adebayo *et al.*, 2003; Abdelgaleil *et al.*, 2004), for example flavonoid groups exhibited high antioxidant, anti-inflammatory, antimicrobial, anti-angionic, anticancer and anti-allergic activities. Saponins and tannins are also involved in plant defense system. However, the knowledge of exact phytochemicals present in the plant extract is so essential in solving the problem relating to dosage, toxicities and antagonism (Kankia and Zainab, 2015). These bioactive compounds in plants are also important for the manufacture of therapeutic drugs and several report are available on their efficacy against varieties of health conditions, Nevertheless, some of them which are classified as major part of the secondary metabolites

have been found to be toxic to the body cells (Jamloki *et al.*, 2022), especially when ingested in excess amount, example of such metabolites that exhibit specific kinds of toxicity are pyrrolizidine-alkaloid found in Comfrey and Dryopteris, the thiocyanates present in brassica vegetables and lectins of many pulses including soya and red kidney beans (Nasri and Shirzad, 2013). The right dosage of the plant's bioactive compounds acts as medicine and differentiates it from the poison, low doses often found to be beneficial while overdose can induce toxicity (Botha and Penrith, 2008) therefore, quantity is often an important consideration in herbal therapy (Haq, 2004).

In the present study, the LD<sub>50</sub> of aqueous root extract of *Khaya senegalensis* in mice gavaged at doses ranging from 10 to 1280 mg/kg was found to be 320 mg/kg body weight. The dose falls within the range categorized as moderately toxic dose by Hodge and Sturner. (2005). This finding is in agreement with the toxic concentration earlier reported for the root extract of *Vitellaria paradoxa* (Folarin *et al.*, 2020), Although, Mainasara *et al.* (2016) observed nontoxic effect of stem bark extract of the same plant after oral administration in male Wistar rats. Onu *et al.* (2013) and Hermine *et al.* (2018) also reported zero toxicity following short-term oral administration of stem bark and leaf extracts of *Khaya senegalensis* in rats. These discrepancies may be due to the effects of some toxic metabolites that may occur in different plant parts or variations in photochemical constituents from different plant sources.

Blood parameters provides an insight into pathological status of the blood and organs partaking in blood production in animals exposed to toxicants and other agents (Waugh *et al.*, 2001; Olafadehan *et al.*, 2012; Bamishaye *et al.*, 2011). Indeed, blood parameters in toxicity evaluation in laboratory animals give an extrapolative idea of toxicity in human population. On this premise, the observed non-significant difference in almost all the haematological parameters in this study implied that sub-chronic exposure of rats to *Khaya senegalensis* appeared not to elicit alteration in their haematological profile. This finding on haematological profile is similar to reports of Adebayo *et al.* (2010) on *Chrysophyllum albidum*, Ilodigwe *et al.* (2010) on *Spathodeacampanulata* and Folarin *et al.* (2020) on *Vitellaria paradoxa*. This haemato-protectant potential could be linked to the presence of antioxidants in the root of *Khaya senegalensis* (Atawodiet *et al.*, 2014); though, this was not covered in the present scope of this study.

In contrast to the finding above, there was a significant increase in the lymphocyte count and the marked rise in the platelet counts in rats administered 32mg/kg group of the plant extract. These elevated white blood cell differentials were suggestive of the plant inherent immune enhancing potential which could offer a degree of protection against infections. This finding lends its credence in its local usage for treating various infections as earlier observed by Lompo *et al.* (1998), Onu *et al.* (2013) and Abdelgaleil *et al.* (2004).

The elevated hepatic enzymes (ALT, ALP and AST) are reputed serum biochemical markers of liver damage. Generally, increase in serum hepatic enzyme level usually indicate the degree of damage to hepatocellular membrane and subsequent enzyme leakage (Wolf and Strecker, 1992). Similarly, alteration in serum proteins is an important biochemical pointer to the morphophysiological integrity of the hepatic parenchyma (Tchunte *et al.*, 2018). Therefore, the elevated serum hepatic enzymes occasioned by sub-chronic exposure to higher doses (32 and 64 mg/kg) of *Khaya senegalensis* seemed to establish the deleterious potential of this plant in precipitating hepatic damage especially with advancing dosage of the extract. Interestingly, the serum biochemical profile of rats administered low dose (16mg) of *Khaya senegalensis* appeared to be similar to that of the control. Thus, the serum biochemical profile of the aforementioned group suggested that it is safe when sub-chronically administered. These findings substantiate the similar reports of deranged serum biochemical parameters in prolonged extract administration by Ashafa *et al.* (2012) on *Azadirachta indica* and Folarin *et al.* (2020) on *Vitellaria paradoxa*.

The determination of changes in the serum total protein and albumin levels is important in assessing a wide range of diseases and health disorders and also directly reflects the blood

protein synthesis capacity of the liver (Friedmann *et al.*, 1996; Kaneko, 1997; Eckersall, 2008). Therefore, the observation of non-significant difference across all the serum total protein and albumin levels of rats exposed to graded doses of *Khaya senegalensis* extracts portrayed a functionally intact hepatic parenchyma. Although, this is understandable for the low dose but the stable level recorded for the median and high doses could not be explained as virtually all other parameters assessed pointed towards physiological derangements. This finding is similar to the report of Tchunteet *et al.* (2018) on Wistar rats exposed to aqueous extract of *Clerodendrum umbellatum*.

The mild to severe hepatic (portal congestion, cytoplasmic vacuolations and nuclear degeneration) and renal (cortical congestion, tubular cell degeneration and tubular cell depletion) histo-architectural distortions observed in rats exposed to 32 and 64 mg/kg doses of *Khaya senegalensis* seemed to further substantiate the biochemical results from this study. On the contrary, the lack of renal and hepatic lesions in the low dose group appeared to indicate the safeness of *Khaya senegalensis* at this dose during prolonged exposure. The hepatic and renal damages seen in this study corroborate the histological findings of Adeyemi *et al.* (2008) on acute and sub-chronic administrations of *Byrsocarpus coccineus*.

## 5. CONCLUSION

Considering the serum biochemical, haematological and histological data from this study, it is obvious that *Khaya senegalensis* is safe only at 16 mg/kg dose. Therefore, caution should be taken in its usage for therapeutic purposes especially when prolonged administration is desired.

## REFERENCES

1. Abdalgaleil SA, Iwagawa T, Doe M, Nakatani M. Antifungal limonoids from the fruits of *Khaya senegalensis*. *Fitoterapia*, 2004;75(6):566-572.
2. Adebayo AH, Abolaji AO, Opata TK, Adegbenro IK. Effects of ethanolic leaf extract of *Chrysophyllum albidum* G. on biochemical and haematological parameters of albino Wistar rats. *African Journal of Biotechnology*, 2010;9(14):2145-2150.
3. Adebayo JO, Yakubu MT, Egwim EC, Owoyele VB, Enaibe BU. Effect of ethanolic extract of *Khaya senegalensis* on some biochemical parameters of rat kidney. *Journal of Ethnopharmacology*, 2003;88(1):69-72.
4. Ademola IO, Fagbemi BO, Idowu SO. Evaluation of the anthelmintic activity of *Khaya senegalensis* extract against gastrointestinal nematodes of sheep: in vitro and in vivo studies. *Veterinary Parasitology*, 2004;122(2):151-164.
5. Adeyemi OO, Akindede AJ, Nwumeh KI. Acute and subchronic toxicological assessment of *Byrsocarpus coccineus* Schum. and Thonn (Connaraceae) leaf aqueous extract. *Planta Medica*, 2008;74:1-11.
6. Aliyu FM, Kachallah M, Bulus Y, Goje FA, Amshi S, Bababe AB. Evaluation of combined effect of *Azadirachta indica* and *Khaya senegalensis* oils on common fastidious microorganisms. *The Pharma Innovation Journal*, 2018;7(2):183-186.
7. Allah MOW, Alrasheid AA, Elamin AS. Phytochemical screening, chemical composition and antioxidant activity of leaves and bark extracts from *Khaya senegalensis*. *Advances in Biochemistry*, 2018;6(4):32-38.
8. Ashafa AOT, Orekoya LO, Yakubu MT. Toxicity profile of ethanolic extract of *Azadirachta indica* stem bark in male Wistar rats. *Asian Pacific journal of tropical biomedicine*, 2012;2(10):811-817.
9. Atawodi SE, Olowoniye OD, Adejo GO, Liman ML, Dubey NK. Review of the antioxidant potential of African medicinal and food plants. *Plants as a Source of Natural Antioxidants*, 2014;34.

10. Bamishaiye EI, Olayemi FE, Awagu EF, Bamshaiye OM. Proximate and phytochemical composition of *Moringa oleifera* leaves at three stages of maturation. *Advance Journal of Food Science and Technology*, 2011;3(4):233-237.
11. Eckersall PD. Proteins, proteomics, and the dysproteinemias. *Clinical Biochemistry of Domestic Animals*, 2008;6:114-155.
12. Egwim EC, Badru AA, Ajiboye KO. Testing pawpaw (*Carica papaya*) leaves and African Mahogany (*Khaya senegalensis*) bark for antimalaria activities. *NISEB Journal*, 2002;2:37-39.
13. Fall AB, Vanhaelen-Fastré R, Vanhaelen M. *et al.* In vitro antisickling activity of a rearranged limonoid isolated from *Khaya senegalensis*. *Planta Medica*, 1999;65(03):209-212.
14. Friedman LS, Martin P, Munoz SJ. Liver function tests and the objective evaluation of the patient with liver disease. In: Zakin D, Boyer TD, Eds., *Hepatology: A Textbook of Liver Disease*, 3rd Edition, WB Saunders, Philadelphia. 1996
15. Haq I. Safety of medicinal plants. *Pak J Med Res*, 2004;43(4):203-210.
16. Ononamadu, C. J., Alhassan, A. J., Imam, A. A., Ibrahim, A., Ihegboro, G. O., Owolarafe, A. T., & Sule, M. S. (2019). In vitro and in vivo anti-diabetic and antioxidant activities of methanolic leaf extracts of *Ocimumcanum*. *Caspian Journal of Internal Medicine*, 2019;10(2), 162–175. <https://doi.org/10.22088/cjim.10.2.162>.
17. Ildigwe EE, Akah PA, Nworu CS, 2010. Evaluation of the acute and subchronic toxicities of ethanol leaf extract of *Spathodeacampanulata* P. Beauv. *Int J Appl Res Nat Prod*, 2010;3(2):17-21.
18. Iwu MM. *African medicinal plants* (109-110). CRC Press, Maryland. 1993
19. Jadeja RN, Thounaojam MC, Ansarullah SV. *et al.* Toxicological evaluation and hepatoprotective potential of *Clerodendronglandulosum*. Coleb leaf extract. *Human & experimental toxicology*, 2011;30(1):63-70.
20. Kaneko JJ. Serum proteins and the dysproteinemias. In *Clinical biochemistry of domestic animals* (117-138). Academic press. 1997.
21. Kankia HI, Zainab SA. Phytochemical analysis and antimicrobial activity of methanolic and ethanolic leaves, barks and roots crude extracts of *Khaya Senegalensis*. *International Journal of Scientific and Research Publication*, 2015;5(1):1-6.
22. Khandelwal KR. *Practical pharmacognosy: Techniques and experiments*, 13th ed. Nirali Prakashan, Pune, 2005
23. Kolawole SO, Kolawole OT, Akanji MA, Effects of aqueous extract of *Khaya senegalensis* stem bark on biochemical and hematological parameters in rats. *Journal of Pharmacology and Toxicology*, 2011;6(6):602-607.
24. Krishnaiah D, Devi T, Bono A, Sarbatly R. Studies on phytochemical constituents of six Malaysian medicinal plant, *Res*. 2009;3(2):67-72.
25. Kubmarawa D, Khan ME, Punah AM, Hassan M. Phytochemical screening and antimicrobial efficacy of extracts from *Khaya senegalensis* against human pathogenic bacteria. *African Journal of Biotechnology*, 2008;7(24):4563-4566,
26. Lawal A, Adekunle VAJ, Onokpise OU. Biosystematics, morphological variability and status of the Genus *Khaya* in South West Nigeria. *Applied Tropical Agriculture*, 2016;21:159-166.
27. Lompo M, Guissou I, Dubois J, Dehaye JP, Ouédraogo A, Traore A, Some N, 2007. Mechanism of the anti-inflammatory activity of *Khaya senegalensis* A. *Juss.* (Meliaceae). *International Journal of Pharmacology*, 3(2):137-142.
28. Lompo M, Nikiéma JB, Guissou IP, Moës AJ, Fontaine J. 1998. The topical antiinflammatory effect of chloroform extract from *Khaya senegalensis* stem barks. *Phytotherapy Research: An International Journal Devoted to Pharmacological and Toxicological Evaluation of Natural Product Derivatives*, 1998;12(6):448-450.

29. Mainasara AS, Oduola T, Musa U, Mshelia AS, Muhammed AO, Ajayi AS. Effect of *Vitellaria paradoxa* stem bark ingestion on kidney functions in Wistar rats. *British Journal of Pharmaceutical Research*. 2016;11(2):1-8.
30. Mohammed A, Ibrahim MA, Islam MS. African medicinal plants with antidiabetic potentials: A review. *Planta Medica*, 2014;80(05):354-377.
31. Mounkoro PP, Togola A, de Jong J, Diallo D, Paulsen BS, van't Klooster C. Ethnobotanical survey of plants used by traditional health practitioners for treatment of schizophrenia Spectrum disorders in *Bandiagara, mali*, West Africa. *Journal of Herbal Medicine* 2020;24:100402.
32. Nasri H, Shirzad H. Toxicity and safety of medicinal plants. *J HerbMedPharmacol*, 2013;2(2):21-22.
33. Newman DJ, Cragg GM. Natural products as sources of new drugs from 1981 to 2014. *Journal of Natural Products*, 2016;79(3):629-661.
34. Okere AU, Adegeye A. In vitro propagation of an endangered medicinal timber species *Khaya grandifoliola* C. Dc. *African Journal of Biotechnology*, 2011;10(17):3335-3339.
35. Olafadehan OA, Olafadehan OO, Obun CO, et al. Influence of processing cassava peels on the hydrogen cyanide concentration, nutritive value and performance of growing rabbits. *Tropical Animal Health and Production*, 2012;44(2):285–291. <https://doi.org/10.1007/s11250-011-0016-x>
36. Onu A, Saidu Y, Ladan MJ, Bilbis LS, Aliero AA, Sahabi SM. Effect of aqueous stem bark extract of *Khaya senegalensis* on some biochemical, haematological, and histopathological parameters of rats. *Journal of Toxicology*, 2013;803835. <https://doi.org/10.1155/2013/803835>
37. Orwa C, Mutua A, Kindt R, Jamnadass R, Simons A. 2009. *Agroforestry Database: a tree reference and selection guide version 4.0* Disponible en: Accessed 14 October 2023. Available: <https://www.worldagroforestry.org/publication/agroforestry-database-tree-reference-and-selection-guide-version-40>
38. Folarin RO, Omirinde JO, Azeez IA, Naanman JP. Morphophysiological changes in the liver of Wistar rats exposed to acute and chronic concentrations of *Vitellaria paradoxa*. *Pan African Journal of Life Sciences*, 2020;4(2):43-50.
39. Rashed K, Ching-Wen C, Lung-Yuan W, Pen-Huang P. Hepatoprotective effect from *Cedrela odorata* and phytochemical profile. *Journal of Pharmaceutical and Cosmetic Sciences*, 2013;1(3):45-52.
40. Sahu M, Singh V, Yadav S, Harris KK. Plant extracts with antisickling propensities: a feasible succour towards sickle cell disease management—a mini review. *Journal of Phytology*, 2012;4(3):24-29.
41. Takin MC, Attindehou S, Sezan A, Attakpa SE, Baba-Moussa L, 2013. Bioactivity, therapeutic utility and toxicological risks of *Khaya senegalensis*. Bioactivity, therapeutic utility and toxicological risks of *Khaya senegalensis*. *Indian Journal of Pharmaceutical and Biological Research*, 2013;1(04):122-129. <https://doi.org/10.30750/ijpbr.1.4.23>
42. Tauheed AM, Mamman M, Ahmed A. et al. 2021. Acute, sub-acute, sub-chronic and chronic toxicity studies of four important Nigerian ethnomedicinal plants in rats. *Clinical Phytoscience*, 2021;7(1):1-12.
43. Tauheed AM, Mamman M, Ahmed A, Suleiman MM, Balogun EO. In vitro and in vivo antitrypanosomal efficacy of combination therapy of *Anogeissus leiocarpus*, *Khaya senegalensis* and potash. *Journal of Ethnopharmacology*, 2020;258:112805.
44. Tchuente, T. Acute and sub-chronic oral toxicity studies of the leaves aqueous extract of *Clerodendrum umbellatum* Poir. on mice. *American Journal of Physiology*, 2018;7(2):75-85.

45. Tiwari U, Rastogi B, Singh P, Saraf DK, Vyas SP 2004. Immunomodulatory effects of aqueous extract of *Tridax procumbens* in experimental animals. *Journal of Ethnopharmacology*, 2004;92(1):113-119.
46. Von Maydell HJ. Trees and shrubs of Sahel-their characteristics and uses. GTZ. 6. MBH. Eschborn. 1986.
47. Waugh WH, Daeschner 3<sup>rd</sup> CW, Files BA, McConnell ME, Strandjord SE. Oral citrulline as arginine precursor may be beneficial in sickle cell disease: early phase two results. *Journal of the National Medical Association*, 2001;93(10):363.
48. Wolff T, Strecker M. Endogenous and exogenous factors modifying the activity of human liver cytochrome P-450 enzymes. *Experimental and Toxicologic Pathology*, 1992;44(5):263-271.
49. Yakubu MT, Bilbis LS, Lawal M, Akanji MA. 2003. Evaluation of selected parameters of rat liver and kidney function following repeated administration of yohimbine. *Biochem*, 2003;15:50-56.
50. Zhishen J, Mengcheng T, Jianming W. 1999. The determination of flavonoid contents in mulberry and their scavenging effects on superoxide radicals. *Food Chem*. 1999;64:555–559. [https://doi.org/10.1016/S0308-8146\(98\)00102-2](https://doi.org/10.1016/S0308-8146(98)00102-2).

UNDER PEER REVIEW