

Case report

Prolapsed Lumbar Intervertebral Disease (PLID) Through Acupuncture Treatment in Bangladesh- A Case Study

Abstract

Two of the most frequent health conditions are low back pain and sciatica. The number of hours worked and the amount of money lost by both workers and the country as a whole are both dramatically decreased. It's vital to undertake a comprehensive physical evaluation on these people before initiating any therapy. It is likely that symptoms can increase as a consequence of obtaining inadequate medicinal or surgical care. To observe acupuncture's influence on PLID therapy. This inquiry took place at Suo-Xi Hospital at Shantinagar, Dhaka, Bangladesh. A 40-year-old male patient has been complaining of lower back discomfort for the last two months. The diagnosis was confirmed with a cervical spine MRI. Follow-up research showed promising outcomes. He no longer felt discomfort in his lower back, which he had been experiencing for two months. PLID patients may benefit from acupuncture, according to the findings of this study.

Keywords: PLID, Acupuncture, Acupuncture, Physiotherapy, Mobilization, Manipulation, Low Back-pain, lumbar disc.

INTRODUCTION

One of the most prevalent causes of lower back and leg pain is a prolapsed lumbar intervertebral disc (PLID). In males, the prevalence of PLID varies from 1.9 to 7.6 percent, whereas in women, it is between 2.2 and 5.0 percent. [1]. Due to nerve root compression, patients with PLID are more prone to suffer from back pain, lower back pain (including sciatica), quadra equines syndromes, and radicular discomfort. [2,3]. As a consequence, discomfort spreads down the whole lower leg. Collagen, proteoglycan, and glycosaminoglycan make up the lumbar intervertebral discs. There is less of a strain on the spine because of this. As fibrochondrocytes age, their ability to synthesize fatty acids decreases, which is a common feature of the degenerative process in the disc [4,5]. The annulus fibrosus is put under more strain as the disc dries up and finally collapses. When a disc is put under a lot of stress, it might develop rips and fissures that make it more likely for the material to herniate. Disc material may be ejected from a healthy disc if the annular fibers rupture catastrophically, resulting in high biomechanical stresses. PLID or a sliding disc happens when the outer rings of an intervertebral disc are ruptured due to condovertebral dissection, a medical disease. Medical assistance should be sought immediately if one loses control of one's bowels or bladder [6, 7, 8]. Lower back and leg pain might be caused by a ruptured or herniated lumbar disc. Leg discomfort, numbness, and tingling are all possible signs of a herniated disc. All of these things appear to make the discomfort worse. Prolapsed disc disease occurs when the intervertebral disc matrix dries up. Lumbar disc disease is a catch-all term for a variety of conditions causing back and sciatica pain, including degeneration of the lumbar disc. This image depicts a herniated disc in the lumbar region. Lumbar disc degeneration is thought to be responsible for one-third of all occurrences of back pain. If it compresses the nerve fibers nearest to the skin, this herniation may produce discomfort, muscle weakness, and a loss of tactile feeling. When a nerve is injured, it causes pain to radiate down one leg, down the calf, and into the foot (sciatica). Driving with PLID increases the likelihood of a collision for drivers of all skill levels, including novices. Women who work as domestic helpers, service providers in the private sector or seamstresses all face a high level of danger in their occupations. In the same fields as their male colleagues, these women are employed. According to medical records, employees with PLID are more likely to be hospitalized.

Comment [h1]: May be a table of gender, age and occupation of patients obtained from medical records can be added here.

Case report

A 40-year-old male arrived at our clinic complaining of low back discomfort that he had been enduring for the previous two months and that had become unbearable for him. In this experiment, which was carried out in the laboratory, the MRI of the cervical spine was employed as a tool. An MRI scan demonstrates modest degenerative osteoarthritic alterations in the L4-L5 vertebrae, which are associated with disc dehydration. An investigation found that the patient's symptoms were caused by a prolapsed Lumbar Intervertebral Disc in this specific case.



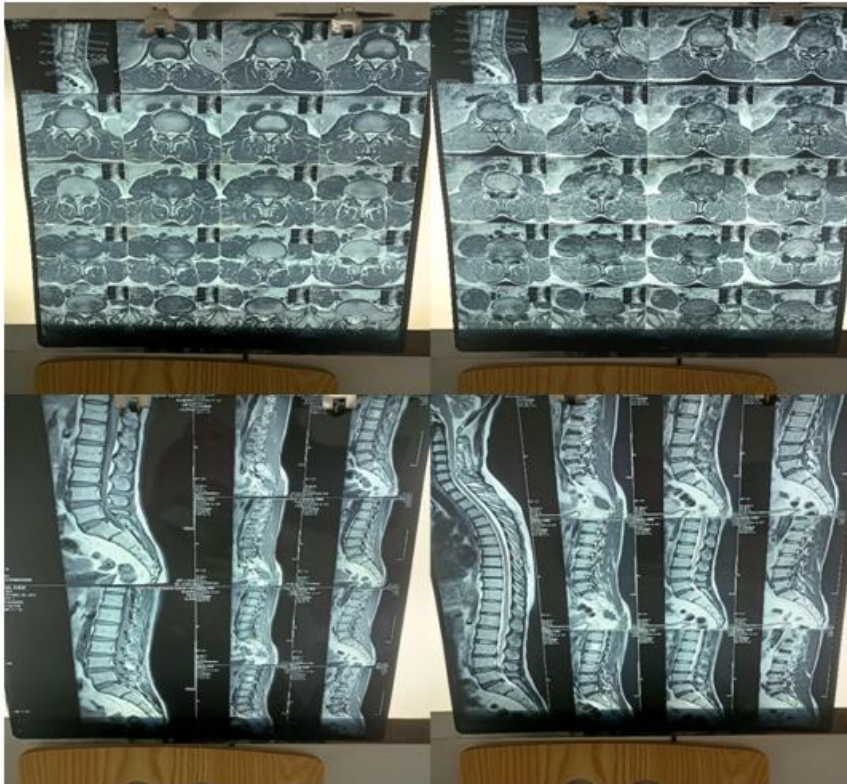

Figure A

Figure A: MRI of cervical spine revealing PLID at L4-L5 level



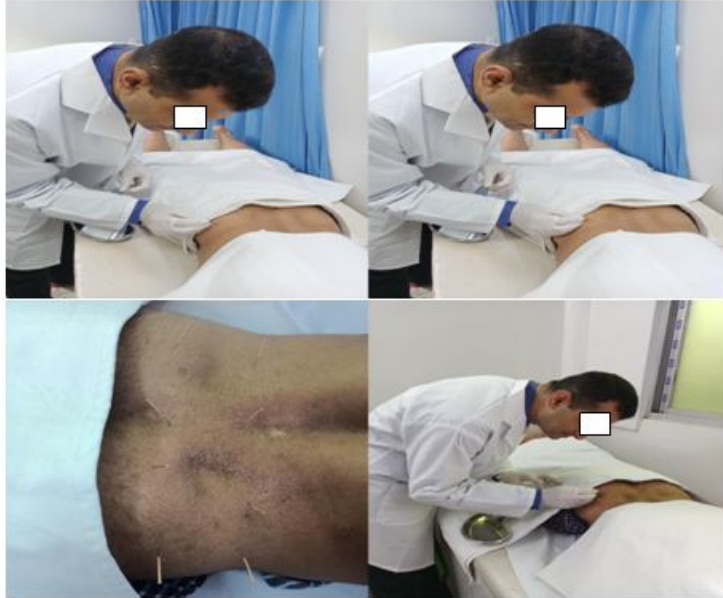

Figure B

Figure B: Giving Acupuncture at the Lumber Region

Lumbar mobilization and manipulation, as well as acupuncture in the lumber region, are all treatments that practitioners use to get patients started on their treatment plan. When working with the patient, we use lumber mobilization and manipulation techniques to help him move more freely and comfortably in his environment. The outcomes of the follow-up study were overwhelmingly positive and optimistic, and the overall conclusion was equally positive and hopeful. After receiving his first acupuncture treatment in the lumber area, the patient saw a considerable improvement in his health state. After experiencing lower back discomfort for a lengthy period of time, the patient's lower back pain reduced, bringing about an unanticipated sense of relief for him.

DISCUSSION

Lower back discomfort caused by a prolapsed intervertebral disc is the most frequent cause of orthopedic sickness, making it the most common kind of orthopedic illness (lower back pain). The fenestration of the vertebral lamina is a common surgical procedure used to treat lumbar intervertebral disc prolapse, which is a condition that affects the lower back [9]. Anti-inflammatory, detumescent, blood-flow-enhancing, and collateral-dredging capabilities of this medicine are associated with no unfavorable side effects in clinical trials [10]. A thorough grasp of the notions of channels and collaterals is required in order to practice acupuncture and moxibustion. These concepts are explored in further detail below. According to current research, the neurological and muscular systems work together to form channels and collaterals that are then utilized by other organs and systems to communicate and function. We received a visit from a 40-year-old patient who had been experiencing symptoms of low back pain for approximately one and a half years when he arrived at our clinic. Becoming used to such agony was awful. We carried out a huge

Comment [h2]: Lets make it condition instead of sickness

number of experiments on our own time and with our own resources. A disc dehydration problem is detected at the L4-L5 level of the lumbar spine while using an MRI of the cervical spine to investigate the lumbar spine at the L4-L5 level using an MRI of the cervical spine. Aside from that, modest degenerative osteoarthritic alterations of the L4-L5 vertebral bodies were seen on the MRI scan. **In this case, the individual in issue is PLID, as shown by this symbol.** In order to treat the patient's condition, acupuncture and physiotherapy were both employed in concert with one another. After everything was said and done, everything was perfect. The soreness in the patient's lower back has greatly diminished after the first acupuncture session. However, in the end, the therapy was effective.

Comment [h3]: Please you need to show comparison of your work with similar cases reported by others or medical evidence that shows an agreement or disagreement with your study.

CONCLUSION

The results of the follow-up investigation were astounding. Acupuncture treatments for the patient's low back began to relieve the patient's discomfort after the third session. The patient's lower back discomfort has completely disappeared. Acupuncture has been shown to be beneficial to people suffering from Prolapsed Lumbar Intervertebral Disease (PLID).

Comment [h4]: Please you can include a report of acupuncture treatment on patients with PLID in the discussion then show how the same procedure was used for this study to give the expected outcome.

REFERENCES

1. Tang, S., Qian, X., Zhang, Y., & Liu, Y. (2016). Treating low back pain resulted from lumbar degenerative instability using Chinese Tuina combined with core stability exercises: A randomized controlled trial. *Complementary Therapies in Medicine*, 25, 45–50. <https://doi.org/10.1016/j.ctim.2016.01.001>
2. Wu JP, Qiu FZ, Huang JS. Surgery. Beijing: Public health publishing house 2000; 2216-2221.
3. Zhang, Y., Tang, S., Chen, G., & Liu, Y. (2015). Chinese massage combined with core stability exercises for nonspecific low back pain: a randomized controlled trial. *Complementary Therapies in Medicine*, 23(1), 1–6. <https://doi.org/10.1016/j.ctim.2014.12.005>
4. <https://doi.org/10.4184/asj.2014.8.5.646>
5. Shin, B.-J. (2014). Risk factors for recurrent lumbar disc herniations. *Asian Spine Journal*, 8(2), 211–215. <https://doi.org/10.4184/asj.2014.8.2.211>
6. Glazov, G., Yelland, M., & Emery, J. (2016). Low-level laser therapy for chronic non-specific low back pain: a meta-analysis of randomised controlled trials. *Acupuncture in Medicine: Journal of the British Medical Acupuncture Society*, 34(5), 328–341. <https://doi.org/10.1136/acupmed-2015-011036>
7. Su G, Zhou Z, Luo J. The clinical observation of treating lumbar disc herniation resulted from stagnancy of both blood and qi using acupuncture. *CJTTCM* 2011;23:320–2.
8. al., D. Z. P. (2009). Clinical observation on 32 cases of lumbar intervertebral disc herniation treated by electro-acupuncture on HuatuoJiaji points. *Journal of Traditional Chinese Medicine*. https://en.cnki.com.cn/Article_en/CJFDTotal-ZZYZ200907016.htm
9. Qi, Z., & Xiao-gang, Y. (2005). Clinical observations on the treatment of lumbar intervertebral disc protrusion by acupuncture and Tuina. *Journal of Acupuncture and Tuina Science*, 3(6), 39–41. <https://doi.org/10.1007/bf02851668>
10. Kim, K. H., Kim, Y. R., Baik, S. K., Noh, S. H., Kim, D. H., Lee, S. W., & Yang, G. Y. (2016). Acupuncture for patients with lumbar spinal stenosis: a randomised pilot trial. *Acupuncture in Medicine: Journal of the British Medical Acupuncture Society*, 34(4), 267–274. <https://doi.org/10.1136/acupmed-2015-010962>

UNDER PEER REVIEW