

1  
2  
3  
4  
5  
6  
7

# Small Bowel Lipoma with Acute Small Bowel Obstruction: A Case Report & Literature Review

---

8  
9  
10

## ABSTRACT

Small bowel obstruction is a common acute presentation in any general surgical unit, however an obstruction secondary to a intussusception from a complication of Small Bowel Lipoma are rare. I present a case of small bowel obstruction caused by Small bowel lipoma which was successfully treated with a laparotomy and Small Bowel Resection with Primary Anastomosis

11  
12  
13  
14

## 1. INTRODUCTION

Intestinal Lipoma are rare benign non epithelial tumors, usually slow growing. Most colonic lipomas were detected incidentally during surgery or endoscopy with incidence ranges from 0.035% to 4.4%. The majority Intestinal Lipoma are small and asymptomatic. Larger lesions may be symptomatic & causes several complications such as Intussusception, Superficial Ulcerations & bleeding.

15  
16  
17  
18  
19  
20  
21  
22

## 2. CASE REPORTS

A 51 years old gentleman with no known co-morbidis came to Emergency Department with complaints of bowel obstruction symptoms for the past one week. Clinically upon examination, the abdomen was Soft but distended and bowel sound is active. Plain abdominal radiography taken at ED showed dilated small bowel (stack coin appearance) but urgent CT abdomen done reported as Abscess collection at the ileocecal junction suggestive of a ruptured appendix with small bowel obstruction. Proceeded with Laparotomy on the same day, intra-operatively noted around 200cc serous peritoneal fluid upon entering the peritoneum, multiple small lipomatosis mass noticed along the Small Bowel which causing Intussusception 45 cm from Ileocaecal valve. The Small Bowel proximal to Intussusception noted dilated and hence decided to proceed with Small Bowel Resection and primary anastomosis. Otherwise, the appendix is appeared normal intra operatively. The Histopathology of Small Bowel sent reported back as Lipomatosis & Focal Low grade epithelial dysplasia. Post operatively patient was well and discharged on Day 10 on surgery.



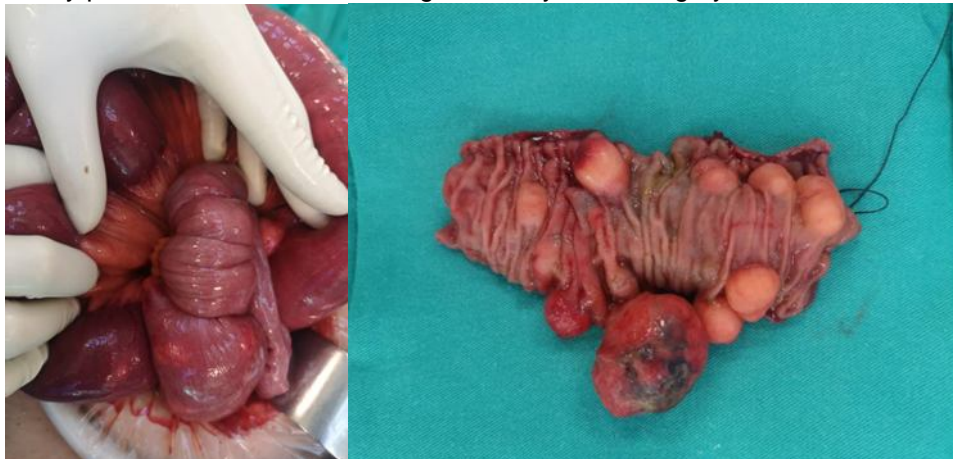

34 Figure 1 intraop finding

Figure 2 Resected part of Small Bowel

### 3. RESULTS AND DISCUSSION

35  
36  
37  
38  
39  
40  
41  
42 Small Bowel Obstruction is a common Acute Emergency in hospital setting. Small Bowel Obstruction secondary to  
43 Intussusception from an intestinal lipoma is a rare occurrence. Adult intussusceptions cases are found less than 1 in 1300  
44 abdominal operations.

45 Most Intestinal Lipoma are asymptomatic but larger intestinal lipoma more than 2 cm can cause complications such as  
46 massive haemorrhage, obstruction, perforation, intussusception, or prolapse.

47 In practise it is difficult to diagnose an Intestinal lipoma and differentiate it from malignancy. Several investigations proven  
48 to be helpful such as Barium Enema, Computed Tomography scans and Colonoscope.

49 In Barium Enema the lipoma can presented as the squeeze sign where it changes in size and shape during peristalsis.  
50 While CT can diagnose Intestinal Lipoma with relative certainty due to its uniform appearance and density and the  
51 negative Hounsfield unit (HU: -50). During Colonoscope, features include the "tenting" sign, where the mucosa tents over  
52 the lesion when grasped with forceps, the "cushion" sign, where flattening of the lesion is followed by restoration of its  
53 shape on pressure being removed, and the "naked fat" sign, where adipose tissue discharges from the mucosal defect  
54 following biopsy.

55 The management for Intestinal Lipoma is mostly surgical resection especially if its symptomatic and presenting with  
56 complications such as haemorrhage, Intestinal Obstruction or perforation.

### 4. CONCLUSION

57  
58  
59 Intestinal Lipoma is a rare occurrence cause of Small Bowel Obstruction in adult however it should not be excluded in our  
60 differential diagnosis in a patient who come in with bowel obstruction symptoms. Radiological imaging proven helpful in  
61 diagnosing and deciding the management of the patient. Otherwise, surgical intervention is the treatment of choice in  
62 acute complicated Intestinal Lipoma.

### COMPETING INTERESTS

64  
65  
66 Authors have declared that no competing interests exist

### CONSENT (WHEREEVER APPLICABLE)

67  
68 NOT APPLICABLE

### ETHICAL APPROVAL

69  
70  
71  
72  
73 IT IS NOT APPLICABLE

### REFERENCES

74  
75  
76  
77  
78  
79 1. Amit Agarwal, KJ Singh. Symptomatic intestinal lipoma: Our Experience. Medical journal Armed Forces India.  
80 October 2011;67:374-376

81 2. Geetha Nallamothe, Douglas G. Adler. Large Colonic Lipoma. Gastroenterology & Hepatology. 2011;7:490-492

- 82 3. El Tinay OY, Khan IR, Noureldin OH, Al Boukai AA. Caecallipoma causing colo-colonic intussusception. Saudi J  
83 Gastroenterol. 2003;9:145–147
- 84 4. KetanVagholkar, RahulkumarChavan, AbhishekMahadik, InderMaurya. Lipoma of the small intestine: A  
85 cause for Intussusception in Adults. Case Report in Surgery. 2015, <https://doi.org/10.1155/2015/856030>
- 86 5. Hong Zhang, Jin-Chun Cong, Chun-Sheng Chen, Lei Qiao, En-Qing Liu. Submucous colon lipoma: A case  
87 report and review of the literature. World Journal of Gastroenterology. 2005; 11(20):316-3169
- 88 6. Pradhan M Pagaro, Anjali Deshpande. Lipoma of small intestine: Case Report. Medical Journal of Dr D.Y.  
89 PatilVidyapeeth. 2015;8:525-527
- 90 7. Daniel J. Gould, C. Anne Morrison, Kathleen R. Liscum, Eric J. Silberfein. A Lipoma of the Transverse Colon  
91 Causing Intermittent Obstruction: A Rare Cause for Surgical Intervention. Gastroenterology & Hepatology The  
92 Independent Peer-Reviewed Journal. July 2011;7:487-489
- 93 8. S Sarker. Lipoma of the Descending Colon Causing Acute Large-Bowel Intussusception. The Internet Journal  
94 of Surgery. 2009 Volume 22 Number 1
- 95 9. Alshahrani A, Alotaibi N A, Alzahrani F K, et al. (December 18, 2021) Intussusception in Adults: A Rare  
96 Etiology of Small Intestinal Obstruction. Cureus 13(12): e20502. doi:10.7759/cureus.20502
- 97 10. Filipa de Sousa Costeiraa, Margarida GonçalvesbCátiaEstevesc, Ana Rebelod, Carolina Leitec. Colonic  
98 Lipoma as a Cause of Colocolic Intussusception. GE Port J Gastroenterol 2021;28:73–75 75. DOI:  
99 10.1159/000508294

100

101

102