

Case study

Vitamin D Deficiency and Sickle Bone Disease: A Case Report

Abstract: A generalised form of bone involvement, both acute and chronic, termed as Sickle bone disease (SBD), is not well studied, especially in relation to the mechanism.

Although painful crises due to vascular involvement of bone and joint are frequently reported finding in sickle cell disease, pathogenesis of bone disease involving low bone mineral density, osteopenia, osteoporosis is not completely understood. Vitamin D deficiency has been thought to contribute to Sickle bone disease (SBD). Here is a case report of a patient who had Vitamin D deficiency as a contributing cause to sickle bone disease.

A young female with Sickle cell disease (SCD) presented with joint as well as bone pains, proximal muscle weakness and antalgic gait. Investigations were suggestive of severe vitamin D deficiency, hypophosphatemia and secondary hyperparathyroidism. She had clinical, biochemical and radiological features of osteomalacia and evidence of pathological bone fractures. Patient's response to vitamin D and calcium supplementation was observed.

Key-words:

Sickle bone disease (SBD)

Sickle cell disease (SCD)

Vitamin D deficiency

Osteomalacia

Mineral bone disease

Introduction:

Sickle cell disease, a monogenetic disorder, is common worldwide. Generalized bone involvement is called Sickle bone disease, which is one of its chronic complications.. Many theories are put forward for bone resorption due to vaso-occlusive crises leading to bone ischemia, accelerated pressure over haematopoiesis leading to proliferation of osteoclastic activity and associated Vitamin D deficiency (osteomalacia).¹ “Vitamin D deficiency due to insufficient intake, inadequate sunlight exposure and malabsorption are the most widespread cause of osteomalacia”². It can also occur due to chronic liver, kidney and chronic haemolytic anemias.³⁻⁵. A systematic review reported that the prevalence of VDD in sickle cell disease (SCD) populations ranges from 56% to 96% . Patients with SCD tend to have dark skin colour, limited sunlight exposure, poor nutrition and a high prevalence of renal dysfunction, which puts them at a higher risk of Vitamin D deficiency. “Vitamin D deficiency in SCD patients leads to lower bone density and increased risk of bone fracture and is also associated with acute vaso-occlusive crisis (VOC) and use of pain medication although studies have only been small so far. Vitamin D supplementation resulted in fewer pain days in SCD patients in a small pilot trial”.⁶ .

Here is a case report of a young female having sickle bone disease and osteomalacia.

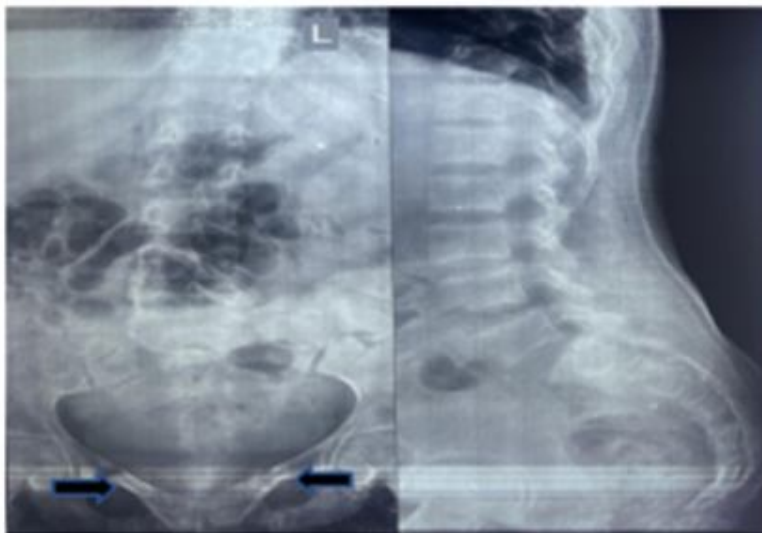

Figure 1 A : A X-ray LS spine AP and LAT

[Black arrow –Loser's zone]



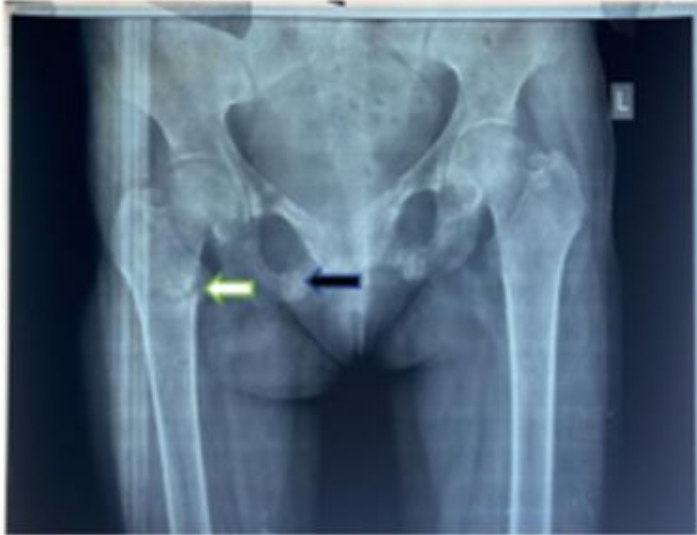

Figure 1 B: X-Ray pelvis with both hip Joint A

[white arrow –sub-trochanteric fracture]

Case presentation:

A 30-year-old female from a lower socioeconomic background, presented with complaints of multiple joint pain and bony pain for one and a half years, starting from the right hip joint, later involving knee, ankle, elbow etc. However, small joints were not involved, and no complaint of morning stiffness was there.

The patient had similar complaints multiple times over the last few years for which she took symptomatic treatment from a local physician . No further investigations were done at that

time. The patient was only able to walk with support. No significant family history present. On examination, the patient had tenderness in the right posterior superior iliac spine and right lateral aspect of thigh. Multiple bony tenderness points were present with limping gait and proximal muscle weakness. The Neurological examination was normal. Ultrasonography neck suggestive of no e/o parathyroid gland adenoma.

Osteomyelitis usually presents with pain, swelling and tenderness. Fever and raised inflammatory markers were normal in the case of our patient. No sign of abnormality in bone formation or avascular necrosis was seen on bilateral hip radiograph. Although the main cause of vitamin D deficiency overall is malabsorption syndrome, the patient's medical history and laboratory examination results were not suggestive of the same, however. Hypophosphatemia—a condition in which osteomalacia is caused by impaired phosphorus absorption and re-absorption—renal tubular acidosis. The urinary findings and Arterial blood gas analysis were not in support of renal tubular acidosis. Moreover, the medical history and laboratory examination results did not reveal any findings suggestive of Sjogren syndrome, multiple myeloma or nephrotic syndrome.

The patient was given injectable calcium for 3 days followed by Oral administration of 1500 milligrams of calcium and 60,000 IU of oral vitamin D per week were started for eight weeks. After 1 unit blood transfusion, Intramedullary(IM) nailing was done for subtrochanteric femur fracture. The patient recovered well post surgery without complications. Patient was advised to have sun exposure and nutrition- rich diet. In the 3 month follow up, the complaints of patient of pain, muscle weakness and gait disturbance had been alleviated. Moreover, biochemical investigations were done on which adjusted calcium were- 8.8, vit d levels – 30 ng/ml. alkaline phosphatase, phosphorous and parathyroid hormone had improved.

Table 1- HPLC Report

HPLC report Concentration for sickle cell disease	F	A1c	A2	S- Window
Area %	16.0*	4.1	1.5	78.4

*The patient was taking tablet hydroxyurea tablet which can cause increased HbF in this patient.

Table2 - Markers for Bone Mineral Disease

MARKERS FOR BONE MINERAL	
Sr. Calcium levels	8 mg% (9-11)
Sr. Phosphorus levels	2.6 mg% (3.5-5)
Sr. Alkaline Phosphatase levels	458 IU/L (48-147)
Vitamin D3 levels	10.4 ng/ml (30-50)
Parathyroid Hormone levels	718.7pg/ml (15-68)

Sr. Uric acid levels	7.2 mg/dl (3-5.3)
Sr. Albumin	2.6 g/dl (3.5-5.5)
Corrected calcium	9.12 (8.5-10.2)

Lower albumin levels can be due to deranged liver function in sickle cell disease.⁷

TABLE:3- Biochemical Markers to Rule out Other Causes of Bone Mineral Disease which can present in a 30 year female with sickle cell disease.

Investigations to rule out renal		Investigations to rule out inflammatory arthritis	
Serum creatinine	0.6 mg/dl	ESR	15mm/hr
24-hour urinary protein	20 mg/ 24 hrs (25-140)	CRP	1.25 mg/L
24-hour urinary	5.4 mg/ 24 hrs (25-300)	Rheumatoid factor	<10
USG KUB	B/L normal size kidney	LDH	255 u/l
Urine routine	Albumin- nil	Sr. ferritin levels	109 mg/L
Electrolyte	141/4.3/103 mmol/L	HLAB27	negative
CBC	9.5/9800/3.4		

There is radiolucency noted in the subtrachanteric region of right femur suggestive of right subtrochanteric fracture.

There are multiple small areas of osteopenic changes noted involving bony pelvis and bilateral proximal femur along with multiple psuedo fractures noted involving bilateral superior ramus of pelvis.

Discussion:

Sickle cell disease (SCD) is an inherited disorder of haemoglobin (Hb) in which a mutation in the β - haemoglobin gene occurs. It leads to complications like acute chest syndrome, proliferative retinopathy, pulmonary hypertension, renal insufficiency, cerebral vascular accident and musculoskeletal complications. The bone involvement in SCD represents as acute manifestations, such as painful vaso-occlusive crisis or osteomyelitis, to more chronic complications, such as osteonecrosis, osteoporosis and osteopenia, impaired growth and chronic infections.⁸ Poor intestinal absorption of calcium and vitamin D occur in SCD that stimulate PTH secretion that play role in renal conservation of calcium.⁹

Impaired blood flow due to microvascular occlusion by sickle erythrocyte leads to ischemia and was found to increase the apoptosis of osteoblasts and osteocytes leading to osteoporosis.¹⁰ Blood loss accelerates haematopoiesis by stimulating osteogenic progenitor cells. Osteoporosis occurs due to proliferation of hematopoietic progenitor cells (osteoclasts) leading to bone resorption.¹¹

Bone pain is generally evident in the lower spine, pelvis and lower extremities associated with fractures, and palpatory finding reveals severe tenderness. Pain can be accelerated by activity and weight bearing. Fractures can typically arise without mild trauma or no trauma, including ribs, vertebrae and long bones. Proximal muscle weakness is characteristic and muscle loss may be accompanied by hypotonia.

Clinical evaluations such as gastrointestinal system diseases, sun exposure, dietary habits, and duration of initial symptoms (insidious or acute) may help to determine the aetiology of osteomalacia. Vitamin D deficiency causes secondary hyperparathyroidism by reducing the absorption of Ca and phosphate in the intestine.

The patient was diagnosed with mineral and bone disease- secondary to hyperparathyroidism with sickle cell disease. In SCD, there is accelerated pressure over haematopoiesis which

leads to proliferation of osteoclastic activity. As a result, resorption of bone takes place. Although the patient presented with multiple joint pain which was unilateral and anaemia, which generally points towards vaso-occlusive crisis of sickle cell disease, further investigations revealed a bone mineral disease. Henceforth, one should always keep bone mineral disease as an underlying possibility in patients presenting with sickle cell crisis/disease differentiating from AVN of bones

Diagnosis of this patient was made on the basis of history and investigations (pathological, biochemical and radiological). Osteomalacia can be asymptomatic or radiologically may appear as osteopenia. It may also cause typical symptoms, such as extensive joint and bone pain, muscle weakness, and walking difficulty. Our patient had complained of multiple joint pain and limping gait with pathological fractures (No alleged history of trauma).

Vitamin D deficiency is a treatable condition. Associated Vitamin D deficiency may contribute to sickle bone disease which leads to fracture, pseudofractures and morbidity which happened in this young female patient. Vitamin D deficiency can lead to short stature in children, which can be prevented or corrected by supplementation.¹²

Conclusion

Vitamin D and calcium supplementation at a younger age may prevent or delay bone mineral disease. Further studies should be conducted regarding sufficient dose supplementation to prevent sickle bone disease in patients with sickle cell disease.

Consent -Informed consent was taken from patient.

Ethical Approval:

As per international standard or university standard written ethical approval has been collected and preserved by the author(s).

References:

- [1]Giordano P, Urbano F, Lassandro G, Faienza MF. Mechanisms of Bone Impairment in Sickle Bone Disease. *Int J Environ Res Public Health*. 2021;18(4):1832
- [2] Mittal, Rajneesh; Kalra, Pramila; Dharmalingam, Mala Vitamin D deficiency presenting like hypophosphatemic osteomalacia, *Indian Journal of Endocrinology and Metabolism*: 2012- (16– 2)-413-S415
- [3]Kaza PL, Moulton T. Severe vitamin D deficiency in a patient with sickle cell disease: a case study with literature review. *J PediatrHematol Oncol*. 2014;36(4):293-6.
- [4] Burkhardt R, Kettner G, Bohm W, et al. Changes in trabecular bone, hematopoiesis and bone marrow vessels in aplastic anemia, primary osteoporosis, and old age: a comparative histomorphometric study. *Bone* 1987;8(3):157–64.
- [5] Mahachoklertwattana P, Chuansumrit A, Sirisriro R, Choubtum L, SriphrapadangA,Rajatanavin R. Bone mineral density, biochemical and hormonal profiles in suboptimally treated children and adolescents with beta-thalassaemia disease. *Clin Endocrinol (Oxf)* 2003;58(3):273–9.
- [6]Risk factors for vitamin D deficiency in sickle cell disease, Jin Han, Cu zhang , *British journal of haematology*,2018,181(6),828-835
- [7]PLoS One. 2020; 15(8): e0237543. Published online 2020 Aug 10.
doi: 10.1371journal.pone.0237543
- PMCID: PMC7416942PMID: 32776978

Serum albumin is independently associated with higher mortality in adult sickle cell patients: Results of three independent cohorts

[8] Sarrai M, Duroseau H, D'Augustine J, Moktan S, Bellevue R. Bone mass density in adults with sickle cell disease. *Br J Haematol.* 2007 ;136(4):666-72.

[9] Mohammed S, Addae S, Suleiman S, Adzaku F, Annobil S, Kaddoumi O, Richards J. Serum calcium, parathyroid hormone, and vitamin D status in children and young adults with sickle cell disease. *Ann Clin Biochem.* 1993;30 (Pt 1):45-51.

[10] Jalal, Jalaluldin&Elshal, Mohamed & Qari, Mohammed & Al-Ghamdi, Maryam &Bernawi, Amna. (2011). Low bone mineral density in patients with sickle cell disease: Association with blunted parathyroid hormone response and accelerated bone turnover. *Journal of /applied hematology.*

[11] Olga Gurevitch, Shimon Slavin, The hematologicaletiology of osteoporosis, *Medical Hypotheses*, 2006, 67(4),729-735

[12] Lakhani SJ, Lakhani OJ, Short stature with congenital ichthyosis, *BMJ Case Reports* 2015;2015