

## Case report

### Cytomegalovirus (CMV) as a rare cause of gastritis in a renal Transplant

#### Recipient: A case study from Pakistan

#### Abstract:

Cytomegalovirus (CMV) can cause wide spectrum of the diseases with large bowel been most commonly affected. However, it rarely effects the upper part of the alimentary canal including the esophagus and stomach. Here, we present to you a case of renal transplanted recipient with a post-transplant history of non-Hodgkin lymphoma evaluated for dyspepsia and was diagnosed to have CMV gastritis on histopathology.

**Keywords:** CMV,gastritis,renal transplant

#### Introduction:

Cytomegalovirus belongs to Herpes viridae family and is a double stranded DNA virus less often seen in immunocompetent host.<sup>1</sup> It is mostly found in an immunocompromised individuals (solid organ transplantation,pregnancy,who are under chemotherapy,aging,those receiving high dose of steroids, and human immunodeficiency virus.<sup>2</sup> CMV can infect the gastrointestinal tract from mouth to anus. However the most common site involved by CMV in gastrointestinal tract is colon.Clinical features of CMV gastritis are epigastric pain, bleeding, fever and nausea.<sup>3</sup> Endoscopic features includes ulcers, nodules, diffuse erythema and erosions. CMV infection

manifests pathologically as an enlarged cell with viral inclusion bodies giving an owl's eye appearance microscopically.<sup>4</sup>

Gastrointestinal lymphomas account for 5-20% for extranodal lymphomas,<sup>5, 6</sup> with stomach been the most common site affected in approximately 90%, followed by ileum in 60-65%, jejunum in 20-25% and large bowel in 6-8 % respectively. Most of the lymphomas are histologically classified as non-Hodgkin diffuse B cell lymphoma.

Here, we present to you a case of a rare presentation of CMV as a cause of gastritis in a young male with a history of live-related renal transplantation and non-hodgkin B cell lymphoma post transplantation. This case has been submitted after an informed consent from the patient.

### **Case Presentation**

A 34 years old male, with a history of end stage renal disease secondary to unknown cause underwent live related renal transplant in 2008. Post transplant he received induction therapy with steroids and was kept on maintenance immunosuppression in the form of cyclosporine 50 mg twice daily and azathiopurine 50 mg once at night.

Three years post-transplant, he presented with a history of epigastric pain and weight loss and subsequently underwent cross-sectional imaging in the form of CT scan abdomen which revealed a neoplastic lesion circumferentially involving the stomach, predominantly pylorus and body of stomach and extending up to the first part of duodenum resulting in intra luminal narrowing with loss of fat planes with the left lobe of liver. Multiple enlarged perilesional, paraaortic and aortocaval lymphnodes were also seen. Upper GI endoscopy done at that time showed a whitish, nodular, edematous growth extending from the body to the antrum through

which scope gastroscopy was negotiated with slight difficulty. Biopsy of the lesion revealed solid sheets of large sized atypical cells with scanty cytoplasm along with pleomorphic and hyperchromic nuclei. Immuno histochemical markers were applied which showed diffuse positivity of CD20,CD79a in atypical cells with CD3 positivity in the background. Features were suggestive of diffuse large B cell lymphoma. He received R-CHOP chemotherapy and was symptom free for six years.

Six years later, he again presented with similar complaints of epigastric pain, which was gradual in onset, localized, non -radiating, mild to moderate in intensity, aggravated by meal intake and was associated with nausea. On examination there were no tenderness and gut sounds were audible. For these symptoms he had his upper gastrointestinal endoscopy done. Endoscopic examination revealed multiple erosions in the gastric body and antrum. The histopathological examination of the lesion showed epithelial cells with characteristic owl's eye eosinophilic intranuclear inclusion bodies (Figure-1). Features were compatible with CMV infection. He received injection ganciclovir for 21 days and his symptoms improved there after.

#### **Discussion:**

Cytomegalovirus a double stranded DNA virus had a high seroprevalence of 40 to 100% in several populations.<sup>5</sup> It is transmitted via blood transfusions, saliva contaminated urine and sexual contact.<sup>6</sup> The spectrum of the disease caused by CMV is wide, with retinitis, gastrointestinal disease, or encephalitis been the most common manifestation.<sup>7</sup> Mostly, CMV infects immunosuppressed population such as those suffering from HIV<sup>8,9</sup> or with history of organ transplantation,<sup>10</sup> chronic steroids usage, or history of chemotherapy.

CMV gastrointestinal disease can affect the gastrointestinal tract from the oral cavity to anal canal with colon been the most common site involved by CMV.<sup>11</sup> However, invasion of the esophagus and stomach is rarely reported. Previously, there are few cases of CMV gastritis which have been reported in immunocompetent patients.<sup>12</sup> To the best of our knowledge, this is the first case, South Asia, particularly from Pakistan, reporting the CMV as a cause of gastritis in an immunosuppressed population i.e. in a renal transplanted patient.

The most common reported sites of involvement in CMV gastritis are antrum,<sup>11,13</sup> fundus<sup>14</sup> and distal stomach.<sup>15</sup> The endoscopic patterns of CMV gastritis are variable, and include diffuse erythema, erosions, nodules, plaques, and ulcerations.<sup>16,17</sup> In our patient, endoscopy revealed multiple erosions noted in the gastric body and antrum.

The hallmark of CMV gastritis is presence of large cells containing the intra-nuclear and intracytoplasmic inclusions, surrounded by a clear halo(owl's eye) in biopsy. The other diagnostic tests are monoclonal antibodies and Fluorescence in situ DNA hybridization(FISH). Our patient had characteristic histopathological findings consistent with CMV gastritis. The treatment of choice for the CMV infection is intravenous ganciclovir or oral valganciclovir.<sup>18</sup> Our patient received intravenous ganciclovir therapy for 3 weeks and his symptoms improved.

### **Conclusion:**

Gastritis is the rare manifestation of CMV infection and should be kept in mind while evaluating an immunosuppressed patient for epigastric pain and dyspepsia, especially transplanted population or those on high dose immunosuppression. Further evaluation should be performed

by upper GI endoscopic examination and biopsies should be taken from the effected sites to establish the diagnosis.

### **Consent**

As per international standard or university standard, patient (s) written consent has been collected and preserved by the author(s).

### **Ethical Approval:**

As per international standard or university standard written ethical approval has been collected and preserved by the author(s).

### **References:**

1.Jain M, Duggal S, Chugh TD. Cytomegalic infection in non-immunosuppressed critically ill patients. *J Infect Dev Ctries* 2011;5:571–9.

Give spaces

2.Goodgame RW. Gastrointestinal cytomegalovirus disease. *Ann Intern Med.* 1993;**119**:924–935

3.Li W, Fan H, Yiping L. Postural epigastric pain as a sign of cytomegalovirus gastritis in renal transplant recipients: a case-based review. *Transplant Proc.* 2009;**41**:3956–3958.

4.Chetty R, Roskell DE. Cytomegalovirus infection in the gastrointestinal tract. *J Clin Pathol.* 1994;**47**:968–972.

5. Rafailidis PI, Mourtzoukou EG, Varbobitis IC, et al. Severe cytomegalovirus infection in apparently immunocompetent patients: a systematic review. *Virology* 2008;5:47–53.
6. Balthazar EJ, Megibow AJ, Hulnick DH. Cytomegalovirus esophagitis and gastritis in AIDS. *American Journal of Roentgenology* 1985;144:1201-4.
7. Goodgame R. Gastrointestinal Cytomegalovirus Disease. *Annals of Internal Medicine*. 1993;119(9):924-935.
8. Ives D. (1997) Cytomegalovirus Disease in AIDS. *AIDS*. 1997;11 (15):1791-1797.
9. Roskell DE, et al. HIV Associated Cytomegalovirus Colitis as a Mimic of Inflammatory Bowel Disease. *Gut*. 1995;37(1):148- 150.
10. Matsumoto C, et al. Gastrointestinal Infections in Solid Organ Transplant Recipients. *Current Opinion in Organ Transplant*. 2004;9(4):406-410.
11. Stam F, et al. Cytomegalovirus Gastritis in Immunocompetent Patients. *Journal of Clinical Gastroenterology*. 1996;22(4):322- 324

12. Crespo P, Dias N, Marques N, Saraiva da Cunha J. Gastritis as a manifestation of primary CMV infection in an immunocompetent host. *BMJ Case Rep.* 2015 Jul 6;2015:bcr2014206991. doi: 10.1136/bcr-2014-206991. PMID: 26150611; PMCID: PMC4493172.

13. Tapan U, Kutlugun AA, Arici M, et al. Postural epigastric pain: a challenging symptom for cytomegalovirus (CMV) gastritis. *Ren Fail* 2012;34:235-6.

14. Tamura J, Arakaki S, Shibata D, et al. Cytomegalovirus-associated gastric ulcer: a diagnostic challenge in a patient of fulminant hepatitis with steroid pulse therapy. *BMJ Case Rep* 2013;2013.

15. Zucker GM, Otis C, Korowski K, et al. Cytomegalovirus gastritis associated with 10 pseudolymphoma. *J Clin Gastroenterol* 1994;18:222-6.

16. Li W, Fan H, Yiping L. Postural epigastric pain as a sign of cytomegalovirus 9 gastritis in renal transplant recipients: a case-based review. *Transplant Proc* 2009;41:3956-8.

17. Boteon YL, Alves IP, da Silva AP, et al. Obstructive Gastric Pseudotumor Caused by Cytomegalovirus in an AIDS Patient: A Case Report and Review of Surgical Treatment. *Am J Case Rep* 2015;16:536-41.

18. Mayoral JL, Loeffler CM, Fasola CG, et al. Diagnosis and treatment of cytomegalovirus disease in transplant patients based on gastrointestinal tract manifestations. Arch Surg 1991;126:202-6.



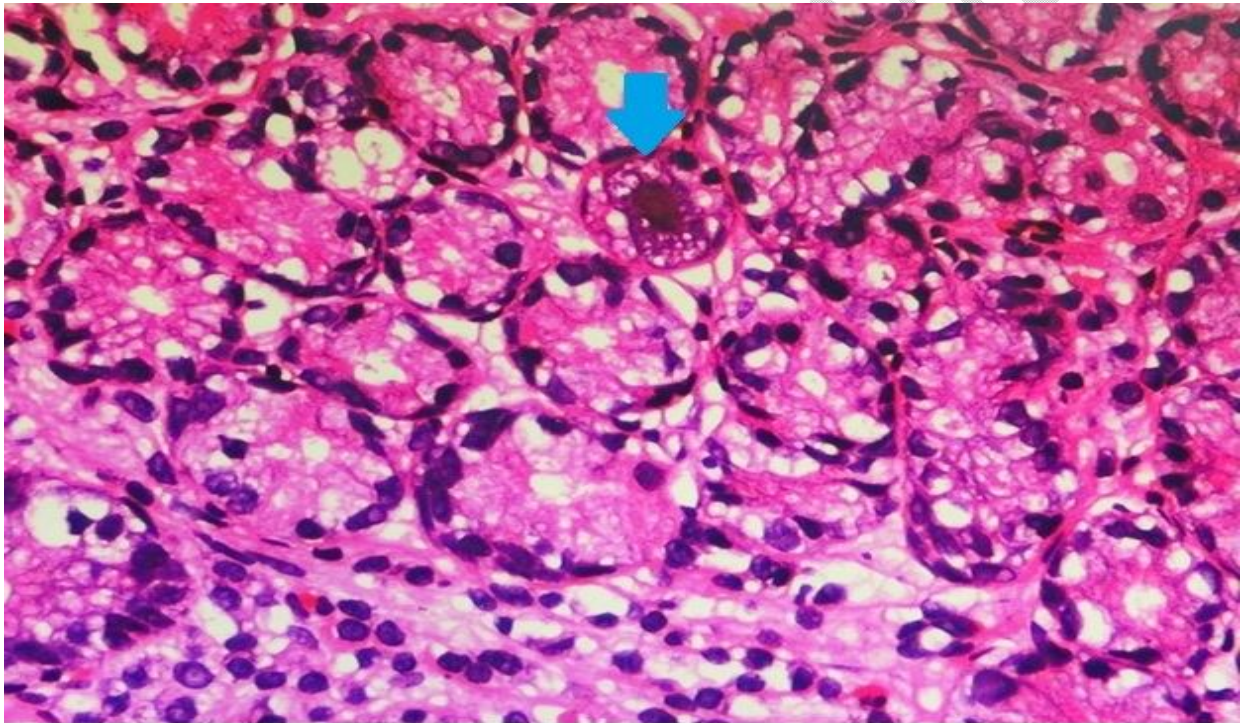

**Figure-1:** Hematoxylin and eosin (H&E) staining of gastric antral biopsy showing chronic inflammatory cells within the mucosa along with an enlarged cell with prominent intranuclear inclusion body (arrow)