

Magnetic Resonance Myelography in Diagnosis of Chronic Low Back pain

Abstract:

Background: MR Myelography (MRM) has been used as a useful diagnostic tool that has some advantages as being noninvasive, does not use ionizing radiation or intrathecal contrast material, and can be performed easily during routine MR spine imaging. The purpose of our study was to assess the role of MR Myelography in diagnosis of patients with chronic low back pain.

Result: Out of the studies 30 patients with low back pain; 10 of them were males and 20 females with their ages ranged from 20 to 65 years with a mean of 43.4 ± 11.4 , and 19 patients were had degenerative disc disease, 7 patients post traumatic, 3 patients spinal canal stenosis and one patient systemic disease, and 14 patients were had disc bulge, 15 patients disc protrusion. By MRM, 23 patients had compression on right exit nerve roots and 27 patients on left exit nerve roots, 27 patients had compression on thecal sac. Thecal sac size was mildly stenosed in 18 patients, severely stenosed in 6 patients and wide in one patient.

Conclusion: MRM is a valuable tool in assessment of the chronic low back pain when compared to conventional MRI as it is the best imaging modality to the thecal sac which show excellent definition of thecal margins, nerve roots and nerve root sheaths.

Keywords: MR Myelography (MRM), Low Back pain.

Introduction:

Low back pain (LBP) is a common problem affecting at least 80% of all individuals at some point of their lifetime and also the most common cause of disability in individuals with ages between 45-65 years^(1,2).

Computed Tomography (CT) imaging is nearly as accurate as Magnetic Resonance Imaging (MRI) for detection of serious underlying pathology of LBP but it is less sensitive in some pathologies e.g., disc herniation, malignancy & infections besides exposing the patient to high ionizing radiation dose. The addition of myelography to CT improves its sensitivity for disc herniation & clinically meaningful lesion but it is invasive technique and requires the use of intrathecal contrast medium which possess the risk of arachnoiditis, infection and hypersensitivity reactions⁽³⁾.

MRI is the diagnostic modality of choice for all potential serious underlying etiology of LBP as it doesn't expose the patient to ionizing radiation and provides superior contrast resolution for soft tissue visualization, and hence detection of most pathological lesions⁽⁴⁾.

MR Myelography (MRM) has been used as a useful diagnostic tool that has some advantages as being noninvasive, does not use ionizing radiation or intrathecal contrast material, and can be performed easily during routine MR spine imaging⁽⁵⁾.

Also, it allows evaluation of nerve root sheath and unlike contrast- enhanced myelography, it is not dependent on spine curvature, gravity effects or the size of thecal sac⁽⁶⁾.

Patients:

The study was conducted in Radio-diagnosis department at Tanta University Hospital on a group of 30 patients (10 males & 20 females), their age ranged from (20 -65) years with a mean age of 43.4 ± 11.422 years. They presented clinically with chronic low back pain and referred over a period of three years from January 2018 to January 2022.

Inclusion criteria:

Patients with chronic low back pain lasting from 3-6 months which was severe enough to warrant surgery, residual symptoms after having back surgery, clinically suspected to have lumbar spinal canal stenosis and considering an epidural injection to alleviate the pain, associated red-flag factors which indicate serious underlying disorders including: History of malignancy, failure to response to initial treatment / therapy, prolonged corticosteroid uses or diagnosis of osteoporosis, history of trauma.

Exclusion criteria:

Patient who could not have MRI scan including: Patients with cardiac pacemaker, non-compatible MRI aneurysm clips, cochlear implants, non-compatible MRI prosthesis, known to have metallic foreign bodies and claustrophobic patients.

Methodology:

All the participants were subjected to the following:

- 1) **Informed consent:** was obtained from all patients after full explanation of the benefits and risks. The benefit was to get accurate diagnosis of chronic low back pain, while the risk of this procedure was getting claustrophobic during closed examination.
- 2) **Full history taking: with stress on patient personal data (age & sex),** Duration of the present complain including history of present condition (onset, course and duration of present complain), previous spinal surgery or trauma or systemic disease.
- 3) **Clinical examination:** was performed by neurosurgeon at Neurosurgery department.
- 4) **Magnetic resonance imaging (lumbosacral spine MRI):**
 - The study was performed using 1.5 T MRI signa explorer, GE (General Electric) healthcare machine (closed magnet), imaging was carried out using standard spine coil and in neutral supine position.
 - Prepare the patient before MRI by Making sure that the patient doesn't have any metal objects like keys.
 - **The following MRI pulse sequences were included: -**

Routine MRI sequences:

 - Sagittal T2: TR/TE: 2245/101, FOV: 320×320, 4 mm thickness, NEX: 4 and matrix: 320* 224.
 - Sagittal T1: TR/TE: 340-560/9-10, FOV: 320×320, 4 mm thickness, NEX: 4 and matrix: 320* 224.
 - Axial T1: TR/TE: 424-524/3-7, FOV: 240×240, 4 mm thickness, NEX: 4 and matrix: 320* 224.
 - Axial T2: TR/TE: 2230/101-150, FOV: 240×240, 4 mm thickness, NEX: 4 and matrix: 320* 224.

Magnetic Resonance Myelography (MRM):

The method of MRM is based on suppressing background by using heavily T2 weighted fast spin echo pulse sequences and obliterating fat signal by presaturation.

MR-Myelography was obtained with a segmented multi- shot single slice heavily T2 weighted TSE sequence. A myelographic effect was obtained by adjusting scan parameters to maximize signal from free fluid while minimizing signal from static tissues. TR of 4000 ms, TE of 250 ms, 400 x 512 acquisition matrix, 260 mm FOV & 55 mm slice thickness were used. With these techniques, two different acquisitions were obtained within the same sequence: one coronal plane corresponding to anteroposterior myelographic projection & one sagittal plane resembling a lateral myelographic projection. These two images were obtained within a single sequence in a total time of 1:40 minutes.

Statistical analysis:

Statistical presentation and analysis of the results was conducted, using the mean, standard deviation, Chi-square by SPSS V20.

Results:

This current prospective study includes 30 patients with low back pain; 10 of them were males (33.33%) and 20 were females (66.66%) with their ages ranged from 20 to 65 years with a mean of 43.4 ± 11.4 . demographic data of this study was demonstrated at **Table (1)**.

Table (1): Demographic data of the studied patients.

		N	%
Sex	Male	10	33.33
	Female	20	66.67
Age	Range	20-65	
	Mean \pm SD	43.433 \pm 11.422	

The etiology of chronic low back pain in the studied patients according to conventional MRI and MRM findings, out of 30 patients, 19 patients were had degenerative disc disease, 7 patients were post traumatic, 3 patients were had spinal canal stenosis secondary to neoplastic cause (lipoma) & 1 patient were had systemic disease (Marfan syndrome that led to Dural ectasia)

Table (2).

Table (2): The etiology of chronic low back pain in the studied patients.

Provisional Diagnosis		
	N	%
Degenerative disc diseases	19	63.33
Post traumatic	7	23.33
Neoplastic cause (lipoma)	3	10.00
Systemic disease (Marfan syndrome)	1	3.33
Total	30	100.00

The results of MRI findings of the studied cases. 14 patients were had disc bulge (5 patients at L1-2 to L5-S1, 5 patients at L3-4 and 4 patients at L3-4 & L5-S1), 15 patients were had disc protrusion (7 patients at L3-4 & L4/5, 4 patients at L4-5 and 4 patients at L4-5 & L5-S1). 18 patients were had compression on right exit nerve roots & 24 patients were had on left & 23 patients were had compressions on the thecal sac. Thecal sac size was mildly stenosed at 23 patients, severely stenosed at 6 and wide in 1 case **Table (3)**.

The results of MR myelography findings the studied cases. 23 patients were had compression on right nerve roots, 27 patients were had compression on left nerve roots & 27 patients were had

compression on thecal sac. Thecal sac was mildly stenosed in 18 patients, severely stenosed in 6 patients & wide in 1 patient **Table (3)**.

On comparison between the cases according to the findings of MRI & MRM, out of 30 patients, 23 patients had compression on right exit nerve roots by MRM, while 18 patients by MRI. 27 patients had compression on left exit nerve roots by MRM, while 24 patients by MRI. 27 patients had compression on thecal sac by MRM, while 23 patients by MRI. Thecal sac size was mildly stenosed in 18 patients, severely stenosed in 6 patients & wide in one patient by MRM while by MRI 23 patients was mildly stenosed, 6 patients was severely stenosed & 1 patient was widely **Table (3)**.

Table (3): comparison between the cases according to the findings of MRI &MRM.

		MRM		Conventional MRI		Chi-Square	
		N	%	N	%	X ²	P-value
Compression on Rt exit nerve roots	Positive	23	76.67	18	60.00	1.232	0.267
	Negative	7	23.33	12	40.00		
Compression on Lt exit nerve roots	Positive	27	90.00	24	80.00	0.523	0.470
	Negative	3	10.00	6	20.00		
Compression on thecal sac	Positive	27	90.00	23	76.67	1.080	0.299
	Negative	3	10.00	7	23.33		
Thecal sac size	Negative	5	16.67	0	0.00	5.610	0.132
	Mildly stenosed	18	60.00	23	76.67		
	Severely stenosed	6	20.00	6	20.00		
	Wide	1	3.33	1	3.33		

Case 1: 39 years old male patient presented by chronic low back pain radiating to both lower limbs with numbness and tingling (Figure 1).

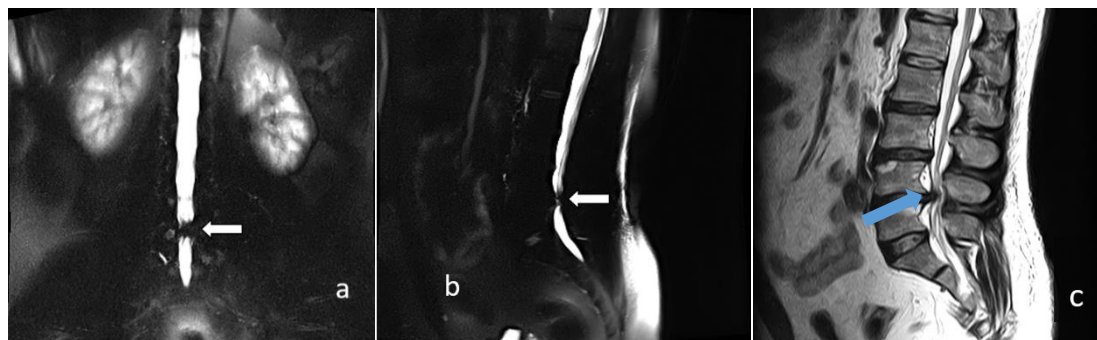

figure 1: Single slice 2D MRM coronal (a) & sagittal (b) planes show irregular band like filling defect with complete C.S.F block opposite level L4-5 (white arrow). There is also amputation of the corresponding nerve root sleeves more apparent in the left side. Sagittal T2 (C) also shows disc protrusion at level L4-5 (blue arrow) and straightening of normal lumbar curvature. **Diagnosis:** Degenerative disc disease.

Case 2: 42 years old male patient presented by chronic low back pain with bilateral lower limb weakness more at right side gradually progressed over 2 years and urinary disturbances (Figure 2).

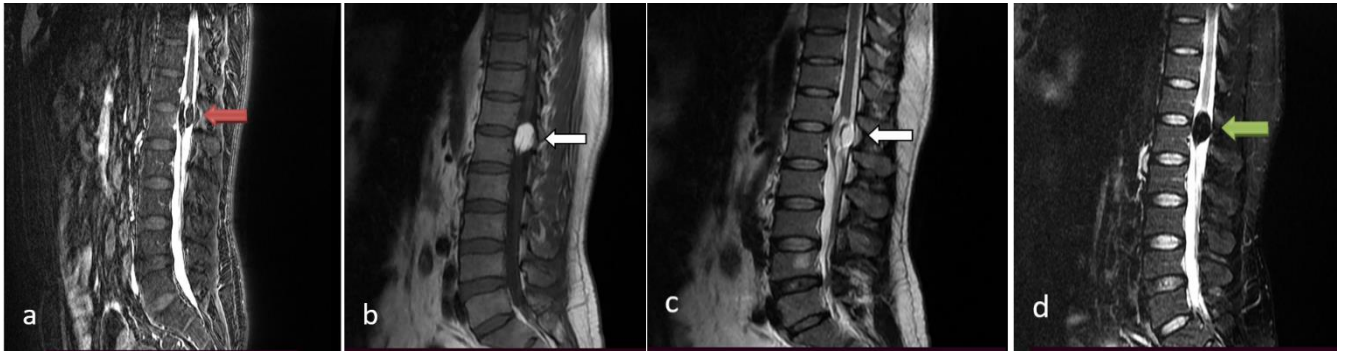

Figure (2): Single slice 3D MRM sagittal (a) plane shows a smoothly marinated oval shaped filling defect with minimal internal water content opposite level D12-L1 (red arrow). There is also mild spinal canal stenosis at L4-5 & L5-S1 level that may reflect disc protrusion. Sagittal T1(b) & T2 (c) shows soft tissue mass at D12-L1 level seen within the intradural space displaying high intensity in T1 & T2 (white arrow) with suppression of its signal at the STAIR (d) (green arrow) & myelography (a), likely lipoma. **Diagnosis:** Intradural lipoma.

Case 3: 56 years old female patient presented by chronic low back pain (Figure 3).

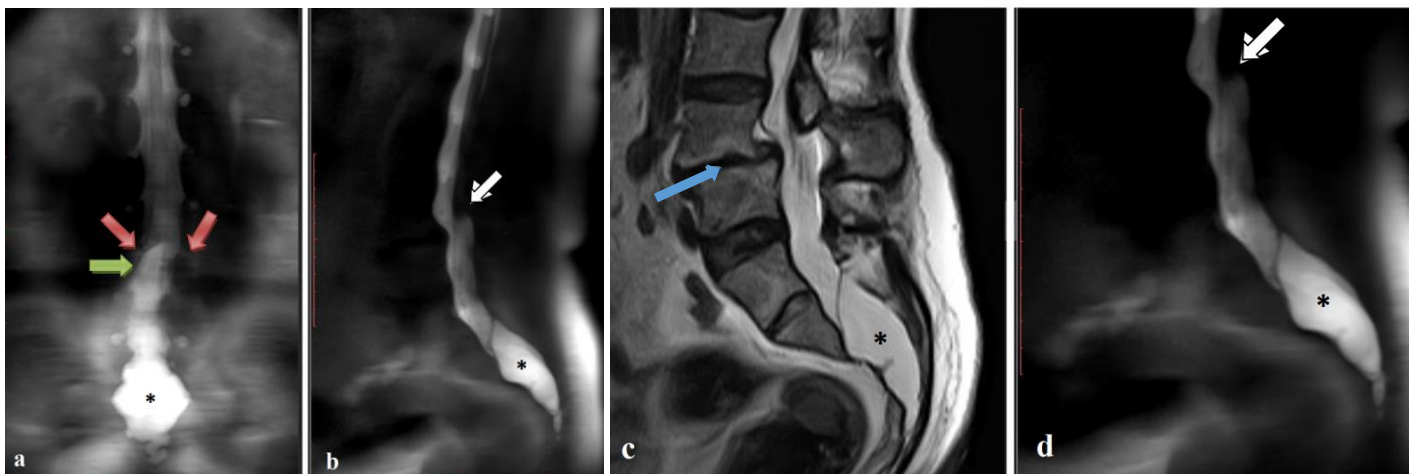

Figure (3): Single slice 2 D MR myelography coronal (a), sagittal (b) with magnified sagittal plane (c) show apparent overlapping of C.S.F column opposite L3-4 level at coronal plane (green arrow) with abnormal stepping C.S.F column at the same level in sagittal planes (white arrow) suggestive abnormal alignment of vertebral bodies. There is also attenuation of root sleeves at the same level (red arrow) with cyst dilatation of sacral dural sac (asterisks). Sagittal T2 (c) show spondylolisthesis at L3-4 (blue arrow) with pseudo disc bulge, sacral dural ectasia (asterisk) with marked bone remodeling of the relevant sacral. **Diagnosis:** Sacral dural ectasia with spondylolisthesis at L3-4.

Discussion:

Lower back pain (LBP) is the most common musculoskeletal disorder (MSD) affecting the adult population, with a lifetime prevalence of up to 84%. It was identified as one of the top three occupational health problems to be targeted by the World Health Organization (WHO) ⁽⁷⁾.

MR myelography is a non invasive technique that can provide anatomic information about the subarachnoid space. Major advantages of MR myelography over conventional radiographic myelography include its lack of ionizing radiation, non invasive nature and lack of the need for intrathecal contrast material ⁽⁶⁾.

The method is based on suppressing background signal by using heavily T2 weighted fast spin echo pulse sequences and obliterating fat signal by presaturation. The resulting slices are then projected into a composite image using a standard maximum intensity projection (MIP) algorithm. The technique yields reproducible high quality images of the thecal sac which show excellent definition of thecal margins, nerve roots and nerve root sheaths ⁽⁸⁾.

This study aimed at the assessment of the role of MR Myelography in diagnosis of patients with chronic low back pain. It was carried out on 30 patients presenting with chronic low back pain. Among the 30 studied patients, there were 10 males and 20 females. The mean age of these patients was 43.4±11.4 years (range 20 to 65 years). As in the study of **Jöud A, et al** ⁽⁹⁾ & **Goetzel RZ** ⁽¹⁰⁾ found that the prevalence rates of LBP in females were higher than males at the same age. On the other side, **Kuijer PPF, et al** ⁽¹¹⁾, **Beudet N, et al** ⁽¹²⁾ & **Spijker-Huiges A, et al** ⁽¹³⁾ reported at their study that being male adult was associated with having LBP higher than female adult.

In our study, the most common cause of chronic low back pain was degenerative disc diseases as it was the cause in 19 patients (63.33%). As in the study of **Zhang Y, et al** ⁽¹⁴⁾, stated that degenerative disc disease is the most common disease of chronic LBP, accounting for 39% of its incidence. In contrast to the study of **Almeida D C, et al** ⁽¹⁵⁾, which reported that (65-70 %) of chronic low back pain was due to unknown cause which attributed to muscle tension or ligament injury.

In our study, MRI provides detailed information regarding anatomic structure and contributes to differential diagnosis of different cause of CLBP as disc herniation, tumour, fracture, or dural ectasia whereas the cause of an abnormality must be inferred on MRM. MRM has the advantage of demonstrating nerve root compression when multilevel disc herniations are seen on MRI.

MR-myelography has shown nerve roots compression not detected in conventional MR in about (16.67%) of cases on right nerve roots & (10%) of cases on left nerve roots. Also, it has shown compression on thecal sac in (13.33 %) of cases that not detected on conventional MR.

This complementary and relevant information provided by MR-myelography images to the MR spinal examination represents the main reason for their routine use. As reported in **Birchall D, et al** ⁽¹⁶⁾, The addition of MRM to conventional MR imaging will increase the number of findings positively identified.

Although in **pui MH, et al** ⁽¹⁷⁾, stated that addition of MRM to MR imaging yielded no improvement.

Although MRM gives additional information to conventional MR, misleading results can also occur. MR-myelography, obtained with 3D-TSE T2-weighted images, is reported to have a large number of false positive and negative results. Lack of CSF surrounding some nerve roots can explain some false positive findings. The visualization of the first portion of the roots would depend on the presence of sufficient fluid. ⁽¹⁸⁾

False negative results are more common. In our study, (16.67%) of the patients had a MR-myelography study that did not show any stenosis in the thecal sac although conventional MR examination was showing mild stenosis. This fact is mainly explained by centrally located protrusions and small hernias within the epidural fat but not affecting the thecal sac. As the study of **Ferrer P, et al** ⁽¹⁹⁾, 28% of the patients had a MR-myelography study that did not show any abnormality although conventional MR examination was positive. Also, in study of **Thornton M J, et al** ⁽¹⁸⁾, that told that MRM performed poorly when compared with conventional MR in evaluating the lumbar spine. The disc protrusions found on conventional MR, but not seen on MRM (35 false negatives), is explained by the fact that disc protrusions seen on conventional MR may only displace the epidural fat but not the thecal sac.

We recognized some limitation to this study. We chose to image only in the coronal & sagittal planes. Imaging in both coronal oblique planes would certainly have helped in visualizing the exiting nerve roots more clearly. This was due to the 2D nature of the MRM imaging sequence. Three-dimensional imaging would undoubtedly have helped the image quality of the reformatted images, but this was not available to us as further prolongation of imaging time was not practical. We did not have surgical or pathological correlation for the abnormalities found in this study, because only a minority of the abnormalities found would have been surgically treated.

Conclusion:

This study realized that MRM is a valuable tool in assessment of the chronic low back pain when compared to conventional MRI as it is the best imaging modality to the thecal sac which show excellent definition of thecal margins, nerve roots and nerve root sheaths.

We recommend using MRM as a routine investigation in lower spine complementary to MRI for assessment of the thecal sac and nerve roots.

References:

1. **Patrick N, Emanski E, Knaub MA.** Acute and Chronic Low Back Pain. *Med Clin North Am.* 2016; 100(1): 169-81.
2. **Alhalabi MS, Alhaleeb H, Madani S.** Risk factors associated with chronic low back pain in Syria. *Avicenna J Med.* 2015; 5(4): 110-6.
3. **Jarvik JG, Deyo RA.** Diagnostic evaluation of low back pain with emphasis on imaging. *Ann Intern Med.* 2002;137(7):586-97.
4. **Wassenaar M, van Rijn RM, van Tulder MW, et al.** Magnetic resonance imaging for diagnosing lumbar spinal pathology in adult patients with low back pain or sciatica: a diagnostic systematic review. *Eur Spine J.* 2012; 21(2): 220-7.
5. **Stone JA.** MR myelography of the spine and MR peripheral nerve imaging. *Mag Reson Imaging Clin N Am.* 2003; 11(4):543-58.
6. **Nagayama M, Watanabe Y, Okumura A, et al.** High-resolution single-slice MR myelography. *AJR Am J Roentgenol.* 2002; 179(2): 515-21.
7. **Mihretu Jegnie & Mekbeb Afework.** Prevalence of Self-Reported Work-Related Lower Back Pain and Its Associated Factors in Ethiopia: A Systematic Review and Meta-Analysis. *J Environ Public Health.* 2021; 2021: 6633271.
8. **Rebuan H M A, Ali E, Aziz M, et al.** An application of moderately T2-weighted 3D TSE-FS pulse sequence to MRI myelography in investigation of patient with cervical

- spondylotic radiculopathy. *J App Pharm Sci.* 2013; 3 (11): 29-34.
9. **Jöud A, Petersson IF & Englund M.** Low back pain: epidemiology of consultations. *Arthritis Car Res.* 2012; 64(7): 1084-8.
 10. **Goetzel RZ, D'arco M, Thomas J, et al.** Measuring the prevalence and incidence of low back pain disorders among American workers in the aerospace and defense industry. *J Occup Environ Med.* 2015; 57(9):998–1003
 11. **Kuijjer PPF, van der Molen HF, Schop A, et al.** Annual incidence of non-specific low back pain as an occupational disease attributed to whole-body vibration according to the National Dutch Register 2005–2012. *Ergonomics.* 2015; 58(7):1232–8.
 12. **Beaudet N, Courteau J, Sarret P, et al.** Prevalence of claims-based recurrent low back pain in a Canadian population: a secondary analysis of an administrative database. *BMC Musculoskelet Disord.* 2013; 14(1):151.
 13. **Spijker-Huiges A, Groenhof F, Winters JC, et al.** Radiating low back pain in general practice: incidence, prevalence, diagnosis, and long-term clinical course of illness. *Scand J Prim Health Care.* 2015; 33(1):27–32.
 14. **Zhang YG, Guo TM, Guo X, et al.** Clinical diagnosis for discogenic low back pain. *Int J Biol Sci.* 2009;5(7):647-58.
 15. **Almeida D C & Kraychete D C.** Low back pain - a diagnostic approach. *Rev Dor.* 2017;18(2):173-7.
 16. **Birchall D, Connelly D, Walker L, et al.** Evaluation of magnetic resonance myelography in the investigation of cervical spondylotic radiculopathy. *Br J Radiol.* 2003;76(908):525-31.
 17. **Pui MH & Husen YA.** Value of magnetic resonance myelography in the diagnosis of disc herniation and spinal stenosis. *Australas Radiol.* 2000; 44(3):281–4.
 18. **Thornton MJ, Lee MJ, Pender S, et al.** Evaluation of the role of magnetic resonance myelography in lumbar spine imaging. *Eur Radiol.* 1999; 9:924–9.
 19. **Ferrer P, Marti-Bonmati L, Molla E, et al.** MR-myelography as an adjunct to the MR examination of the degenerative spine. *MAGMA.* (2004) 16: 203–10.

Declarations:**Availability of data and materials**

The datasets used and analyzed in this study are available from corresponding author upon reasonable request.

Ethics Approval and Consent to participate

This study was approved by the Research Ethics Committee of Faculty of Medicine at Tanta University in Egypt with reference number of approval: . All patients included in this study gave written informed consent to participate in this research.

Consent for publication

All patients included in this research gave written informed consent to publish the data contained within this study. The authors grant the publisher the consent for publication of this work.

Abbreviations

MRM: Magnetic Resonance Myelography.

LBP: Low back pain.

CT: Computed Tomography.

MRI: Magnetic Resonance Imaging.

GE: General Electric.

WHO: World Health Organization.