

Original Research Article

MATURE WISTAR RATS' SPLEEN AND LIVER HISTOMORPHOLOGICAL CHANGES RELATED TO THE DURATION OF ATRAZINE EXPOSURE

Abstract

Background Spleen and liver is secondary lymphoid organ that is highly sensitive to different chemicals. Widespread use of pesticides in agriculture has always been a matter of concern. And surprisingly, atrazine distinguishes out for being used more frequently among numerous harmful pesticides. As a result, ~~long term~~ *long term* exposure to atrazine and other pesticides is thought to produce metabolic abnormalities; however, little is known about how atrazine affects the spleen and liver and how this relates to its histo-achitectoral structure.

Aim: The histopathology of the spleen and liver from rats exposed to atrazine was the subject of our investigation.

Materials and Methods: Twenty ~~(20)~~ male wistar rats ranging from 150-200g were acclimated to laboratory conditions for 14 days, following which they were randomly assigned into 4 groups 1, 2, 3 and 4 of 5 animals each based on average body weight. Groups (2-4) were administered atrazine *via* oral route corresponding to 1237 mg/kg (20/5 LD50), 618 mg/kg (10/5 LD50) and 309 mg/Kg/body weight (1/10 LD50) for 7, 14 and 30 days, while group I (control) received distilled water orally using orogastric cannula for 30 days. The liver and spleen from each group of rats were ~~harvested~~ *harvested*, weighed, and fixed in 10% buffered formal saline fixative before being taken for histological examination 24 hours following the experimental periods of oral administration of the extract.

Results: At the end of the experiment, the histological findings showed increased and ~~numerous~~ *numerous* area of the white pulp of spleen from rats exposed to atrazine as compared to that from the control. The relative area of germinal centre in the structure of the splenic lymph follicles of rats exposed to atrazine also revealed increased. Also, Histo-pathologically, the liver showed necrotic hepatic cells and congested central vein, with the highest atrazine concentration causing the most adverse effects.

Conclusion: Our data demonstrated that rats exposed to high-dose of atrazine led to hypertrophy of white pulp of the spleen and hepatic cell damage with liver. From this we concluded that both organ are highly sensitive to the debilitating effects of atrazine

Keywords: Atrazine; Toxicity; Rats; Spleen; Liver; Histology

Formatted: Font: Italic

Formatted: Font: (Default) Times New Roman

Introduction

The use of herbicides for agricultural activities is constantly on the increase worldwide, with significant increases in food production (1). However, these herbicides are contributing to environmental contamination, adverse impact on humans and animal health and leading to species extinction (2). Despite these negative consequences and our poor knowledge of the numerous mechanisms underlying herbicide toxicity at various degrees of biological orientation, new herbicides are routinely produced (3).

Formatted: Font: (Default) Times New Roman

Formatted: Font: (Default) Times New Roman

Formatted: Font: (Default) Times New Roman

The hepatic, renal, neurological system, immunological system, and reproductive system are just a few of the organs and systems that are negatively impacted by the toxicity of organophosphorus pesticides (4, 5, 6). Organophosphorus insecticides used on humans and animals were always tested for toxicity using histopathological changes to tissues and organs and alterations to biochemical markers (7). Animals used in experiments are harmed by organophosphorous chemicals, with the kidney being one of its targets. (8, 9).

Among the most extensively used agricultural herbicides is atrazine, a broad-spectrum triazine herbicide (2-chloro-4-ethylamino-6-isopropylamino-5-triazine). (10, 11). Globally, ATZ is used to eliminate weeds during production of maize, sorghum, sugarcane, vines, fruit orchards, chemical fallows and grassland, with its biggest market in maize production (12). Lipophilicity, slow hydrolysis, poor water solubility, high solubility in organic solvents, and rapid absorption by organic matter, clay, and fat tissues are some of its chemical properties (13). Historically, atrazine linked to numerous reports of endocrine system effects on the reproductive and developmental systems, resulting in reduced semen quality and birth abnormalities in mammals. (14, 15, 16). Additionally, it has been demonstrated to operate as a disruptor of the neuroendocrine axis and sexual development in male frogs, resulting in the full reversal of sex from male to female (17). Very few studies on atrazine toxicity have been conducted on endocrine related liver and kidneys, among other organs. However, hepatic and renal toxicity of other herbicides has been extensively studied mostly in mammals, with very few studies done on amphibians (18, 19).

Comment [PM1]: May be add table with structure and reference

Comment [PM2]: define

To assess the scope of the harmful consequences of atrazine in rats, it is crucial to emphasize the detrimental effects of atrazine at high, medium, and low dosages on the histomorphological structure of the liver and spleen.

UNDER PEER REVIEW

Materials and Methods

Animal Model

Experimental Animals Model

A total of thirty six (20) Male Wistar rats (weighing 150-200g) between 6-8weeks old were used for the experiment. The animals were bought and housed in a regulated setting with a 12:12-hour light/dark cycle. Before the study began, the animals were given 14 days of free access to food and drink at their leisure. The National Institutes of Health's Guide for Care and Use of Laboratory Animals was followed when conducting the research. Additionally, cautious handling, medical care, and animal euthanasia were employed in an effort to lessen the animals' suffering. For 30 days straight, oral doses were given 30 minutes apart (4 weeks)

Comment [PM3]: ?

Comment [PM4]: reformulate

Comment [PM5]: add reference

Chemicals and Mode of administration

Atrazine dust was procured from Mendel chemical located at No.23 Lagos street, Benin city. The atrazine solution was given to the animals of treatment group orally using 1ml syringe with intubein tube sterile cannula. The time of administration was between 8:00am and 10:00am daily.

Experimental Procedures

Twenty mature Wistar rats overall were randomly assigned into 4 groups 1, 2, 3 and 4 of 5 animals each based on average body weight. Groups (2-4) were administered atrazine via oral route corresponding to 1237 mg/kg (20/5 LD50), 618 mg/kg (10/5 LD50) and 309 mg/Kg/body weight (1/10 LD50) for 7, 14 and 30days, while group I (control) received distilled water orally using orogastric cannula for 30days . Rats in all groups were sacrificed 24 hours after the experimental periods of oral administration of the extract and the liver and spleen were harvested, weighed and fixed in 10% buffered formal saline fixative and taken for histological analysis.

Formatted: Font: (Default) Times New Roman

Formatted: Font: Italic

Tissues Collection

At the end of each trial session, the animals had a complete physical examination to determine their general physical condition. The animals were sacrificed by separating the cervical vertebrae. The midline incision was created through the front abdominal walls of the rat. The liver and spleen were removed, weighed, and fixed in 10% buffered formal saline fixative before being sent for histological analysis.

Histological analyses

The liver and spleen sections were removed for histological processing and inspection. The samples were fixed in neutral formalin buffered at 10%. They were prepared for histological evaluation and examined under a 400x light microscope. A histopathology specialist confirmed all modifications.

UNDER PEER REVIEW

RESULT

Effect of atrazine on the histological modifications in the rat spleen

Figure ~~1a, 1b, 1c and 1d~~ demonstrate how atrazine affected the rats' spleen's histological alterations.

Comment [PM6]: can be improve

Figure 1:



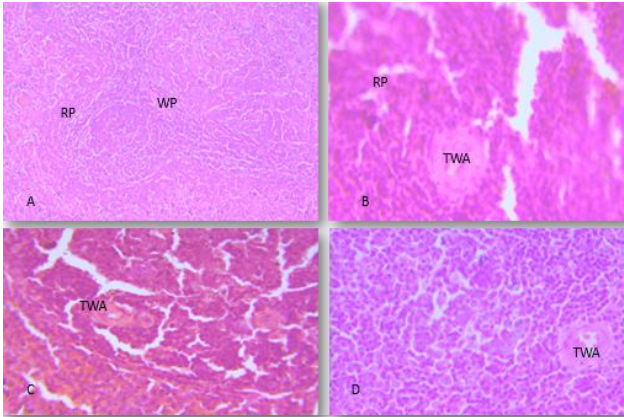

Section A: Photomicrograph of a section of spleen of a rats receiving distilled water showing no other observable microscopic lesions in both the red (r) and the white (w) pulps (RP and WP) (H & E stain). **Section B:** Photomicrograph of a section of spleen of a rats treated with atrazine (1236 mg/kg/day) showing numerous white pulp (WP) with extensive area of active germinal center, moderate mantle and marginal zone with no septa trabeculae seen. (H & E stain). **Section C:** Photomicrograph of a section of spleen of a rats treated with atrazine (618 mg/kg/day) showing lymphoid follicles of variable sizes disposed within the RP, numerous WP with extensive area of active germinal center (H & E stain) . **Section D:** Photomicrograph of a section of spleen of a rats treated with atrazine (309 mg/kg/day) showing thick wall artery (TWA) vascular channel with mild moderate thickening of the fibrous septa within the splenic tissues and numerous widened white pulp (H & E stain)

Formatted: Font: 10 pt

Formatted: Heading 2, Justified

Figure2 :Effect of atrazine on the histo-pathological changes in the liver of rats

Formatted: Font: (Default) Times New Roman

Formatted: Font: (Default) Times New Roman



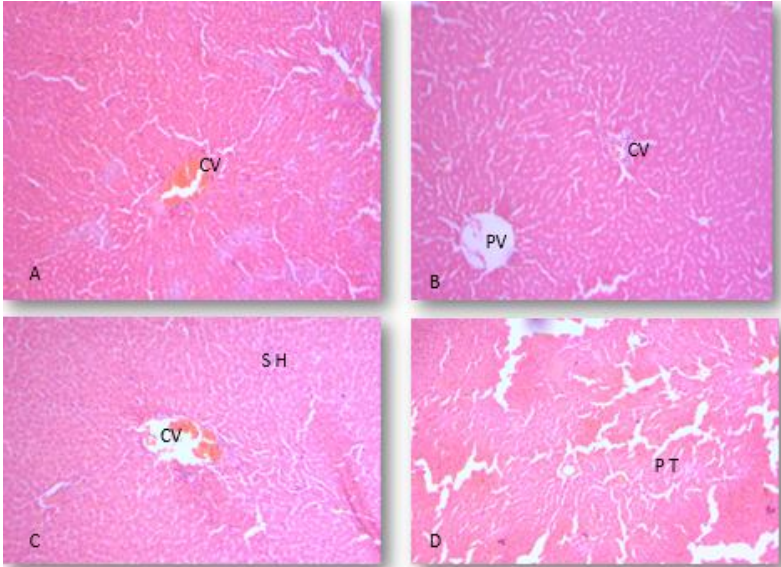

Section A: In the hepatic cells (HC) and the central vein (CV) of the liver of rats given distilled water, a photomicrograph of a section shows no other discernible microscopic abnormalities (H & E stain). **Section B:** Photomicrograph of a section of liver of a rats exposed to atrazine (1236 mg/kg/day) showing areas of necrotic hepatic cells and congested central vein (H & E stain). **Section C:** Photomicrograph of a section of liver of a rats exposed to atrazine (1236 mg/kg/day) showing relatively preserved architectural morphology of the hepatic cells (HC) and the central vein (CV). It also shows areas of necrotic hepatic cells and congested central vein (H & E stain). **Section D:** Photomicrograph of a section of liver of a rats exposed to atrazine (1236 mg/kg/day) showing relatively preserved architectural morphology of the hepatic cells (HC) and the central vein (C). It also shows diffused hepatic steatosis (H & E stain).

Formatted: Font: 10 pt

Formatted: Heading 2, Justified

DISCUSSION

Spleen histopathological alterations

The white pulp of the spleen from rats exposed to atrazine had a larger and more numerous region in the current study's histopathological analysis when compared to that from the control group. Rats treated to atrazine showed increased relative area of the germinal center in the formation of the splenic lymph follicles. These alterations could be linked with relation to oxidative stress brought on by atrazine exposure. Rats within the control group did not exhibit any detectable microscopic alterations within the spleens. Atrazine seems to be a strong immunosuppressive drug under the current experimental conditions and time period on the basis of the observed degenerative alterations of spleen cells. Earlier reports by Abarikwu and others suggested that atrazine may have an immunosuppressive impact (20). This outcome is similarly consistent with that reported by Udi et al. (21) who also noted splenic cell degeneration in response to garlic extract. This may be caused by an increase in the rate of erythrocyte breakdown following pesticide exposure (22, 23). Other writers who have identified an increase in lymphoid tissue proliferation in the immune system's peripheral organs under conditions of stress factors also published the facts regarding atrazine-induced alterations to the spleen, as evidenced by the increased area of the white pulp and its compartments (24).

Histopathological changes in liver

The liver is a target organ, the primary site of detoxification, the primary site of intense metabolism, and is therefore susceptible to a variety of disorders as a result of exposure to toxins in both extrinsic and intrinsic forms. The liver also plays a crucial role in metabolism to maintain the body's energy levels and structural stability (25). Additionally, it is where a poisonous molecule is bio-transformed into a less toxic form to lessen toxicity (25). The liver samples from the control group, however, revealed a normal histological appearance during the histopathological testing. In the current study, Rats exposed to atrazine developed degeneration, necrotic to diffusely degraded hepatocytes in the portal sections of their livers, which may be caused by oxidative stress brought on by atrazine's toxic effects. The central vein is located at the center of the lobule and is surrounded by hepatocytes. The rats treated to the low dose of atrazine exhibited scattered hepatocyte steatosis and a mildly visible microscopic lesion. These findings are consistent with earlier research (20), which showed that atrazine-treated rats' hepatic sinusoids had an increase in Kupffer cells.

Consent

It is not applicable.

Conclusion ????

REFERENCES

1. Brookes G. Weed control changes and genetically modified herbicide tolerant crops in the USA 1996 – 2012. *GM Crops Food*. 2014; 5(4):321-32.
2. Green JM, Owen MD. Green JM, et al. Herbicide resistant crops: utilities and limitations or herbicide resistant weed management. *J Agric Food Chem*. 2011; 59(11):5819-29.
3. Owen MD, Zelaya IA. Owen MD, et al. Herbicide resistant crops and weed resistance to herbicide. *Pest Manag Sci*. 2005; 61(3):301-11.
4. Kossmann, S.; Z. Magner-Krezel, R. Sobieraj and Z. Szwed. The ~~essesment~~assessment of nephrotoxic effect based on the determination of the activity of some selected enzymes in urine. *Przegel. Lek.*, 1997; 54: 707- 711.
5. Aly, N.M. and K.S. El-Gendy. Effect of dimethoate on the immune system of female mice. *J. Environ. Sci. Health*, 2000; 35: 77-86.
6. Udi, O.A., Chris-Ozoko, L.E., Kingsley, I.A., Mamerhi, E.T., Ewere, B. Histologic effect of garlic extract on the spleen of adult wistar rat. 2017; *J Pharm BiolSci* 12, 1-4
7. Massoud, A.A., Derbalah, A.S., Iman, A., Abd-Elaziz, I.A. and Ahmed M.S. Oral Toxicity of Malathion at Low Doses in Sprague-Dawley Rats: A Biochemical and Histopathological Study. *Menofia Vet.Journal*. 2010. 7:183-196.
8. Sivapiriya, V.;Jayanthisakthisekaran, J. and Venkatraman, S. .Effects of dimethoate (O,O-dimethyl S-methyl carbamoyl methyl phosphorodithioate) and ethanol in antioxidant status of liver and kidney of experimental mice. *Pest Biochem Physiol.*, 2006. 85: 115-121.
9. Mansour, S.A. and A.H. Mossa. Adverse effects of exposure to low doses of chlorpyrifos in lactating rats. *Toxicol. Ind. Health*, 2011; 27: 213- 224.
10. Graymore, M., Stagnitti, F. and Allison, G. Impacts of atrazine in aquatic systems. *Environmental International*, 2001; 26(7):483-495.
11. Hayes, T., Khoury, V., Narayan, A., et al. (2010). Atrazine induces complete feminization and chemical castration in male African clawed frogs (*Xenopus laevis*). *Proceedings of the National Academy of Science*, 2010; 107(10): 4612-4617.
12. Sagarkar S, Nousiainen A, Shaligram S, Björklöf K, Lindström K, Jørgensen KS, et al. Soil mesocosm studies on atrazine bioremediation. *J Environ Manage*. 2014; 139:208–16.
13. Severi-Aguiar GD, Silva-Zacarin EC. Effects of Herbicide Atrazine in Experimental Animal Models, *Herbicides – Properties, Synthesis and Control of Weeds*. 2012; 978-953-307-803-8.
14. Tevera-Mendoza, L., Ruby, S., Brousseau, P., et al. Response of the amphibian tadpole (*Xenopus laevis*) to atrazine during sexual differentiation of the testis. *Environmental Toxicology and Chemistry*. 2002; 21(3):527–531.

15. Song Y, Jia ZC, Chen JY, Hu JX, Zhang LS. Toxic effects of atrazine on reproductive system of male rats. *Biomed Environ Sci.* 2014;27:281–8
16. Agopian AJ, Cai Y, Langlois PH, Canfield MA, Lupo PJ. Maternal residential atrazine exposure and risk for choanal atresia and stenosis in offspring. *J Pediatr.* 2013; 162:581–6.
17. Hayes T, Haston K, Tsui M, Hoang A, Haeffele C, Vonk A. Herbicides: Feminization of male frogs in the wild. *Nature.* 2002; 419:895–6.
18. Zaya, R. M., Amini, Z., Whitaker, A., et al. Atrazine exposure affects growth, body condition and liver health in *Xenopus laevis* tadpoles. *Aquatic Toxicology.* 2011; 104(3-4):243- 253.
19. Jestadi, D., Phaniendra, A., Babji, U., et al. Effect of short term exposure of atrazine on the liver and kidney of normal and diabetic rats. *Journal of Toxicology,* 2014; (6):21-25
20. Abarikwu, S. Protective effect of quercetin on atrazine-induced oxidative stress in the liver, kidney, brain, and heart of adult Wistar rats. *Toxicology International.* 2014; 21 (1), p. 148-155.
21. Orororo, O.C., Efekeo, O., Udi, O.A. Changes in Liver Histomorphology, Hematological Parameters and Lipid Profile of cadmium-exposed Rats Treated with Combined Leaf Extract of *Verninia Amygdalina* and *Ocimum Gratissimum*. *Asian Journal of Medicine and Health.* 2022; 20(11):195 – 203.
22. Oyem JC, Chris-Ozoko LE, Enaohwo MT, Otabor FO, Okundayo VA, Udi OA. Antioxidative properties of *Ocimum gratissimum* alters lead acetate induced oxidative damage in lymphoid tissues and hematological parameters of adult Wistar rats. *Toxicology Reports.* 2021; 8:215-222
23. Udi OA, Oyem JC, Ebeye OA, Chris-Ozoko LE, Igbigbi PS, Olannye DU. The effects of aqueous extract of *Ocimum gratissimum* on the cerebellum of male wistar rats challenge by lead acetate. *Clinical Nutrition Open Science.* 2022;44: 28-41.
24. Dimitrijevic M, Stanojevic S, Kustrimovic N, Leposavic G: End-point effector stress mediators in neuroimmune interactions: their role in immune system homeostasis and autoimmune pathology. *Immunol Res* 2012, 1-2:64–80.
25. Guyton AC and Hall JE, (1996). *Text book of Medical Physiology*, John Wiley and Sons, Inc, New Jersey. 2004; 3:203-211